

Clinical features, treatment, and survival outcome of primary pulmonary NUT midline carcinoma

Xiaohong Xie (✉ lishiyue1028@163.com)

Guangzhou Medical College First Affiliated Hospital

Liqiang Wang

Guangzhou Medical College First Affiliated Hospital

Yinyin Qin

Guangzhou Medical College First Affiliated Hospital

Xinqing Lin

Guangzhou Medical College First Affiliated Hospital

Zhanhong Xie

Third Affiliated Hospital of Guangzhou Medical College

Ming Liu

Guangzhou Medical College First Affiliated Hospital

Jiexia Zhang

Guangzhou Medical College First Affiliated Hospital

Ming Ouyang

Guangzhou Medical College First Affiliated Hospital

Jun Liu

Guangzhou University of Traditional Chinese Medicine First Affiliated Hospital

Yingying Gu

Third Affiliated Hospital of Guangzhou Medical College

Shiyue Li

Guangzhou Medical College First Affiliated Hospital

Chengzhi Zhou

Guangzhou Medical College First Affiliated Hospital

Research

Keywords: NUT midline carcinoma, Pulmonary, Checkpoint immunotherapy, Survival, tumour mutational burden

Posted Date: June 4th, 2020

DOI: <https://doi.org/10.21203/rs.2.20218/v2>

License:   This work is licensed under a Creative Commons Attribution 4.0 International License. [Read Full License](#)

Version of Record: A version of this preprint was published on July 10th, 2020. See the published version at <https://doi.org/10.1186/s13023-020-01449-x>.

Abstract

Objective: NUT midline carcinoma (NMC), a rare type of squamous cell carcinoma, is genetically characterised by NUT midline carcinoma family member 1 (NUTM1) gene rearrangement. NMC can arise from the lungs; however, there is no standard for the management of primary pulmonary NMC. This study aimed to confirm the clinical features and report the treatments, especially with immune checkpoint inhibitors (ICIs), and outcomes of patients with primary pulmonary NMC.

Methods: A retrospective review of patients with primary pulmonary NMC was performed in the First Affiliated Hospital of Guangzhou Medical University between January 2015 and December 2018. Clinical manifestations as well as radiographic and pathological findings were recorded. Whole-exome sequencing (WES), a predictor for ICI response, was used to determine the tumour mutational burden (TMB). Treatments, especially by immune checkpoint blockade, and patient survival were analysed.

Results: Seven patients with primary pulmonary mass (four men and three women) with a mean age of 42 years (range, 23–74) who were diagnosed with NMC according to NUT immunohistochemistry staining were included for analysis. One patient had a rare fusion of CHRM5-NUTM1 by tumour sequencing. A wide range of TMB (1.75–73.81 mutations/Mbp) was observed. The initial treatments included chemotherapy (5/7, 71.4%), surgery (1/7, 14.3%), and radiotherapy (1/7, 14.3%). Five patients (5/7, 71.4%) received ICIs (programmed cell death protein 1 [PD1]/programmed cell death ligand 1 [PDL1] monoclonal antibody) as second- or higher-line treatments. The median overall survival (OS) was 4.1 months (range, 1.5–26.7 months).

Conclusions: Patients with primary pulmonary NMC have a poor prognosis and chemotherapy is often preferred. Checkpoint immunotherapy is a good option as the second- or higher-line treatment. TMB seems to be not associated with OS.

Introduction

NUT midline carcinoma (NMC) is a rare, highly aggressive, and poorly differentiated squamous cell carcinoma genetically characterised by a NUT midline carcinoma family member 1 (NUTM1) gene rearrangement on chromosomal 15q14. The main fusion partner is bromodomain-containing protein 4 (BRD4) on chromosome 19p13.1, which results in the BRD4-NUT oncogene driven by the BRD4 promoter. The less common translocation partners include BRD3 and nuclear receptor binding SET domain protein 3 (NSD3)^{1–3}. The BRD-NUT fusion protein causes epigenetic reprogramming and loss of cell differentiation, which results in the relatively consistent phenotype and function of NMC⁴. NMC arises from many organs, mainly midline organs such as the head, neck, and thorax, and usually has widespread metastases when diagnosed⁵. Most patients have advanced stages of the disease and progress rapidly to death, with a median overall survival (OS) of 6.7 months and 2-year progression-free survival (PFS) rate of 9%⁶.

Analysis of the largest cohort of NMC patients (141 patients) showed that 50% had primary tumours of thoracic origin; however, the proportion of primary lung NMC was unknown⁷. Another cohort of 138 NMC cases reported a lung incidence of 34%⁸. A large case series of primary lung NMC summarizing detailed clinical and pathological courses reported only one (0.6%) case among 166 lung biopsy specimens lacking glandular differentiation⁹.

The histological morphology of NMC is unique but not specific. Abrupt squamous differentiation helps to distinguish NMC from undifferentiated tumours; however, it is also present in some squamous cell carcinoma^{5,10,11}. Immunohistochemistry (IHC) using a monoclonal antibody to NUT, with extremely high specificity (100%) and sensitivity (87%), can be a cost-effective and rapid diagnosis approach¹². In addition, IHC often shows expression of keratin and p40/p63 and, less often, of thyroid transcription factor 1 (TTF-1), synaptophysin, and CD56⁹. Other diagnosis approaches for detecting the gene fusion (BRD4-NUT) include fluorescence in situ hybridization (FISH), reverse transcriptase-polymerase chain reaction (RT-PCR), and next-generation sequencing (NGS)^{1,13–15}. Whole-exome sequencing (WES) is an NGS-based approach that can be used to measure tumour mutational burden (TMB) and gene mutations in lung cancer as well as BRD4-NUT gene fusion^{16–18}.

There is no standard management for primary lung NMC. Chemotherapy seems to be ineffective⁶. Surgical resection and initial radiotherapy (RT) may prolong patient PFS and OS^{6,19}. However, surgical inaccessibility often leads to dismal PFS and OS in patients with advanced disease. Bromodomain and extra-terminal motif (BET) inhibitors (BETi) competitively inhibit the binding of BRD4 to chromatin NUTM1, which depletes BRD4-NUT from chromatin and induces rapid growth arrest and terminal differentiation of NMC cells *in vivo* and *in vitro*. NMC patients with multiple-line treatment failure still benefit from BETi, suggesting that targeted inhibition of BRD-NUT oncogenes is a promising treatment^{5,20,21}. Unfortunately, BETi is not available in China. Herein, we retrospectively analysed the clinicopathologic characteristics and imaging of seven patients with primary pulmonary NMC identified in the pathology records between January 2015 and December 2018. WES was performed on available specimens to determine the TMB, gene mutations, and rare fusions of lung NMC. The survival outcomes of concurrent chemoradiotherapy and immunotherapy were also analysed.

Patients And Methods

Patients

We searched the pathological records of the First Affiliated Hospital of Guangzhou Medical University for cases of primary lung NUT cancer diagnosed by IHC between January 2015 and December 2018 using the keywords “middle line cancer” and “NUT carcinoma”. Tumours considered to arise at extrapulmonary sites were excluded. Seven cases diagnosed with primary pulmonary NMC were identified at our clinical centre. Paraffin-embedded tissues for all cases were available for FISH. The detailed clinical and pathological data for all cases were obtained from their electronic medical records.

Imaging examinations

Two independent radiologists reviewed the radiological findings, including images and reports at the time of diagnosis. Chest digital radiography (DR) and computed tomography (CT) scans of the patients were available. Additional imaging studies, including abdominal CT, bone scintigraphy, 18F fluorodeoxyglucose (FDG) positron emission tomography (PET)/CT, head CT, and brain magnetic resonance (MR) imaging, were also reviewed if available. Chest CT scans were mainly focused on assessing the location and characteristics of the lung lesion and related pulmonary parenchymal abnormalities, lymphadenopathy, pleural and skeletal abnormalities, and involvement of the contralateral lung. PET/CT and other imaging studies were reviewed to identify the involvement of extra-thoracic sites. Subsequent radiological results were used to assess therapeutic efficacy and metastatic sites.

Immunohistochemistry (IHC)

IHC analysis of the NMC tissues was performed on 4- μ m thick formalin-fixed paraffin-embedded (FFPE) sections. Slides were heat-mediated and antigen-repaired in citrate buffers (pH 6) and then incubated with primary rabbit monoclonal anti-NUT antibody (ab122649) (Abeam, Cambridge, MA) and visualised by Bond Polymer Refine Detection (Leica Microsystems, Buffalo Grove, IL). Two or more independent pathologists interpreted the final visualised NUT IHC staining. Intense spotted nuclear staining in the nuclei greater than 50% was considered interpretable.

Fluorescence in situ hybridization (FISH)

A two-colour separation FISH assay was performed on 4- μ m thick FFPE tissue sections to confirm chromosomal disruption of the NUTM1 gene. The NUTM1 gene on 15q14 was probed separately using RH54191 (211KB, green) and SHGC-110339 (306KB, red) (Ambiping [LBP], Guangzhou, China). Positive slides were defined as those with greater than 80% hybridization efficiency in the four regions (200 cells/area) of the FFPE sections.

Next-generation sequencing (NGS)

FFPE DNA extraction was performed using a QIAamp DNA Mini Kit (Qiagen, Hilden, German) and quantified by Qubit 2.0 Fluorometer (Invitrogen, Carlsbad, CA, USA). DNA libraries were constructed using the SureSelectXT Human All Exon V5 (Agilent Laboratories, Santa-Clara, CA) and the SureSelectXT reagent kit (Agilent Laboratories, Santa-Clara, CA). DNA fragmentation, purification, and in-solution hybrid selection were performed according to the protocol from WuXi NextCODE Co., Ltd (Shanghai, China). The DNA libraries were subjected to quality inspection by agarose gel electrophoresis, Qubit quantification, and 2100 Bioanalyzer fragment length determination. Sequencing was performed on a HiSeq Sequencing System (Illumina Inc., San Diego, CA). Data analysis was performed according to Illumina's standard protocol. For patients without specimens for WES, we reviewed large panel sequencing (aka, targeted region sequencing [TRS]) (Burning Rock Biotech, Guangzhou, China) reports containing 295 target genes and small panel sequencing ([Beijing Genomics Institute, Beijing, China](#)) reports containing 11 target genes (epidermal growth factor receptor [*EGFR*]; KRAS proto-oncogene, GTPase [*KRAS*]; B-Raf proto-oncogene, serine/threonine kinase [*BRAF*]; Erb-B2 receptor tyrosine kinase 2 [*ERBB2*]; discoidin domain receptor tyrosine kinase 2 [*DDR2*]; MET proto-oncogene, receptor tyrosine kinase [*MET*]; phosphatidylinositol-4,5-bisphosphate 3-kinase catalytic subunit alpha [*PIK3CA*], NRAS proto-oncogene, GTPase [*NRAS*]; ALK receptor tyrosine kinase [*ALK*], ROS proto-oncogene 1, receptor tyrosine kinase [*ROS1*]; and ret proto-oncogene [*RET*]) at the time of their initial diagnosis.

Results

Clinical features of NMC patients of the lung

This study evaluated seven patients (four men and three women) with a mean age of 42 years (range, 23–74). The median follow-up duration from symptom onset to the last oncology visit was 4.1 months (range, 1.5–26.7 months). The clinical features of the patients are described in Table 1. The predominant clinical manifestations were cough (n=7), dyspnoea (n=4), other symptoms including chest pain and fever (n=2), and haemoptysis (n=1). Four cases (all males) had a history of smoking. All patients were previously healthy except for Case 1, with a history of chondrosarcoma. All patients had advanced-stage disease at the time of diagnosis and had Eastern Cooperative Oncology Group (ECOG) performance status (PS) scores between 1 and 2. Epstein–Barr virus (EBV) tests were negative in all patients.

Imaging examination findings

The radiographic features of the seven patients are detailed in Table 2. Chest DR mainly showed irregular bands with unclear boundaries, shadows of uniform density with blurred boundaries, and enlarged hilar lymph nodes. Chest plain CT scans revealed irregular low-density masses, whereas enhanced CT scans showed uneven enhancement of the masses. The lesions were large, with a longest diameter of 5–12.7 cm and were mostly located in the right lung. Four of the five of primary pulmonary lesions were centrally located. Lesions invaded the ipsilateral lung and fused with the ipsilateral and mediastinal lymph nodes. Two patients had small or limited pleural effusion. Patients with primary tracheal lesions showed no disease in the thoracic cavity or lungs except for hilar lymphadenopathy. Regional infiltrating lymph nodes were detectable in all cases. Strong FDG-avidity with SUV_{max} of 10.6–18.6 was observed in 3 patients using PET-CT. Case 5 had IHC positivity in the left mass, with a different SUV in the right lung, was considered to be metastatic. PET-CT showed bone metastases in two patients at the time of diagnosis and CT showed bone metastases in Case 6 before immunotherapy. All cases were negative for brain metastases (five by brain MR and two by brain CT).

Histological features

The pathological characteristics are shown in Table 3. Two cases were diagnosed with mucinous epithelial carcinoma and squamous cell carcinoma, respectively, and were re-diagnosed as NMC after IHC for NUT. Surgical specimens from Case 1 showed cancerous tissue metastasis in the lungs, bronchus infiltrates, and visceral and parietal pleura involvement. Cytological morphological features included cancer cells with round, elliptical, or irregular nuclei in a nested arrangement. Nuclear fission and prominent nucleoli were observed in the nucleus. The cytoplasm was abundant and red- or light-stained. One case showed small blue, round cells with a partially extruded deformation and an irregular nucleus accompanied by significant neutrophil infiltration, hyperplastic fibrous tissue, and dilated blood vessels. In Case 6, keratinised bead formation was observed in poorly differentiated tumours. IHC showed that all specimens were positive for NUT and CK, of which six were positive for P63/P40, five were positive for Ki-67 (40 to 70%), and two were positive for TTF-1 and CD5/6. Most patients were negative for Napsin A and CgA/Syn. Among the seven patients whose specimens were analysed by FISH, those from Case 2 could not be stained and only Case 7 showed positive results.

NGS

The tumour sequencing results are summarised in Table 4 and shown in Figure 1. A total of five FFPE specimens and two blood samples from five patients were submitted for WES. In the NGS-QC assessment of tissue specimens, only Case 2 did not meet the criteria for conducting WES. Among patient samples submitted for WES, the DNA degradation of all blood samples and the specimen from Case 7 were grade A and the remaining samples were grade B. Although other specimens showed a higher TMB, no fusion partner of NUTM1 was found. Only Case 7 showed a lower TMB and a rare CHRM5-NUTM1 (intron1-5UTR, 12.47%) fusion. Forty-two genes were detected in at least three samples (Figure 1), and ataxin 3 (*ATXN3*) and zinc finger protein 429 [*ZNF429*] mutations were detected in all samples. Functional enrichment analysis (Go/KEGG analysis) of the genes mutated at high frequency did not reveal significantly enriched cancer-associated pathways. Among the patients without WES, only Case 2 had a TRS report at the time of initial diagnosis. The TRS report of Case 5 showed high TMB and an exon 6 nonsense mutation in phosphatase and tensin homolog (*PTEN*) with an allele fraction of 70.64%. The small-panel TRS reports showed an *EGFR* exon 19 deletion in Case 2 and a phosphoinositide-3-kinase regulatory subunit 1 (*PIK3R1*) p.I29L mutation with an allele fraction of 70.64%.

Treatments and outcomes

Treatments and survival outcomes of the seven patients are shown both in Table 5 and Figure 2. After confirmed diagnosis, 5 patients received chemotherapy, and another two patients received surgery and radiotherapy, respectively. A total of 5 patients received immune checkpoint inhibitors (anti-PD1/PDL1 monoclonal antibody) as the second or above-line treatments. The median OS was 4.1 months (range, 1.5–26.7 months). Case 1 was administered atezolizumab after surgery, but died of severe postoperative complications. Cases 3 and 5 were administered nivolumab and pembrolizumab, respectively. Case 5 had clinical response to PD-1 inhibitor, with an OS of 19.5 months, while case 3 seemed to fail to benefit from immunotherapy, with just an OS of 3 months. Another 2 patients, case 6 and case 7 had long OS of more than 1 year (26.7 and 12 months, respectively). Interestingly, patients with tracheal masses (case 6 and case 7) had long PFS when receiving immunotherapy as second- or third-line treatments. Case 6 obtained a partial remission for 18 months after 4 months of concurrent chemoradiotherapy, but Case 7 did not benefit from chemotherapy. Moreover, they had much longer OS than the patients with pulmonary masses. Except case 2, the median OS (mOS) in patients with pulmonary masses was 2.75 months (range 1.5–4.1 months).

Discussion

Descriptions of primary pulmonary NMC are rare and have only been reported in a few case reports and case series; thus, it is necessary to summarise the clinical features and treatment of this entity. Herein, we summarised the clinical and pathological processes of seven patients with primary pulmonary NMC and explored the efficacy of different treatment options. Furthermore, WES was used to explore the TMB, gene fusions, and potential coexisting mutations. We also explored the relationship between TMB and immunotherapy efficacy.

The median ages of diagnosis for patients with lung cancer and NMC overall were 70 and 24 years, respectively^{7,22}, while the median age of this group of patients was 31 years (mean 42 years). All patients were diagnosed in an advanced stage with a poor PS score. Before diagnosis, all patients complained of a cough lasting for more than a month and some patients had difficulty breathing, chest pain, fever, or haemoptysis. Four patients had a significant smoking history while three patients had no or negligible tobacco exposure. Consistent with previous studies, all patients had no EBV exposure, suggesting that EBV was not associated with NMC⁵. No longer restricted to paediatric patients and midline structures, with the development of diagnostic techniques, this entity has been reported in patients of all ages (0–81.7 years) and in non-midline structures¹⁹. Therefore, regardless of the primary lung mass in young or elderly patients, even those without a smoking history, NMC should always be included in the differential diagnosis of malignant lung tumours when the clinical course appears to be aggressive.

Similar to the results reported by Lynette, the imaging results lacked specificity but had some distinct features⁹. Chest CT showed a large primary pulmonary mass (diameter ≥ 5 cm) fused with the hilar and mediastinal lymph nodes, with obstructive atelectasis and ipsilateral pleural involvement, while the contralateral lungs were essentially unaffected. Furthermore, local invasion involved the oesophagus and back, with distant metastases mainly involving the adrenal glands and bone. In our study, bone metastases were the most common (3/7) extrathoracic metastases assessed by CT and PET/CT. Brain metastases were most common site in lung cancer compared to other cancers with cumulative 1-years incidence rates of 3.0% in patients with Stage III non-small cell lung cancer (NSCLC) and 10.8% in patients with Stage IV NSCLC^{23,24}. Brain metastases from lung NMC have not been reported and it is often believed that the tumours progress too rapidly to cause brain metastasis. Consistent with previous studies, no brain metastases were observed by brain CT or MR, including in the three patients who survived for more than 1 year.

The cytmorphology of NMC originating in the lungs and other sites has been extensively described^{5,9,25}. The histological manifestations of this entity can be confused with other high-grade lung malignancies and lead to the misdiagnosis of NMC⁹. In our series, two patients were initially diagnosed with mucinous epithelial carcinoma and squamous cell carcinoma before undergoing NUT IHC. Therefore, the possibility of NMC lung cancer cannot be ruled out in cases manifesting as other poorly differentiated tumours. Consistent with previous studies, cases with pulmonary NMC mainly expressed keratin, P63, and/or P40 in IHC, which suggests that NMC cells are derived from squamous cell carcinoma^{9,25,26}. Two patients (Cases 2 and 7) were positive for TTF-1 expression, which favoured the diagnosis of lung adenocarcinoma²⁷. The significance of TTF-1 expression in this entity is unclear.

Four patients in our series underwent WES due to fewer specimens and unqualified quality assessment. Among them, only Case 7 (with the lowest TMB) was confirmed to have a rare fusion of CHRM5-NUTM1 (intron1-5UTR, 12.47%). We did not identify a NUTM1 fusion partner in the remaining three patients with high TMB. This may be caused by the significant limitations of WES as it does not capture intronic regions where fusion breakpoints often occur²⁸. In addition, samples from three patients with high TMB had significant DNA degradation, which may have led to false-positive mutations, resulting in significantly higher TMB. ATXN3 and ZNF429 are co-mutated genes detected in all samples but were not found to be associated with cancer pathways in functional enrichment analysis. In short, while WES can be used to detect the fusion partners of *NUTM1*, it has limitations and specimen preservation significantly impacts TMB detection.

The reported mOS of the largest series of NMCs originating from all sites was 6.7 months⁶. In our series, except Case 5, patients with lung masses died of the disease within 5 months despite receiving multiple treatments. The mOS of patients with lung masses was only 2.75 months, while that of patients with tracheal masses was more than 1 year. These findings suggest that NMC patients with tracheal masses have a longer OS than that in patients with lung masses.

There is currently no standard protocol for the treatment of primary pulmonary NMC, and exploration of effective treatment options is urgently needed. Although surgery is an effective early-stage primary pulmonary NMC, it may not prolong survival in advanced disease. In our series, Case 1 underwent surgery but eventually died of surgical complications. The patients can benefit from BETi even after multi-line treatments, but the accessibility of the drug limits its application²¹. Therefore, chemotherapy or RT is inevitable in patients with advanced disease. Consistent with previous studies, chemotherapy did not significantly prolong PFS and OS in the patients in this study, whereas concurrent chemoradiotherapy significantly prolonged the OS in Case 6.⁶ Therefore, concurrent chemoradiotherapy may play an important role in prolonging patient survival.

Rapid squamous differentiation caused by knockdown of NUT fusion oncogenes in NMC cell lines suggests that NMCs are derived from squamous cells²⁹. PD-1/PD-L1 inhibitors prolong OS in NSCLC patients and, therefore, may be effective against primary pulmonary NMC³⁰. Immunotherapy is more effective in patients with high TMB and/or PD-L1 expression^{31,32}. In the present study, immunotherapy was received by five patients. In the patients with pulmonary masses, only Case 5 received RT as a first-line treatment and showed significant efficacy, with an OS of 19.5 months. In contrast, Case 3 received chemotherapy as a first-line treatment but had a very poor prognosis. Although Case 1 had high TMB and received immunotherapy, he died of severe postoperative complications one month after surgery. The high TMB may better explain the long survival of Case 2, who was administered immunotherapy. However, given the small number of cases and the long survival time of patients with primary tracheal tumours (case 6 and case 7), it is difficult to prove that high TMB predicts better immunotherapy outcome in these patients. RT plus immunotherapy may prolong survival in NMC patients. After receiving RT, Case 5 was administered with pembrolizumab and obtained prolonged OS of 19.5 months. RT may activate noninflamed tumour toward a more inflamed tumour microenvironment (TME)³³. Moreover, RT can lead to increased tumor antigen release, improved antigen presentation, upregulated PD1 expression and increased CD8/CD4 ratio in TME. Pembrolizumab by blocking PD1 further enhances immune attack on tumour. Despite benefit of RT in prolonging OS, radiation dose-escalation should be performed cautiously because of the potentially serious complications. Moderate-dose delivering and dose optimization are suggested to improve RT safety³⁴.

Our study detailed the clinical and pathological features of lung NC and treatment experience and explored the diagnosis of WES in NC. Our case series summarised the largest number of patients administered checkpoint immunotherapy in lung NC and explored the efficacy of immunotherapy. The results suggested that immunotherapy can benefit patients with these deadly tumours. However, our study has certain limitations. This retrospective study of rare lung NC included a limited number of patients. The initial diagnosis of all patients was based on positive NUT-IHC results and the commercial probe did not detect the presence of NUT rupture in all patients. Based on these limitations, the results of exploration of immunotherapy in lung NC remain controversial. More studies on lung NC are needed to confirm our findings.

Conclusions

The results of this study showed the characteristic diagnostic features of patients with primary pulmonary NMC, including poor PS score at initial diagnosis; large unilateral lesions involving the lung, pleural, and mediastinal lymph nodes; and of keratin, p63, or p40 expression in the primary tumour. Smoking and viral infections were not significantly associated with disease. Tumours with these clinicopathological and radiographic characteristics should be screened by NUT IHC and further assessment of fusion partners by FISH and WES can be used to identify rare fusion partners. Although NMC of the lung is rapidly lethal, patients with tracheal masses survive significantly longer than those with lung masses. NMC is a disease with dismal prognosis where conventional treatments of surgery and chemotherapy seem to fail though some responses and prolongation of OS were seen in patients receiving immunotherapy and RT.

Declarations

Funding

This work was supported by Wu Jieping Fund-Ministry of Health Project (320.6750.18125), State Key Laboratory of Respiratory Disease-The Independent project (SKLRD-QN-201720), State Key Laboratory of Respiratory Disease-The open project (SKLRD-OP-2018011) and Guangdong High Level University Clinical Cultivation Project (2017-21020)

Authors' contributions

XHX, SYL and CZZ contributed to the preclinical study design and concept. XHX, LQW and YYQ conducted preclinical experiments and acquired data. ZHX, ML and JXZ analyzed and interpreted data. MOY, JL, YYG and SYL contributed with administrative, technical, or material support. CZZ supervised the study. XHX, and CZZ wrote, reviewed and edited the manuscript. All authors read and approved the final manuscript.

Acknowledgements

Not applicable.

Availability of data and materials

Identifying patient information must remain confidential; however, additional data may be available upon reasonable request at the discretion of the corresponding author.

Ethics approval and consent to participate

The present study was conducted in accordance with all accepted standard for the ethical conduct of human subject's research.

Competing interests

The authors have declared no conflicts of interest.

Consent for publication

Not applicable.

Author details

Not applicable.

Abbreviations

ALK: ALK receptor tyrosine kinase; ATXN3: ataxin 3; BETi: Bromodomain and extra-terminal motif inhibitors; BRAF: B-Raf proto-oncogene, serine/threonine kinase; BRD4: bromodomain-containing protein 4; CT: computed tomography; DDR2: discoidin domain receptor tyrosine kinase 2; DR: digital radiography; EBV: Epstein–Barr virus; ECOG: Eastern Cooperative Oncology Group; EGFR: epidermal growth factor receptor; ERBB2: Erb-B2 receptor tyrosine kinase 2; FDG: 18F fluorodeoxyglucose; FFPE: formalin-fixed paraffin-embedded; FISH: fluorescence in situ hybridization; ICIs: immune checkpoint inhibitors; IHC: immunohistochemistry; KRAS: KRAS proto-oncogene, GTPase; MET: MET proto-oncogene, receptor tyrosine kinase; MR: magnetic resonance; NMC: NUT midline carcinoma; NGS: next-generation sequencing; NRAS: NRAS proto-oncogene, GTPase; NSCLC: non-small cell lung cancer; NSD3: nuclear receptor binding SET domain protein 3; NUTM1: NUT midline carcinoma family member 1; OS: overall survival; PD1: programmed cell death protein 1; PDL1: programmed cell death ligand 1; PET: positron emission tomography; PFS: progression-free survival; PIK3CA: phosphatidylinositol-4,5-bisphosphate 3-kinase catalytic subunit alpha; PIK3R1: phosphoinositide-3-kinase regulatory subunit 1; PS: performance status; PTEN: phosphatase and tensin homolog; RET: ret proto-oncogene; ROS1: ROS proto-oncogene 1, receptor tyrosine kinase; RT: radiotherapy; RT-PCR: reverse transcriptase-polymerase chain reaction; TMB: tumour mutational burden; TME: tumour microenvironment; TRS: targeted region sequencing; TTF-1: thyroid transcription factor 1; WES: whole-exome sequencing; ZNF429: zinc finger protein 429

References

- French CA, Kutok JL, Faquin WC, Toretsky JA, Antonescu CR, Griffin CA, et al. Midline carcinoma of children and young adults with NUT rearrangement. *J Clin Oncol*. 2004; 22:4135-9.
- French CA, Miyoshi I, Kubonishi I, Grier HE, Perez-Atayde AR, Fletcher JA. BRD4-NUT fusion oncogene: a novel mechanism in aggressive carcinoma. *Cancer Res*. 2003; 63:304-7.
- French CA, Rahman S, Walsh EM, Kühnle S, Grayson AR, Lemieux ME, et al. NSD3-NUT fusion oncoprotein in NUT midline carcinoma: Implications for a novel oncogenic mechanism. *Cancer Discovery*. 2014; 4:929-941.
- French CA, Ramirez CL, Kolmakova J, Hickman TT, Cameron MJ, Thyne ME et al. BRD-NUT oncoproteins: a family of closely related nuclear proteins that block epithelial differentiation and maintain the growth of carcinoma cells. *Oncogene*. 2008; 27:2237-42.
- French CA. NUT Carcinoma: Clinicopathologic features, pathogenesis, and treatment. *Pathology International*, 2018; 68:583-595.
- Bauer DE, Mitchell CM, Strait KM, Lathan CS, Stelow EB, Lüer SC et al. Clinicopathologic features and long-term outcomes of NUT midline carcinoma. *Clinical Cancer Research*, 2012; 18:5773-5779.

7. Grace Chau N, Ma C, Danga K. A novel prognostic risk classification model for NUT midline carcinoma: a largest cohort analysis from the NMC registry. *Journal of Clinical Oncology*, 2018; 36:6085-6085.
8. Lage G, Shekhovtsova M, Wen X. NUT carcinoma: A report of two cases and review of the literature. *Virchows Archiv*, 2018; 473:s111-s112.
9. Sholl LM, Nishino M, Pokharel S, Mari MK, French CA, Janne PA, et al. Primary pulmonary NUT midline carcinoma: Clinical, radiographic, and pathologic characterizations. *Journal of Thoracic Oncology*, 2015; 10:951-959.
10. El-Mofty SK. HPV-related squamous cell carcinoma variants in the head and neck. *Head Neck Pathol*, 2012; 6 Suppl 1:S55-62.
11. Thompson LDR. Squamous cell carcinoma variants of the head and neck. *Current Diagnostic Pathology*, 2003; 9:384-396.
12. Haack H, Johnson LA, Fry CJ, Katherine C, Polakiewicz RD, Stelow EB et al. Diagnosis of NUT midline carcinoma using a NUT-specific monoclonal antibody. *American Journal of Surgical Pathology*, 2009; 33:984-991.
13. Tanaka M, Kato K, Gomi K, Mariko Y, Tetsu N, Noriko A, et al. NUT midline carcinoma: Report of 2 cases suggestive of pulmonary origin. *American Journal of Surgical Pathology*, 2012; 36:381-388.
14. Alekseyenko AA, Walsh EM, Zee BM, Pakozdi T, Hsi P, Lemieux ME, et al. Ectopic protein interactions within BRD4-chromatin complexes drive oncogenic megadomain formation in NUT midline carcinoma. *Proceedings of the National Academy of Sciences of the United States of America*, 2017; 114:E4184-E4192.
15. Gatalica Z, Swensen J, Stevens TM. NUTM1 gene rearranged neoplasia. *Laboratory Investigation*, 2018; 98:698-699.
16. Choi M, Kadara H, Zhang J, Cuentas EP, Canales JR, Gaffney SG, et al. Mutation profiles in early-stage lung squamous cell carcinoma with clinical follow-up and correlation with markers of immune function. *Ann Oncol*, 2017; 28:83-89.
17. Kadara H, Choi M, Zhang J, Cuentas EP, Canales JR, Gaffney SG, et al. Whole-exome sequencing and immune profiling of early-stage lung adenocarcinoma with fully annotated clinical follow-up. *Ann Oncol*, 2017; 28:75-82.
18. Mao N, Liao Z, Wu J, Liang K, Wang SF, Qin SM, et al. Diagnosis of NUT carcinoma of lung origin by next-generation sequencing: case report and review of the literature. *Cancer Biol Ther*, 2019; 20:150-156.
19. Chau NG, Hurwitz S, Mitchell CM, Aserlind A, Grunfeld N, Kaplan L, et al. Intensive treatment and survival outcomes in NUT midline carcinoma of the head and neck. *Cancer*, 2016; 122:3632-3640.
20. Alekseyenko AA, Walsh EM, Wang X, Grayson AR, Hsi PT, Kharchenko PV, et al. The oncogenic BRD4-NUT chromatin regulator drives aberrant transcription within large topological domains. *Genes and Development*, 2015; 29:1507-1523.
21. Stathis A, Zucca E, Bekradda M, Gomez-Roca C, Delord JP, De LM, et al. Clinical response of carcinomas harboring the BRD4–NUT oncoprotein to the targeted bromodomain inhibitor OTX015/MK-8628. *Cancer Discovery*, 2016; 6:492-500.
22. Howlader N, Noone A, Krapcho M. SEER Cancer Statistics Review, 1975-2016, National Cancer Institute. Bethesda, MD, https://seer.cancer.gov/csr/1975_2016/, based on November 2018 SEER data submission, posted to the SEER web site, April 2019.
23. Barnholtz-Sloan JS, Sloan AE, Davis FG, Vigneau FD, Ping L, Sawaya RE. Incidence proportions of brain metastases in patients diagnosed (1973 to 2001) in the Metropolitan Detroit Cancer Surveillance System. *J Clin Oncol*, 2004; 22:2865-72.
24. Schouten LJ, Rutten J, Huvveneers HA, Albert T. Incidence of brain metastases in a cohort of patients with carcinoma of the breast, colon, kidney, and lung and melanoma. *Cancer*, 2002; 94:2698-705.
25. Evans AG, French CA, Cameron MJ, Christopher DM, Jackman DM, Lathan CS, et al. Pathologic characteristics of nut midline carcinoma arising in the mediastinum. *American Journal of Surgical Pathology*, 2012; 36:1222-1227.
26. Parikh SA, French CA, Costello BA, Marks RS, Dronca RS, Nerby CL, et al. NUT midline carcinoma: An aggressive intrathoracic neoplasm. *Journal of Thoracic Oncology*, 2013; 8:1335-1338.
27. Schilsky JB, Ni A, Ahn L, Datta S, Travis WD, Kris MG, et al. Prognostic impact of TTF-1 expression in patients with stage IV lung adenocarcinomas. *Lung Cancer*, 2017; 108:205-211.
28. Van Allen EM, Wagle N, Stojanov P, Perrin DL, Kristian C, Sara M, et al. Whole-exome sequencing and clinical interpretation of formalin-fixed, paraffin-embedded tumor samples to guide precision cancer medicine. *Nat Med*, 2014; 20:682-8.
29. Grayson AR, Walsh EM, Cameron MJ, Godec J, Ashworth T, Ambrose JM, et al. MYC, a downstream target of BRD-NUT, is necessary and sufficient for the blockade of differentiation in NUT midline carcinoma. *Oncogene*, 2014; 33:1736-1742.
30. Reck M, Rodriguez-Abreu D, Robinson AG, Hui R, Csősz Tibor, Fülöp A, et al. Updated Analysis of KEYNOTE-024: Pembrolizumab Versus Platinum-Based Chemotherapy for Advanced Non-Small-Cell Lung Cancer With PD-L1 Tumor Proportion Score of 50% or Greater. *J Clin Oncol*, 2019; 37:537-546.
31. Rizvi H, Sanchez-Vega F, La K, Jonsson P, Halpenny D, Plodkowski A, et al. Molecular Determinants of Response to Anti-Programmed Cell Death (PD)-1 and Anti-Programmed Death-Ligand 1 (PD-L1) Blockade in Patients With Non-Small-Cell Lung Cancer Profiled With Targeted Next-Generation Sequencing. *J Clin Oncol*, 2018; 36:633-641.
32. Goodman AM, Kato S, Bazhenova L. Tumor Mutational Burden as an Independent Predictor of Response to Immunotherapy in Diverse Cancers. *Mol Cancer Ther*, 2017; 16:2598-2608.
33. Theelen WSME, Peulen HMU, Lalezari F, van der Noort V, de Vries JF, Aerts JGJV, et al. Effect of Pembrolizumab After Stereotactic Body Radiotherapy vs Pembrolizumab Alone on Tumor Response in Patients With Advanced Non-Small Cell Lung Cancer: Results of the PEMBRO-RT Phase 2 Randomized Clinical Trial. *JAMA Oncol*, 2019; 5:1276-1282.
34. Rim CH, Kim Y, Kim CY, Yoon WS, Yang DS. Is stereotactic body radiotherapy for ultra-central lung tumor a feasible option? A systemic review and meta-analysis. *Int J Radiat Biol*, 2019; 95:329-337.

Tables

Table 1. Clinical features of seven patients with primary pulmonary NUT midline carcinoma (NMC)

Patients	Age (years)	Sex	Symptoms (duration; months)	TNM staging	Smoking history	History of malignant tumour	ECOG PS	EBV HPV
1	23	M	Cough, fever, chest pain (1)	pT3N2M1b (IVa)	180-pack years	chondrosarcoma	2	- NA
2	53	M	Cough (3)	cT3N3M1b (IVa)	240-pack years	NA	1	- NA
3	30	F	Cough (2), gasping (0.5)	cT4N3M1b (IVa)	Never	NA	2	- NA
4	25	M	Cough, chest pain, fever, dyspnoea (1)	cT4N2M1a (IVa)	90-pack years	NA	2	- NA
5	74	M	Cough, haemoptysis (2)	cT3N3M1a (IVa)	360-pack years	NA	1	- NA
6	58	F	Cough, gasping (0.5)	cT4N3M0 (IIIC)	Never	NA	1	- NA
7	31	F	Cough (3), dyspnoea (2)	cT4N1M0 (IIIa)	Never	NA	2	- NA

-: negative; NA: data not available.

Table 2. Imaging findings

Patients	Site	Size (cm)	Lung	Pleura	Contralateral lung involvement	Lymphadenopathy	Extrathoracic SUV sites	SUV
1	RUL, Central	5.5×4.1	Post-obstructive atelectasis	Large effusion, Pleural nodules	Small right-sided effusion	Hilar(L), Mediastinal(B)	Bone	10.6
2	RUL, Central	5.4×3.7	Post-obstructive atelectasis	Small effusion	None	Supraclavicular(R), Hilar(R), Mediastinal(R)	Bone Adrenal gland	18.6
3	RLL, Central	4.7×4.7×4.7	Post-obstructive atelectasis	Medium pleural effusion	Small left-sided effusion	Supraclavicular(B), Hilar(B), Axillary(B) Mediastinal(B)	Bone	NA
4	RLL, Central	10×6.4×12.7	Intrapulmonary metastasis, Pulmonary vascular invasion	Large effusion, Pleural nodules	None	Hilar(R), Mediastinal(R)	Pericardium, NA back(R)	NA
5	LLL, RUL, Peripheral	2.8×2.0 5.3×4.8	None	None	Lung	Supraclavicular(R), Hilar(L), Mediastinal(L)	None	13.6 18.4
6	OT	4 cm long	None	None	None	Posterior tracheal Hilar(R), Mediastinal(B)	Oesophagus	NA
7	LT	3.0×3.1×3.1	None	None	None	Mediastinal(B)	None	NA

RLL, right lower lobe; RML, right middle lobe; RUL, right upper lobe; LUL, left upper lobe; LLL, left lower lobe; LT, lower trachea; OT, origin of trachea; NA, data not available; B, bilateral; R, right; L, left; SUV, standard uptake value.

Table 3. Pathological characteristics

Patients	NUT CK P63 P40 CD5/6 TTF1 NapsinA CgA/Syn Ki-67						Suggested diagnosis	Modified diagnosis	FISH
	+	+	+	+	ND	+	-	-	-
1	+	+	+	+	ND	+	-	-	50%+ mucinous epithelial carcinoma NMC
2	+	+	+	+	-	+	-	-	70%+ NMC
3	+	+	+	ND	-	-	ND	-	40%+ squamous cell carcinoma NMC
4	+	+	ND	-	ND	-	ND	-	70%+ NMC
5	+	+	+ (focal)	+ (focal)	-	-	-	-	ND NMC
6	+	+	+	+	ND	-	ND	-	ND NMC
7	+	+ (focal)	+	+	+	+	-	-	40%+ NMC

*ND, not done

Table 4. Tumour sequencing results

Patients	Tissue		WBC DNA degradation	OD value (ng/µL)	Qubit (ng/µL)	TMB	NUTM1-fusion	Mutations
1	Primary lung tissue	No	B	226	88	11.55	No	ATXN3 ZNF429
2	Primary lung tissue	No	C	9.533	1.4	unqualified	NA	EGFR exon 19 del #
4	Primary lung tissue	No	B	9.383	1.9	58.79	No	ATXN3 ZNF429
5	Primary lung tissue	Yes	NA	NA	NA	High*	No	PTEN*
6	Primary lung tissue	Yes	B	7.884	1.7	73.81	No	ATXN3 ZNF429
7	Primary lung tissue	Yes	A	306.3	145.5	1.75	CHRM5-NUTM1 ATXN3 ZNF429 PIK3R1 p.I29L#	

#Reported from small panel; *Reported from large panel

Table 5. Treatments and outcomes

Patients	Treatment1	PFS1	Treatment2	PFS2	Treatment3	PFS3	Treatment 4	PFS3	Treatment5	PFS4	Out
1	Surgery	1m	Atezo	2w	-	-	-	-	-	-	dea
2	TP	3'21d	Gefitinib	2w	Apatinib	1m	-	-	-	-	dea
3	TP	2'21d	T	1'21d	T+Nivo	1'21d	-	-	-	-	dea
4	TP	21d									dea
5	RT	1m	Pembro	7'21d±5m	Support care	13m	-	-	-	-	dea
6	Cet + DP + CCR	6'21d	Support care	18m	Pembro+Cet	4'21d	Pembro+oxaliplatin	1'21d	Support care	-	dea
7	DP+Cet	2'21d	G+T+Nivo Pembro+Nivo+GT	2w 2'14d	Nivo+Iri+P	21d	Pembro+CBP+R	3m	Support care	-	Aliv

TP, paclitaxel-albumin(T)+carboplatin; DP, docetaxel(D)+platinum; Cet, cetuximab; Nivo, nivolumab; CCR, concurrent chest radiotherapy(RT); Atezo, atezolizumab; Pembro, pembrolizumab; Iri, irinotecan

Figures

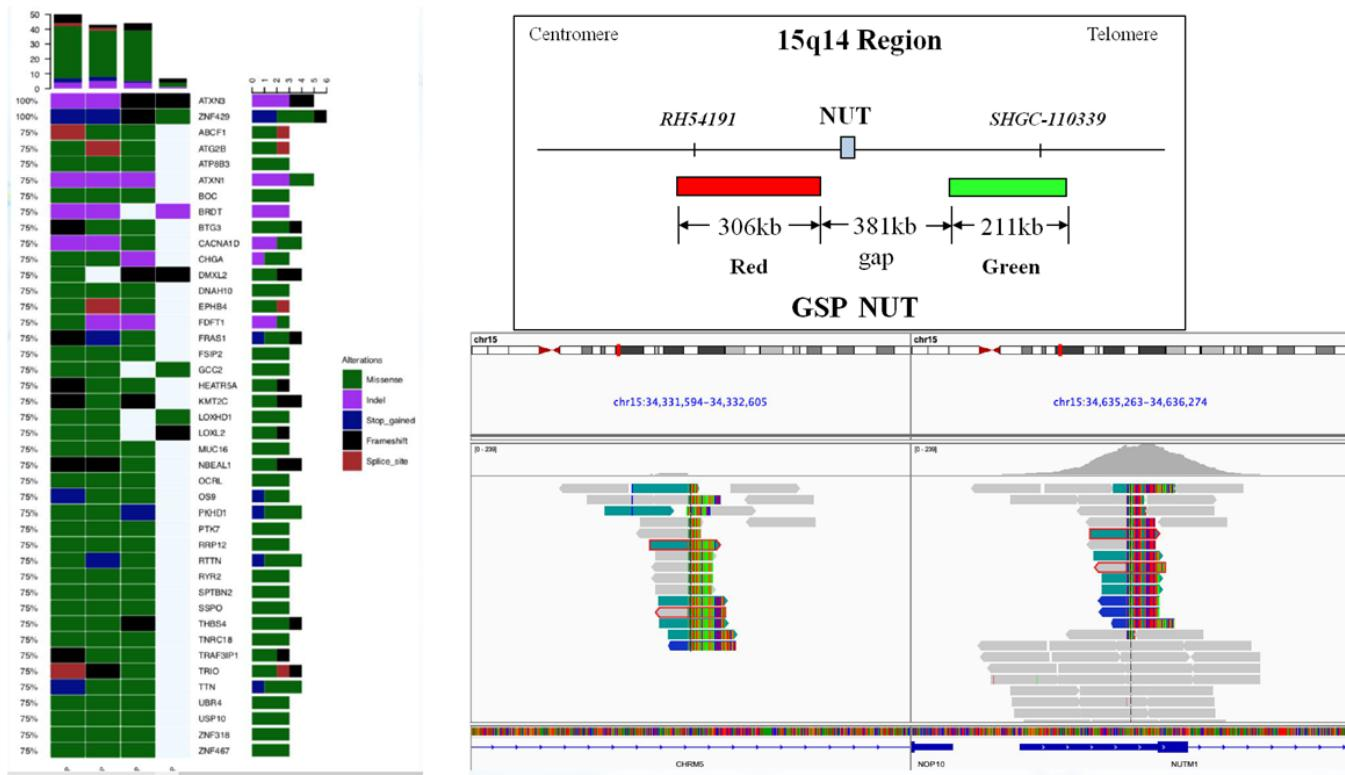

Figure 1

The tumour sequencing results.

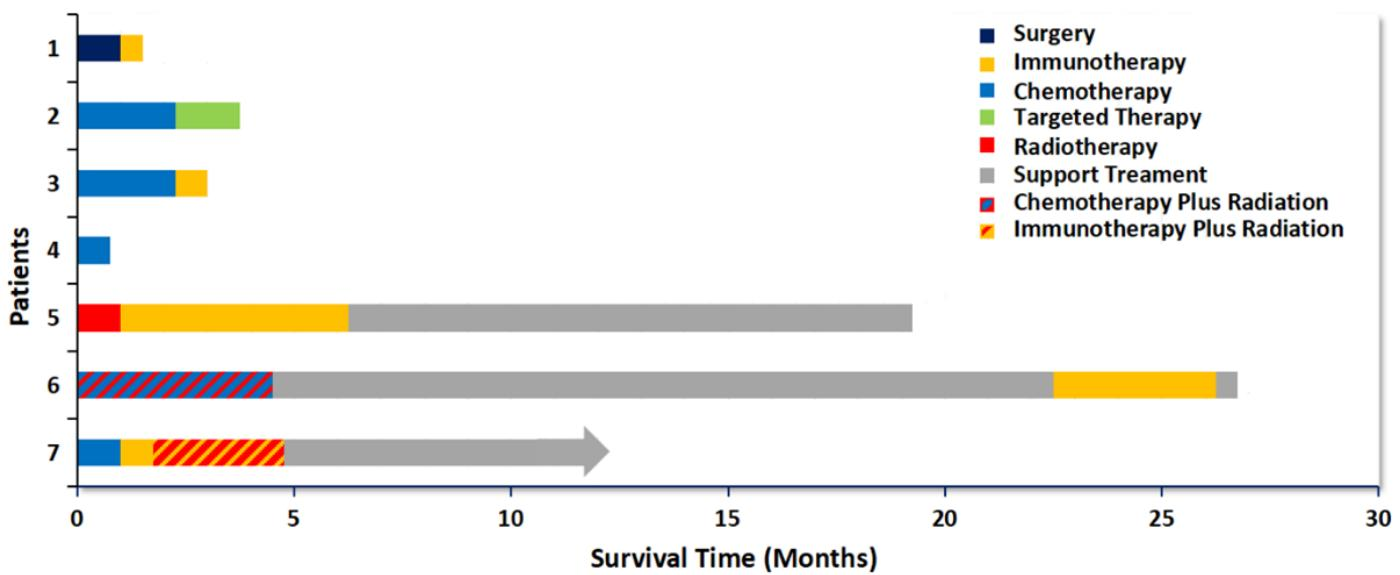

Figure 2

Treatments and survival outcomes of the seven patients.