

Functionnectome: a framework to analyse the contribution of brain circuits to fMRI

Michel Thiebaut de Schotten (✉ michel.thiebaut@gmail.com)

Institut des Maladies Neurodégénératives-UMR 5293 <https://orcid.org/0000-0002-0329-1814>

Victor Nozais

Institut des Maladies Neurodégénératives-UMR 5293

Stephanie Forkel

King's College London

Chris Foulon

University College London <https://orcid.org/0000-0002-7822-2653>

Laurent Petit

French National Centre for Scientific Research

Article

Keywords: functional neuroimaging, fMRI, Functionnectome, brain mapping

Posted Date: April 29th, 2021

DOI: <https://doi.org/10.21203/rs.3.rs-129060/v2>

License:     This work is licensed under a Creative Commons Attribution 4.0 International License.

[Read Full License](#)

Version of Record: A version of this preprint was published at Communications Biology on September 2nd, 2021. See the published version at <https://doi.org/10.1038/s42003-021-02530-2>.

Functionnectome: a framework to analyse the contribution of brain circuits to fMRI

Victor Nozais^{1,2*}, Stephanie J. Forkel^{1,2,3}, Chris Foulon⁴, Laurent Petit¹, Michel Thiebaut de Schotten^{1,2*}

¹*Groupe d'Imagerie Neurofonctionnelle, Institut des Maladies Neurodégénératives-UMR 5293, CNRS, CEA, University of Bordeaux, Bordeaux, France*

²*Brain Connectivity and Behaviour Laboratory, Sorbonne Universities, Paris, France*

³*Centre for Neuroimaging Sciences, Department of Neuroimaging, Institute of Psychiatry, Psychology and Neuroscience, King's College London, London, UK*

⁴*Institute of Neurology, UCL, London WC1N 3BG, UK*

*Corresponding authors: victor.nozais@gmail.com;
michel.thiebaut@gmail.com

Abstract

In recent years, the field of functional neuroimaging has moved away from a pure localisationist approach of isolated functional brain regions to a more integrated view of these regions within functional networks. However, the methods used to investigate functional networks rely on local signals in grey matter and are limited in identifying anatomical circuitries supporting the interaction between brain regions. Mapping the brain circuits mediating the functional signal between brain regions would propel our understanding of the brain's functional signatures and dysfunctions. We developed a novel method to unravel the relationship between brain circuits and functions: The Functionnectome. The Functionnectome combines the functional signal from fMRI with white matter circuits' anatomy to unlock and chart the first maps of functional white matter. To showcase this new method's versatility, we provide the first functional white matter maps revealing the joint contribution of connected areas to motor, working memory, and language functions. The Functionnectome comes with an open-source companion software and opens new avenues into studying functional networks by applying the method to already existing dataset and beyond task fMRI.

Introduction

Magnetic resonance imaging (MRI) has allowed peering inside the living human brain like never before ^{1,2}. In particular, functional MRI (fMRI) has allowed the investigation of the brain's dynamic activity and revealed its functional architecture by contrasting the involvement of regions during tasks ³.

While the classical fMRI approach was very fruitful ⁴, the field of functional neuroimaging has recently moved away from a pure localisationist view of activated brain regions towards an interactive network approach identified with functional ^{5,6}, and effective connectivity ⁷. Functional connectivity consists of the coordinated activity of distant brain regions. The resulting brain maps reveal functional networks across brain regions that work in synchrony. However, functional connectivity does not offer any information about the causal relationship between these regions. On the other hand, effective connectivity uses a directional interaction model between brain areas unmasking the modulatory effect some areas have on others within a functional cascade. These methods have demonstrated that the brain is functioning as an interconnected unity rather than a fractionated entity. Despite these advancements, both methods cannot identify the anatomical circuits supporting the interaction between brain regions. Knowing the underlying structural substrates would be crucial, for instance, when the interaction between regions is significant but is supported by an indirect anatomical network. This additional knowledge would have far-reaching implications on the functioning of the healthy brain and in the presence of brain damage. The brain's anatomical circuits support its functioning ^{8,9} and are responsible for behavioural and cognitive disorders when impaired ¹⁰⁻¹³. Historically, anatomical circuits have been explored in the human brain through post-mortem white matter dissection ¹⁴. Although dissections have enhanced our understanding of the physical connections between brain regions, their use remains limited to post mortem specimens and requires laborious and inherently destructive procedures.

Advances in MRI facilitated the study of the human brain's in-vivo circuits through diffusion-weighted imaging tractography¹⁵. This method measures water diffusion¹⁶, which mainly follows axons' direction, to reconstruct bundles of axons (i.e. pathways). When applied to the entire brain, whole-brain tractography can be computed and is commonly referred to as the structural connectome¹⁷. This non-invasive in-vivo method has been of tremendous help in mapping the anatomy of white matter in healthy^{18,19} and clinical populations^{10,11,20}. While tractography allows us to study the connections between brain regions, it does not inform us about their functions.

The functional roles of white matter connections have mostly been inferred indirectly by mapping functional deficits on the white matter. This is typically achieved by mapping lesions onto the white matter and scrutinising the resulting functional deficits²¹. However, this approach is limited by the variability of lesion topology and the incomplete mapping of the brain areas contributing to function. Recently, the latest MRI machines' high field strength revealed some moderate task-related white-matter fMRI signal^{22,23}. While very promising, these results are limited in effect sizes and will need further improvement to generalise this new approach. Additionally, efforts toward statistically linking fMRI structural connectivity and brain function have been undertaken in the past, with both resting-state^{24,25} and task-based²⁶ fMRI. However, these approaches mainly focused on the structural connectivity between grey matter regions rather than the white matter pathways supporting connectivity. Integrating functional and structural data to explore the function of white matter pathways thus remains a rare endeavour. Only a few studies began to investigate this research line and yielded preliminary evidence demonstrating that it is possible to project fMRI signal onto white matter. Albeit very promising, these attempts have been either limited to resting-state functional connectivity analyses or directly associated task-related functional patterns with the diffusion signal without reconstructing brain circuits^{27,28}. Therefore, a method that can directly project task-related fMRI on the white matter is still needed to shed light on the functional role of specific brain circuits.

Here we introduce a novel method and software: the Functionnectome, that unlocks the function of the white matter. Functional white matter analysis is derived from the combination of task-related functional MRI and new anatomical priors for brain circuits. In doing so, we provide the first functional white matter maps revealing the joint contribution of connected areas to motor, working memory, and language functions. The Functionnectome is available as a companion open-source software (<http://www.bbcblab.com> and <https://github.com/NotaCS/Functionnectome>).

Results

In fMRI studies, task-based neural activation patterns are usually derived from the statistical analysis of each voxel's time-course, generally using a general linear model (GLM) with the task's predicted hemodynamic response. To evaluate the participation of white matter pathways in these tasks, we first produced normative anatomical connectivity maps later referred to as priors.

Priors: anatomical connectivity probability maps

To project functional signals onto the white matter, the Functionnectome requires prior knowledge of white matter anatomy, and more specifically, the structural connectivity between a given voxel and the rest of the brain, later referred to as priors. Accordingly, each prior is a voxel and its probability of structural connectivity with all other brain voxels. These 3D maps were derived from deterministic tractography of 100 Human Connectome Project (HCP) participants using 7T diffusion MRI scans²⁹ already processed for tractography by our team²¹. The tractography used is openly available at <https://osf.io/5zqwg/>. In total, 228,453 maps –one per brain voxel– were generated and are part of the Functionnectome software's priors. The Functionnectome uses the probability indicated in these priors to project the signal from a given voxel to the brain.

A second “simplified” set of priors consisted of 438 cortical³⁰ and subcortical regions³¹ and their probability of structural connectivity with all other brain

voxels. We used the second set of “simplified” priors for validation (i.e. comparison with resting-state networks) and possible replication of the analyses in more modest configurations such as laptops.

Validation of the priors

To verify the anatomical priors’ validity, we used the method developed by O’Muircheartaigh and Jbabdi ³². Briefly, it compares statistically independent components ³³ of resting-state fMRI and structural connectivity. In our analysis, the independent component analysis applied to resting-state fMRI data of the HCP test-retest dataset produced 17 resting-state networks (out of 20 components). Similarly, the independent component analysis applied to the 438 “region-wise” priors produced 50 components.

Cross-correlations indicated that resting-state networks were significantly associated with pairs of structural connectivity components (Figure 1a). For instance, structural connectivity components 2 and 4 corresponded to the left and right visual resting-state network (RSN2, Figure 1b) and connected the two hemispheres through the posterior part of the corpus callosum. Likewise, structural connectivity components 37 and 39 corresponded to the language resting-state network and included the arcuate fasciculus (the primary language pathway). The good correspondence between classical functional networks and our structural connectivity priors supports their anatomical validity in assessing the probability of connection between functionally activated regions.

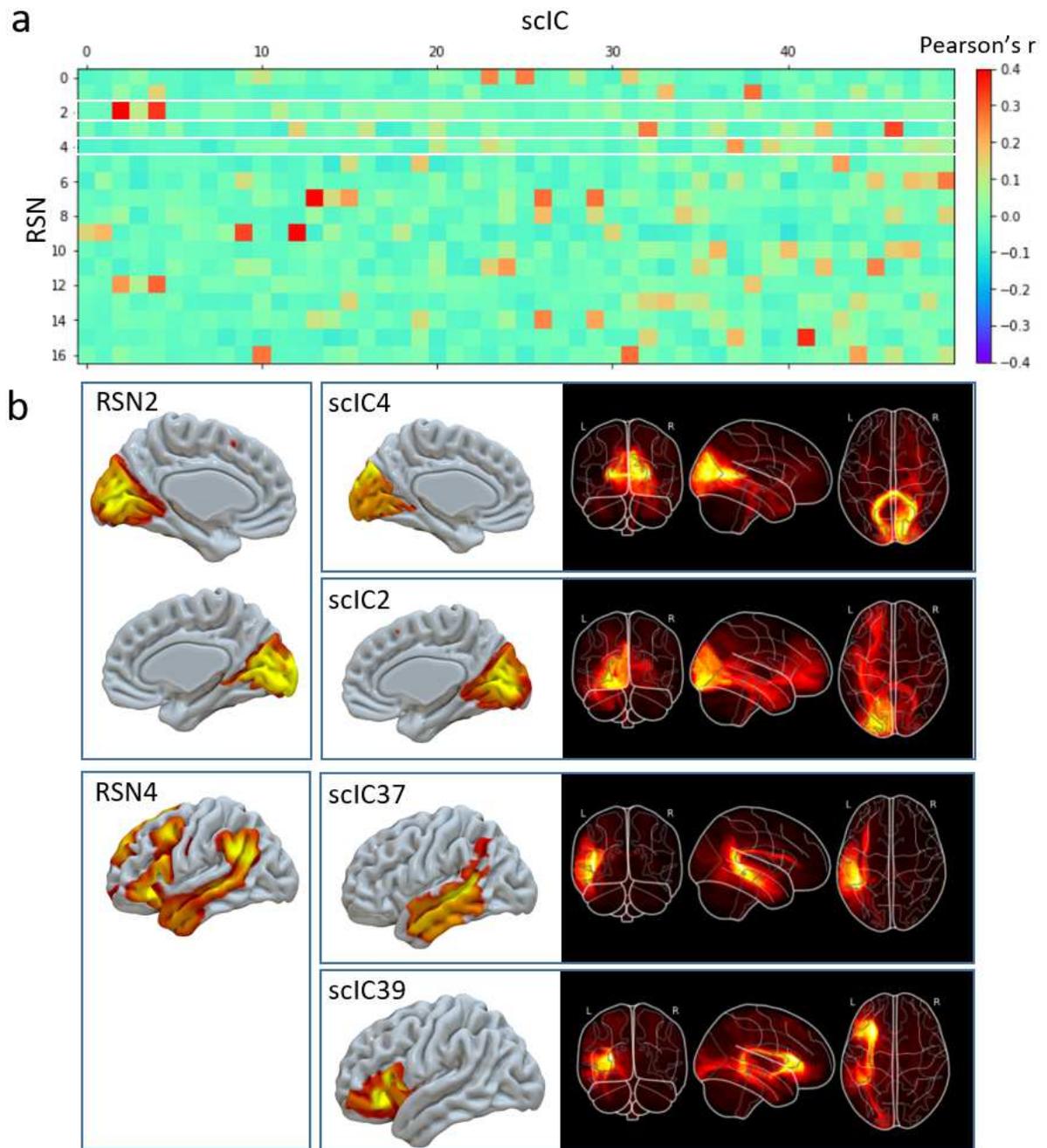

Figure 1: Comparison of resting-state networks (RSN) with structural connectivity independent components (scIC). Top panel, correlation matrix between the spatial maps of the 17 RSN with the grey matter maps of the 50 scICs (a). RSN2 and 4 are highlighted in white and further described in the bottom panel alongside their corresponding scICs.

Functionnectome

Based on these priors, we developed a new method, the Functionnectome, which combines the functional signal from distant voxels of the classical fMRI 4D volume (Figure 2a) using their probabilistic structural relationship given by anatomical priors of the involved brain circuits (Figure 2b). These priors are probability maps derived from high-resolution tractography (Figure 2d), indicating the probability of structural connectivity between each grey matter voxel and the rest of the brain. By projecting the fMRI signal from grey matter voxels to the white matter and weighing the signal by the probability of connection, a “functionnectome” (Figure 2c) is generated. This new 4D volume is compatible with the usual statistical tools to reveal the activation patterns emerging from the signal (Figure 2e). Here, we illustrated this process by applying the Functionnectome to motor ($n = 46$), working memory ($n = 45$), and language ($n = 44$) functional volumes of the test-retest Human Connectome Project (HCP) dataset. Results from the functionnectome maps are presented side by side with classical task activation analysis. The white matter “activations” displayed on the functionnectome z-maps correspond to the associated pathways’ significant involvement during a task. Importantly, these white matter activations are arising from the projected grey matter signal, and are not direct white matter BOLD signal analysis^{22,23}.

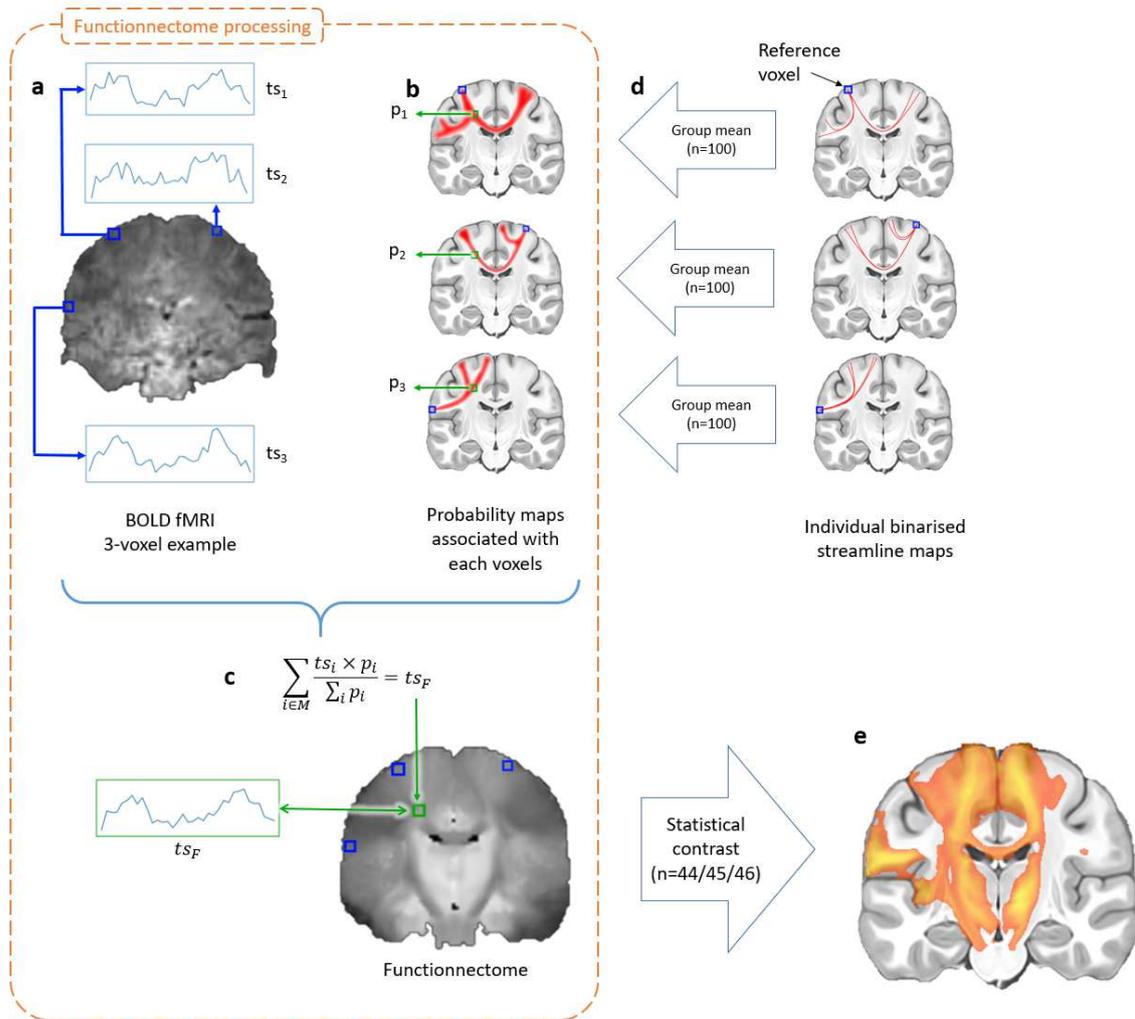

Figure 2: Experimental setup of the functionnectome. (a) Classical blood-oxygen-level-dependent functional magnetic resonance imaging (BOLD fMRI) in the cortex is projected onto the white matter circuits using (b) anatomical priors of the brain circuits and a (c) weighted average equation. The priors are derived from (d) 100 high-resolution diffusion-weighted imaging datasets. The output of the functionnectome is subsequently entered (e) in the same statistical design as classical fMRI. M : mask used in the analysis; ts : time-series; p : the probability of connection.

Motor tasks

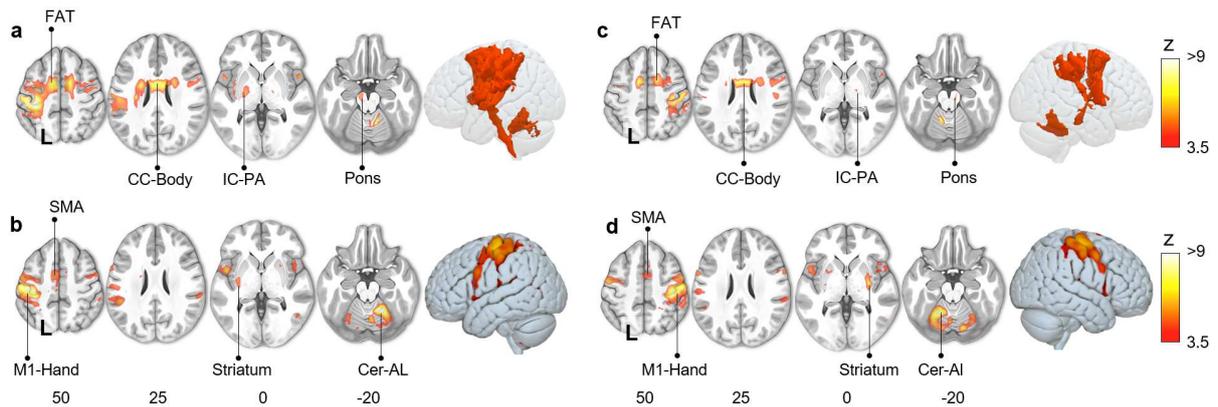

Figure 3: Motor task activation network for finger-tapping with the right (a: Functionnectome, b: classic) and left hand (c: Functionnectome, d: classic). FAT: Frontal Aslant Tract; CC-Body: Corpus Callosum's body; M1: Primary motor cortex; SMA: Supplementary motor area; Cer-AL: Cerebellar anterior lobe; IC-PA: Internal capsule posterior arm.

The right finger tapping Functionnectome analysis (Figure 3a) revealed the well-established motor system circuit with significant involvement of the posterior arm of the left internal capsule, connections to subcortical areas, and the cerebellum through the brain stem (*i.e.* pons). This activation was accompanied by an involvement of the frontal aslant tract (FAT) connecting the Supplementary motor area (SMA) with the frontal operculum and short u-shaped fibres around the hand area in the primary motor cortex (M1)³⁴. The joint contribution of both hemispheres to motor execution³⁵ was represented by the involvement of the body of the corpus callosum. In contrast, a classical fMRI analysis applied to the same data showed the involvement of the left motor hand area together with the SMA, and striatum as well as the right anterior lobe of the cerebellum (Figure 3b). These results were elegantly mirrored by the Functionnectome and activation analyses for the left finger tapping task (Figure 3c-d).

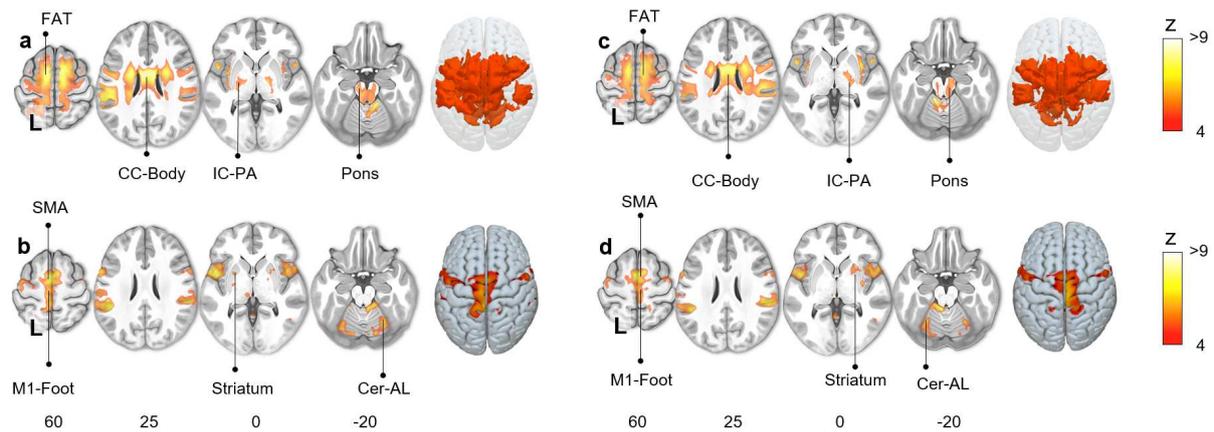

Figure 4: Motor task activation network for toe clenching with the right (a: Functionnectome, b: classic) and left foot (c: Functionnectome, d: classic). FAT: Frontal Aslant Tract; CC-Body: Corpus Callosum body; M1: Primary motor cortex; SMA: Supplementary motor area; Cer-AL: Cerebellar anterior lobe; IC-PA: Internal capsule posterior arm.

Similarly, the right foot motor activation task (clenching toes) Functionnectome analysis revealed the involvement of the frontal aslant tract, the corpus callosum, the internal capsule, and connections through the pons to the cerebellum (Figure 4a). Classical analyses showed significant activation of the left motor foot area with the SMA, striatum, and right anterior lobe of the cerebellum (Figure 4b). A left-right flipped pattern of results was observed for the left foot motor task Functionnectome and classical analysis (Figure 4c and 4d).

Visual working memory task

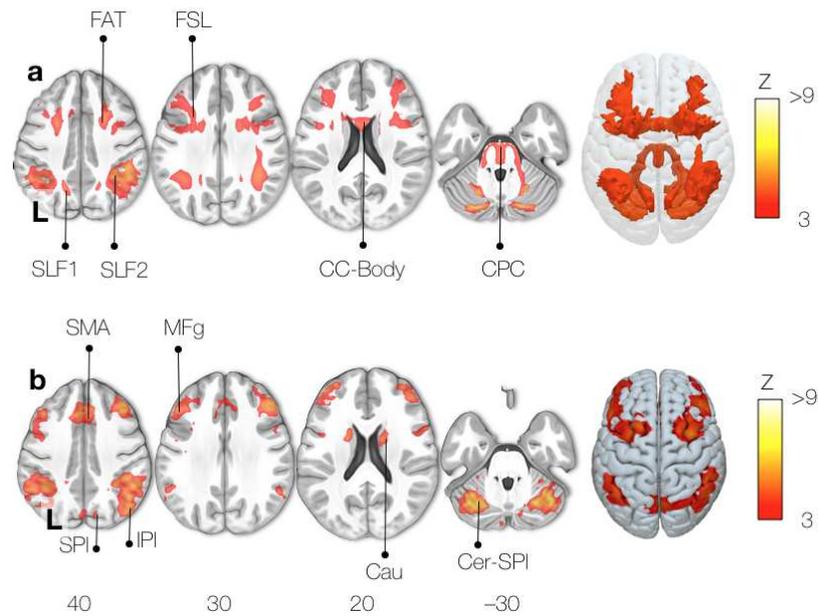

Figure 5: Working memory task activation network (a: Functionnectome, b: classic). FAT: Frontal Aslant Tract; FSL: Frontal Superior Longitudinal tract; SLF: Superior Longitudinal Fasciculus; CC-Body: Corpus Callosum body. CPC: Cortico-Ponto-Cerebellar tract; SMA: Supplementary Motor Area; SPL: Superior Parietal lobe; IPL: Inferior Parietal lobe; MFg: Middle frontal gyrus; Cau: Caudate nucleus; Cer-SPL: Superior Posterior lobe of the Cerebellum.

The Functionnectome analysis revealed activation of cortico-cortical circuits necessary for the functional interaction of the fronto parietal areas classically involved in the visual working memory task ³⁶. As such, the first and second branches of the superior longitudinal fasciculus (SLF 1, 2) were involved (Figure 5a). SLF1 and SLF2 are linking the superior and middle frontal gyri with the parietal lobe, which are crucial hubs of the working memory network ³⁶. Likewise, U-shaped fibers, the frontal aslant tract, and the frontal superior longitudinal tract ³⁷ complete the network by connecting different regions within the frontal cortex and the SMA. We also observed the corpus callosum's involvement, which facilitates interhemispheric integration required for working memory ³⁸.

In addition to cortico-cortical pathways, the cortico-ponto-cerebellar tract was also activated and connects the classical fMRI (Figure 5b), which disruption has been reported to impair working memory ³⁹.

Language (semantics)

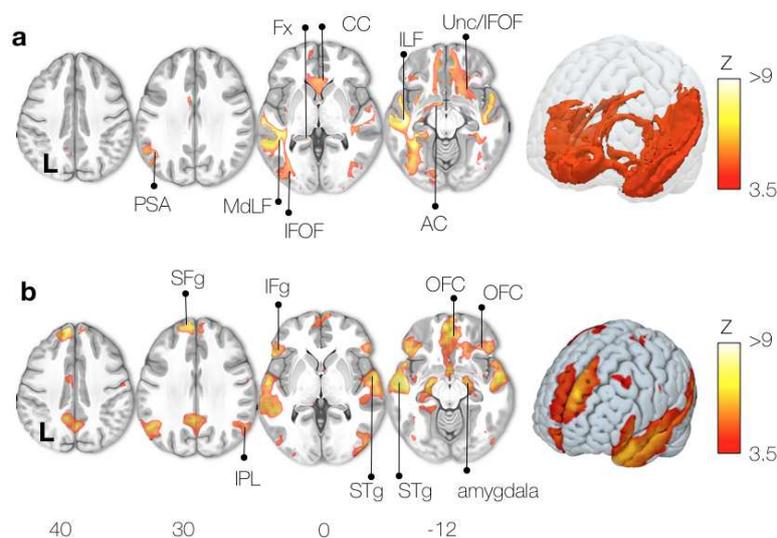

Figure 6: Semantic system task activation network (a: Functionnectome, b: classic). PSA: Posterior Segment of the arcuate fasciculus; MdLF: Middle Longitudinal Fasciculus; IFOF: Inferior Fronto-Occipital Fasciculus; Fx: Fornix; CC: Corpus Callosum; ILF: Inferior Longitudinal Fasciculus; Unc: Uncinate fasciculus; AC: Anterior Commissure; SFG: Superior Frontal gyrus; IFg: Inferior Frontal gyrus; IPL: Inferior Parietal Lobe; STg: Superior Temporal gyrus; OFC: orbital frontal cortex; hipp: hippocampus.

The Functionnectome analysis for a language task (semantic) is displayed in Figure 6a and revealed the language “ventral stream” involvement. The ventral stream is composed of the uncinatus and the inferior fronto-occipital fasciculi connecting the inferior frontal gyrus with the temporal lobe and the occipital lobe ⁴⁰⁻⁴². The analysis also showed the middle longitudinal fasciculus, which links the temporal pole to the inferior parietal lobe ⁴³ and the posterior segment of the arcuate fasciculus, which links posterior temporal regions to the parietal lobe ¹⁸. Both hemispheres could interact during the task thanks to the involvement of callosal connections. We also observed significant participation of the fornix during the task.

As expected, the classic fMRI maps displayed activation in the posterior inferior frontal gyrus, the superior temporal gyrus, and the inferior parietal lobe, forming the semantic network ^{18,44}. The anterior part of the temporal lobe was activated

(Figure 6b), which is in line with the literature highlighting it as a central hub for semantic processing ⁴⁵. The orbitofrontal cortex has previously been linked to language and semantic cognition ⁴⁵. Lastly, activation of the amygdala, mammillary bodies, and hippocampus reflect a limbic network's involvement, integrating emotions with semantic memory ⁴⁶.

For each analysis reported above, we repeated the analysis in a replication dataset of the same participants (same session, opposite phase of acquisition). Table 1 indicates the reproducibility rate of the results. The Functionnectome results were systematically more reproducible ($r = 0.82 \pm 0.06$) than the classical analysis ($r = 0.72 \pm 0.05$).

	Motor				Memory	Language
	Right hand	Left hand	Right foot	Left foot	Working	Semantics
Functionnectome	0.78	0.73	0.82	0.85	0.84	0.89
Classical fMRI	0.71	0.68	0.70	0.72	0.70	0.83

Table 1: Reproducibility of the results for each task for the Functionnectome and classical fMRI analyses. The reproducibility is indicated as Pearson's correlation coefficient r .

Discussion

We propose a new method, the Functionnectome, to investigate brain circuits' functional involvement during task-related cerebral processes based on new, openly available anatomical connectivity priors. Applying the Functionnectome to a high-quality functional neuroimaging dataset revealed - for the first time - the white matter circuits supporting motor, working memory, and language activations. Results also indicated a higher reproducibility of the Functionnectome maps compared to classical task-related activation methods. To

support this method's broad uptake and facilitate its application to a wide range of datasets, including in the clinic, we provide a GUI and a terminal-based companion software and simplified priors for faster processing for more modest configurations. This toolbox allows the application of the Functionnectome to any previously acquired fMRI dataset. The toolbox is flexible and users can integrate their own priors and the current release opens up novel avenues for research on the integrative function of white matter.

The Functionnectome incorporates structural connectivity information into the functional analysis, allowing for assessing brain regions' interaction rather than their independent contribution during brain processes. Compared to previous work seeding tractography directly from blobs of functional activations⁴⁷, the Functionnectome allows for a statistical assessment of the white-matter circuits involved. Additionally, standard fMRI analyses employ spatial filtering before the statistical analysis that is agnostic to the structural connection between the voxels and may mix the signals from functionally unrelated voxels. In contrast, the Functionnectome does not require filtering. As a result, statistical analysis of the functionnectome should reveal, in principle, statistically significant white-matter circuits with precision and sensitivity, as discussed in the following sections.

The Functionnectome's priors are based on the current best white matter mapping derived from the Human Connectome Project 7T²⁹. The subjacent structure of our priors (*i.e.* components) demonstrated a good correspondence with resting-state functional networks as previously reported³². Despite the limitation of both methods^{48,49}, the systematic correspondence between the functionnectome's priors and classical functional networks supports their anatomical validity in assessing the probability of connection between functionally activated regions. Furthermore, as resting-state functional connectivity components resemble functional activation networks⁵⁰, the similarity between structural connectivity components and resting-state components reaffirms the premise that the structural connection of the brain determines its activation and functioning.

Obtaining significant activations of brain circuits with our method requires the functional involvement of the brain areas at both ends of a circuit. As first examples of such functional exploration of white matter, we investigated the brain circuits supporting prominent activation tasks including motor, memory and language functions. As our knowledge of the fine circuitry of the motor system is mostly derived from animal and lesion studies, the Functionnectome applied to motor tasks offers the unique opportunity to explore these circuits in the healthy human brain. In that regard, our findings match the pathways suggested by the literature and were replicated with both hands and feet twice. We confirmed the involvement of the internal capsule, which is a well-established⁵¹ part of the ascending and descending motor pathways that include the cortico-subcortical motor loops^{52,53} and the cortico-cerebellar pathways. The latter has been long known to be part of the motor system⁵⁴, with relays in subcortical nuclei, but has never been directly shown before. The cortico-ponto-cerebellar pathways⁵⁵ connect the primary motor cortex of one hemisphere with ipsilateral pontine nuclei and the contralateral anterior lobe of the cerebellum, passing through the internal capsule and the pons. The involvement of the corpus callosum in the motor tasks cannot be directly identified with fMRI but has long been considered essential to integrate the left and right motor systems^{56,57}. The Functionnectome maps distinctly isolated these circuits.

Similarly, the patterns of white matter activation from the working memory task confirm and complement the literature. For example, the involvement of the superior longitudinal fasciculus reported with the Functionnectome has been well described⁵⁸. Our results also confirm the importance of the cerebellum in working memory^{55,59} but extend this insight by mapping the full circuitry supporting its involvement. In line with this, the fronto-frontal tracts involvement in the working memory Functionnectome supports the hypothesis of the frontal lobe working hierarchically^{8,34,60}. Additionally, classical working memory activation tasks⁶¹ and clinical studies³⁸ unveiled the importance of both hemispheres for working memory, but researchers could only speculate about the underlying anatomical circuitry. Here, the Functionnectome revealed the exact portion of the corpus callosum that integrates bilateral contributions to working

memory. Furthermore, the involvement in working memory of the frontal superior longitudinal fasciculus, a fronto-frontal U-shaped pathway, was demonstrated here for the first time. Indeed, this pathway has not been identified in the monkey brain, and its role in working memory in humans has so far only been hypothesized based on its location ³⁷. This new result highlights the exploratory potential of the Functionnectome toward understanding the white matter support of complex cognitive systems.

The language circuitry, and more so its semantic system, offers an even greater challenge as it cannot be explored in animal studies ⁴¹. The Functionnectome confirmed, for the first time in the healthy human brain, the structural-functional circuitry supporting semantic processes originally suggested by lesion studies ⁴⁰ or intraoperative stimulation ⁴¹ in humans (*i.e.* the uncinate fasciculus, the inferior fronto-occipital fasciculus, the middle longitudinal fasciculus, and the posterior segment of the arcuate fasciculus). The Functionnectome also revealed the involvement of the anterior corpus callosum in story comprehension. Whilst some language processes require the integration of the left and right hemispheres via the posterior corpus callosum ⁶², the anterior corpus callosum has been implicated in semantic disorders (e.g. semantic dementia ⁶³). The Functionnectome result also suggests an involvement of the fornix. As a limbic pathway, the fornix may play an important role in the colouring of the story comprehension with emotions and memories ⁴⁶. Our results thus prompt a closer inquiry into the role of the anterior corpus callosum and fornix in semantic processes and offer a non-invasive tool to study its involvement in healthy participants. In sum, our application of the Functionnectome to classical fMRI allows the confirmation and the exploration of the involvement of circuits for specific tasks for the first time in the healthy human brain.

As reproducibility of findings is at utmost importance in science ⁶⁴, we verified whether our activation maps were consistent across different acquisitions. The replication of our analysis confirmed the high reproducibility of the results highlighted by our method. Importantly, the Functionnectome results were more reproducible than classical task-related activation methods. While the two methods are not identical and not perfectly comparable with regards to

filtering, the observed differences also emerge from the fact that they rely on different assumptions for the assessment of the functioning of the brain. While classical fMRI computes differences between regions of the brain independently, the Functionnectome associates their circuits to brain function. Higher reproducibility for the Functionnectome would then suggest that the functioning of the brain is mediated by interactions via anatomical circuits rather than the isolated contribution of brain regions.

To upscale the validation of this network view of brain functioning, crowdsource analysis of additional data would be possible. To facilitate this application, we provide an open-source software that will allow for an easy use of the Functionnectome method to revisit already acquired fMRI datasets, either privately or publicly available (e.g. HCP ⁶⁵, UK Biobank ⁶⁶, ABIDE ⁶⁷). The use of the Functionnectome is also not bound to the activation paradigm and can be combined with advanced fMRI statistics ⁷ to reveal the dynamic causal interaction between brain circuits. Additionally, the Functionnectome can leverage the wealth of MRI modalities to explore the involvement of white matter circuits in different aspects of brain dynamics. For example, it could be applied to resting-state functional connectivity or cortical thickness to open up new perspectives onto the study of functional synchronisation, cortical changes during development, and brain pathologies.

The Functionnectome is a new and promising method that relies on anatomical priors to determine how to project the functional signal onto the white matter. The current best way to obtain a complete 3D map of the white matter pathways in the living human brain is tractography. Although this method has been successfully applied to explore the relationship between white matter structure, and brain functions and dysfunctions ^{11,18}, tractography is still facing limitations ⁴⁸. Nonetheless, great progress has been made towards the resolution of these problems in the last decade ¹⁵. Future developments in this area will likely improve the quality of current tractograms. These improvements will be implemented in the Functionnectome as priors can easily be replaced (see supplementary material) in the future to incorporate novel advances in tractography. Future developments of the priors might include a separation into

interhemispheric (i.e. commissural circuits), cortico-subcortical (i.e. projection circuits), and cortico-cortical connectivity (i.e. association circuits) to better disentangle brain circuitries.

Finally, the computation of the Functionnectome using every brain voxel can be very computationally expensive and thus time-consuming. While we recommend using this procedure, we acknowledge that not all research teams have access to the computing power required to compute the “voxel-wise” Functionnectome over several participants in a reasonable time.

To circumvent this potential constraint, we provide an option within the software allowing for the use of an atlas and its parcels instead of all voxels (i.e. ‘simplified’ priors) for a less computationally intensive “region-wise” analysis (see supplementary materials).

Overall, we introduced and demonstrated the potential of the Functionnectome method, opening the field of in-vivo study of the function of white matter in healthy humans. Despite the unavailability of a ground-truth to completely validate the results obtained, we were able to identify strong indicators of both the sensitivity (the expected pathways were detected) and specificity (plausible activation of pathways that are yet to be formally associated with a function, e.g. the FSL fasciculus with working memory) when using the Functionnectome. In this context, the Functionnectome promotes a paradigm shift in the study of the brain, focusing on the interaction of brain regions in the support of a brain function, rather than the fractionated contribution of independent regions.

Methods

The following workflow was summarised in Figure 7.

Datasets

Two datasets derived from the Human Connectome Project ⁶⁵ (HCP) were used for the study, and are publicly available: the 7T diffusion-weighted imaging (DWI) data used to generate the tractography priors (subset of 100 subjects; available at <https://osf.io/5zqwg/> and <http://www.bcblab.com/BCB/Opendata.html>), the 3T task-based fMRI acquisitions (46 participants, test-retest dataset), and the 3T resting-state fMRI acquisitions (45 participants, test-retest dataset).

Acquisition parameters and preprocessing

EPI acquisitions: Full description of the acquisition parameters have been described elsewhere⁶⁸. In brief, the data were acquired on a 3 Tesla Siemens Skyra scanner using a whole-brain EPI acquisition with a 32-channel head coil. The parameters were as follows: TE = 33.1 ms, TR = 720 ms, flip angle = 52°, BW = 2290 Hz/Px, in-plane FOV = 208 × 180 mm, 72 slices, 2.0 mm isotropic voxels, and a multi-band acceleration factor of 8. 1200 frames per acquisition for the resting-state fMRI, and the number of frames was task-dependent for the task-based fMRI. Each type of acquisition was acquired twice using a right-to-left and a left-to-right phase encoding. The EPI 4D acquisitions were then preprocessed through the “Minimal preprocessing pipeline” *fMRIVolume* ⁶⁹, which applies movement and distortion corrections and performs a registration to the MNI152 space. Additionally, the resting-state acquisitions were further preprocessed with despiking, detrending of motion and CSF, white-matter and grey-matter signal, temporal filtering (0.01-0.1 Hz), and spatial smoothing (5 mm FWHM).

Diffusion-Weighted Imaging (DWI) acquisitions and tractography

Structural connectome data were downloaded here (subset of 100 subjects; available at <https://osf.io/5zqwg/> and <http://www.bcblab.com/BCB/Opendata.html>). This dataset was derived from the diffusion-weighted imaging dataset of 100 participants acquired at 7 Tesla by the Human Connectome Project Team ²⁹ (<http://www.humanconnectome.org/study/hcp-young-adult/>; WU-Minn

Consortium; Principal investigators: David Van Essen and Kamil Ugurbil; 1U54MH091657).

The scanning parameters have previously been described in ²⁹. In brief, each diffusion-weighted imaging consisted of a total of 132 near-axial slices acquired with an acceleration factor of 3 ⁷⁰, isotropic (1.05 mm³) resolution and coverage of the whole head with a TE of 71.2 ms and with a TR of 7000 ms. At each slice location, diffusion-weighted images were acquired with 65 uniformly distributed gradients in multiple Q-space shells ⁷¹ and 6 images with no diffusion gradient applied. This acquisition was repeated four times with a b-value of 1000 and 2000 s/mm² in pairs with anterior-to-posterior and posterior-to-anterior phase-encoding directions. The default HCP preprocessing pipeline (v3.19.0) ⁶⁹ was applied to the data ⁷². In short, the susceptibility-induced off-resonance field was estimated from pairs of images with diffusion gradient applied with distortions going in opposite directions ⁷³ and corrected for the whole diffusion-weighted dataset using TOPUP ⁷⁴. Subsequently, motion and geometrical distortion were corrected using the EDDY tool as implemented in FSL.

Next, we discarded the volumes with a b-value of 1000 s/mm² and whole-brain deterministic tractography was subsequently performed in the native DWI space using StarTrack software (<https://www.mr-startrack.com>). A damped Richardson-Lucy algorithm was applied for spherical deconvolutions ^{74,75}. A fixed fibre response corresponding to a shape factor of $\alpha = 1.5 \times 10^{-3} \text{ mm}^2 \text{ s}^{-1}$ was adopted, coupled with the geometric damping parameter of 8. Two hundred algorithm iterations were run. The absolute threshold was defined as three times the spherical fibre orientation distribution (FOD) of a grey matter isotropic voxel and the relative threshold as 8% of the maximum amplitude of the FOD ⁷⁶. A modified Euler algorithm ⁷⁷ was used to perform the whole-brain streamline tractography, with an angle threshold of 35°, a step size of 0.5 mm and a minimum streamline length of 15 mm.

We co-registered the structural connectome data to the standard MNI 2 mm space using the following steps: first, whole-brain streamline tractography was

converted into streamline density volumes where the intensities corresponded to the number of streamlines crossing each voxel. Second, a study-specific template of streamline density volumes was generated using the Greedy symmetric diffeomorphic normalisation (GreedySyN) pipeline distributed with ANTs^{77,78}. This provided an average template of the streamline density volumes for all subjects. The template was then co-registered with a standard 2 mm MNI152 template using flirt as implemented in FSL. This step produced a streamline density template in the MNI152 space. Third, individual streamline density volumes were registered to the streamline density template in the MNI152 space template and the same transformation was applied to the individual whole-brain streamline tractography using the trackmath tool distributed with the software package Tract Querier⁷⁹ using ANTs GreedySyn. This step produced a whole-brain streamline tractography in the standard MNI152 space.

Tractogram-derived anatomical priors

Our method projects the functional signal to white matter structures. To do so, knowledge of the underlying brain circuits is required. For each voxel of the brain, we produced a map indicating the probability of structural connectivity between the said voxel and all the other voxels of the brain. These maps were derived from the tractography results of a normative population of 100 HCP participants. Specifically, for each voxel, all streamlines intersecting this specific voxel were derived from tractograms, binarised and averaged across subjects, using the “Disconnectome” function of the BCBtoolkit⁸⁰. Thus, each map has voxel values between 0 and 1, representing the probability of the presence of a streamline, thus offering a proxy at the population level of the probability of connection between white matter voxels and a reference voxel⁸¹.

Additionally to these voxel-wise priors (each voxel associated with a probability map), region-wise probability maps were generated using the same approach: to build the probability map of a region, all streamlines passing through this region were used (instead of a single voxel). Here we used the HCP multi-modal

parcellation (MMP)³⁰ of the brain as the reference together with subcortical areas derived from AAL3³¹.

These probability maps serve as the anatomical priors for brain circuits. As part of the toolbox, the priors can be adjusted in the future.

Comparing anatomical priors and resting-state networks

We followed the method developed by Jonathan O’Muircheartaigh and Jbabdi³² to compare cortical maps derived from functional and structural connectivity. We first ran a group independent component analysis (ICA) on the resting-state data (both LR and RL acquisition of all 45 subjects) to extract 20 independent components (IC), using MELODIC (multivariate exploratory linear optimised decomposition into independent components, version 3.15), available in the FMRIB Software Library (FSL)⁷⁴. Among these 20 functional ICs, 3 were identified as noise components, leaving 17 ICs as resting-state networks (RSN). In parallel, we performed the same ICA on the anatomical priors of the Functionnectome using the region-wise probability maps concatenated over a fourth dimension. The ICA was thus driven by the patterns of structural connectivity emerging from the priors, effectively grouping the white matter pathways into homogeneous ICs. We extracted the grey matter pattern for each RSN and for each structural connectivity ICs using standard subcortical areas³¹ and cortical areas derived from a multimodal atlas of the brain surface³⁰, zeroing the negative part of the maps. Similarity between both sets of map was subsequently assessed by means of Pearson correlation.

Functionnectome pre-processing

The Functionnectome method projects the BOLD signal obtained for each grey-matter voxel onto the related white-matter voxels. The whole principle of the method is akin to a weighted average, on a given voxel, of the BOLD signal from the voxels sharing a structural link (given by the anatomical priors) to this voxel.

Thus, the mathematical formulation of the concept can be summed up by the following equation:

For a given voxel v (spatial coordinates) at a given time-point t , the value of that voxel in a functionnectome is

$$Functionnectome(v, t) = \sum_{m \in M} \frac{P_m(v) \times F(m, t)}{\sum_{m \in M} P_m(v)}$$

With \mathbf{M} the set of voxels selected by the input mask; \mathbf{P}_m the probability map derived from the voxel m ; and \mathbf{F} the original fMRI 4D volume.

In other words, if we focus on a single functionnectome voxel v , the value of this voxel is equal to the sum of the BOLD signal from every voxels in the brain, weighted by the probability of their connection to v (which is 0 if they are not part of the involved circuit), and divided by the sum of all those probabilities. This last step of division ensures that all voxels have the same range of values as the classical grey-matter BOLD signal. Without this step, the signal of the resulting functionnectome would not be homogeneous over the brain, with, for example, voxels in dense white matter circuits showing signals of higher amplitude than the rest of the brain.

Practically, the algorithm used to apply this method follow these few steps:

For each subject, the Functionnectome was provided with a mask selecting the voxels whose functional signal will be projected onto the white matter. Here we used the masks available from the HCP that excluded noisy voxels. These masks exclude voxels with a high coefficient of variation, i.e. higher than 0.5 standard deviations compared to neighbouring voxels (saved by the HCP pipeline in the file “RibbonVolumeToSurfaceMapping/goodvoxels.nii.gz”).

Next, the time-series was extracted for each voxel and multiplied with its associated probability map. In doing so the functional signal is projected on the white matter, and weighted by the probability of the presence of a streamline, resulting in one 4D volume per voxel. All 4D volumes are subsequently fused together by voxel-wise addition and divided by the sum of all probability maps to produce a weighted average of the voxel-wise 4D volumes. This final step ensures

that all voxels have a comparable range of values (equivalent to the range of values of the BOLD signal). The final output of the algorithm is a functionnectome 4D volume.

Functional data pre-processing

To compare our method with standard analyses, we explored the activation patterns of HCP fMRI paradigms for motor (n=46), working memory (n=45), and language (n=44) tasks (see <https://protocols.humanconnectome.org/HCP/3T/task-fMRI-protocol-details.html> and ⁸² for a full description of the tasks protocol). Briefly, the motor tasks consisted of finger tapping (left or right hand) and toes clenching (left or right foot); the working memory task was a 2-back task; and the language task corresponded to the comparison of comprehension of high and low semantic content (stories, math problems).

Processing of neuroimaging data

The activation analysis was applied to both the original functional dataset and the functionnectome 4D volumes. Processing was identical except for the application of a traditional spatial smoothing (FWHM = 4 mm) on the functional dataset (i.e. as a usual step to improve the signal/noise ratio and misalignment). Specifically, no spatial smoothing is required for the functionnectomes 4D volumes. Usual smoothing aims at improving the signal/noise ratio (SNR) using a weighted average of the local signal, assuming that neighbouring voxels share some signal of interest. The functionnectome method combines the signal from distant yet structurally linked voxels, which has an analogous effect of improving the SNR, but is guided by actual brain circuits.

The processing was done using FEAT (FMRI Expert Analysis Tool, v6.00) from FSL (FMRIB's Software Library). First-level statistical analysis was carried out on each participant using FILM (FMRIB's Improved Linear Model)⁸³ with prewhitening. For each task, we used the main contrasts provided with the HCP dataset. Then, a group-level analysis was performed on all participants using the first stage of

FLAME (FMRIB's Local Analysis of Mixed Effects) ⁸⁴, resulting in the z-maps (z-transformed t-maps) presented in the results (fig. 1-4). Note that the assumption of identically independently distributed residuals in the linear modeling applied to the functionnectome volumes should hold true, as the signal of the voxels results from a simple linear combination of the signals (the classic BOLD time-series) for which the assumption was already considered valid.

Additional statistics (replication)

To test the reproducibility of our results, we used the two acquisitions realised for each subject: one with a left-right encoding phase, the other with a right-left encoding phase. We compared the z-maps resulting from the full processing of these two acquisitions using Pearson's correlation coefficient (excluding voxels outside the brain).

Visualisation

Functional z maps and functionnectome maps were displayed on a standard template in MRICron (<https://www.nitrc.org/projects/mricron>). Labelling for cortical regions and white matter pathways were added manually by expert anatomists (SJF and MTS). The visualisation of 3D structures in 2D is limited and may appear ambiguous at times but the full trajectories of pathways were considered before labelling, especially in regions of overlap between white matter structures. The 3D renderings were generated using the associated z-map. All functionnectome maps (slices and 3D renderings) were masked to remove the grey-matter parts of the volume in order to improve readability of the figures. The mask used here was generated using the segmentation provided in the HCP dataset and was composed of the voxels defined as white-matter or brain stem in at least 10% of the subjects of the test-retest dataset. This very permissive 10% threshold was chosen to prevent the underestimation of the extent of the functionnectome maps. Note that the grey-matter parts of the maps are also of interest, and were only removed here to avoid confusion between the two methods.

Availability of data

All the raw anatomical and functional data are available on the HCP website. The Functionnectomes and the associated maps are available on demand to the authors. The python compatible algorithm (version 3.6 or higher) for the Functionnectome analysis is freely available and comes with an optional GUI code.

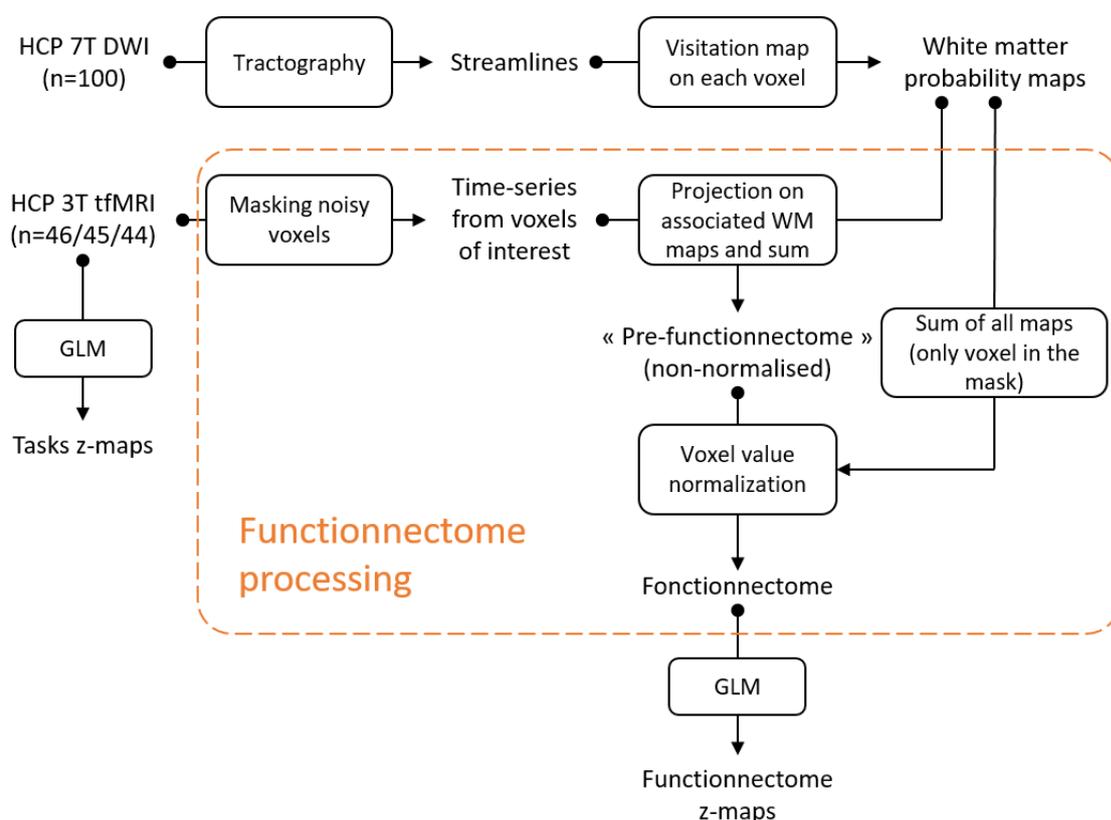

Figure 7: Flowchart of methods pipeline

Acknowledgements

We thank the University of Bordeaux and CNRS for the infrastructural support. This project has received funding from the European Research Council (ERC) under the European Union's Horizon 2020 research and innovation programme (grant agreement No. 818521) and the Marie Skłodowska-Curie programme (Grant agreement No. 101028551)

Authors contribution statement

V.N. implemented the methods, performed the analyses, wrote the manuscript. S.J.F wrote the manuscript and reviewed the neuroimaging data. C.F. conceived the study, implemented part of the methods and revised the manuscript. L.P. reviewed the neuroimaging data and revised the manuscript. M.T.S. conceived and coordinated the study, implemented the methods, performed the analyses, wrote the manuscript and provided funding.

Competing interest

The authors declare no competing interests.

Data availability

All the raw anatomical and functional data are available on the HCP website.

<https://www.humanconnectome.org>

Code availability

The Functionnectome and the associated maps are available on demand to the authors. The python compatible algorithm (version 3.6 or higher) for the Functionnectome analysis is freely available and comes with an optional GUI code (<https://github.com/NotaCS/Functionnectome>).

Bibliography

1. Lerch, J. P. *et al.* Studying neuroanatomy using MRI. *Nat. Neurosci.* **20**, 314–326 (2017).
2. Bandettini, P. A. Twenty years of functional MRI: The science and the stories. *Neuroimage* **62**, 575–588 (2012).
3. Ogawa, S., Lee, T. M., Kay, A. R. & Tank, D. W. Brain magnetic resonance imaging with contrast dependent on blood oxygenation. *Proc. Natl. Acad. Sci.*

- U. S. A. **87**, 9868–9872 (1990).
4. Yarkoni, T., Poldrack, R. A., Nichols, T. E., Van Essen, D. C. & Wager, T. D. Large-scale automated synthesis of human functional neuroimaging data. *Nat. Methods* **8**, 665–670 (2011).
 5. Biswal, B., Zerrin Yetkin, F., Haughton, V. M. & Hyde, J. S. Functional connectivity in the motor cortex of resting human brain using echo-planar mri. *Magn. Reson. Med.* **34**, 537–541 (1995).
 6. Fox, M. D. *et al.* The human brain is intrinsically organized into dynamic, anticorrelated functional networks. *Proc. Natl. Acad. Sci. U. S. A.* **102**, 9673–9678 (2005).
 7. Friston, K. J., Frith, C. D., Liddle, P. F. & Frackowiak, R. S. J. Functional Connectivity: The Principal-Component Analysis of Large (PET) Data Sets. *J. Cereb. Blood Flow Metab.* **13**, 5–14 (1993).
 8. Thiebaut de Schotten, M. *et al.* Rostro-caudal Architecture of the Frontal Lobes in Humans. *Cereb. Cortex* **27**, 4033–4047 (2017).
 9. Fornito, A., Zalesky, A. & Breakspear, M. Graph analysis of the human connectome: promise, progress, and pitfalls. *Neuroimage* **80**, (2013).
 10. Thiebaut de Schotten, M. *et al.* Direct evidence for a parietal-frontal pathway subserving spatial awareness in humans. *Science* **309**, 2226–2228 (2005).
 11. Forkel, S. J. *et al.* Anatomical predictors of aphasia recovery: a tractography study of bilateral perisylvian language networks. *Brain* **137**, 2027–2039 (2014).

12. de Groot, J. C. *et al.* Cerebral white matter lesions and subjective cognitive dysfunction: The Rotterdam Scan Study. *Neurology* **56**, 1539–1545 (2001).
13. Fornito, A., Zalesky, A. & Breakspear, M. The connectomics of brain disorders. *Nat. Rev. Neurosci.* **16**, 159–172 (2015).
14. Ludwig, E. & Klingler, J. *Atlas Cerebri Humani: Der Innere Bau Des Gehirns.* (1956).
15. Jeurissen, B., Descoteaux, M., Mori, S. & Leemans, A. Diffusion MRI fiber tractography of the brain. *NMR Biomed.* **32**, e3785 (2019).
16. Stejskal, E. O. & Tanner, J. E. Spin Diffusion Measurements: Spin Echoes in the Presence of a Time-Dependent Field Gradient. *J. Chem. Phys.* **42**, 288–292 (1965).
17. Sporns, O. *Networks of the Brain.* (2010)
doi:10.7551/mitpress/8476.001.0001.
18. Catani, M. & Thiebaut de Schotten, M. *Atlas of Human Brain Connections.* (2012) doi:10.1093/med/9780199541164.001.0001.
19. Oishi, K., Faria, A. V., van Zijl, P. C. M. & Mori, S. *MRI Atlas of Human White Matter.* (Academic Press, 2010).
20. Riva-Posse, P. *et al.* A connectomic approach for subcallosal cingulate deep brain stimulation surgery: prospective targeting in treatment-resistant depression. *Mol. Psychiatry* **23**, 843–849 (2017).
21. Thiebaut de Schotten, M., Foulon, C. & Nachev, P. Brain disconnections link structural connectivity with function and behaviour. *Nat. Commun.* **11**, 1–8 (2020).
22. Grajauskas, L. A., Frizzell, T., Song, X. & D’Arcy, R. C. N. White Matter fMRI

- Activation Cannot Be Treated as a Nuisance Regressor: Overcoming a Historical Blind Spot. *Front. Neurosci.* **13**, 1024 (2019).
23. Li, M., Newton, A. T., Anderson, A. W., Ding, Z. & Gore, J. C. Characterization of the hemodynamic response function in white matter tracts for event-related fMRI. *Nat. Commun.* **10**, 1140 (2019).
 24. Honey, C. J. *et al.* Predicting human resting-state functional connectivity from structural connectivity. *Proc. Natl. Acad. Sci. U. S. A.* **106**, 2035–2040 (2009).
 25. Goñi, J. *et al.* Resting-brain functional connectivity predicted by analytic measures of network communication. *Proc. Natl. Acad. Sci. U. S. A.* **111**, 833–838 (2014).
 26. Chen, L. *et al.* The visual word form area (VWFA) is part of both language and attention circuitry. *Nat. Commun.* **10**, 5601 (2019).
 27. Calamante, F. *et al.* Track-weighted functional connectivity (TW-FC): a tool for characterizing the structural–functional connections in the brain. *Neuroimage* **70**, 199–210 (2013).
 28. Tarun, A., Behjat, H., Bolton, T., Abramian, D. & Van De Ville, D. Structural mediation of human brain activity revealed by white-matter interpolation of fMRI. *Neuroimage* **213**, 116718 (2020).
 29. Vu, A. T. *et al.* High resolution whole brain diffusion imaging at 7 T for the Human Connectome Project. *Neuroimage* **122**, 318–331 (2015).
 30. Glasser, M. F. *et al.* A multi-modal parcellation of human cerebral cortex. *Nature* **536**, 171–178 (2016).

31. Rolls, E. T., Huang, C.-C., Lin, C.-P., Feng, J. & Joliot, M. Automated anatomical labelling atlas 3. *Neuroimage* **206**, 116189 (2020).
32. O'Muircheartaigh, J. & Jbabdi, S. Concurrent white matter bundles and grey matter networks using independent component analysis. *Neuroimage* **170**, 296–306 (2018).
33. Beckmann, C. F. & Smith, S. M. Probabilistic independent component analysis for functional magnetic resonance imaging. *IEEE Trans. Med. Imaging* **23**, (2004).
34. Catani, M. *et al.* Short frontal lobe connections of the human brain. *Cortex* **48**, 273–291 (2012).
35. Perez, M. A. & Cohen, L. G. Mechanisms Underlying Functional Changes in the Primary Motor Cortex Ipsilateral to an Active Hand. *Journal of Neuroscience* **28**, 5631–5640 (2008).
36. Olesen, P. J., Westerberg, H. & Klingberg, T. Increased prefrontal and parietal activity after training of working memory. *Nat. Neurosci.* **7**, 75–79 (2003).
37. Rojkova, K. *et al.* Atlasing the frontal lobe connections and their variability due to age and education: a spherical deconvolution tractography study. *Brain Struct. Funct.* **221**, 1751–1766 (2016).
38. Blackmon, K. *et al.* The corpus callosum and recovery of working memory after epilepsy surgery. *Epilepsia* **56**, 527–534 (2015).
39. Deverett, B., Kislin, M., Tank, D. W. & -H. Wang, S. S. Cerebellar disruption impairs working memory during evidence accumulation. *Nat. Commun.* **10**,

- 1–7 (2019).
40. Almairac, F., Herbet, G., Moritz-Gasser, S., de Champfleury, N. M. & Duffau, H. The left inferior fronto-occipital fasciculus subserves language semantics: a multilevel lesion study. *Brain Struct. Funct.* **220**, 1983–1995 (2015).
 41. Duffau, H. *et al.* New insights into the anatomo-functional connectivity of the semantic system: a study using cortico-subcortical electrostimulations. *Brain* **128**, 797–810 (2005).
 42. Forkel, S. J. *et al.* The anatomy of fronto-occipital connections from early blunt dissections to contemporary tractography. *Cortex* **56**, 73–84 (2014).
 43. Menjot de Champfleury, N. *et al.* Middle longitudinal fasciculus delineation within language pathways: A diffusion tensor imaging study in human. *Eur. J. Radiol.* **82**, 151–157 (2013).
 44. Vigneau, M. *et al.* Meta-analyzing left hemisphere language areas: Phonology, semantics, and sentence processing. *Neuroimage* **30**, 1414–1432 (2006).
 45. Jackson, R. L., Hoffman, P., Pobric, G. & Lambon Ralph, M. A. The Semantic Network at Work and Rest: Differential Connectivity of Anterior Temporal Lobe Subregions. *J. Neurosci.* **36**, 1490–1501 (2016).
 46. Catani, M., Dell'acqua, F. & Thiebaut de Schotten, M. A revised limbic system model for memory, emotion and behaviour. *Neurosci. Biobehav. Rev.* **37**, 1724–1737 (2013).
 47. Javad, F. *et al.* Auditory tracts identified with combined fMRI and diffusion tractography. *Neuroimage* **84**, 562–574 (2014).

48. Maier-Hein, K. H. *et al.* The challenge of mapping the human connectome based on diffusion tractography. *Nat. Commun.* **8**, 1546 (2017).
49. Lu, H., Jaime, S. & Yang, Y. Origins of the Resting-State Functional MRI Signal: Potential Limitations of the ‘Neurocentric’ Model. *Front. Neurosci.* **13**, (2019).
50. Smith, S. M. *et al.* Correspondence of the brain’s functional architecture during activation and rest. *Proc. Natl. Acad. Sci. U. S. A.* **106**, 13040–13045 (2009).
51. Fries, W., Danek, A., Scheidtmann, K. & Hamburger, C. Motor recovery following capsular stroke. Role of descending pathways from multiple motor areas. *Brain* **116 (Pt 2)**, 369–382 (1993).
52. Haber, S. N. & Calzavara, R. The cortico-basal ganglia integrative network: The role of the thalamus. *Brain Res. Bull.* **78**, 69–74 (2009).
53. Schmahmann, J. D. & Pandya, D. N. *Fiber Pathways of the Brain.* (2006) doi:10.1093/acprof:oso/9780195104233.001.0001.
54. Evarts, E. V. & Thach, W. T. Motor Mechanisms of the CNS: Cerebrocerebellar Interrelations. *Annu. Rev. Physiol.* **31**, 451–498 (1969).
55. Ramnani, N. The primate cortico-cerebellar system: anatomy and function. *Nat. Rev. Neurosci.* **7**, 511–522 (2006).
56. Meyer, B.-U., Rörich, S., von Einsiedel, H. G., Kruggel, F. & Weindl, A. Inhibitory and excitatory interhemispheric transfers between motor cortical areas in normal humans and patients with abnormalities of the corpus callosum. *Brain* **118**, 429–440 (1995).

57. Gould, H. J., Cusick, C. G., Pons, T. P. & Kaas, J. H. The relationship of corpus callosum connections to electrical stimulation maps of motor, supplementary motor, and the frontal eye fields in owl monkeys. *J. Comp. Neurol.* **247**, 297–325 (1986).
58. Thiebaut de Schotten, M., Dell'Acqua, F., Valabregue, R. & Catani, M. Monkey to human comparative anatomy of the frontal lobe association tracts. *Cortex* **48**, 82–96 (2012).
59. Brissenden, J. A. & Somers, D. C. Cortico–cerebellar networks for visual attention and working memory. *Current Opinion in Psychology* **29**, 239–247 (2019).
60. Badre, D. & D'Esposito, M. Is the rostro-caudal axis of the frontal lobe hierarchical? *Nat. Rev. Neurosci.* **10**, 659–669 (2009).
61. Volle, E. *et al.* Specific Cerebral Networks for Maintenance and Response Organization within Working Memory as Evidenced by the 'Double Delay/Double Response' Paradigm. *Cerebral Cortex* vol. 15 1064–1074 (2005).
62. Sammler, D., Kotz, S. A., Eckstein, K., Ott, D. V. M. & Friederici, A. D. Prosody meets syntax: the role of the corpus callosum. *Brain* **133**, 2643–2655 (2010).
63. Agosta, F. *et al.* Language networks in semantic dementia. *Brain* **133**, 286–299 (2010).
64. Baker, M. 1,500 scientists lift the lid on reproducibility. *Nature* **533**, 452–454 (2016).
65. Van Essen, D. C. *et al.* The WU-Minn Human Connectome Project: an overview. *Neuroimage* **80**, 62–79 (2013).

66. Sudlow, C. *et al.* UK Biobank: An Open Access Resource for Identifying the Causes of a Wide Range of Complex Diseases of Middle and Old Age. *PLoS Med.* **12**, e1001779 (2015).
67. Di Martino, A. *et al.* The autism brain imaging data exchange: towards a large-scale evaluation of the intrinsic brain architecture in autism. *Mol. Psychiatry* **19**, 659–667 (2013).
68. Uğurbil, K. *et al.* Pushing spatial and temporal resolution for functional and diffusion MRI in the Human Connectome Project. *Neuroimage* **80**, 80–104 (2013).
69. Glasser, M. F. *et al.* The minimal preprocessing pipelines for the Human Connectome Project. *Neuroimage* **80**, 105–124 (2013).
70. Moeller, S. *et al.* Multiband multislice GE-EPI at 7 tesla, with 16-fold acceleration using partial parallel imaging with application to high spatial and temporal whole-brain fMRI. *Magn. Reson. Med.* **63**, 1144–1153 (2010).
71. Caruyer, E., Lenglet, C., Sapiro, G. & Deriche, R. Design of multishell sampling schemes with uniform coverage in diffusion MRI. *Magn. Reson. Med.* **69**, 1534–1540 (2013).
72. Sotiropoulos, S. N. *et al.* Advances in diffusion MRI acquisition and processing in the Human Connectome Project. *Neuroimage* **80**, 125–143 (2013).
73. Andersson, J. L. R., Skare, S. & Ashburner, J. How to correct susceptibility distortions in spin-echo echo-planar images: application to diffusion tensor imaging. *Neuroimage* **20**, 870–888 (2003).

74. Smith, S. M. *et al.* Advances in functional and structural MR image analysis and implementation as FSL. *Neuroimage* **23 Suppl 1**, S208–19 (2004).
75. Dell'acqua, F. *et al.* A modified damped Richardson-Lucy algorithm to reduce isotropic background effects in spherical deconvolution. *Neuroimage* **49**, 1446–1458 (2010).
76. Thiebaut de Schotten, M. *et al.* A lateralized brain network for visuospatial attention. *Nat. Neurosci.* **14**, 1245–1246 (2011).
77. Dell'Acqua, F., Simmons, A., Williams, S. C. R. & Catani, M. Can spherical deconvolution provide more information than fiber orientations? Hindrance modulated orientational anisotropy, a true-tract specific index to characterize white matter diffusion. *Hum. Brain Mapp.* **34**, 2464–2483 (2013).
78. Avants, B. B. *et al.* A reproducible evaluation of ANTs similarity metric performance in brain image registration. *Neuroimage* **54**, 2033–2044 (2011).
79. Wassermann, D. *et al.* The white matter query language: a novel approach for describing human white matter anatomy. *Brain Structure and Function* vol. 221 4705–4721 (2016).
80. Foulon, C. *et al.* Advanced lesion symptom mapping analyses and implementation as BCBtoolkit. *Gigascience* **7**, 37 (2018).
81. Thiebaut de Schotten, M. *et al.* Atlasing location, asymmetry and inter-subject variability of white matter tracts in the human brain with MR diffusion tractography. *Neuroimage* **54**, (2011).
82. Function in the human connectome: Task-fMRI and individual differences in behavior. *Neuroimage* **80**, 169–189 (2013).

83. Woolrich, M. W., Ripley, B. D., Smith, B. M. & M., S. Temporal Autocorrelation in Univariate Linear Modeling of FMRI Data. *Neuroimage* **14**, 1370–1386 (2001).
84. Woolrich, M. W., Behrens, T. E. J., Beckmann, C. F., Jenkinson, M. & Smith, S. M. Multilevel linear modelling for FMRI group analysis using Bayesian inference. *Neuroimage* **21**, 1732–1747 (2004).

Figures

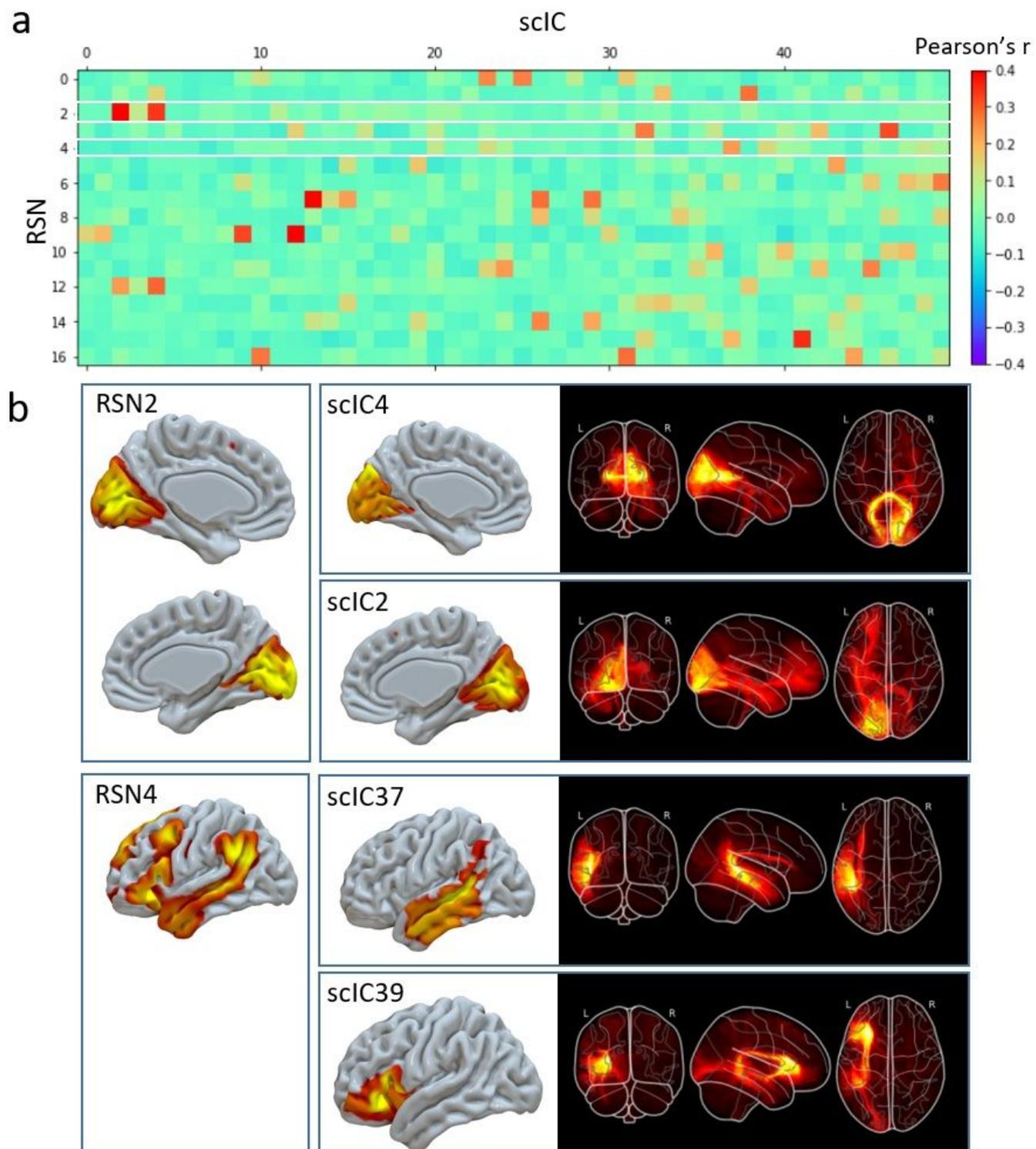

Figure 1

Comparison of resting-state networks (RSN) with structural connectivity independent components (scIC). Top panel, correlation matrix between the spatial maps of the 17 RSN with the grey matter maps of the

50 sICs (a). RSN2 and 4 are highlighted in white and further described in the bottom panel alongside their corresponding sICs.

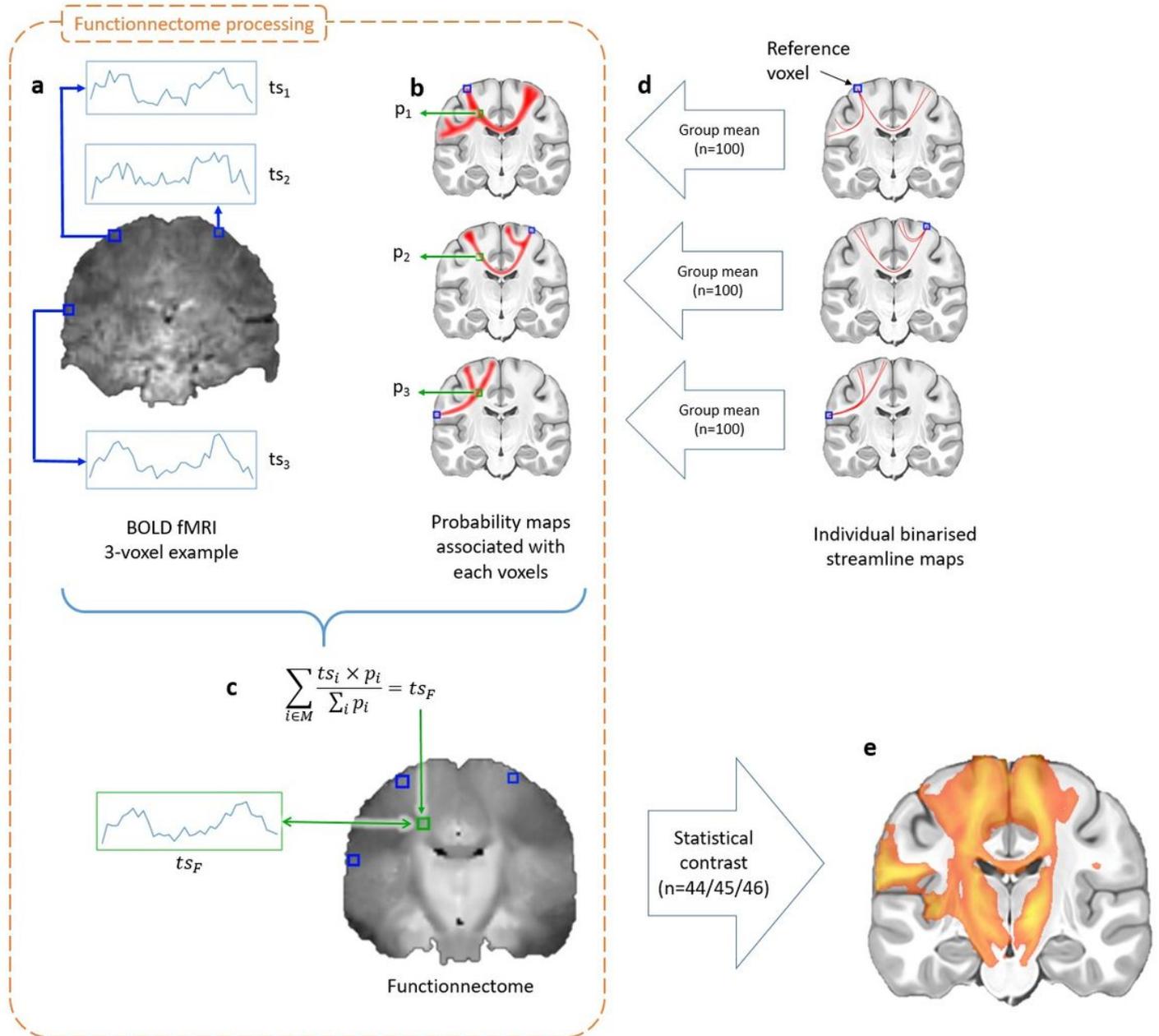

Figure 2

Experimental setup of the functionnectome. (a) Classical blood-oxygenlevel- dependent functional magnetic resonance imaging (BOLD fMRI) in the cortex is projected onto the white matter circuits using (b) anatomical priors of the brain circuits and a (c) weighted average equation. The priors are derived from (d) 100 high-resolution diffusion-weighted imaging datasets. The output of the functionnectome is subsequently entered (e) in the same statistical design as classical fMRI. M: mask used in the analysis; ts: time-series; p: the probability of connection.

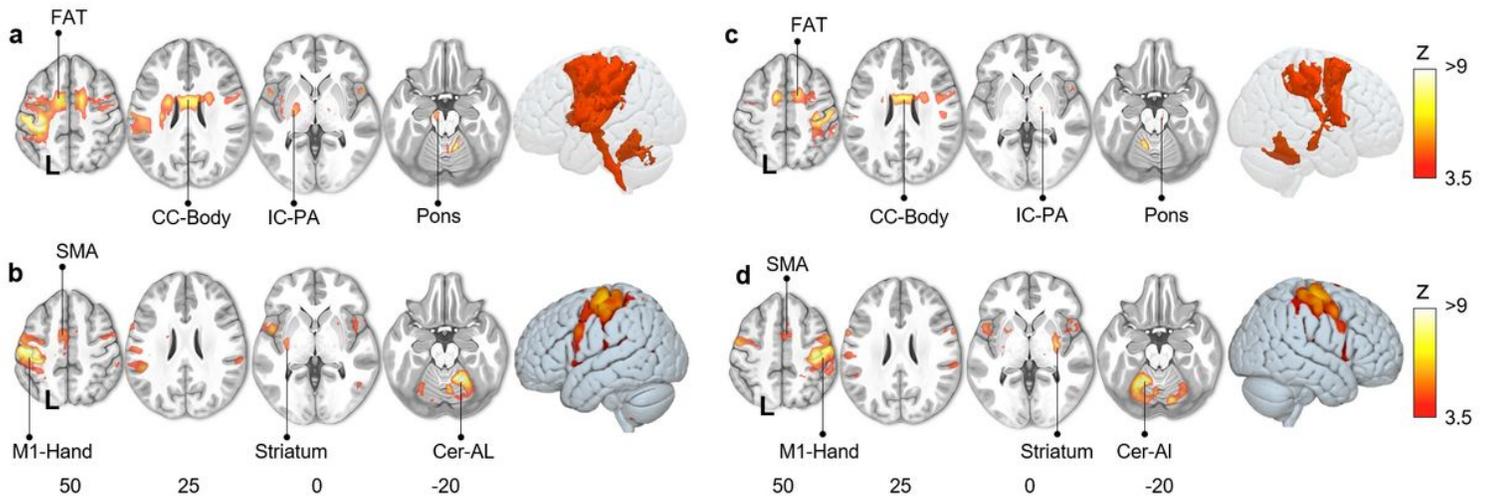

Figure 3

Motor task activation network for finger-tapping with the right (a: Functionnectome, b: classic) and left hand (c: Functionnectome, d: classic). FAT: Frontal Aslant Tract; CC-Body: Corpus Callosum's body; M1: Primary motor cortex; SMA: Supplementary motor area; Cer-AL: Cerebellar anterior lobe; IC-PA: Internal capsule posterior arm.

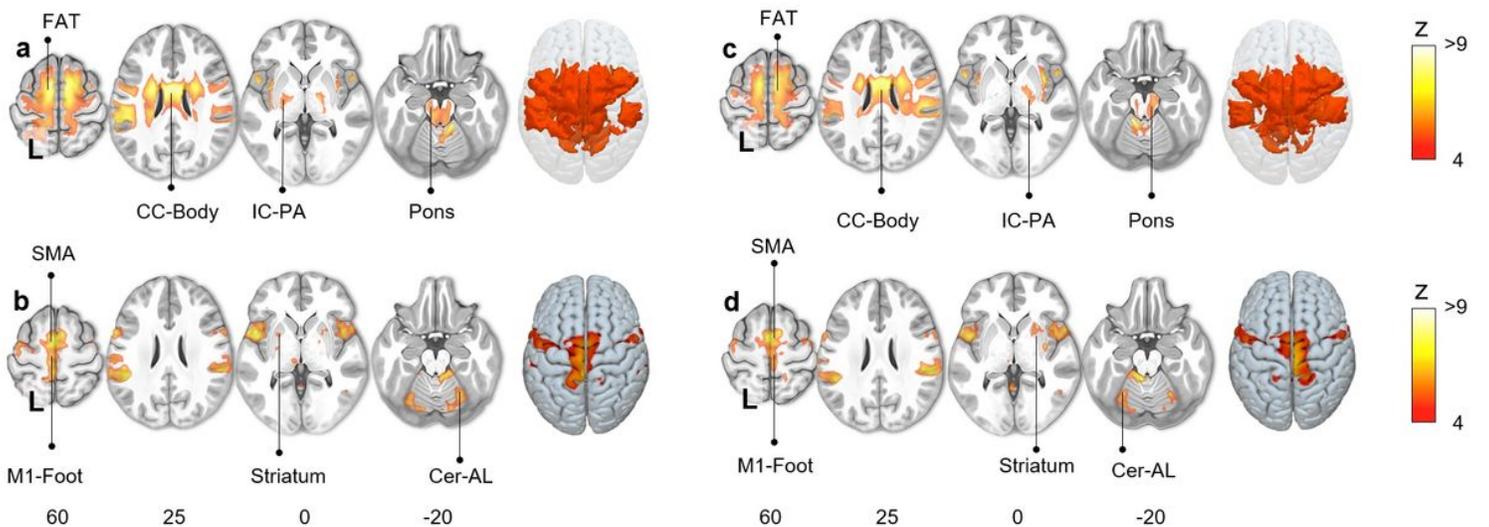

Figure 4

Motor task activation network for toe clenching with the right (a: Functionnectome, b: classic) and left foot (c: Functionnectome, d: classic). FAT: Frontal Aslant Tract; CC-Body: Corpus Callosum body; M1: Primary motor cortex; SMA: Supplementary motor area; Cer-AL: Cerebellar anterior lobe; IC-PA: Internal capsule posterior arm.

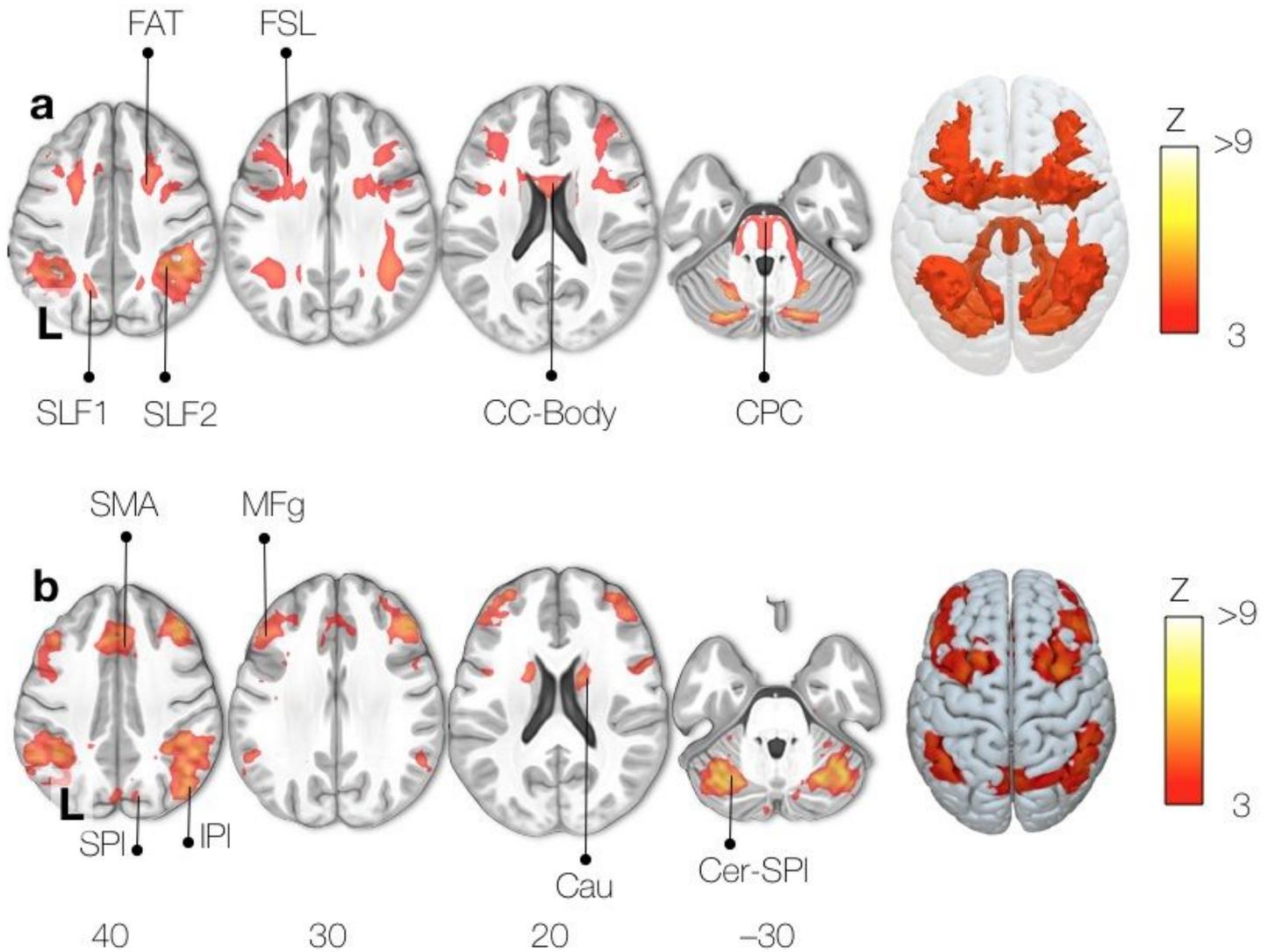

Figure 5

Working memory task activation network (a: Functionnectome, b: classic). FAT: Frontal Aslant Tract; FSL: Frontal Superior Longitudinal tract; SLF: Superior Longitudinal Fasciculus; CC-Body: Corpus Callosum body. CPC: Cortico- Ponto-Cerebellar tract; SMA: Supplementary Motor Area; SPL: Superior Parietal lobe; IPL: Inferior Parietal lobe; MFg: Middle frontal gyrus; Cau: Caudate nucleus; Cer-SPI: Superior Posterior lobe of the Cerebellum.

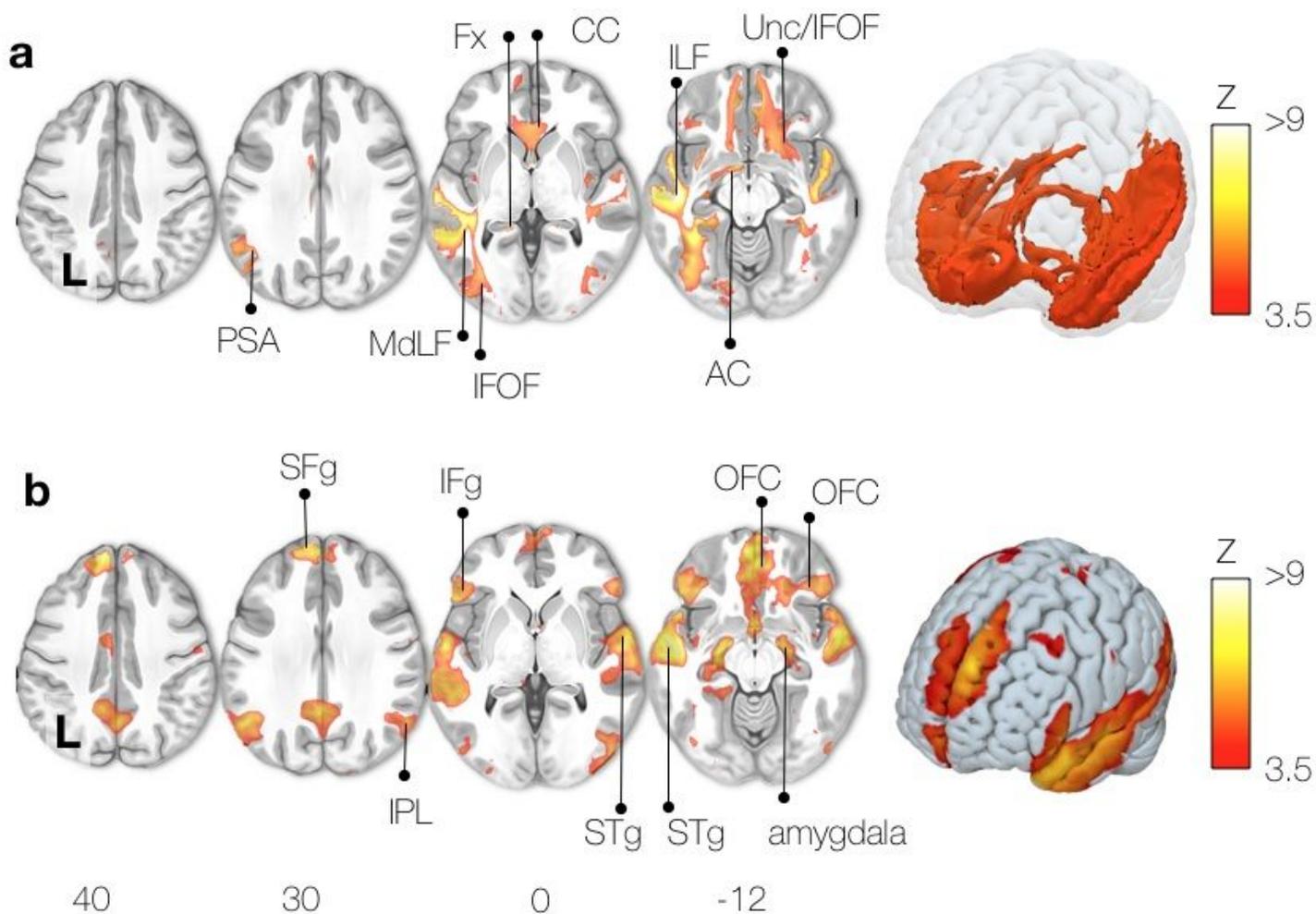

Figure 6

Semantic system task activation network (a: Functionnectome, b: classic). PSA: Posterior Segment of the arcuate fasciculus; MdLF: Middle Longitudinal Fasciculus; IFOF: Inferior Fronto-Occipital Fasciculus; Fx: Fornix; CC: Corpus Callosum; ILF: Inferior Longitudinal Fasciculus; Unc: Uncinate fasciculus; AC: Anterior Commissure; SFg: Superior Frontal gyrus; IFg: Inferior Frontal gyrus; IPL: Inferior Parietal Lobe; STg: Superior Temporal gyrus; OFC: orbital frontal cortex; hipp: hippocampus.

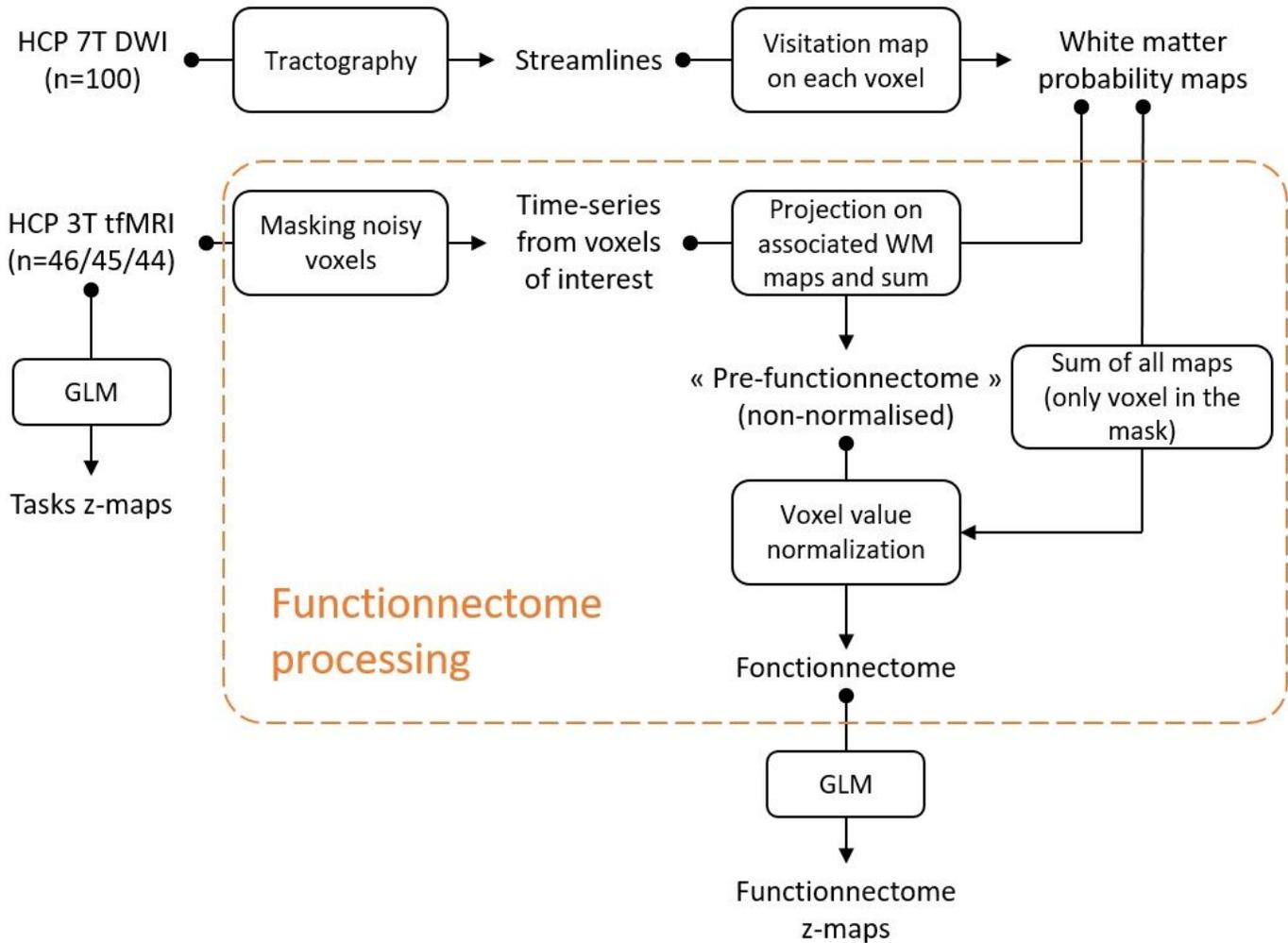

Figure 7

Flowchart of methods pipeline

Supplementary Files

This is a list of supplementary files associated with this preprint. Click to download.

- [Supmat.pdf](#)