

How much does the plain chest radiograph underestimate the extent of disease in subclinical pulmonary tuberculosis?

Angela Lau

University of Alberta

Christopher Lin

University of Alberta

James Barrie

University of Alberta

Christopher Winter

University of Alberta

Gavin Armstrong

University of Alberta

Mary Lou Egedahl

University of Alberta

Alexander Doroshenko

University of Alberta

Courtney Heffernan

University of Alberta

Leyla Asadi

University of Alberta

Dina Fisher

University of Calgary

Catherine Paulsen

University of Alberta

Jalal Moolji

University of Alberta

Yiming Huang

University of Alberta

Richard Long (✉ rlong@ualberta.ca)

University of Alberta

Keywords: Chest Imaging in Tuberculosis

Posted Date: April 4th, 2022

DOI: <https://doi.org/10.21203/rs.3.rs-1451926/v1>

License:   This work is licensed under a Creative Commons Attribution 4.0 International License.

[Read Full License](#)

Abstract

Subclinical pulmonary tuberculosis (PTB) is a recently described intermediate state of great interest, but about which little is known. This study sought to estimate the extent to which chest radiographs (CXRs), as compared to computed tomographic (CT) scans, under-detect key radiologic features in subclinical PTB, and to interpret the clinical and public health relevance of the differences. Diagnostic CXRs and CT scans of the thorax and neck in a 16-year cohort of subclinical PTB patients in Canada were re-acquired and read by two independent readers and arbitrated by a third reader. Logistic regression models were fit to determine how likely CXR features can be detected by CT scan versus CXR after adjustment for age and sex. Among 296 subclinical patients, CXRs were available in 286 (96.6%) and CT scans in 94 (32.9%). CXR features in patients with and without CT scans were comparable. Lung cavitation was 4.77 times (95% CI, 1.95–11.66), endobronchial spread 19.36 times (95% CI, 8.05–46.52), and moderate/far-advanced parenchymal disease 3.23 times (95% CI, 1.66–6.30), more common on CT scan than CXR. We conclude that the extent to which CXRs under-detect key radiologic features in subclinical PTB is substantial. This may have public health and treatment implications.

Introduction

Subclinical tuberculosis (TB) is one of two recently described intermediate states, the other being incipient TB, that occur between TB infection and symptomatic pulmonary TB (PTB) [1, 2]. It has been defined as “a state of disease due to viable *Mycobacterium tuberculosis* that does not cause TB-related symptoms but does cause other abnormalities that can be detected using existing radiologic or microbiologic assays” [1, 2]. As the earliest detectable disease state, subclinical PTB has generated great interest. Its importance to public health is potentially substantial given that such patients may continue to interact with others as normal for extended periods of time before being diagnosed and treated, or spontaneously reverting to an inactive state [1–5].

In a large representative sample of adult culture-positive PTB patients in Canada, and using a strict case definition, we found that the proportion of patients who were determined to be subclinical, i.e. literally asymptomatic, was 21.0% [6]. Most subclinical PTB patients were discovered during one or other active case-finding exercise, such as the screening of immigration referrals, the screening of close contacts of sputum smear-positive clinical patients, or the screening of extrapulmonary TB patients for evidence of concomitant PTB [7–10]. Only 11.2% were found to be smear-positive and the vast majority (86.4%) of those who were HIV-seronegative and did not have relapse/retreatment disease (i.e. they had new-active disease) had either no or minimal lung parenchymal disease on chest radiograph [6]. The present study is an extension of this earlier study. Herein we seek to measure the extent to which the chest radiograph under-detects key radiologic features, in particular cavitation and extent of parenchymal disease in subclinical PTB. To do so we determined how likely a range of radiographic features can be detected using computed tomography versus the chest radiograph.

Methods

We performed a retrospective cohort study wherein we identified all adults (age > 14 years) who were diagnosed with culture-positive PTB in the Province of Alberta, Canada (population 4,464,170 in 2021 [Statistics Canada]), between January 1, 2005 and December 31, 2020 [6]. Alberta Precision Laboratories, where all mycobacteriology in the province is performed, confirmed the culture status of each patient. Patients' symptom status, i.e. whether they had one or more TB-compatible respiratory (cough [dry or productive], hemoptysis, chest pain or dyspnea), or constitutional/systemic (weight loss, fever, night sweats, fatigue) symptom had been recorded by the public health nurse and/or the attending physician, at the time of diagnosis. Final determination of symptomatic versus asymptomatic was achieved through independent review of public health and hospital records by two members of the study team. Discrepancies were resolved by consensus. Patients with extrapulmonary TB who had no respiratory symptoms were considered asymptomatic for PTB, though they may have had symptoms localized to their other site(s) of disease.

Symptomatic (hereafter 'clinical') and asymptomatic (hereafter 'subclinical') PTB patients were described according to age, sex, country of birth (Canadian-born vs foreign-born), and mycobacteriologic features. The latter included smear status, average time-to-liquid-culture positivity of pre-treatment sputum or other airway secretion specimens; i.e. those specimens collected on or up to 8 weeks before the start date of treatment, and first-line anti-TB drug resistance. Laboratory cross-contamination was systematically excluded in all patients with a single smear-negative culture-positive specimen [11]. Patients who were HIV-seropositive or HIV-unknown and patients with relapse/retreatment disease or whose disease type was unknown, were excluded due to the potential impact HIV coinfection and/or past TB may have on the chest radiograph. Finally, subclinical patients were further described according to their reason-for-assessment: 1) immigration referral if foreign-born including immigrants, refugees, and some temporary residents whose admission to Canada is conditional on compliance with TB surveillance; 2) a concomitant diagnosis of extrapulmonary TB; 3) positive TST or IGRA identified during contact tracing, employment screening, or screening of patients at increased risk of developing reactivation TB if infected; or, 4) miscellaneous other.

The name, date of birth and personal health care number of subclinical PTB patients was used to identify records in the provincial picture archiving and communication system (PACs). The date of the posterior-anterior (PA) and lateral (LAT) chest images closest to the start date of treatment were recorded and images acquired. The dates of all computed tomographic (CT) scans of the thorax, or neck in those with cervical lymph node TB, performed in close proximity to the diagnostic chest radiograph were recorded and images acquired. Data abstraction forms were used to report and categorize the chest radiograph and CT scan features of PTB (see Supplement 1 and 2) [12]. Images were independently read by two chest radiologists (with 25 and 15 years of experience, respectively). Discrepant interpretations were resolved by a third chest radiologist (with 15 years of experience).

Chest Radiographic Features:

- i. Category: radiographic findings were categorized as 'typical' for adult-type PTB (upper lung zone predominant disease, with or without cavitation, but no discernable adenopathy), 'atypical' for adult-type PTB (abnormalities inconsistent with the definition of typical), or normal. Lung zones were determined by visualizing a perpendicular line from the apex of the lung to the hemidiaphragm and dividing the lung in half; the superior segment of the lower lobe was considered part of the upper lung zone.
- ii. Laterality: bilateral, unilateral, or normal.
- iii. Cavitation: cavitory or non-cavitory disease (a cavity defined as a gas filled space within pulmonary consolidation, a mass or a nodule); whether cavities were single or multiple and the internal diameter of the largest cavity.
- iv. Endobronchial spread: acinar shadows (multiple ill-defined nodules 4-8 mm in diameter).
- v. Adenopathy: enlarged hilar and/or mediastinal lymph nodes.
- vi. Extent of parenchymal disease: normal, minimal, moderately-advanced, far-advanced, or miliary according to criteria established by the US National Tuberculosis and Respiratory Disease Association (see supplement 3) [13]. In this definition, the presence of cavitation automatically infers either moderately- or far-advanced disease.

Incidental note was also made of the presence of volume loss, pleural thickening/retraction or effusion. If adenopathy alone was identified, i.e. the lung parenchyma appeared normal, the category was reported as atypical and the laterality and extent of disease were reported as normal. When the only abnormality was a single small (< 1cm) calcified nodule (granuloma), the radiograph was reported as normal. Normal radiographs included both PA and LAT views.

Computed Tomographic Features:

Category: typical, atypical, or normal as per the chest radiograph definition with the exception that when the only abnormality was enlarged lymph nodes and enlarged lymph nodes had not been reported on the corresponding chest radiograph the scan was reported as typical

- i. Laterality: unilateral or bilateral or normal.
- ii. Endobronchial spread: either centrilobular nodules or opacities (well defined lesions 2 to 4 mm separated by >2 mm from the pleural surface or interlobular septa) with or without "tree-in-bud" (a branching linear structure with more than one contiguous branching site) or poorly defined nodules 5 to 8 mm in diameter [14], or both.
- iii. Cavitation: as per the chest radiograph, whether single or multiple, the internal diameter of the largest cavity.
- iv. Adenopathy: hilar or mediastinal lymph node enlargement defined as a node >10 mm short axis diameter.

- v. Extent of parenchymal disease: normal, minimal, moderately-advanced, far-advanced as per the chest radiograph definition; determination to include review of coronal sections

The scan type (thorax or neck), date of performance, and parameters (i.e. enhanced or non-enhanced; collimation) were recorded. A CT of the neck was accepted in cervical lymph node TB patients if, i) it extended to the main carina, and ii) the only abnormality, if any, on the corresponding chest radiograph was above the level of the main carina. As per the chest radiograph, note was also made of the presence or absence of volume loss, pleural thickening/retraction or effusion.

Statistical Analysis:

To assess differences between the demographic and mycobacteriologic features in subclinical and clinical patients, we used chi square or Fisher's exact test for categorical variables and t-test for continuous variables. To quantify the level of agreement between readers for radiographs and CT scans, we report generalized kappa statistics. The difference in proportions of radiographic features present in patients who underwent a chest radiograph alone versus those who had both chest radiograph and CT scan were determined using chi square or Fisher's exact test. We fit logistic regression models to determine how likely radiographic features can be detected by the CT scan versus the chest radiograph, adjusted for universal confounders, age and sex. We use the conventional p value < 0.05 for statistical significance. Methods were performed in accordance with the relevant guidelines and regulations. All analyses were performed in STATA, version 14.0. Institutional approval was obtained from, and informed consent was waived by, the Health Research Ethics Board of the University of Alberta, protocol ID: PRO00108560.

Results

Over the 16 years 2005–2020, 1,656 adults were diagnosed with culture-positive PTB in Alberta; 347 (21.0%) subclinical, 1309 (79.0%) clinical. Of the 347 subclinical patients, 296 (85.3%) were HIV-seronegative and new-active; of the 1309 clinical patients, 1095 (83.7%) were HIV-seronegative and new-active. Compared to HIV-seronegative new-active clinical PTB patients, HIV-seronegative new-active subclinical PTB patients were more likely to be foreign-born (90.5% vs 80.6%), smear-negative (90.5% vs 43.4%), and have a longer time-to-culture positivity (median [IQR] 18.0 [14.5–25.0] vs 11.9 [7.0–17.0] days), see Table 1. Almost half of the subclinical patients (144 or 48.6%) had been assessed as immigration referrals. Of those who were assessed because of concomitant extrapulmonary TB (n = 44), 35 (79.5%) had cervical lymph node TB. Of those who were assessed because of a positive TST/IGRA (n = 35), 21 (60.0%) were contacts of smear-positive clinical PTB. The remaining subclinical patients (n = 73 or 24.7%) had their PTB identified incidentally during work-up of other conditions such as cancer or trauma.

Chest radiographs were available in 327 of the 337 HIV-seronegative subclinical patients (97.0%), 286 new-active and 41 relapse/retreatment. CT scans were available in 98 of the 337 HIV-seronegative subclinical patients (29.1%), 94 new-active and 4 relapse/retreatment. Inter-reader variability was

assessed on all images, see Table 2. Kappa statistics for the chest radiograph showed substantial agreement (0.61–0.80) for category, laterality, lymph node enlargement, and extent of parenchymal disease, and moderate agreement (0.41–0.60) for cavitation and endobronchial spread. Kappa statistics for the CT scan showed almost perfect agreement (0.81–0.99) for category, laterality, cavitation, and extent of disease, substantial agreement for lymph node enlargement, and moderate agreement for endobronchial spread. As previously reported (6), subclinical patients with relapse/retreatment PTB were significantly more likely to be smear-positive and have more extensive disease on chest radiograph; hence their chest images were excluded from further analysis.

Typical adult-type PTB was present on chest radiograph in 68.2% of HIV-seronegative new- active subclinical PTB patients (82.2% of those whose radiograph was abnormal), see Table 3. Normal chest radiographs were not uncommon (17.5%); 15 or 30% of patients with a normal chest radiograph were TB contacts with a positive TST or IGRA. Bilateral disease was present in 24.5%. Cavitation and evidence of endobronchial spread (acinar shadows) were uncommon, 6.6% and 7.1%, respectively. Cavities, when present, were usually small (median internal diameter 13.0 mm; IQR 9.5 to 16.0 mm) and singular (73.7%). Most patients with cavitation on chest radiograph had a typical adult-type PTB pattern of disease (17/19 or 89.5%). Intrathoracic lymph node enlargement was rare (3.1%); in 2 (22.2%) patients it was associated with cervical lymph node TB. The “extent of parenchymal disease” was normal in 18.9% and minimally abnormal in 67.5%. Volume loss and pleural thickening/retraction were uncommon (15.9% and 10.6%, respectively), while pleural effusion was rare (2.8%), data not shown. Radiographic features in subclinical patients who had or had not undergone a CT scan were similar, with the exception of radiograph category which was more likely to be atypical in those who underwent a CT scan versus those who did not.

Of the 286 HIV-seronegative, new-active subclinical patients with chest imaging, 94 (32.1%) had undergone both a chest radiograph and a CT scan (Fig. 1). The median (IQR) time between the two studies was 10 (2 to 27) days. There were 86 scans of the thorax and 8 scans of the neck. The median (IQR) collimation was 1.0 (1.0 to 2.5); 68 scans (72.3%) were thin section (≤ 2 mm); 62 (66.0%) scans were enhanced. Going from one diagnostic imaging modality to another (chest radiograph to CT scan), the odds of having bilateral disease were 1.95 times (confidence interval [CI] 1.01–3.74), cavitation 4.77 times (CI 1.95–11.66), endobronchial spread 19.36 times (CI 8.05–46.52), intrathoracic lymph node enlargement 6.56 times (CI 2.15–20.02), and extensive parenchymal disease 3.23 times (CI 1.66–6.30), higher, see Table 4 and Fig. 2. Cavities were usually small, median (IQR) internal diameter 8.5 mm (5.5 to 11.5 mm) and singular (65.4%). Most patients with cavitation on CT scan had “typical” adult-type disease (23/26 or 88.5%). Volume loss was present in 26.6%; pleural thickening/retraction and pleural effusion in 8.5% and 8.5%, respectively, data not shown.

Of the 14 patients who had no lung parenchymal disease on chest radiograph (12 with completely normal chest radiographs, 2 with intrathoracic lymph node enlargement only), 7 had minimal and 1 had moderately-advanced disease (with cavitation) on CT scan (see Fig. 3). Endobronchial spread on CT scan

was more likely in those with than those without lung parenchymal disease on chest radiograph (52/80 [65.0%] vs 4/14 [28.6%], $p < 0.02$).

Discussion

After careful review of clinical and public health records by two independent reviewers and exclusion of laboratory case contamination, we found that 21.4% of incident HIV-seronegative, new-active culture-positive PTB patients in this high-income, low incidence setting were subclinical. Most HIV-seronegative, new-active subclinical patients were foreign-born persons whose disease was discovered during one or other active case-finding exercise: the screening of immigration referrals, the screening of extrapulmonary patients for pulmonary disease, or the screening of TB contacts or others with a positive TST/IGRA. They were usually AFB smear-negative (90.5%) and had, on average, long times-to-liquid-culture positivity (median [IQR] 18.0 [14.5–25.0] days). Most (86.4%) had minimal or no lung parenchymal abnormality on chest radiograph. But, importantly from a public health and possibly a treatment perspective, the chest radiograph significantly under-detected key features of disease; cavitation was 4.77 times, endobronchial spread 19.36 times, and extensive lung parenchymal disease 3.23 times more likely to be present on CT scan than chest radiograph.

While many of the classical features of adult-type PTB were present on plain chest radiograph in this cohort of HIV-seronegative, new-active subclinical PTB patients, others were notably absent. Most patients whose chest radiograph was abnormal had a typical pattern of adult-type PTB – upper lung zone predominant disease, with or without cavitation, but no discernable adenopathy [15]. Cavitation on the other hand, while previously reported to be present on chest radiograph in 30–50% of adult-type PTB patients [16–18], was present in only 6.6% of subclinical PTB patients. Likewise, endobronchial spread (acinar shadows), known to be highly correlated with cavitation and smear positivity, and reported to be present on chest radiograph in approximately 20% of adult PTB patients [16, 17] was present in only 6.7% of subclinical PTB patients. Remarkably, normal chest radiographs were present in 17.5% of subclinical PTB patients. They have previously been reported in a proportion of adolescents and adults with primary PTB [16], but we found that only 30% of our subclinical patients with a normal chest radiograph could be linked to recent TB contact and thus be considered to have primary PTB. Moreover, intrathoracic adenopathy, another, albeit less common, feature of primary PTB in adolescents and young adults, was rare, present in only 9 (3.1%) subclinical PTB patients, none of whom could be linked to recent TB contact.

That the CT scan was much more sensitive than the chest radiograph in the detection and characterization of both parenchymal disease and intrathoracic lymph node enlargement; cavitation (27.7% vs 7.4%), moderate to far advanced or miliary disease (42.6% vs 19.2%), and lymph node enlargement (22.3% vs 5.3%), was not surprising given the higher resolution of CT [19, 20]. However, the magnitude of the differences in the frequencies of features on CT scan versus chest radiograph were larger than has been previously reported for adult-type PTB. For example, with respect to cavitation and endobronchial spread, differences of 58% vs 22% (2.6 fold) and 98% vs 24% (4.1 fold), respectively, have

been reported in the past using high resolution CT [14]), whereas we saw 3.7 fold and 9.1 fold differences, respectively, in these two features in subclinical patients. While this may in part reflect improvements in CT scan performance characteristics (e.g. collimation, temporal resolution), it may also reflect a proportionately greater limitation of the chest radiograph in subclinical disease. We are aware of only one other study that has reported on the CT scan findings in subclinical PTB [21]. This study was performed in South Korea and although their inclusion criteria for subclinical patients differed somewhat from our own (their patients were older aged [> 18 years vs > 14 years in our study] and may or may not have been culture-positive [all of our patients were culture-positive]), the frequencies of key findings were only slightly higher than those we report; cavitation 44.4%, “tree-in-bud” (endobronchial spread) 69.1%, and multiple lobe involvement (more extensive disease) (29.6%).

Notably in the above South Korean cohort, where thin collimation was presumably used, and in our own cohort where thin collimation was mainly used, evidence of endobronchial spread was not a uniform finding. As noted only 59.6% (28.6% of those with no lung parenchymal disease on chest radiograph) of our subclinical PTB patients had evidence of endobronchial spread on CT scan. Early reports of CT scan findings in adult-type PTB suggested that evidence of endobronchial spread was present in virtually all active PTB patients, with the exception of those with miliary disease, regardless of CT scan collimation [14, 22, 23]. Closer scrutiny of that literature, however, suggests that when sputum smear-negative culture-positive PTB patients alone were studied, the proportion with evidence of endobronchial spread on CT scan was closer to 90% [24–26]. While the presence of endobronchial lesions on high resolution CT may prove helpful in making a distinction between active and inactive PTB disease on chest radiograph [14, 23], their absence clearly does not rule out active subclinical PTB disease. The pathologic correlates of lung parenchymal disease in that subset of HIV-seronegative, new-active subclinical PTB patients with no evidence of endobronchial spread on CT scan, would be of special interest [14, 27].

The global pandemic of COVID-19, caused by severe acute respiratory virus 2 (SARS-CoV2), has rekindled interest in the question of asymptomatic PTB transmission. COVID-19 has shown that asymptomatic infection can be important in disease transmission [28]. In our subclinical patients smear-positivity and evidence of cavitation on chest radiograph, known predictors of the infectiousness of PTB, were uncommon [29–31]. However, cavitation and more extensive disease were much more common on CT scan. And others have found that these same features, along with a typical pattern of disease on CT scan, have been associated with smear-positivity [24, 26, 32]. Although most of our patients were smear-negative, we have previously shown that shorter times-to-culture positivity, an indicator of a higher bacillary burden or more metabolically active bacteria [33, 34], and therefore, theoretically, a greater likelihood of transmission, were associated with more extensive disease on chest radiograph [6]. Almost certainly there is a radiologic/mycobacteriologic gradient of transmission risk within subclinical PTB source cases, as is known to be the case in PTB source cases in general. This same gradient may ultimately prove to be useful in determining the duration of treatment necessary to cure subclinical PTB [35, 36].

Strengths of our study include the size of the cohort, the quality and completeness of the epidemiologic, radiologic and mycobacteriologic data, and the prospective interpretation of the radiographs and CT scans by multiple highly qualified readers. Limitations include the study's retrospective design which meant that not all patients underwent a CT scan, though chest radiographic features in those who had or had not been scanned were comparable. The only exception was radiograph category, which likely reflected the greater probability that an atypical pattern would prompt the ordering of a CT scan. Some CT scans (those of the neck) only included the lung apices; scanners and scan parameters varied. Our inter-reader variability analysis, however, suggests that there was little ambiguity about the findings. Finally, though most radiographs and CT scans were performed contemporaneously, this was not always so.

We conclude that when strictly defined, most subclinical PTB patients in Canada have minimal or no lung parenchymal disease on chest radiograph. However, when CT scans are performed in the same patients, the chest radiograph may be shown to significantly under-detect the presence of key features of potential importance to transmission risk and treatment duration.

Declarations

ACKNOWLEDGEMENT

The authors are very grateful to the staff of the Edmonton TB Clinic, Calgary TB Clinic and the Provincial TB Clinic, Alberta Health Services, Alberta, Alberta Precision Laboratories, Alberta and the Radiology and Diagnostic Imaging Department, University of Alberta Hospital, Edmonton, Alberta, for their valuable contributions to this study.

COMPETING INTERESTS

The authors declare no competing interests.

AUTHOR CONTRIBUTIONS:

A.L. and R.L. conceived the study. All authors were responsible for the database. R.L. was responsible for study supervision. A.L., R.L., and A.D. analyzed and interpreted the data. R.L. and A.L. drafted the manuscript. All authors read, reviewed and approved the manuscript.

DATA AVAILABILITY:

The datasets used and/or analysed during the current study are available from the corresponding author on reasonable request.

References

1. Drain, P. K., et al. Incipient and subclinical tuberculosis: a clinical review of early stages and progression of infection. *Clin Microbiol Rev* 2018;**31**(4):e00021-18. doi:10.1128/CMR.00021-18.
2. Kendall, E. A., Shrestha, S., Dowdy, D.W. The epidemiological importance of subclinical tuberculosis. A critical reappraisal. *Am J Respir Crit Care Med* 2021;**203**(2):168–174. doi:10.1164/rccm.202006-2394PP.
3. Frascella, B., et al. Subclinical tuberculosis disease - a review and analysis of prevalence surveys to inform definitions, burden, associations and screening methodology. *Clin Infect Dis* 2021 Aug 2;**73**(3):e830-e841. doi: 10.1093/cid/ciaa1402.
4. Dowdy, D.W., Basu, S., Andrews, J.R. Is passive diagnosis enough? The impact of subclinical disease on diagnostic strategies for tuberculosis. *Am J Respir Crit Care Med* 2013;**187**(5):543–551. doi:10.1164/rccm.201207-1217OC.
5. Esmail, H., Dodd, P. J., Houben, R. M. G. J. Tuberculosis transmission during the subclinical period: could unrelated cough play a part? *Lancet Respir Med* 2018;**6**(4):244–246.
6. Lau, A., et al. The radiographic and mycobacteriologic correlates of subclinical pulmonary tuberculosis in Canada: A retrospective cohort study. *Chest* 2022 Feb 2:S0012-3692(22)00214-8. doi: 10.1016/j.chest.2022.01.047. Epub ahead of print. PMID: 35122750.
7. Chan, I. H., Kaushik, N., Dobler, C. C. Post-migration follow-up of migrants identified to be at increased risk of developing tuberculosis at pre-migration screening: a systematic review and meta-analysis. *Lancet Infect Dis* 2017;**17**(7):770–779.
8. Long, R., et al. Is there a fundamental flaw in Canada's post-arrival immigrant surveillance system for tuberculosis? *PLoS One* 2019;**14**(3):e0212706.
9. Bekken, G. K., et al. Identification of subclinical tuberculosis in household contacts using exposure scores and contact investigations. *BMC Infect Dis* (2020)<bvertical-align:super;> </bvertical-align:super;>**20**:96.
10. Parimon, T., Spitters, C. E., Muangman, N., Euathrongchit, J., Oren, E., Narita, M. Unexpected pulmonary involvement in extrapulmonary tuberculosis patients. *Chest* 2008;**134**:589–594.
11. Small, P. M., et al. Molecular strain typing of *Mycobacterium tuberculosis* to confirm cross contamination in the mycobacteriology laboratory and modification of procedures to minimize occurrence of false-positive cultures. *J Clin Microbiol* 1993;**31**(7):1677–1682.
12. Expert Panel on Thoracic Imaging: Ravenel, J. G., et al. ACR Appropriateness Criteria® Imaging of Possible Tuberculosis. *J Am Coll Radiol* 2017;**14**(5S):S160-165.
13. Falk, A., et al. Classification of pulmonary tuberculosis In: *Diagnostic Standards and Classification of Tuberculosis*. 12th Edition. New York: National Tuberculosis and Respiratory Disease Association; 1969:68–76.
14. Im, J. G., et al. Pulmonary tuberculosis: CT findings—early active disease and sequential change with antituberculous therapy. *Radiology* 1993;**186**(3):653–660.
15. Lau, A., et al. Chest radiograph patterns and the transmission of tuberculosis: implications for automated systems. *PLoS One* 2016;**11**(4):e0154032.

16. Hadlock, F. P., Park, S. K., Awe, R. J., Rivera, M. Unusual radiographic findings in adult pulmonary tuberculosis. *AJR* 1980;**134**:1015–1018.
17. Woodring, J. H., et al. Update: the radiographic features of pulmonary tuberculosis. *AJR* 1986;**146**:497–506
18. Heffernan, C., et al. Prompt recognition of infectious pulmonary tuberculosis is critical to achieving elimination goals: a retrospective cohort study. *BMJ Open Respir Res* 2020;**7**(1):e000521.
19. Lee, K. S., Im, J-G. CT in adults with tuberculosis of the chest: Characteristic findings and role in management. *AJR* 1995;**164**:1361–1367
20. Skoura, E., Zumla, A., Bomanji, J.. Imaging in tuberculosis. *Int J Infect Dis* 2015;**32**:87–93.
21. Min, J., et al. Clinical profiles of subclinical disease among pulmonary tuberculosis patients: a prospective cohort study in South Korea. *BMC Pulm Med* 2020;**20**(1):316.
22. Long, R., et al. Pulmonary tuberculosis treated with directly observed therapy. Serial changes in lung structure and function. *Chest* 1998;**113**:933–943.
23. Hatipoglu, O. N., et al. High resolution computed tomographic findings in pulmonary tuberculosis. *Thorax* 1996;**51**:397–402.
24. Matsuoka, S., et al. Relationship between CT findings of pulmonary tuberculosis and the number of acid-fast bacilli on sputum smears. *Clin Imaging* 2004;**28**(2):119–123.
25. Nakanishi, M., et al. Utility of high- resolution computed tomography for predicting risk of sputum smear-negative pulmonary tuberculosis. *Eur J Radiol* 2010;**73**:545–550.
26. Yeh, J. J., et al. Identifying the most infectious lesions in pulmonary tuberculosis by high-resolution multi-detector computed tomography. *Eur Radiol* 2010;**20**:2135–2145.
27. Itoh, H., et al. Radiologic-pathologic correlations of small lung nodules with special reference to peribronchiolar nodules. *AJR* 1978;**130**:223–231
28. Johansson, M. A., et al. SARS-CoV-2 Transmission from People Without COVID-19 Symptoms. *JAMA Netw Open* 2021;**4**(1):e2035057.
29. Marks, S. M., et al. Outcomes of contact investigations of infectious tuberculosis patients. *Am J Respir Crit Care Med* 2000;**162**(6):2033–2038. doi: 10.1164/ajrccm.162.6.2004022.
30. Bailey, W. C., et al. Predictive model to identify positive tuberculosis skin test results during contact investigations. *JAMA* 2002;**287**(8):996–1002.
31. Asadi, L., et al. How much do smear-negative patients really contribute to tuberculosis transmission? Re-examining an old question with new tools. *Lancet EClinicalMedicine* 2022;**43**:101250.
32. Ors, F., et al. High-resolution CT findings in patients with pulmonary tuberculosis: correlation with the degree of smear positivity. *J Thorac Imaging* 2007;**22**(2):154–159.
33. Bark, C. M., et al. Time to detection of *Mycobacterium tuberculosis* as an alternative to quantitative cultures. *Tuberculosis* 2011;**91**(3):257–259.
34. Diacon, A. H., et al. Time to positivity in liquid culture predicts colony forming unit counts of *Mycobacterium tuberculosis* in sputum specimens. *Tuberculosis* 2014;**94**:148–151.

35. Nahid, P., et al. Official American Thoracic Society/Centers for Disease Control and Prevention/Infectious Diseases Society of America Clinical Practice Guidelines: Treatment of Drug-Susceptible Tuberculosis. *Clin Inf Dis* 2016; **63**:e147–e195.
36. Imperial, M. Z., et al. A patient-level pooled analysis of treatment-shortening regimens for drug-susceptible pulmonary tuberculosis. *Nat Med* 2018;**24**:1708–1715

Tables

TABLE 1. Demographic and Mycobacteriologic Features in HIV-seronegative, New-Active Pulmonary Tuberculosis Patients by Symptom Status; Reason for Assessment of Subclinical Patients

Features	PTB Patients			p-value
	Total	Subclinical No (%)	Clinical No (%)	
No. Assessed	1391	296	1095	
Age (years)				0.098
15-64	1009 (72.5)	226 (76.4)	783 (71.5)	
>64	382 (27.5)	70 (23.6)	312 (28.5)	
Sex				0.066
Male	789 (56.7)	154 (52.0)	635 (58.0)	
Female	602 (43.3)	142 (48.0)	460 (42.0)	
Population Group				0.00006
Canadian-born	240 (17.3)	28 (9.5)	212 (19.4)	
Foreign-born	1151 (82.7)	268 (90.5)	883 (80.6)	
Smear Status				<0.00001
Positive	648 (46.6)	28 (9.5)	620 (56.6)	
Negative	743 (53.4)	268 (90.5)	475 (43.4)	
Time to Culture-Positivity (days)*				0.0001
Mean ± SD	14.9 ± 9.0	20.9 ± 9.1	13.3 ± 8.3	
Median (IQR)	13.3 (8.5-18.6)	18.0 (14.5-25.0)	11.9 (7.0-17.0)	
Drug-Resistance[†]				0.890
Yes	144 (10.4)	30 (10.1)	114 (10.4)	
No	1247 (89.6)	266 (89.9)	981 (89.6)	

Reason for Assessment [‡]		
Immigration Referral	144 (48.6)	
EPTB	44 (14.9)	N/A
Positive TST/IGRA	35 (11.8)	
Miscellaneous	73 (24.7)	

Abbreviations: HIV human immunodeficiency virus; PTB pulmonary tuberculosis; SD standard deviation; IQR interquartile range; EPTB extrapulmonary tuberculosis; TST tuberculin skin test; IGRA interferon gamma release assay; NA not applicable

* If multiple pre-treatment specimens were culture-positive, the average time to culture-positivity was used

† Resistance to one or more first-line anti-tuberculosis drugs

‡ See text for a full description of the reason for assessment

TABLE 2: Expert Inter-Reader Variability of Subclinical PTB Chest Radiograph and Computed Tomogram Interpretation

Imaging Modality	Feature*	Agreement	Kappa Statistic	95% CI
Chest Radiograph	Category	Substantial	0.745	0.672-0.819
	Laterality	Substantial	0.723	0.655-0.791
	Cavitation	Moderate	0.483	0.317-0.649
	Endobronchial Spread	Moderate	0.441	0.257-0.645
	Lymph Node Enlargement	Substantial	0.657	0.401-0.914
	Extent of Disease	Substantial	0.681	0.604-0.758
Computed Tomogram	Category	Almost perfect	0.829	0.713-0.944
	Laterality	Almost perfect	0.882	0.799-0.966
	Cavitation	Almost perfect	0.975	0.928-1.000
	Endobronchial Spread	Almost perfect	0.504	0.340-0.667
	Lymph Node Enlargement	Moderate	0.789	0.640-0.938
	Extent of Disease	Substantial	0.800	0.700-0.899

* See text for definition of chest radiographic and computed tomographic features; see reference #13 and the online Supplement 3 for definition of extent of disease

TABLE 3. Chest Radiographic Features of Subclinical Pulmonary Tuberculosis in Patients With and Without a Computed Tomographic Scan

Feature	Total No. (%)	Subclinical PTB Cases		p-value
		CXR Alone	CXR and CT	
		No (%)	No (%)	
No. Assessed	286	192	94	
Category				
Typical	195 (68.2)	133 (69.3)	62 (66.0)	0.037
Atypical	41 (14.3)	21 (10.9)	20 (21.3)	
Normal	50 (17.5)	38 (19.8)	12 (12.8)	
Laterality				
Unilateral Disease	162 (56.6)	106 (55.2)	58 (61.7)	0.438
Bilateral Disease	70 (24.5)	46 (24.0)	22 (23.4)	
Normal	54 (18.9)	40 (20.8)	14 (18.9)	
Cavitation				
Yes	19 (6.6)	12 (6.3)	7 (7.4)	0.703
No	267 (93.3)	180 (93.8)	87 (92.6)	
Acinar Shadows*				
Yes	19 (6.7)	12 (6.9)	7 (7.4)	0.728
No	264 (93.3)	177 (93.7)	87 (92.6)	
Lymph Node Enlargement				
Yes	9 (3.1)	4 (2.1)	5 (5.3)	0.16
No	277 (96.9)	188 (97.9)	89 (94.7)	
Extent of Parenchymal Disease				

Normal	54 (18.9)	14 (14.9)	0.179
		40 (20.8)	
Minimal	193 (67.5)	131 (68.2)	62 (66.0)
Moderately Advanced	37 (12.9)	20 (10.4)	17 (18.1)
Far Advanced	0 (0.0)	0 (0.0)	0 (0.0)
Miliary	2 (0.7)	1 (0.5)	1 (1.1)

Abbreviations: CT computed tomography; PTB pulmonary tuberculosis; OR odds ratio; CI confidence interval; CXR chest x-ray

* Information on acinar shadows on the chest radiograph was unavailable in three patients

TABLE 4. Detection of Radiologic Features Among Subclinical PTB Patients by Diagnostic Imaging Modality*

Feature	Radiograph No (%)	CT Scan No (%)	OR (95% CI)	p-value
No. Assessed	94	94		
Category				
Typical	62 (66.0)	69 (73.4)		
Atypical	20 (21.3)	20 (21.3)	1.36 (0.72-2.55)	0.339
Normal	12 (12.8)	5 (5.3)		
Laterality				
Unilateral	58 (61.7)	52 (55.3)		
Bilateral	22 (23.4)	36 (38.3)	1.95 (1.01-3.74)	0.046
Normal	14 (18.9)	6 (6.4)		
Cavitation				
Yes	7 (7.4)	26 (27.7)	4.77 (1.95-11.66)	0.001
No	87 (92.6)	68 (72.3)		
Endobronchial Spread				
Yes	7 (7.4)	56 (59.6)	19.36 (8.05-46.52)	0.000
No	87 (92.6)	38 (40.4)		
Lymph Node Enlargement				
Yes	5 (5.3)	21 (22.3)	6.56 (2.15-20.02)	0.001

No	89 (94.7)	73 (77.7)		
Extent of Parenchymal Disease				
Normal	14 (14.9)	7 (7.4)		
Minimal	62 (66.0)	47 (50.0)		
Moderately Advanced	17 (18.1)	35 (37.2)	3.23 (1.66-6.30)	0.001
Far Advanced		1 (1.1)		
Miliary	1 (1.1)	4 (4.3)		

Abbreviations: PTB pulmonary tuberculosis; CT computed tomography; OR odds ratio; CI confidence interval

*Adjusted for age and sex

Figures

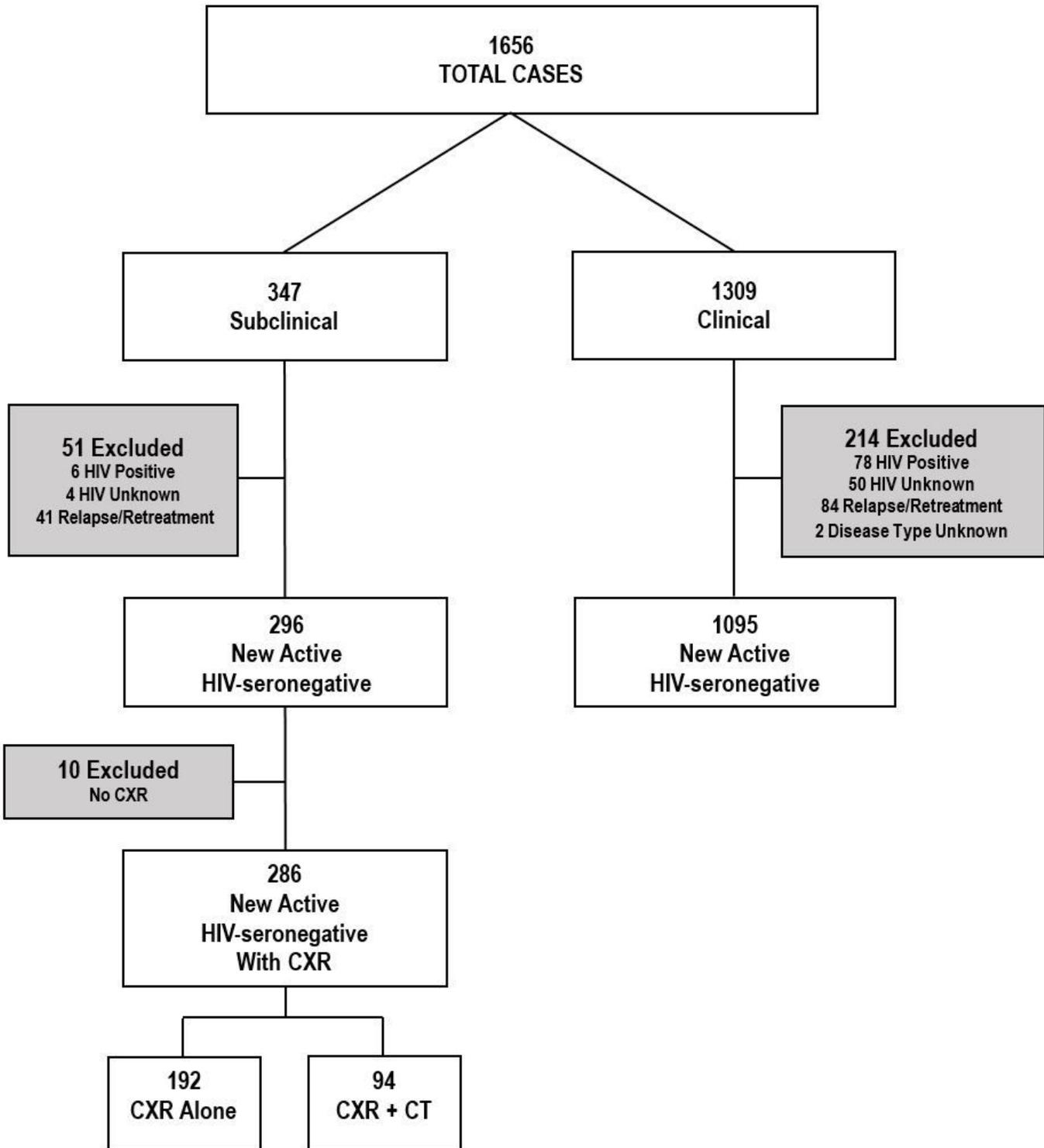

Figure 1

Adult culture-positive pulmonary tuberculosis patients in the Province of Alberta, Canada, 2005-2020. Chest radiographs were performed in all but 10 of the HIV-seronegative, new active subclinical patients and all 41 of the HIV-seronegative relapse/retreatment subclinical PTB patients. CT scans were performed in 94 of the 286 HIV-seronegative new active subclinical PTB patients with chest radiographs and 4 of the 41 HIV-seronegative relapse/retreatment subclinical PTB patients with chest radiographs.

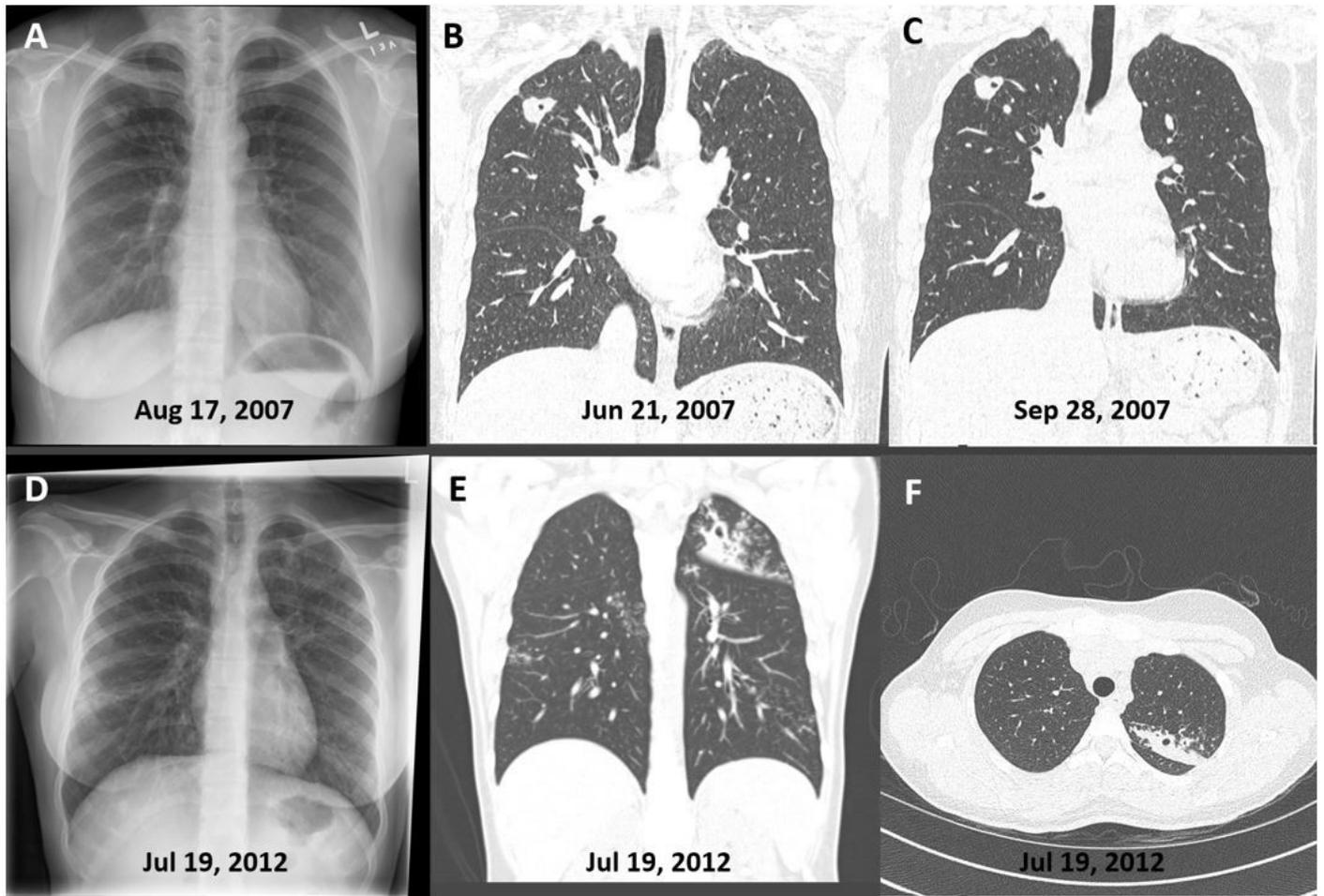

Figure 2

A, B, C. Frontal chest radiograph (**A**) and thin section (1.0 mm) coronal reformat computed tomographic (CT) images (**B** and **C**) in a patient diagnosed with smear-negative, culture-positive subclinical pulmonary tuberculosis on August 28, 2007. A small cavity is visible on CT scan but not on chest radiograph; the abnormality in the right upper lobe is stable over several months.

D, E, F. Frontal chest radiograph (**D**), a multiplanar reformation (MPR) coronal CT image (3mm) (**E**) and a 1 mm transverse CT image through the upper thorax (**F**) in a patient diagnosed with smear-negative, culture-positive subclinical pulmonary tuberculosis on July 26, 2012. Cavitation is visible on CT scan but not on chest radiograph; endobronchial spread is more visible on CT scan than on chest radiograph.

Radiologic Features

Subclinical PTB Patients with a Normal Chest Radiograph or No Lung Parenchymal Abnormality on Chest Radiograph

		1	2	3	4	5	6	7	8	9	10	11	12	13	14
Category	Typical		■	■		■	■	■	■	■		■	■		
	Atypical	■		■	■	■	■	■						■	■
	Normal			■		■	■	■			■				
Laterality	Unilateral	■		■	■	■	■	■		■		■	■	■	
	Bilateral		■	■		■	■	■	■						
	Normal			■		■	■	■			■				■
Cavitation	Yes			■		■	■	■	■						
	No	■	■	■	■	■	■	■		■	■	■	■	■	■
Acinar Shadows	Yes			■		■	■	■	■		■	■	■	■	■
	No	■	■	■	■	■	■	■		■	■	■	■	■	■
Adenopathy	Yes			■		■	■	■	■					■	■
	No	■	■	■	■	■	■	■	■	■	■	■	■	■	■
Extent of Disease	Normal			■		■	■	■			■				■
	Minimal	■	■	■	■	■	■	■		■		■	■	■	■
	Mod-Adv			■		■	■	■	■						
	Far-Adv			■		■	■	■							
	Miliary			■		■	■	■							

Figure 3

Computed tomographic (CT) scan results in patients who had normal chest radiographs (n=12, patients 1-12) and in patients whose chest radiographs were abnormal but showed no lung parenchymal abnormality (n=2, patients 13 and 14). Positive findings are indicated by a black box ■. Back-shaded columns (3, 5,6, 7) refer to patients who had a CT scan of the neck. Patients #3, 5, 6, 7, and 10 had concomitant cervical lymph node TB. Patients #9 and #12 were close contacts of smear-positive clinical

patients. The chest radiograph and CT scan in patient #8 were performed on the same day.
Abbreviations: CXR chest x-ray; MOD moderately; ADV advanced

Supplementary Files

This is a list of supplementary files associated with this preprint. Click to download.

- [Supplement.docx](#)