

Diagnostic Workup for Endometrioid Borderline Ovarian Tumors (eBOT) Requires Histopathological Evaluation of the Uterus

Juliane Reichenbach

Ludwig-Maximilians-Universität München: Ludwig-Maximilians-Universität München

<https://orcid.org/0000-0001-6124-1893>

Elisa Schmoeckel

Ludwig Maximilians University Munich Faculty of Medicine: Ludwig-Maximilians-Universität München
Medizinische Fakultät

Sven Mahner

Ludwig Maximilians University Munich Faculty of Medicine: Ludwig-Maximilians-Universität München
Medizinische Fakultät

Fabian Trillsch (✉ fabian.trillsch@med.uni-muenchen.de)

Ludwig-Maximilian-University of Munich <https://orcid.org/0000-0002-1860-4350>

Case report

Keywords: endometrioid borderline ovarian tumor, uterine curettage, fertility preservation, endometrial disorders, ovarian metastases, endometrial cancer, cervical cancer, reproductive oncology, fertility-sparing surgery

Posted Date: February 4th, 2021

DOI: <https://doi.org/10.21203/rs.3.rs-168805/v1>

License:   This work is licensed under a Creative Commons Attribution 4.0 International License.

[Read Full License](#)

Version of Record: A version of this preprint was published at Journal of Ovarian Research on July 7th, 2021. See the published version at <https://doi.org/10.1186/s13048-021-00839-4>.

Abstract

Background

For young borderline ovarian tumor (BOT) patients, preservation of the uterus was incorporated as an accepted option into treatment guidelines. For the endometrioid subtype (eBOT) however, adequate histological evaluation is challenging and might be associated with synchronous endometrial disorders or misinterpreted as spread from uterine primaries.

Case presentation

We report the cases of two young patients with eBOT who underwent treatment according to current guidelines. In both cases, unexpected findings of invasive uterine carcinomas were established in final histopathological evaluation.

Conclusions

This constellation highlights the challenging diagnostic workup of BOT and underlines that uterine curettage is indispensable for eBOT to exclude uterine primary tumors when fertility preservation is planned. Accordingly, this procedure needs to be included in recommendations for diagnostic workup and the potential risk should be clearly stated in treatment guidelines.

Background

Borderline ovarian tumors (BOT) are epithelial tumors described as an intermediate form between malignant and benign neoplasms with enhanced atypical cellular proliferation but without invasive growth pattern [1]. In accordance with ovarian cancer, six different histological subtypes are distinguished: serous and mucinous histology accounting for approximately 95 % of all BOT, and the infrequent forms of endometrioid, clear cell, seromucinous and Brenner Borderline tumors [1]. Endometrioid histology (eBOT) represents approximately 2-3 % of all BOT. Histopathologically, eBOT consist of atypical endometrioid glands or cysts located in fibrous stroma without stroma invasion and originate from either ovarian epithelial cells or endometriosis [1]. Due to its low incidence, histopathological evaluation is challenging and it is difficult to give evidence based recommendations for treatment and follow-up.

According to ovarian cancer, comprehensive surgical staging for BOT in general includes bilateral salpingoophorectomy, exploration of the whole abdominal cavity with peritoneal washings, an omentectomy and multiple peritoneal biopsies. Due to low risk for tumor involvement, hysterectomy can be omitted following informed consent to reduce operative morbidity if this procedure is not necessary for complete cytoreduction [2]. Minimally invasive surgical approach has been accepted to be safe for early stage disease with small volume and in the absence of extensive peritoneal implants [3, 4].

Given that a considerable number of BOT occur in women of reproductive age, discussion of fertility conservation is important and preserving at least parts of one ovary and the uterus has become widely accepted for patients with desire to get pregnant [3, 4]. According to the low risk for invasive recurrence of 0,5 % after fertility sparing surgery, current ESGO recommendations discuss that preservation of the uterus should be considered even if intact ovarian tissue cannot be preserved [5]. So far, biological, pathological, and molecular behavior as well as different therapeutic approaches according to the histological subtype are not specifically addressed in most treatment recommendations [3]. Albeit not frequently observed, simultaneous occurrence of endometrial disorders in the uterus has been reported [1, 6]. In this context, the following two clinical cases will emphasize the importance of an adequate diagnostic workup of patients with suspected eBOT to exclude an invasive extraovarian primaries.

Case Presentation 1

A 36-year old nulliparous female patient presented to our emergency department with lower abdominal pain, general discomfort, and elevated inflammatory markers. Vaginal examination was unremarkable with a non-suspicious cervix. On vaginal ultrasonography, bilateral adnexal masses with both cystic and solid aspects as well as a remarkable hyperperfusion were noted (**Figure 1 a, b**), suspicious for tubo-ovarian abscesses. During emergency laparoscopy, ruptured ovarian tumors with up to 8 cm sized cauliflower-like masses comprised of small cysts foremost of the right, but also of the left ovary were detected (**Figure 2 a, b**) and an enucleation of the cystic structures was performed.

On histopathological examination, a neoplasm with adeno-papillary growth of the inner female genital tract was described and the diagnosis of an eBOT with microinvasion of up to 1 mm was established. Following thorough postoperative discussion of the treatment options and their clinical impact, the patient decided against a fertility preserving approach favoring radical surgery including hysterectomy. Subsequently, laparoscopic staging was performed with hysterectomy, bilateral salpingo-oophorectomy, infracolic omentectomy and extensive peritoneal staging. In final histopathological results, an unexpected, HPV-high risk associated, intracervical endometrioid adenocarcinoma of the cervix uteri with a transversal diameter of 12 mm was diagnosed so that this was attributed as the primary tumor with ovarian metastases (**Figure 3 a-f**). Consistent with HPV high-risk association, the tumor showed strong immunohistochemical expression of p16 in the ovary and in the endocervix. CT scan of the thorax and abdomen showed no other distant metastases so that a subsequent laparoscopic lymph node staging was carried out to excluded tumor-infiltrated pelvic or para-aortic lymph nodes. Accordingly, final histopathological assessment led to a tumor stage of pT1b1 with ovarian metastases, pN0, L0, V0, Pn0, G2, R0, FIGO IB1. As individual decision making, an extended adjuvant treatment was applied consisting of chemoradiation followed by chemotherapy with four cycles paclitaxel and carboplatin according to the protocol of the currently recruiting OUTBACK trial (NCT01414608).

Case Presentations 2

Before presentation to our hospital, the 27-year old nulliparous female, was diagnosed with a left-sided endometrioid BOT at an external institution. She had already undergone fertility-sparing surgery with adequate staging procedures including left-sided salpingo-oophorectomy and omentectomy by open surgery. External histopathological findings revealed a single peritoneal implant in the left paracolic gutter. Three months later she presented for first consultation to our department with a highly suspicious contralateral ovary in vaginal ultrasound (**Figure 4 a, b**).

According to her explicit request for fertility preservation, we performed a re-laparotomy with salpingo-oophorectomy of the right side and cryoconservation of healthy appearing ovarian tissue. To increase oncological safety in this constellation, hysteroscopy and curettage was additionally performed. Pathological evaluation revealed a progression of the previously diagnosed eBOT to a well-differentiated endometrioid ovarian carcinoma limited to the ovary and sized 25 mm, positive peritoneal washings and a corresponding FIGO stage IC3 with accompanying superficial endometriosis in peritoneal biopsies. Unexpectedly, uterine curettage revealed an endometrioid endometrial cancer (**Figure 5 a-d**). As a consequence, completion surgery consisting of a total abdominal hysterectomy, pelvic and para-aortic lymphadenectomy was performed. No further peritoneal lesions were noted. Histopathological examination diagnosed a moderately differentiated endometrioid endometrial cancer without extrauterine tumor growth with a corresponding FIGO stage IA (pT1a pN0 (0/65) L0 V0 Pn0 G2 R0). While both carcinomas of the ovary and of the endometrium displayed similar histomorphological and immunohistochemical characteristics, the possibility of an ovarian dissemination of the endometrial carcinoma could not be ruled out at this point. However, due to the limited extent of the endometrial cancer and the patient's history of eBOT, it appeared more likely that two independent carcinomas developed synchronously. No mismatch repair deficiency was detected. Finally, an adjuvant mono chemotherapy consisting of six cycles carboplatin was recommended.

Discussion And Conclusions

Almost one third of all patients diagnosed with BOT are aged under 40 years and the preservation of fertility plays an important role in therapeutic decisions [7]. Fertility-sparing surgical approach - defined as the conservation of the uterus and at least parts of one ovary – combined with a proper surgical staging has become therapeutic standard for the management of BOT in young patients over the past years [4, 5].

BOT represent a histopathologically heterogenous group of ovarian masses that are both, from clinical and subjective diagnostic criteria, difficult to determine [1]. In vaginal ultrasound, only one to two thirds of all cases are adequately diagnosed prior to surgery [8]. Definite diagnosis necessitates histopathological evaluation but frozen section analysis serves as important decision-making tool for further intraoperative procedures in this context [5].

eBOT in particular, represent a rare subtype of BOT challenging to be histopathologically distinguished from metastases of gastrointestinal, endocervical or endometrial adenocarcinomas as they show

comparable immunohistochemical characteristics [1]. Previous studies reported on up to half of all cases of patients with eBOT having concomitant disorders of the endometrium and occasionally even synchronous endometrioid adenocarcinoma of the uterus, especially in younger and nulliparous patients [9, 10]. Endometriosis cysts, endometrioid adenofibroma and, in particular, deep infiltrating endometriosis with epithelial atypia are frequently associated with eBOT and appear as possible precursor lesions for the development of eBOT which then has potential to further progress to low-grade endometrioid carcinoma. While the differentiation between eBOT and endometrioid adenocarcinoma is not always straightforward, similar and foremost architectural criteria can be applied as to determine atypical hyperplasia from well-differentiated endometrioid adenocarcinoma of the uterine corpus [5, 10, 11].

Although a conservative surgical approach is associated with higher rates of recurrence in remaining ovarian tissue [12], fertility sparing surgery is considered to be oncologically safe as these recurrences are unlikely to undergo malignant transformation, estimated at only 0.5 % and still 2 % for advanced disease [3, 4]. Whether the histological subtype of the BOT should be taken into consideration for the surgical management, is still subject of discussion [3, 5]. Due to its low incidence, there is not much data on the oncological safety of fertility sparing surgery in patients diagnosed with eBOT, but previous studies have reported that invasive recurrences of eBOT may occur [6, 9]. While different research groups highlight the importance of uterine curettage and the need of an adequate follow-up in case of a fertility sparing therapeutic approach [1, 9], most international guidelines and treatment recommendations do not specifically address the importance to exclude an extraovarian primary in case of eBOT diagnosis when a fertility conserving approach is envisaged [5, 13-15].

Both presented cases in this report underwent surgical treatment after initial histologic diagnosis of an eBOT and were confronted with unexpected findings of invasive carcinomas of the uterus in histopathological evaluation. In the first case, dissemination of an endometrioid adenocarcinoma of the cervix uteri to the ovaries was initially misinterpreted as a bilateral eBOT at primary diagnosis. The second case was diagnosed with a contralateral invasive recurrence of an eBOT progressed to a well-differentiated endometrioid ovarian carcinoma and a synchronous endometrioid endometrial cancer in uterine curettage. Whether these two occurred as two independent synchronous carcinomas or whether there was an ovarian dissemination from the uterus could not be finally attributed.

Nonetheless, both cases clearly emphasize the indispensability of uterine diagnostics to exclude primary uterine neoplasm in case of eBOT diagnosis with an envisaged fertility sparing approach. Therefore, patients need to undergo uterine curettage when the uterus should be preserved to prevent possible underdiagnosis of a malignant primary tumor. This could result in wrong treatment decisions with a consecutive undertreatment from an oncologic perspective. Especially in patients designated to get pregnant, this might worsen the prognosis as there is a considerable risk for a delayed diagnosis of ovarian or uterine pathologies. Therefore, the requirement of uterine curettage as part of diagnostic workup to exclude endometrial pathology in case of eBOT with envisaged fertility preservation needs to be stated more prominent in treatment guidelines for young patients with BOT.

Abbreviations

CT - computertomography

BOT - borderline ovarian tumor

eBOT - endometrioid borderline ovarian tumor

ESGO - European Society of Gynaecological Oncology

FIGO - Fédération Internationale de Gynécologie et d'Obstétrique

HPV - human papillomavirus

Declarations

Consent for publication

Written informed consent was obtained from both patients for publication of this case report and accompanying images. A copy of the written consent is available for review by the Editor-in-Chief of this journal.

Availability of data and materials

Not applicable.

Competing interests

The authors declare that they have no competing interests.

Funding

This research was funded by internal resources of the LMU Munich Medical Faculty.

Authors' contributions

FT created the concept of the manuscript. JR and FT wrote the manuscript. SM and FT participated in clinical and operative care of both patients. ES was responsible for the pathological evaluation. All authors revised and approved the final version of the manuscript.

Acknowledgements

Our acknowledgement deserve Dr. Alexander Burges, Dr. Bastian Czogalla, Dr. Tom Degenhardt and Christina Buschmann of the Department of Obstetrics and Gynecology, Ludwig-Maximilian-University of Munich, that contributed to the presented report participating in clinical and operative care of both patients. Furthermore, we would like to thank Prof. Dr. Doris Mayr of the Department of Pathology, Ludwig-Maximilian-University of Munich, for her participation on the pathological evaluation.

References

1. Hauptmann S, Friedrich K, Redline R, Avril, S. Ovarian borderline tumors in the 2014 WHO classification: evolving concepts and diagnostic criteria. *Virchows Arch.* 2017;**470**:125–142.
2. Menczer J, Chetrit A, Sadetzki S, National Israel Ovarian Cancer Group. The effect of hysterectomy on survival of patients with borderline ovarian tumors. *Gynecol. Oncol.* 2012;**125**:372–375.
3. Morice P, Uzan C, Fauvet R, Gouy S, Duvillard P, Darai E. Borderline ovarian tumour: pathological diagnostic dilemma and risk factors for invasive or lethal recurrence. *Lancet Oncol.* 2012;**13**:e103-115.
4. Trillsch F, Ruetzel JD, Herwig U, Doerste U, Woelber L, Grimm D, et al. Surgical management and perioperative morbidity of patients with primary borderline ovarian tumor (BOT). *J. Ovarian Res.* 2013;**6**:48.
5. Colombo N, Sessa C, du Bois A, Ledermann J, McCluggage WG, McNeish I, et al. ESMO–ESGO consensus conference recommendations on ovarian cancer: pathology and molecular biology, early and advanced stages, borderline tumours and recurrent disease. *Ann. Oncol.* 2019;**30**:672–705.
6. Jia S, Zhang J, Yang J, Xiang Y, Liang Z, Leng J. Risk of synchronous endometrial disorders in women with endometrioid borderline tumors of the ovary. *J. Ovarian Res.* 2018;**11**:30.
7. Harter P, Gershenson D, Lhomme C, Lecuru F, Ledermann J, Provencher DM, et al. Gynecologic Cancer InterGroup (GCIg) consensus review for ovarian tumors of low malignant potential (borderline ovarian tumors). *Int. J. Gynecol. Cancer Off. J. Int. Gynecol. Cancer Soc.* 2014;**24**:S5-8.
8. Yazbek J, Raju KS, Ben-Nagi J, Holland T, Hillaby K, Jurkovic D. Accuracy of ultrasound subjective “pattern recognition” for the diagnosis of borderline ovarian tumors. *Ultrasound Obstet. Gynecol. Off. J. Int. Soc. Ultrasound Obstet. Gynecol.* 2007;**29**:489–495.
9. Uzan C, Berretta R, Rolla M, Gouy S, Fauvet R, Darai E, et al. Management and prognosis of endometrioid borderline tumors of the ovary. *Surg. Oncol.* 2012;**21**:178–184.
10. Bell KA, Kurman RJ. A clinicopathologic analysis of atypical proliferative (borderline) tumors and well-differentiated endometrioid adenocarcinomas of the ovary. *Am. J. Surg. Pathol.* 2000;**24**:1465–1479.
11. Roth L, Emerson R, Ulbright T. Ovarian Endometrioid Tumors of Low Malignant Potential: A Clinicopathologic Study of 30 Cases With Comparison to Well-Differentiated Endometrioid

Adenocarcinoma. Am. J. Surg. Pathol. 2003;**27**:1253–1259.

12. Vasconcelos I, Mendes M de S. Conservative surgery in ovarian borderline tumours: A meta-analysis with emphasis on recurrence risk. Eur. J. Cancer 2015;**51**:620–631.
13. Wagner U, Reuß A. S3-Leitlinie „Diagnostik, Therapie und Nachsorge maligner Ovarialtumoren“: Leitlinienprogramm Onkologie, Deutsche Krebsgesellschaft, Deutsche Krebshilfe, AWMF: Langversion 3.0 AWMF-Registernummer: 032/0350L. Forum (Genova) 2019;**34**:413–415.
14. National Collaborating Centre for Cancer (UK). Ovarian Cancer: The Recognition and Initial Management of Ovarian Cancer, National Institute for Health and Clinical Excellence: Guidance. National Collaborating Centre for Cancer (UK), Cardiff (UK) 2011.
15. Morgan RJ, Armstrong DK, Alvarez RD, Bakkum-Gamez JN, Behbakht K, Chen L-M, et al. Ovarian Cancer, Version 1.2016, NCCN Clinical Practice Guidelines in Oncology. J. Natl. Compr. Cancer Netw. JNCCN 2016;**14**:1134–1163.

Figures

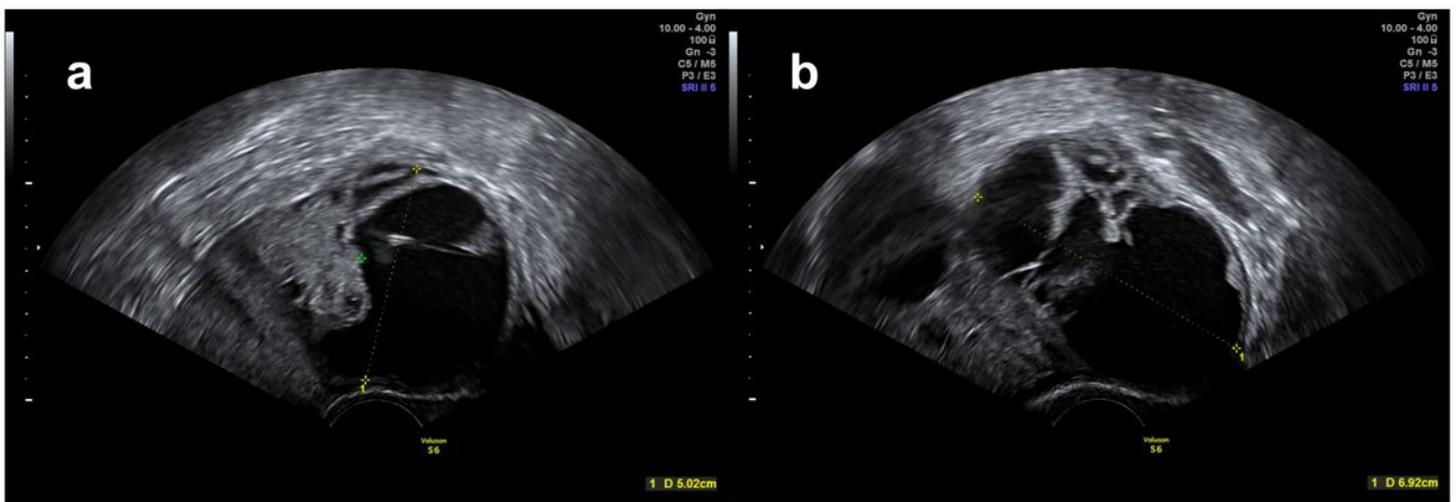

Figure 1

a, b Presentation at vaginal ultrasound Bilateral adnexal masses with both cystic and solid aspects as well as a remarkable hyperperfusion were noted at vaginal ultrasound. (a) left ovary, (b) right ovary

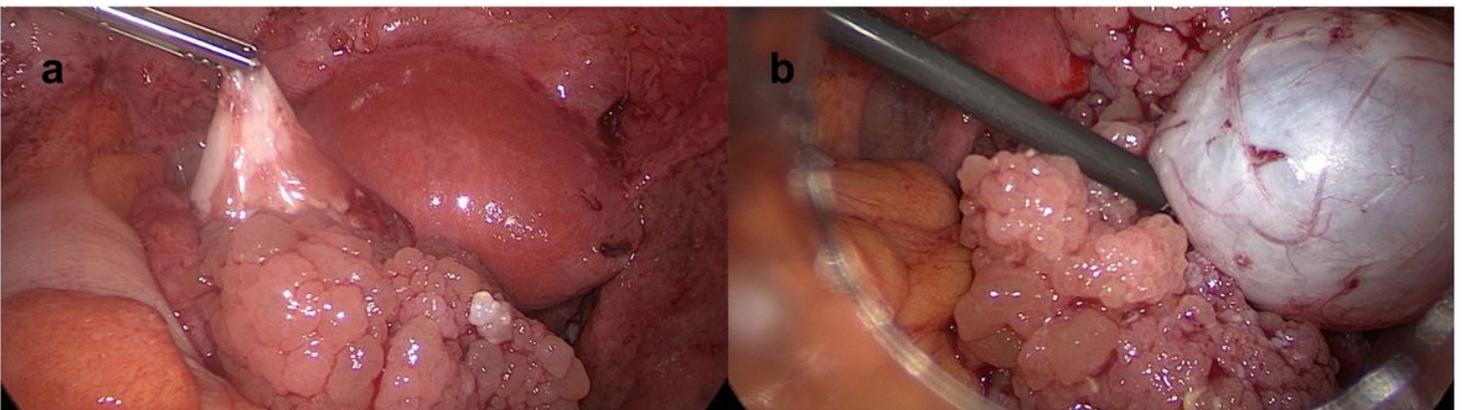

Figure 2

a, b Intraoperative findings Unlike the suspected bilateral tuboovarian abscesses, ruptured ovarian tumors with up to 8 cm sized cauliflower-like masses comprised of small cysts foremost of the right, but also of the left ovary were detected during emergency laparoscopy. (a) left ovary, (b) right ovary

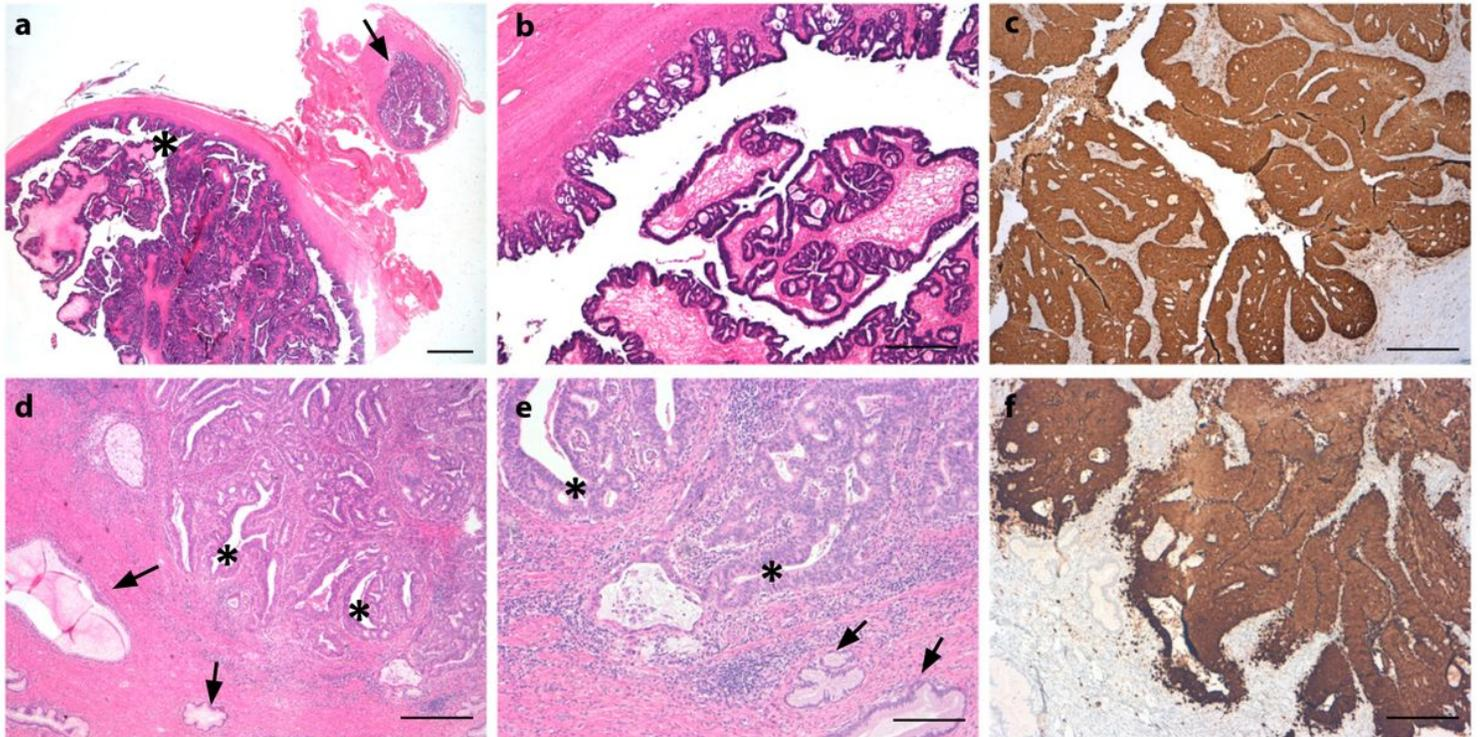

Figure 3

a-f Endometrioid adenocarcinoma of the cervix uteri with ovarian metastasis Ovary (a-b): Cystic enlarged ovary showing extensive papillary and cribriform proliferations of an endometrioid adenocarcinoma (asterisk); Adjacent is a normal tube (a, arrow). Scale bars: a = 3 mm, b = 500 μ m. Cervix (d-e): Adenocarcinoma with cribriform growth pattern (asterisk) in the endocervix next to normal endocervical glands (arrows). Scale bars: d = 500 μ m, e = 200 μ m. Consistent with HPV high-risk association the tumor shows strong immunohistochemical expression of p16 in the ovary (b) and in the endocervix (f). Scale bars: b and f = 500 μ m.

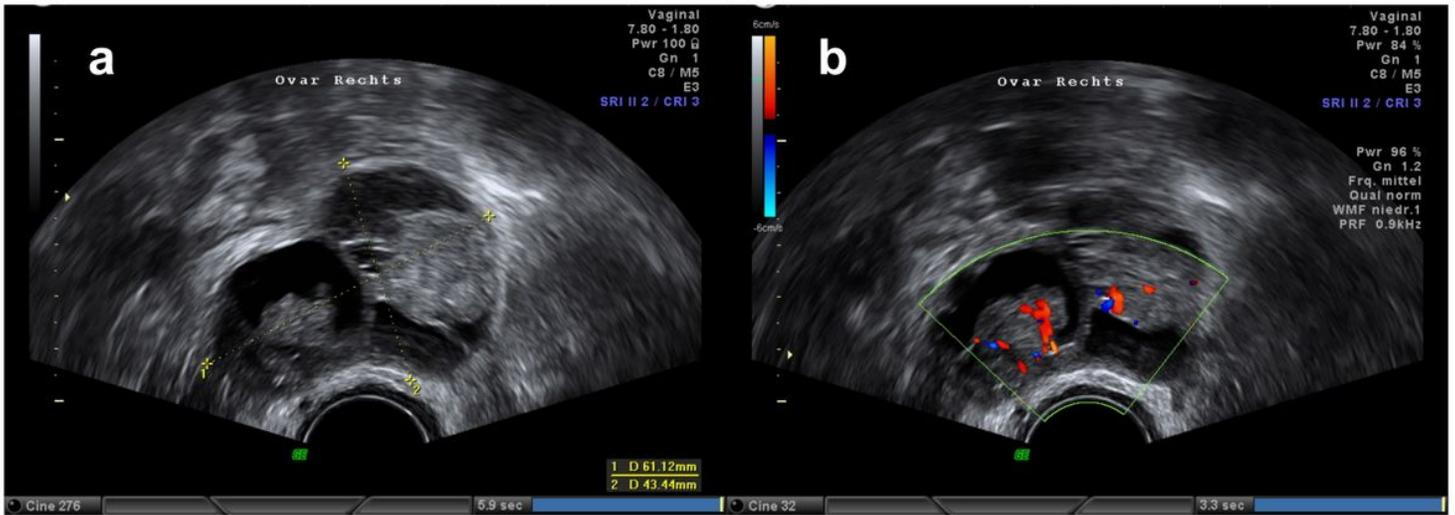

Figure 4

a, b Sonographic presentation at first consultation At vaginal ultrasound, the right ovary presented highly suspicious, consisting of cystic and solid aspects. (a) right sided ovarian tumor, (b) doppler ultrasonography of the ovarian tumor

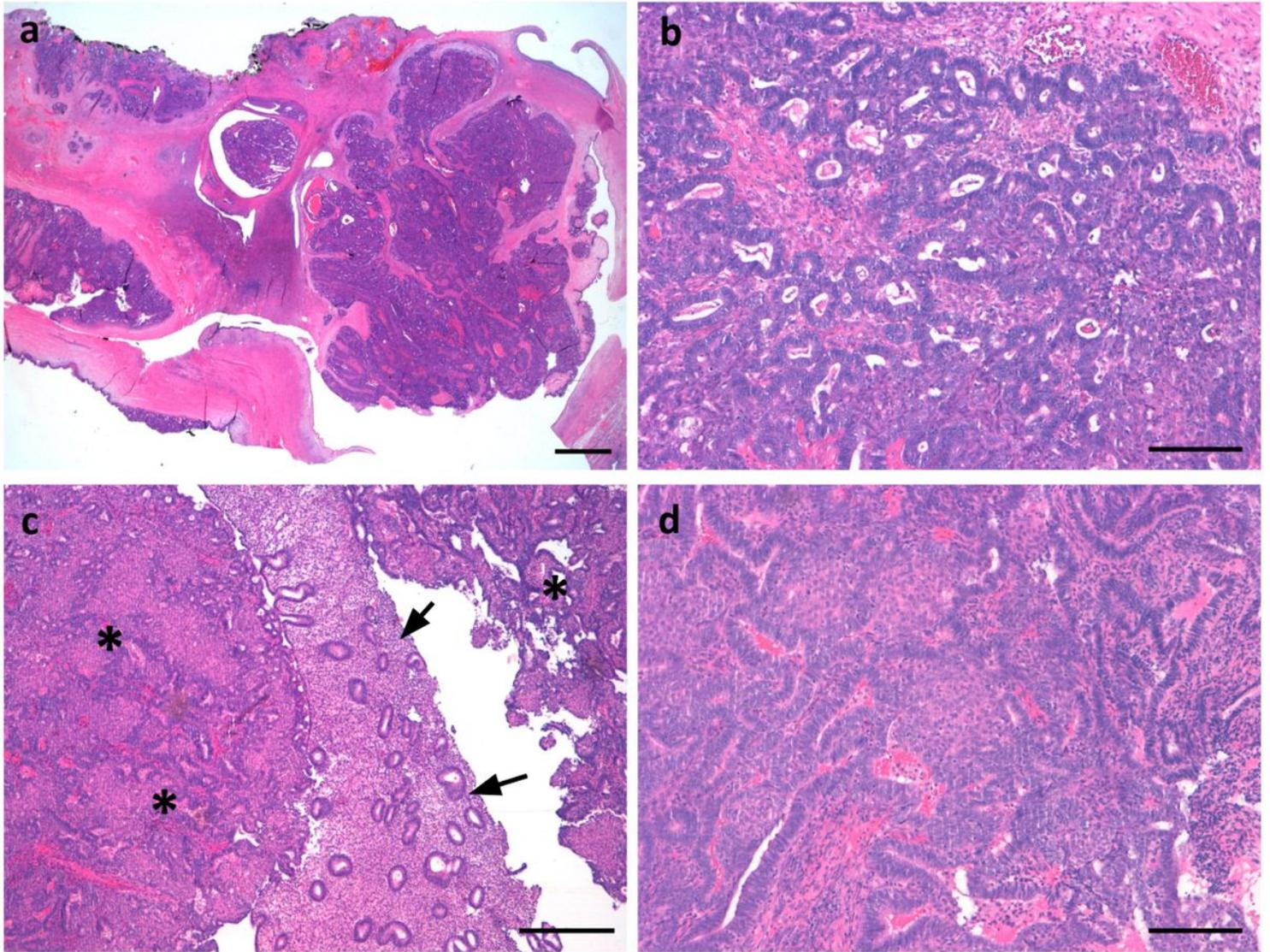

Figure 5

a-d Synchronous endometrioid adenocarcinoma of the ovary and the uterine corpus Ovary (a-b): Endometrioid adenocarcinoma with nodular proliferation and cribriform growth pattern within the ovary. Scale bars: a = 3 mm, b = 200μm Uterine corpus (c-d): Endometrioid adenocarcinoma in the uterine curettage (asterisk) next regular proliferative phase endometrium (arrows). Scale bars: c = 500μm, d = 200μm.