

[18F]FEPPA Pet Imaging for Monitoring CD68 Positive Microglia/Macrophage Neuroinflammation in Nonhuman Primates

Matthew Zammit

University of Wisconsin Madison

Yunlong Tao

University of Wisconsin Madison

Miles Olsen

University of Wisconsin Madison

Jeanette Metzger

University of Wisconsin Madison

Scott Vermilyea

University of Wisconsin Madison

Kathryn Bjornson

University of Wisconsin Madison

Maxim Slesarev

University of Wisconsin Madison

Walter Block

University of Wisconsin Madison

Kerri Fuchs

University of Wisconsin Madison

Sean Phillips

University of Wisconsin Madison

Viktorya Bondarenko

University of Wisconsin Madison

Su-Chun Zhang

University of Wisconsin Madison

Marina Emborg (✉ emborg@primate.wisc.edu)

University of Wisconsin Madison <https://orcid.org/0000-0002-9351-6641>

Brad Christian

University of Wisconsin Madison

Original research

Keywords: FEPPA, TSPO, CD68, microglia, macrophage, neuroinflammation, monkeys, graft

Posted Date: July 31st, 2020

DOI: <https://doi.org/10.21203/rs.3.rs-17421/v2>

License:   This work is licensed under a Creative Commons Attribution 4.0 International License.

[Read Full License](#)

Version of Record: A version of this preprint was published on August 6th, 2020. See the published version at <https://doi.org/10.1186/s13550-020-00683-5>.

Abstract

Purpose: The aim of this study was to examine whether the translocator protein 18-kDa (TSPO) PET ligand [^{18}F]FEPPA has the sensitivity for detecting changes in CD68 positive microglial/macrophage activation in hemiparkinsonian rhesus macaques treated with allogeneic grafts of induced pluripotent stem cell-derived midbrain dopaminergic neurons (iPSC-mDA).

Methods: *In vivo* positron emission tomography (PET) imaging with [^{18}F]FEPPA was used in conjunction with *postmortem* CD68 immunostaining to evaluate neuroinflammation in the brains of hemiparkinsonian rhesus macaques ($n = 6$) that received allogeneic iPSC-mDA grafts in the putamen ipsilateral to MPTP administration.

Results: Based on assessment of radiotracer uptake and confirmed by visual inspection of the imaging data, nonhuman primates with allogeneic grafts showed increased [^{18}F]FEPPA binding at the graft sites relative to the contralateral putamen. From PET asymmetry analysis of the images, the mean asymmetry index of the monkeys was $\text{AI} = -0.085 \pm 0.018$. Evaluation and scoring of CD68 immunoreactivity by an investigator blind to the treatment identified significantly more neuroinflammation in the grafted areas of the putamen compared to the contralateral putamen ($p = 0.0004$). [^{18}F]FEPPA PET AI showed a positive correlation with CD68 immunoreactivity AI ratings in the monkeys (Spearman's $\rho = 0.94$; $p = 0.005$).

Conclusion: These findings reveal that [^{18}F]FEPPA PET is an effective marker for detecting increased CD68 positive microglial/macrophage activation and demonstrate sufficient sensitivity to detect changes in neuroinflammation *in vivo* following allogeneic cell engraftment.

Introduction

Stem cell therapy shows great promise as a therapeutic strategy for many degenerative diseases such as Parkinson's disease (PD) (1,2). Specifically, use of induced pluripotent stem cell-derived dopaminergic neurons (iPSC-mDA) as opposed to embryonic stem cells is envisioned as a sustainable, less controversial method to obtain cell lines (3,4). Use of same-species donor (allogeneic) iPSC lines presents the advantage of being readily available. However, the cells can trigger an immune response in the host following engraftment as a result of expression of major histocompatibility complex (MHC) molecules by the iPSCs (5,6). *In vivo* imaging with positron emission tomography (PET) targeting activated microglia offers a promising method for monitoring the severity of the immune response following stem cell therapy, which is a critical step towards the clinical translation.

The mitochondrial translocator protein 18-kDa (TSPO) is highly expressed in activated macrophages and microglia in the brain and has been characterized as a biomarker for neuroinflammation (7–9). As a result, there has been a strong interest in the development of PET radiotracers targeting TSPO binding to track *in vivo* changes in inflammatory response without requiring invasive surgery or tissue biopsy (10). However, there are some limitations in the interpretation of microglial/macrophage activation via TSPO PET imaging (11). Specifically, microglial activation, like macrophage activation, is classically described

as pro-inflammatory (M1) or anti-inflammatory (M2) (12). However, this concept of static M1 or M2 activation has been challenged, as the inflammatory state of microglia cells can be fluid, rapidly changing in response to the microenvironment (13). As such, the upregulation of TSPO can be associated with both the elevated M1 and M2 states, and TSPO PET cannot distinguish between them (14), possibly because transition between states is a continuum that includes changes in cell size and morphology (13,15,16). Preclinical imaging studies designed to include a direct measure of microglia/macrophage changes by *postmortem* histological analysis can provide a basis to validate whether increases in TSPO PET signal correspond to increased microglial activation. In that regard, CD68 is a well-known marker for macrophage lineage cells. CD68 expression may be present in resting microglia (17), yet it is considered a marker of activated phagocytic microglia due to its lysosome labeling. Thus, CD68-immunoreactivity is used to identify activated microglia and macrophages in the brain parenchyma and cerebral blood vessels (17).

The prototypical TSPO PET radioligand, [^{11}C]-PK11195 and its enantiomer [^{11}C]-(*R*)-PK11195, have been used to provide a measure of neuroinflammation, but their sensitivity is strongly diminished due to low brain penetration, high nonspecific binding, and high plasma protein binding (18,19). Thus, a variety of second-generation TSPO radioligands have been developed to improve upon the deficiencies of [^{11}C]-PK11195 and provide more favorable *in vivo* imaging characteristics (20,21). Notable radioligands include [^{11}C]PBR28, [^{11}C]DPA713, [^{11}C]ER176, [^{18}F]PBR111, [^{18}F]DPA714, and [^{18}F]FEPPA (22,23), all providing higher TSPO-specific binding signal, but also revealing varied sensitivity to the binding affinity state determined by the single nucleotide polymorphism rs6971 (24,25). [^{18}F]FEPPA was developed in pursuit of a longer-lived labeling radionuclide (^{18}F : $t_{1/2}$ =109.8 minutes; ^{11}C : $t_{1/2}$ =20.3 minutes), providing improved counting statistics and the possibility of offsite radiopharmaceutical production and distribution (19). FEPPA ($K_i \approx 0.07$ nmol/L) in particular shows 3-fold higher affinity to TSPO than PBR28 ($K_i \approx 0.22$ nmol/L) and over ten times higher affinity than DPA713 and PK11195 ($K_i \approx 0.87$ and 1.29 nmol/L, respectively) (19). However, the advantages of this higher TSPO affinity are partly offset due to its larger non-displaceable distribution volume (26) and yield target to off-target signal that is comparable to [^{11}C]PBR28 (19,27).

The aim of this study was to assess whether [^{18}F]FEPPA PET can be used as an *in vivo* measure of CD68 positive microglial/macrophage activation in the brain, using a monkey model with stem cell-derived neuronal grafts. Taking advantage of an ongoing project in which hemiparkinsonian rhesus macaques were treated with allogeneic stem cell therapy, we compared *in vivo* [^{18}F]FEPPA PET uptake to *postmortem* CD68 brain expression to validate imaging findings.

Materials And Methods

Animals

Rhesus monkeys (*Macaca mulatta*) from the Wisconsin National Primate Research Center (WNPRC) at the University of Wisconsin-Madison, an AAALAC accredited facility, were used in this experiment. All procedures were performed in strict accordance with the recommendations in the National Research Council Guide for the Care and Use of Laboratory animals (2011) and were approved by the Institutional Animal Care and Use Committee (IACUC) at the University of Wisconsin-Madison (experimental protocol G00673). All efforts were made to minimize the number of animals used and to ameliorate any distress caused by the experimental procedures outlined in this report.

Six adult male rhesus macaques (9-13 years old; 8-19 kg) were rendered hemiparkinsonian by the administration of a unilateral (right) intracarotid artery injection of the neurotoxin 1-methyl-4-phenyl-1,2,3,6-tetrahydropyridine (MPTP) under sterile surgical conditions and isoflurane anesthesia, as previously described (28) (see Table 1 for animal information). Three to 12 months later, the monkeys received injections of allogeneic iPSC-mDA into the putamen ipsilateral to the MPTP dosing (right) under sterile surgical conditions and isoflurane anesthesia using validated methods (29). Briefly, iPSC-mDA were generated from rhesus fibroblasts (30), genomic edited to express mCherry and intracerebrally delivered using Real Time-Intraoperative Magnetic Resonance Imaging (RT-IMRI) for targeting (29,31,32). Each animal received approximately 15-20 million iPSC-mDA, distributed across three needle tracts with 2-3 deposits of 20-30 μ L per deposit. Twenty four months following brain surgery, the monkeys underwent [18 F]FEPPA PET scans (details below) under isoflurane anesthesia, as previously described (33). Approximately 72 hours after [18 F]FEPPA PET, animals were anesthetized with sodium pentobarbital (25 mg/kg iv) and transcardially perfused with heparinized saline, followed by 4% paraformaldehyde (PFA) as previously described (28,34) to minimize variation in the response to the allograft.

[18 F]FEPPA Radiochemistry

The synthesis of [18 F]FEPPA was modified from previous methods (35,36) to reduce precursor mass and improve high performance liquid chromatography (HPLC) separation of product from impurities. Radiolabeling was performed on an automated chemistry process control unit (CPCU). Aqueous [18 F]-fluoride was produced with a 16 MeV GE PETtrace cyclotron in a silver target via the $^{18}\text{O}(p,n)^{18}\text{F}$ reaction using enriched [^{18}O]H₂O. The solution was passed through an Accel Plus QMA Light Sep-Pak and eluted into a reaction vessel with 700 μ L of a 20% water in acetonitrile solution of potassium carbonate and kryptofix222, and rinsed with 700 μ L acetonitrile. Anhydrous acetonitrile was added to the solution and dried by azeotropic distillation. FEPPA tosylate precursor (2.0 mg) was dissolved in 0.4 mL anhydrous acetonitrile and added to the dry [18 F]-fluoride vial. Nucleophilic substitution was performed by heating at 90°C for 10 minutes to produce [18 F]FEPPA. The reaction mixture was taken up in 1.0 mL ethanol and passed through an Alumina N Plus Light Sep-Pak to remove free [18 F]-fluoride and kryptofix222. The solution containing [18 F]FEPPA was diluted with 0.5 mL DI H₂O and injected onto semipreparative HPLC for purification (Column: Phenomenex Luna C18, 10 μ m, 250x10 mm; mobile phase: 20/80 acetonitrile/H₂O + 0.5% formic acid; flow rate: 10 mL/min; UV wavelength: 254 nm). The collected fraction was diluted with 50 mL sterile water for injection, passed through a C18 Light Plus Sep-Pak, and

eluted with 1.0 mL ethanol and 9.0 mL bacteriostatic saline through a 0.22 μm filter into a sterile, pyrogen-free vial. 30 μL of the final product was injected onto analytic HPLC (Column: Intersil ODS-4, 5 μm , 150x4.6 mm; mobile phase: 40/60 acetonitrile/0.1 N ammonium formate; flow rate: 2.5 mL/min; UV wavelength: 254 nm) to assess the impurity profile of the final product.

PET imaging

Twenty four months following brain surgery, all animals underwent [^{18}F]FEPPA scans in a microPET Focus 220 scanner under isoflurane anesthesia, (1–3% in 100% O_2 , 1 L/min); vital signs (respiration, temperature, heart rate) were monitored throughout as described elsewhere (33). The monkeys were placed in the prone position with their head secured in a stereotaxic frame. After a 15-min transmission scan, radioligand was injected as an i.v. bolus (~185 MBq) over 30 s. Dynamic PET data were obtained for 2 h with conventionally increasing frame durations (6 x 30 s, 3 x 60 s, 2 x 120 s, 22 x 300 s). PET frames were reconstructed by 2D filtered back-projection using a ramp filter. PET images were processed and analyzed using Statistical Parametric Mapping 12 software (SPM12; Wellcome Department of Cognitive Neurology, London, UK). Time-activity curves were generated from the reconstructed PET time series data. Image frames from the 90-120 min duration were averaged, smoothed with a 4 mm Gaussian kernel, and registered to the MRI using a resting-state frame from the RT-IMRI following the final cell deposition. The 90-120 minute frame data was chosen at a sufficiently late time to avoid the bias of regional differences in radiotracer delivery (i.e. blood flow dependence), although the sensitivity to using earlier time windows was not examined. Region of interest (ROI) masks were generated for each iPSC-mDA graft site through segmentation of static frames of the RT-IMRI data collected during iPSC-mDA delivery. Precise ROIs of the grafts were drawn utilizing the signal voids in the RT-IMRI immediately following injection of the cell delivery vehicle using MRICron (University of South Carolina, South Carolina, USA) and were utilized for visual confirmation of [^{18}F]FEPPA binding at the graft location. Masks for the ipsi/contralateral cerebellum and ipsi/contralateral putamen were generated from a rhesus atlas in standardized space (37,38). The RT-IMRI data was spatially normalized to the rhesus template, and the resulting deformation fields were used to transform the ROI masks of the cerebellum and putamen into the native RT-IMRI space. PET voxel activity concentrations were normalized to the injected dose and NHP weight to generate standard uptake value (SUV) images utilizing the SPM12 software. The ROI masks were applied to the PET images to extract mean SUVs for each region. An asymmetry index (Equation 1) was calculated for the ipsilateral (SUV_R) and the contralateral putamen (SUV_L) to assess asymmetry in [^{18}F]FEPPA between hemispheres. Using the cerebellum as a control region, an asymmetry index was calculated for the ipsi- and contralateral cerebellum to assess whether any asymmetry was a global artifact of the image.

See formula 1 in the supplementary files.

Postmortem brain tissue processing and analysis

After the brains were retrieved, they were post-fixed for 24-48 hours in 4% PFA, cryoprotected in graded sucrose solutions, and then cut frozen (40 µm sections) on a standard sliding knife microtome (American Optical Corp. Model 860, Buffalo, NY, USA) as previously described (28,34). Serial coronal brain sections spanning the putamen from all monkeys were immunostained with antibodies against mCherry (1:2000, Thermo Fisher Scientific, Waltham, MA, USA; 1:200, secondary Goat Anti-Rat IgG Antibody, Vector Lab, Burlingame, CA, USA) or CD68 (1:3000, DakoCytomation, Glostrup, Denmark; 1:200 secondary Horse Anti-Mouse IgG Antibody, Vector Lab, Burlingame, CA, USA) and counterstained with Nissl to visualize brain anatomy. Immunostaining of tissue sections from all animals was performed in parallel and included negative and positive controls for each antibody (28,34).

Coronal brain sections immunostained against mCherry and CD68 were evaluated in a Zeiss Axioplan 2 imaging photomicroscope coupled to a MAC5000 high precision computer-controlled x-y-z motorized stage, and a MicroFire CX9000 camera. To minimize potential bias, an independent investigator evaluated mCherry immunostained tissue and selected the commissural and post-commissural putamen for evaluation of microglia/macrophage cell response. A different investigator, blind to the treatment, assessed the ipsi- and contralateral putamen of all subjects in three representative coronal brain sections (starting at the level of the anterior commissure and 960 µm apart) per subject that corresponded to the core of the graft. Tissue sections were first evaluated at low magnification (10X) to identify areas of CD68 immunoreactivity (CD68-ir). High magnification (40X) was then used to assess microglia/macrophage morphology.

Activated CD68-ir microglia/macrophages were defined as cells with dense rounded bodies (amoeboid conformation) and no or small thickened processes; resting microglia/macrophages were identified as small CD68-ir cells with thin ramifications (39,40) (Fig 1). Based on these criteria, the ipsi- and contralateral putamen of each brain tissue section was rated for CD68-ir microglia/macrophages activation from 0 to 4 using a semi-quantitative rating scale. The scoring system was: 0 = None, no more than 4 individual, small amoeboid CD68 labeled microglia/macrophages throughout the entire putamen; 1 = Weak, small amoeboid microglia/macrophages forming no more than 2 small, sparsely populated clusters, with no other microglia/macrophages scattered in the putamen; 2 = Minimal, small amoeboid microglia forming no more than 5 small, more dense clusters, with some amoeboid microglia/macrophages scattered individually throughout a localized area of the putamen; 3 = Moderate, slightly larger amoeboid microglia/macrophages, more numerous, may form small clusters, mostly spread throughout a localized area of the putamen; 4 = Strong, large, dark, rounded microglia/macrophages forming dense clusters that accumulate into distinct, localized areas of dark CD68 immunoreactivity with some spread of smaller microglia outside of the clusters. The final score for the ipsi- and contralateral putamen of each subject was obtained by averaging the results of three tissue sections. An AI for CD68-ir was then calculated as the difference between the contra- and ipsilateral putamen scores, to provide a qualitative index for comparison with the [¹⁸F]FEPPA PET analysis.

Statistics

Data collection and analysis were performed by investigators blind to the treatment. Statistical analyses were performed with R (v3.5.3). Results are presented as mean±SEM. The p-values for data sets were calculated using a two-tailed, paired samples Student's t-test. The relationship between [¹⁸F]FEPPA AI and CD68-ir AI was analyzed using Spearman's correlations. A p < 0.05 was considered significant.

Results

Radiochemistry

The radiochemical yield of [¹⁸F]FEPPA was 25 ± 8% uncorrected for radioactive decay (ndc) from a total synthesis time of 78 ± 4 minutes. The retention time of [¹⁸F]FEPPA on semipreparative HPLC was 30.7 ± 1.0 minutes. The original method of FEPPA production reported yields of 50-60% ndc using a precursor mass of 5 mg (36). After modifications to the reported synthesis with the addition of a cartridge-based SPE step, this same group reported yields of 30 ± 6% ndc (35). With our new method, reducing the precursor mass by 60% produced similar yields to the previously published reports. From analytic HPLC, the retention time of product was 6.60 ± 0.01 minutes with a molar activity of 751.1 ± 162.8 MBq/nmol (at the end of synthesis) and radiochemical purity >99%. The total impurity mass excluding peaks from the formulation vehicle was 2.51 ± 0.44 nmol determined through analytic HPLC. The radiotracer displayed no radiolysis for at least 4 hours post formulation and required no stabilizing agents.

PET image analysis of [¹⁸F]FEPPA uptake

Postmortem brain analysis

Evaluation of mCherry immunostaining by an independent investigator confirmed the unilateral presence of grafted cells in the RT-IMRI-targeted putaminal areas of all animals. mCherry positive cells with neuronal-like morphology were found forming dense dark clusters, with minimal, short neurite extensions towards the rest of the host putamen (Fig 5). mCherry and CD68 immunostained brain tissue sections for each animal are presented in Fig 3.

The pattern of CD68-ir presented differences within and between individuals. In all analyzed sections, the grafted ipsilateral putamen had CD68 positive cells that ranged from a couple of small clusters with few amoeboid microglia/macrophages (score 1) to strong CD68-ir clusters of large, dark, amoeboid microglia/macrophages and variable spread of smaller CD68 positive cells outside of the clusters (score 4; Fig 5). In contrast, the untreated contralateral putamen had no CD68-ir as observed in Fig 3, except one case (R1) in which 2 sections showed several weak CD68-ir cell clusters with spread out amoeboid microglia/macrophages (score 1). Blind quantification of CD68-ir with the rating scale identified significant differences in activated microglia/macrophage levels between the ipsilateral (3.33±0.38 (mean±SEM)) and contralateral (0.11±0.11) putamen (p = 0.0004). Comparison between the CD68-ir AI and [¹⁸F]FEPPA AI showed a significant positive correlation (Spearman's ρ = 0.94, p = 0.005; Fig 6).

Discussion

The goal of these imaging experiments was to assess whether TSPO PET with [¹⁸F]FEPPA can be used in translational studies as a sensitive *in vivo* measure of microglia/macrophage activation in the brain. As a study platform, we leveraged an ongoing project in our lab in which hemiparkinsonian rhesus macaques were treated with allogeneic iPSC-mDA and compared the *in vivo* [¹⁸F]FEPPA PET uptake to *postmortem* CD68 brain expression to further validate the PET imaging results.

Of significant translational interest is that [¹⁸F]FEPPA has been used to evaluate inflammatory cell recruitment in the brains of PD patients (41–43). The PET studies successfully captured the mild neuroinflammatory changes induced by the disease, yet they did not identify a direct relationship between the amount of microglia/macrophage activation observed by [¹⁸F]FEPPA and PD progression. The results likely reflect stable activated microglia/macrophage recruitment over time, although nucleotide polymorphism in the TSPO gene (rs6971) found in humans of European heritage may complicate the interpretation of the results (25). The monkeys in this study were rendered with stable hemiparkinsonism by intracarotid artery administration of the neurotoxin MPTP. Mild neuroinflammation is observed in the nigrostriatal system after a MPTP challenge (34) and persists for many years (44). The ongoing MPTP-induced neuroinflammation may have contributed to the clear unilateral inflammatory response triggered by the allogeneic grafts and detected by [¹⁸F]FEPPA signal in all animals.

For this preclinical application of [¹⁸F]FEPPA PET, we also report strategies developed to improve and standardize radiotracer production. A method reported by Vignal et al (2018) produced high yields of [¹⁸F]FEPPA ($34 \pm 2\%$ ndc) using an ethanol-based separation and 5 mg of precursor without an SPE step (45). A similar method using an ethanol-based separation but a lower reaction temperature (70°C for 20 minutes) produced yields of $13 \pm 8\%$ ndc (46). Compared to these methods and the initial synthesis by Wilson et al (2008), our radiochemical synthesis optimization allowed high yield production of [¹⁸F]FEPPA ($25 \pm 8\%$ ndc) with a 60% reduction in precursor mass, thus decreasing the cost of production and reducing the analyte mass load on the HPLC column. With our method, the use of an additional cartridge-based SPE step prior to semipreparative HPLC ensured no free [¹⁸F]-fluoride or residual kryptofix222 appeared in the final product, while further reducing the HPLC analyte mass load. The use of acetonitrile in the semipreparative HPLC mobile phase resulted in a clearly defined separation of product from impurities. Although the retention time of [¹⁸F]FEPPA increased with this semipreparative HPLC separation, the final product solution contained very low impurity mass, providing an alternate method of manufacturing that is suitable for nonhuman primates and future human studies.

The lack of a more quantitative index of TSPO expression using an arterial derived input function (e.g. binding potential or volume of distribution) is a limitation of this work and prevented the ability to make absolute (i.e. unnormalized) comparisons of PET- and CD68- measured outcomes. The [¹⁸F]FEPPA data were analyzed using standardized uptake values (SUVs) of static images averaged across the 90-120 minute image frames. The use of an asymmetry index was chosen as the metric to best interpret the data

since each monkey contained a control region without the presence of iPSC-mDA grafts to compare against. The SUV (=PET concentration/injected dose/body weight) is a simplified and commonly used proxy for receptor specific binding metrics (e.g. DVR, BP_{ND} , BP_F), obviating the need for an arterial derived input function. In practice, it is more frequently implemented as a ratio (SUV_R) of target and reference region concentrations after a sufficiently long period of uptake to minimize variations due to blood flow. The asymmetry index used in this application as the outcome measure, represents a ratio of SUV_Rs (i.e. $(L-R)/((L+R)/2)$) in bilateral (left, right) brain regions. As such, the need for a reference region is circumvented because it appears in both the numerator and denominator. Thus many of the biases accompanying the SUV index are minimized using the asymmetry index, assuming the bilateral regions have highly similar radiotracer delivery and binding under typical conditions (i.e. in the absence of neuronal grafts). To test this assumption, the asymmetry index was also determined in an alternate brain region (bilateral cerebellar cortex) that was unaffected by surgery.

Increased ipsilateral [¹⁸F]FEPPA uptake, indicated by AI < 0, correlated with higher CD68 AI ratings, suggesting that increased TSPO expression measured by PET corresponds to increased recruitment of activated microglia/macrophages due to the allogeneic nature of the grafts. Numerous mCherry positive rhesus iPSC-mDAs successfully survived 24 months after brain surgery without immunosuppression. The grafted cells were localized in the targeted putamen areas, forming tight clusters with short neurite extensions (a full description of the grafts and graft survival is out of the scope of this paper and will be published elsewhere). These results differ from our previously reported poor survival of human-derived embryonic SC-mDAs in cyclosporine-immunosuppressed PD monkeys (47). In that study, three months after brain surgery, the xenograft recipients presented signs of neuroimmune rejection observed as copious amounts of CD68-ir, with activated microglia/macrophages in areas of necrosis and spread across the basal ganglia.

In the current study, the CD68 immunostaining was blindly analyzed using a semi-quantitative rating scale for activated microglia/macrophage assessment. We chose this method because the inflammatory reaction was minimal and attempts to obtain optical density standardized measures of CD68 expression in the putamen were not sensitive enough to detect the subtle differences in cellular morphology and number. Since the CD68 is an accepted marker of activated microglia/macrophages (17) and the ratings considered the accumulation of microglia/macrophages with activated morphology, these results further suggest that [¹⁸F]FEPPA signal in these regions correspond to the presence of activated microglia/macrophages. The neuroinflammation associated with the allogeneic grafts was subtle and mostly localized, yet [¹⁸F]FEPPA PET demonstrated sufficient sensitivity to detect it.

We cannot rule out that astrocytic response may have contributed to the [¹⁸F]FEPPA signal. TSPO overexpression has been described in reactive astrocytes (48,49) and GFAP immunoreactive cells were observed in the grafted areas. Follow up studies exploring the relationship between TSPO, [¹⁸F]FEPPA and GFAP+ cells are warranted.

The correlation between TSPO PET and CD68-ir is not unique to this study, as English et al (2014) showed that increased uptake of [¹¹C]PBR28 corresponded with a higher CD68 rating in a rat model of aortic aneurysm (50). Hannestad et al (2012) reported that baboons treated systemically with *E. coli* lipopolysaccharide presented an increase in [¹¹C]PBR28 uptake that positively correlated with serum cytokines IL-1β and IL-6 levels. This finding was associated with increased TSPO-ir that was mainly present in activated CD68 positive microglia/macrophages (51). These studies provide further evidence that the increase in [¹⁸F]FEPPA uptake observed in the putamen with allogeneic grafts is a result of increased microglia/macrophage activation.

With iPSC-derived lines showing strong promise in translational studies aiming to replace cells lost to neurodegeneration, the need for *in vivo* methods to assess the host's immune response against grafted cells have emerged. Kikuchi et al (2017) reported that human iPSC-derived dopaminergic progenitors survived and induced functional recovery in FK506-immunosuppressed monkeys with MPTP-induced parkinsonism (52). When evaluating the immune response to these cells via [¹¹C]PK11195 PET, the authors described either no inflammation or mild inflammation in grafted areas (52). Additionally, use of S-[¹¹C]KTP-Me PET to monitor cyclooxygenase-1 (COX-1) revealed no change in uptake, suggesting absence of microglial response. The *postmortem* analysis found none to minimal CD45 hematopoietic T cell immunoreactivity, but abundant MHC II expressing immune cells, indicating the lack of sensitivity of [¹¹C]PK11195 and S-[¹¹C]KTP-Me for detecting the recruitment of microglia and its metabolic activity (52). It has been reported that [¹¹C]PK11195 has low brain uptake in both humans and nonhuman primates (53,54), low sensitivity to detect TSPO, and high lipophilicity resulting in nonspecific binding to lipids in the brain which can interfere with PET quantification (55). Compared to second generation TSPO radioligands such as [¹¹C]PBR28, [¹¹C]PK11195 specific binding in the brain is 80-fold lower in rhesus macaques (56). Our study has demonstrated that [¹⁸F]FEPPA has the sensitivity to detect CD68 positive activated microglia/macrophages following grafting of allogeneic iPSC-mDA while showing high uptake in the brain, holding promise for clinical applications in monitoring immune response.

Conclusion

PET imaging with [¹⁸F]FEPPA is a sensitive method for evaluating *in vivo* CD68 positive microglial/macrophage activation in the brain as demonstrated by the correlation between *in vivo* uptake of the radioligand and *postmortem* CD68 immunoreactivity ratings. These findings in rhesus macaques with allogeneic grafts of iPSC-mDA suggest that [¹⁸F]FEPPA holds promise for *in vivo* monitoring of immune response in clinical applications.

Declarations

ETHICS APPROVAL AND CONSENT TO PARTICIPATE: All applicable international, national, and/or institutional guidelines for the care and use of animals were followed. All procedures were performed in strict accordance with the recommendations in the National Research Council Guide for the Care and Use

of Laboratory animals (2011) and were approved by the Institutional Animal Care and Use Committee (IACUC) at the University of Wisconsin-Madison (experimental protocol G00673). This article does not contain any studies with human participants performed by any of the authors.

CONSENT FOR PUBLICATION: Not Applicable.

AVAILABILITY OF DATA AND MATERIAL: The datasets generated during and/or analyzed during the current study are available from the corresponding author on reasonable request.

COMPETING INTERESTS: The authors declare that they have no competing interests. W.F. B. is co-owner and stock holder of TherVoyant and a consultant of NOUS imaging. S.-C. Z. is a co-founder of BrainXell, Inc.

FUNDING: This research was supported by grants P51OD011106, R01NS076352, U54 HD090256 the Falk Trust, the University of Wisconsin– Madison Office of Vice Chancellor for Research and Graduate Education, and the Departments of Radiology and Medical Physics at the University of Wisconsin– Madison.

AUTHORS' CONTRIBUTIONS:

M.Z. was responsible for optimized [¹⁸F]FEPPA synthesis, data analysis and interpretation. Y.T. performed the monkey iPSC cell culture and DA differentiation. M.E.O. created the real time intraoperative MRI targeting roadmaps. J.M. participated in MPTP post-surgical care and cell transplantation, and contributed to the histological analysis, image acquisition and interpretation. S.C.V. performed MPTP post-surgical care and cell transplantation. K.B. evaluated brain histology. M.S. was responsible for PET imaging acquisition. W.F.B. analyzed real time intraoperative MRI targeting roadmaps. K.F. was responsible for coordinating and troubleshooting animals' issues related to imaging and surgical procedures. S.P. performed postmortem histological evaluations and image acquisition, V.B. performed and troubleshoot immunohistochemistry. S.C.Z. conceived and designed the iPSC-derived neuronal grafting experiments. M.E. conceived and designed the experiments, surgical procedures, morphological data analysis and overall interpretation. B.C. conceived and designed the experiments, [¹⁸F]FEPPA synthesis, PET data acquisition and analysis and overall interpretation

ACKNOWLEDGEMENTS: This project was possible due to the dedication and support of WNPRC veterinarians and animal care technicians.

References

1. Arenas E. Stem cells in the treatment of Parkinson's disease. *Brain Res Bull.* 2002 Apr 1;57(6):795–808.

2. Politis M, Lindvall O. Clinical application of stem cell therapy in Parkinson's disease. *BMC Med.* 2012 Jan 4;10(1):1.
3. Hargus G, Cooper O, Deleidi M, Levy A, Lee K, Marlow E, et al. Differentiated Parkinson patient-derived induced pluripotent stem cells grow in the adult rodent brain and reduce motor asymmetry in Parkinsonian rats. *Proc Natl Acad Sci.* 2010 Sep 7;107(36):15921–6.
4. Soldner F, Hockemeyer D, Beard C, Gao Q, Bell GW, Cook EG, et al. Parkinson's Disease Patient-Derived Induced Pluripotent Stem Cells Free of Viral Reprogramming Factors. *Cell.* 2009 Mar 6;136(5):964–77.
5. Guha P, Morgan JW, Mostoslavsky G, Rodrigues NP, Boyd AS. Lack of Immune Response to Differentiated Cells Derived from Syngeneic Induced Pluripotent Stem Cells. *Cell Stem Cell.* 2013 Apr 4;12(4):407–12.
6. Boyd AS, Rodrigues NP, Lui KO, Fu X, Xu Y. Concise Review: Immune Recognition of Induced Pluripotent Stem Cells. *STEM CELLS.* 2012;30(5):797–803.
7. Chen M-K, Guilarte TR. Translocator protein 18 kDa (TSPO): Molecular sensor of brain injury and repair. *Pharmacol Ther.* 2008 Apr 1;118(1):1–17.
8. Papadopoulos V, Baraldi M, Guilarte TR, Knudsen TB, Lacapère J-J, Lindemann P, et al. Translocator protein (18kDa): new nomenclature for the peripheral-type benzodiazepine receptor based on its structure and molecular function. *Trends Pharmacol Sci.* 2006 Aug 1;27(8):402–9.
9. Owen DR, Narayan N, Wells L, Healy L, Smyth E, Rabiner EA, et al. Pro-inflammatory activation of primary microglia and macrophages increases 18 kDa translocator protein expression in rodents but not humans. *J Cereb Blood Flow Metab.* 2017 Aug 1;37(8):2679–90.
10. Cagnin A, Kassiou M, Meikle SR, Banati RB. Positron emission tomography imaging of neuroinflammation. *Neurotherapeutics.* 2007 Jul 1;4(3):443–52.
11. Narayanaswami V, Dahl K, Bernard-Gauthier V, Josephson L, Cumming P, Vasdev N. Emerging PET Radiotracers and Targets for Imaging of Neuroinflammation in Neurodegenerative Diseases: Outlook Beyond TSPO. *Mol Imaging.* 2018 Jan 1;17:1536012118792317.
12. Janssen B, Vugts DJ, Windhorst AD, Mach RH. PET Imaging of Microglial Activation—Beyond Targeting TSPO. *Mol J Synth Chem Nat Prod Chem [Internet].* 2018 Mar 8 [cited 2019 Feb 28];23(3). Available from: <https://www.ncbi.nlm.nih.gov/pmc/articles/PMC6017265/>
13. Ransohoff RM. A polarizing question: do M1 and M2 microglia exist? *Nat Neurosci.* 2016 Aug;19(8):987–91.
14. Bonsack F, Alleyne CH, Sukumari-Ramesh S. Augmented expression of TSPO after intracerebral hemorrhage: a role in inflammation? *J Neuroinflammation.* 2016 Jun 17;13(1):151.
15. Italiani P, Boraschi D. From Monocytes to M1/M2 Macrophages: Phenotypical vs. Functional Differentiation. *Front Immunol [Internet].* 2014 Oct 17 [cited 2019 Oct 24];5. Available from: <https://www.ncbi.nlm.nih.gov/pmc/articles/PMC4201108/>
16. Martinez FO, Gordon S. The M1 and M2 paradigm of macrophage activation: time for reassessment. *F1000Prime Rep [Internet].* 2014 Mar 3 [cited 2019 Oct 24];6. Available from:

<https://www.ncbi.nlm.nih.gov/pmc/articles/PMC3944738/>

17. Hopperton KE, Mohammad D, Trépanier MO, Giuliano V, Bazinet RP. Markers of microglia in post-mortem brain samples from patients with Alzheimer's disease: a systematic review. *Mol Psychiatry*. 2018 Feb;23(2):177–98.
18. Mizrahi R, Rusjan PM, Vitcu I, Ng A, Wilson AA, Houle S, et al. Whole Body Biodistribution and Radiation Dosimetry in Humans of a New PET Ligand, [18F]-FEPPA, to Image Translocator Protein (18 kDa). *Mol Imaging Biol*. 2013 Jun 1;15(3):353–9.
19. Rusjan PM, Wilson AA, Bloomfield PM, Vitcu I, Meyer JH, Houle S, et al. Quantitation of Translocator Protein Binding in Human Brain with the Novel Radioligand [18F]-FEPPA and Positron Emission Tomography. *J Cereb Blood Flow Metab*. 2011 Aug 1;31(8):1807–16.
20. James ML, Selleri S, Kassiou M. Development of Ligands for the Peripheral Benzodiazepine Receptor [Internet]. 2006 [cited 2019 Feb 18]. Available from: <https://www.ingentaconnect.com/content/ben/cmc/2006/00000013/00000017/art00003>
21. Okubo T, Yoshikawa R, Chaki S, Okuyama S, Nakazato A. Design, synthesis, and structure–activity relationships of novel tetracyclic compounds as peripheral benzodiazepine receptor ligands. *Bioorg Med Chem*. 2004 Jul 1;12(13):3569–80.
22. Damont A, Hinnen F, Kuhnast B, Schöllhorn-Peyronneau M-A, James M, Luus C, et al. Radiosynthesis of [18F]DPA-714, a selective radioligand for imaging the translocator protein (18 kDa) with PET. *J Label Compd Radiopharm*. 2008 Jun 1;51(7):286–92.
23. Ikawa M, Lohith TG, Shrestha S, Telu S, Zoghbi SS, Castellano S, et al. 11C-ER176, a Radioligand for 18-kDa Translocator Protein, Has Adequate Sensitivity to Robustly Image All Three Affinity Genotypes in Human Brain. *J Nucl Med*. 2017 Feb;58(2):320–5.
24. Zanolini-Fregonara P, Zhang Y, Jenko KJ, Gladding RL, Zoghbi SS, Fujita M, et al. Synthesis and Evaluation of Translocator 18 kDa Protein (TSPO) Positron Emission Tomography (PET) Radioligands with Low Binding Sensitivity to Human Single Nucleotide Polymorphism rs6971. *ACS Chem Neurosci*. 2014 Oct 15;5(10):963–71.
25. Owen DR, Yeo AJ, Gunn RN, Song K, Wadsworth G, Lewis A, et al. An 18-kDa Translocator Protein (TSPO) polymorphism explains differences in binding affinity of the PET radioligand PBR28. *J Cereb Blood Flow Metab*. 2012 Jan;32(1):1–5.
26. Bennacef I, Salinas C, Horvath G, Gunn R, Bonasera T, Wilson A, et al. Comparison of [11C]PBR28 and [18F]FEPPA as CNS peripheral benzodiazepine receptor PET ligands in the pig. *J Nucl Med*. 2008 May 1;49(supplement 1):81P-81P.
27. Veronese M, Reis Marques T, Bloomfield PS, Rizzo G, Singh N, Jones D, et al. Kinetic modelling of [11C]PBR28 for 18 kDa translocator protein PET data: A validation study of vascular modelling in the brain using XBD173 and tissue analysis. *J Cereb Blood Flow Metab*. 2018 Jul 1;38(7):1227–42.
28. Emborg ME, Liu Y, Xi J, Zhang X, Yin Y, Lu J, et al. Induced Pluripotent Stem Cell-Derived Neural Cells Survive and Mature in the Nonhuman Primate Brain. *Cell Rep*. 2013 Mar 28;3(3):646–50.

29. Vermilyea SC, Lu J, Olsen M, Guthrie S, Tao Y, Fekete EM, et al. Real-Time Intraoperative MRI Intracerebral Delivery of Induced Pluripotent Stem Cell-Derived Neurons. *Cell Transplant*. 2017 Apr;26(4):613–24.
30. Xi J, Liu Y, Liu H, Chen H, Emborg ME, Zhang S-C. Specification of Midbrain Dopamine Neurons from Primate Pluripotent Stem Cells. *STEM CELLS*. 2012;30(8):1655–63.
31. Emborg ME, Joers V, Fisher R, Brunner K, Carter V, Ross C, et al. Intraoperative Intracerebral MRI-Guided Navigation for Accurate Targeting in Nonhuman Primates. *Cell Transplant*. 2010 Dec 1;19(12):1587–97.
32. Kalin NH, Fox AS, Kovner R, Riedel MK, Fekete EM, Roseboom PH, et al. Overexpressing Corticotropin-Releasing Factor in the Primate Amygdala Increases Anxious Temperament and Alters Its Neural Circuit. *Biol Psychiatry*. 2016 Sep 1;80(5):345–55.
33. Emborg ME, Moirano J, Schafernak KT, Moirano M, Evans M, Konecny T, et al. Basal ganglia lesions after MPTP administration in rhesus monkeys. *Neurobiol Dis*. 2006 Aug 1;23(2):281–9.
34. Swanson CR, Joers V, Bondarenko V, Brunner K, Simmons HA, Ziegler TE, et al. The PPAR- γ agonist pioglitazone modulates inflammation and induces neuroprotection in parkinsonian monkeys. *J Neuroinflammation*. 2011 Aug 5;8(1):91.
35. Vasdev N, Green DE, Vines DC, McLarty K, McCormick PN, Moran MD, et al. Positron-Emission Tomography Imaging of the TSPO with [18F]FEPPA in a Preclinical Breast Cancer Model. *Cancer Biother Radiopharm*. 2013 Jan 25;28(3):254–9.
36. Wilson AA, Garcia A, Parkes J, McCormick P, Stephenson KA, Houle S, et al. Radiosynthesis and initial evaluation of [18F]-FEPPA for PET imaging of peripheral benzodiazepine receptors. *Nucl Med Biol*. 2008 Apr 1;35(3):305–14.
37. McLaren DG, Kosmatka KJ, Oakes TR, Kroenke CD, Kohama SG, Matochik JA, et al. A population-average MRI-based atlas collection of the rhesus macaque. *NeuroImage*. 2009 Mar 1;45(1):52–9.
38. Moirano JM, Bezgin GY, Ahlers EO, Kötter R, Converse AK. Rhesus Macaque Brain Atlas Regions Aligned to an MRI Template. *Neuroinformatics*. 2019 Apr 1;17(2):295–306.
39. Hovens I, Nyakas C, Schoemaker R. A novel method for evaluating microglial activation using ionized calcium-binding adaptor protein-1 staining: cell body to cell size ratio. *Neuroimmunol Neuroinflammation*. 2014;1(2):82.
40. Suzumura A, Marunouchi T, Yamamoto H. Morphological transformation of microglia in vitro. *Brain Res*. 1991 Apr 5;545(1):301–6.
41. Ghadery C, Koshimori Y, Coakeley S, Harris M, Rusjan P, Kim J, et al. Microglial activation in Parkinson's disease using [18F]-FEPPA. *J Neuroinflammation*. 2017 Jan 11;14(1):8.
42. Koshimori Y, Ko J-H, Mizrahi R, Rusjan P, Mabrouk R, Jacobs MF, et al. Imaging Striatal Microglial Activation in Patients with Parkinson's Disease. *PLoS ONE* [Internet]. 2015 Sep 18 [cited 2019 Jun 20];10(9). Available from: <https://www.ncbi.nlm.nih.gov/pmc/articles/PMC4575151/>
43. Liu Z-Y, Liu F-T, Zuo C-T, Koprach JB, Wang J. Update on Molecular Imaging in Parkinson's Disease. *Neurosci Bull*. 2017 Dec 27;34(2):330–40.

44. McGeer PL, Schwab C, Parent A, Doudet D. Presence of reactive microglia in monkey substantia nigra years after 1-methyl-4-phenyl-1,2,3,6-tetrahydropyridine administration. *Ann Neurol*. 2003;54(5):599–604.
45. Vignal N, Cisternino S, Rizzo-Padoin N, San C, Hontonnou F, Gelé T, et al. [18F]FEPPA a TSPO Radioligand: Optimized Radiosynthesis and Evaluation as a PET Radiotracer for Brain Inflammation in a Peripheral LPS-Injected Mouse Model. *Molecules*. 2018 Jun 7;23(6):1375.
46. Huang Y-Y, Huang W-S, Wu H-M, Kuo Y-Y, Chang Y-N, Lin P-Y, et al. Automated Production of [18F]FEPPA as a Neuroinflammation Imaging Agent. *J Nucl Med*. 2016 May 1;57(supplement 2):1033–1033.
47. Emborg ME, Zhang Z, Joers V, Brunner K, Bondarenko V, Ohshima S, et al. Intracerebral Transplantation of Differentiated Human Embryonic Stem Cells to Hemiparkinsonian Monkeys. *Cell Transplant*. 2013 May 1;22(5):831–8.
48. Chechneva OV, Deng W. Mitochondrial translocator protein (TSPO), astrocytes and neuroinflammation. *Neural Regen Res*. 2016 Jul;11(7):1056–7.
49. Lavisse S, Guillermier M, Hérard A-S, Petit F, Delahaye M, Van Camp N, et al. Reactive astrocytes overexpress TSPO and are detected by TSPO positron emission tomography imaging. *J Neurosci Off J Soc Neurosci*. 2012 Aug 8;32(32):10809–18.
50. English SJ, Diaz JA, Shao X, Gordon D, Bevard M, Su G, et al. Utility of 18 F-FDG and 11C-PBR28 microPET for the assessment of rat aortic aneurysm inflammation. *EJNMMI Res*. 2014 May 10;4(1):20.
51. Hannestad J, Gallezot J-D, Schafbauer T, Lim K, Kloczynski T, Morris ED, et al. Endotoxin-induced systemic inflammation activates microglia: [¹¹C]PBR28 positron emission tomography in nonhuman primates. *NeuroImage*. 2012 Oct 15;63(1):232–9.
52. Kikuchi T, Morizane A, Doi D, Magotani H, Onoe H, Hayashi T, et al. Human iPS cell-derived dopaminergic neurons function in a primate Parkinson's disease model. *Nature*. 2017 Aug;548(7669):592–6.
53. Briard E, Zoghbi SS, Imaizumi M, Gourley JP, Shetty HU, Hong J, et al. Synthesis and Evaluation in Monkey of Two Sensitive 11C-Labeled Aryloxyanilide Ligands for Imaging Brain Peripheral Benzodiazepine Receptors In Vivo. *J Med Chem*. 2008 Jan 1;51(1):17–30.
54. Zhang M-R, Ogawa M, Maeda J, Ito T, Noguchi J, Kumata K, et al. [2-11C]Isopropyl-, [1-11C]Ethyl-, and [11C]Methyl-Labeled Phenoxyphenyl Acetamide Derivatives as Positron Emission Tomography Ligands for the Peripheral Benzodiazepine Receptor: Radiosynthesis, Uptake, and in Vivo Binding in Brain. *J Med Chem*. 2006 May 1;49(9):2735–42.
55. Schain M, Kreisl WC. Neuroinflammation in Neurodegenerative Disorders—a Review. *Curr Neurol Neurosci Rep*. 2017 Mar 10;17(3):25.
56. Kreisl WC, Fujita M, Fujimura Y, Kimura N, Jenko KJ, Kannan P, et al. Comparison of [11C]-(R)-PK 11195 and [11C]PBR28, Two Radioligands for Translocator Protein (18 kDa) in Human and Monkey:

Tables

Table 1: Information regarding Rhesus macaques (*Macaca mulatta*) used in the study. Abbreviations: M, male; yr, years; kg, kilograms; mo, months.

Animal Number	Sex	Age at Necropsy (yr)	Weight at Necropsy (kg)	Time elapsed between MPTP dosing and grafting (mo)	Time elapsed between grafting and PET (mo)
1	M	9.6	14.49	12	24
2	M	10.3	14.64	3	24
3	M	11.4	15.07	12	24
4	M	11.4	11.4	3	24
5	M	9.6	15.16	12	24
6	M	13.6	15.25	3	24

Table 2. Asymmetry index (AI) results for monkeys with allogeneic iPSC-mDA. Putamen asymmetry is detected due to the unilateral placement of allogeneic grafts, while no asymmetry is noticed in the cerebellum. AI between the putamen and cerebellum were compared using a paired t-test.

Monkey ID	Putamen AI	Cerebellum AI	t value	p value
R1	-0.066	0.045		
R2	-0.102	-0.035		
R3	-0.001	0.055		
R4	-0.113	-0.071		
R5	-0.120	-0.033		
R6	-0.108	0.000		
Mean ± SEM	-0.085 ± 0.018	-0.007 ± 0.020	6.82	0.001

Figures

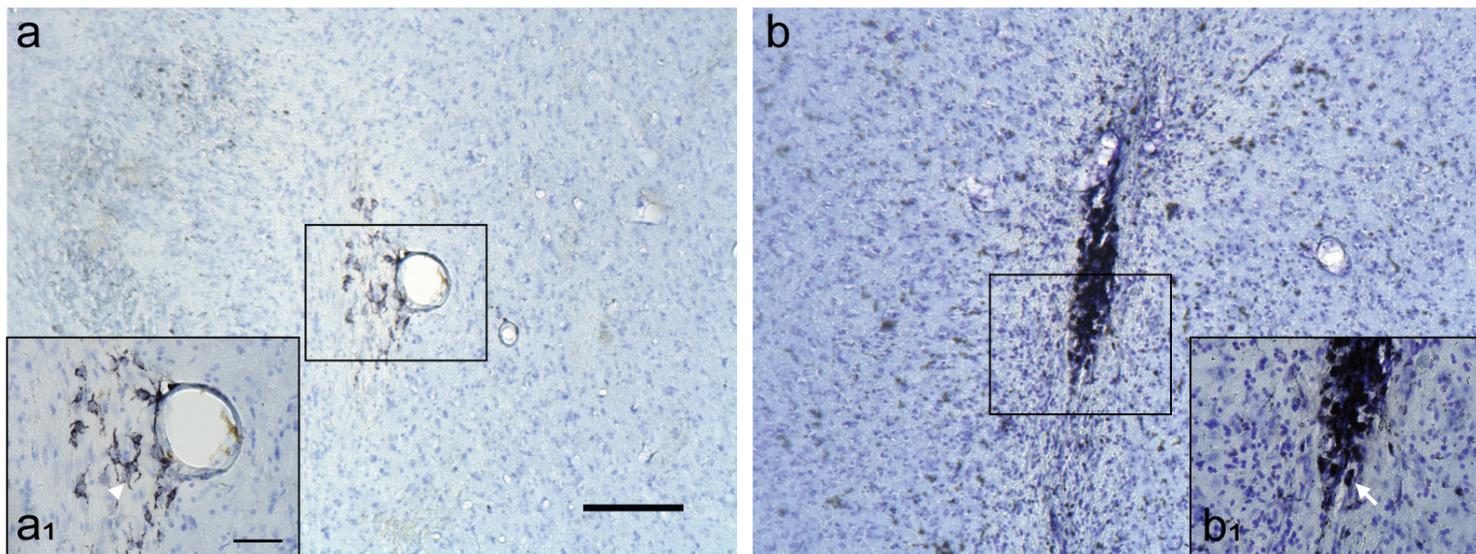

Figure 1

Brain tissue sections of the putamen immunostained against CD68 and counterstained with Nissl showing examples of resting/ramified microglia/macrophage (a, a1: monkey R2) and activated/amoeboid microglia/macrophage (b, b1: monkey R5). Insets (a1) and (b1) are higher magnification images of the regions demarcated by the squares. Scale bar: a, 200 μ m; a1, 50 μ m.

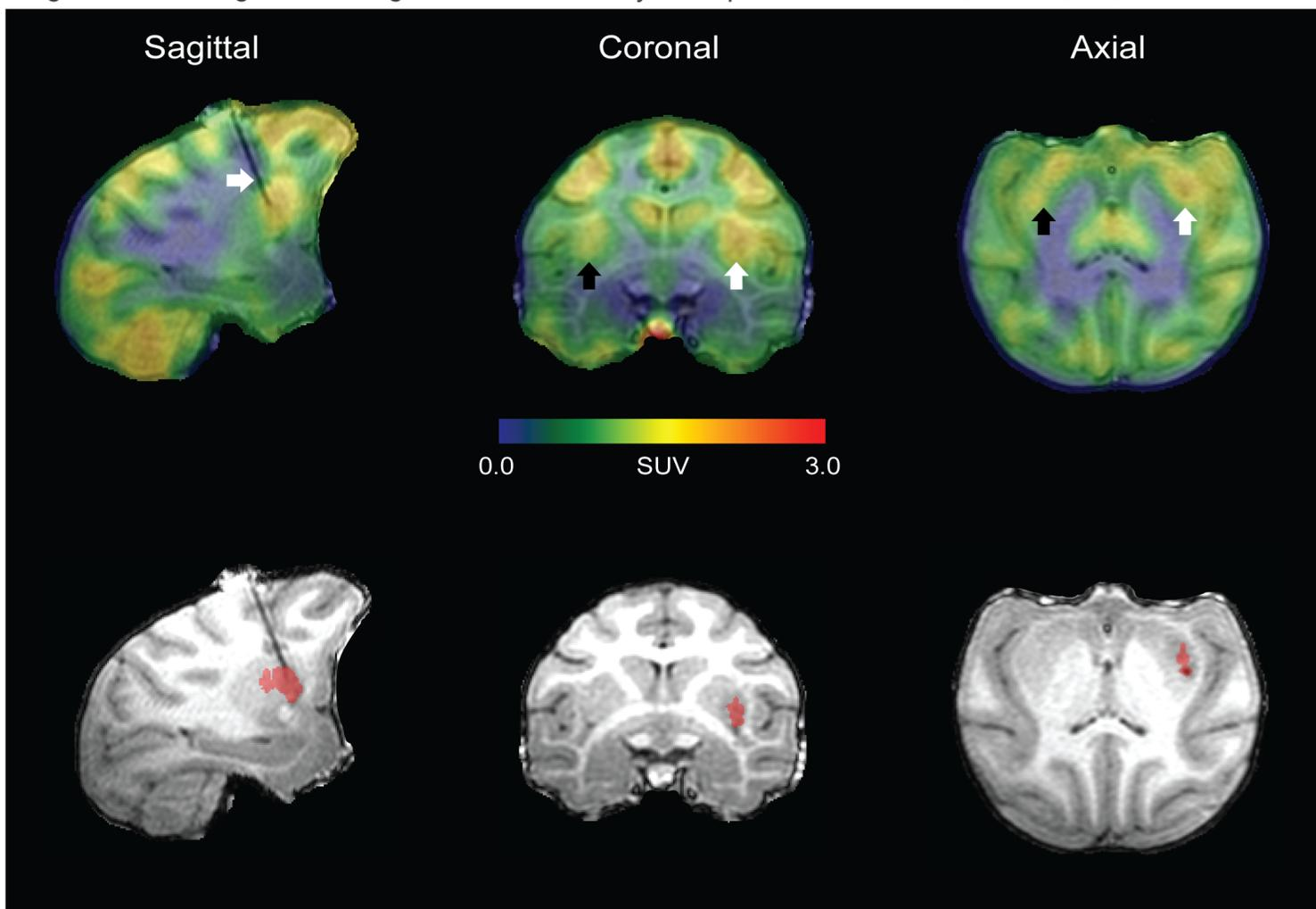

Figure 2

Representative [18F]FEPPA PET brain image of a rhesus macaque (R1) with allogeneic iPSC-mDA. Visual asymmetry in uptake is detected in the putamen of monkeys with allogeneic grafts. Images were overlaid on the MRI acquired during RT-IMRI delivery of the iPSC-mDA. Arrow in sagittal slice points to the cannula used for cell delivery. Arrows in coronal/axial slice point to the contralateral (left; black arrow) and ipsilateral (right; white arrow) putamen. The red overlay in the MRI is representative of the allogeneic iPSC-mDA graft and was utilized for visualization of [18F]FEPPA binding.

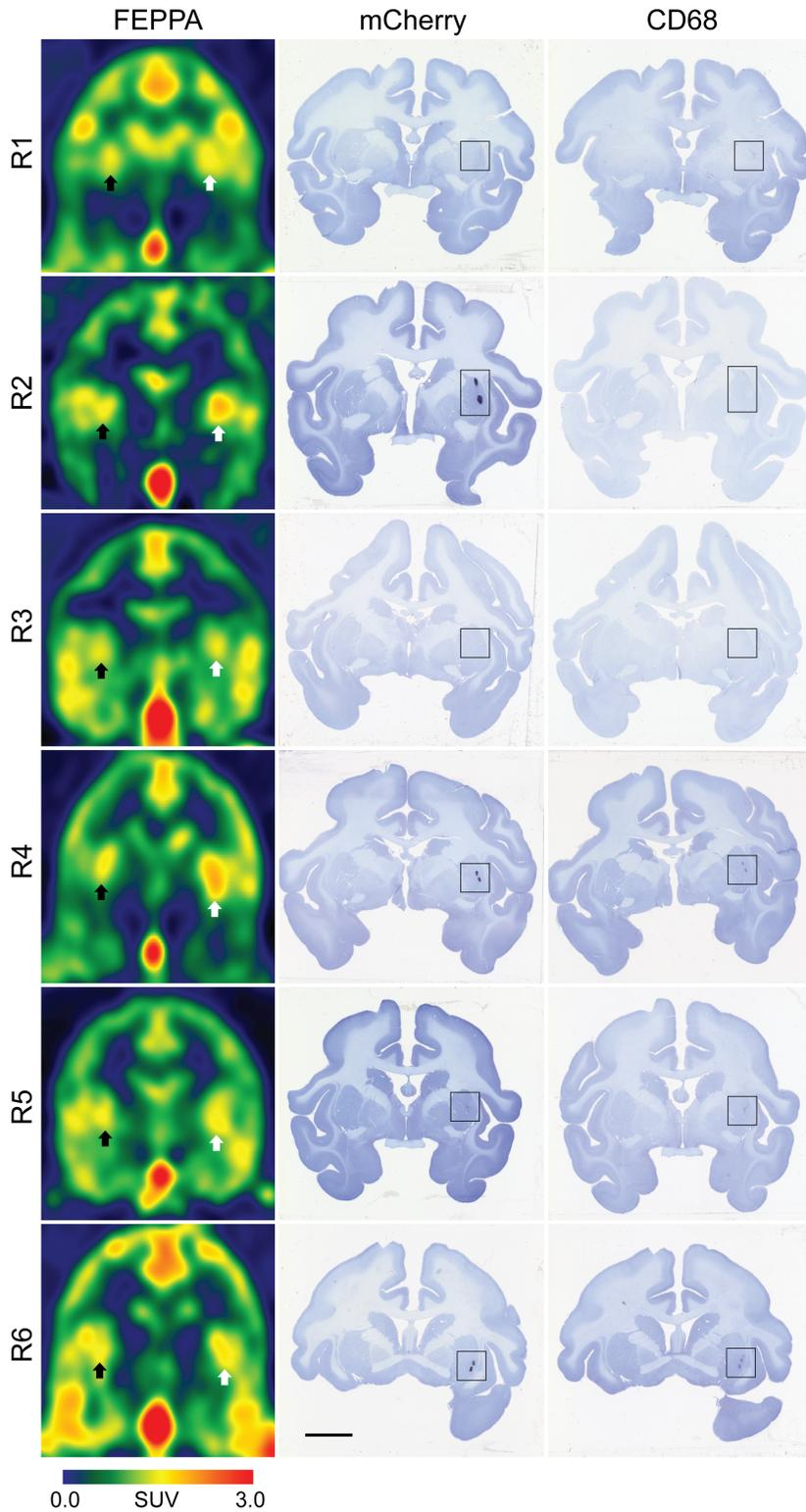

Figure 3

Coronal brain images of [18F]FEPPA PET and mCherry and CD68 immunostained tissue sections counterstained with Nissl for each of the six animals. Arrows point to the contralateral (left; black arrow) and ipsilateral (right; white arrow) putamen; black squares demarcate grafted immunoreactive area. Scale bar: 1 mm.

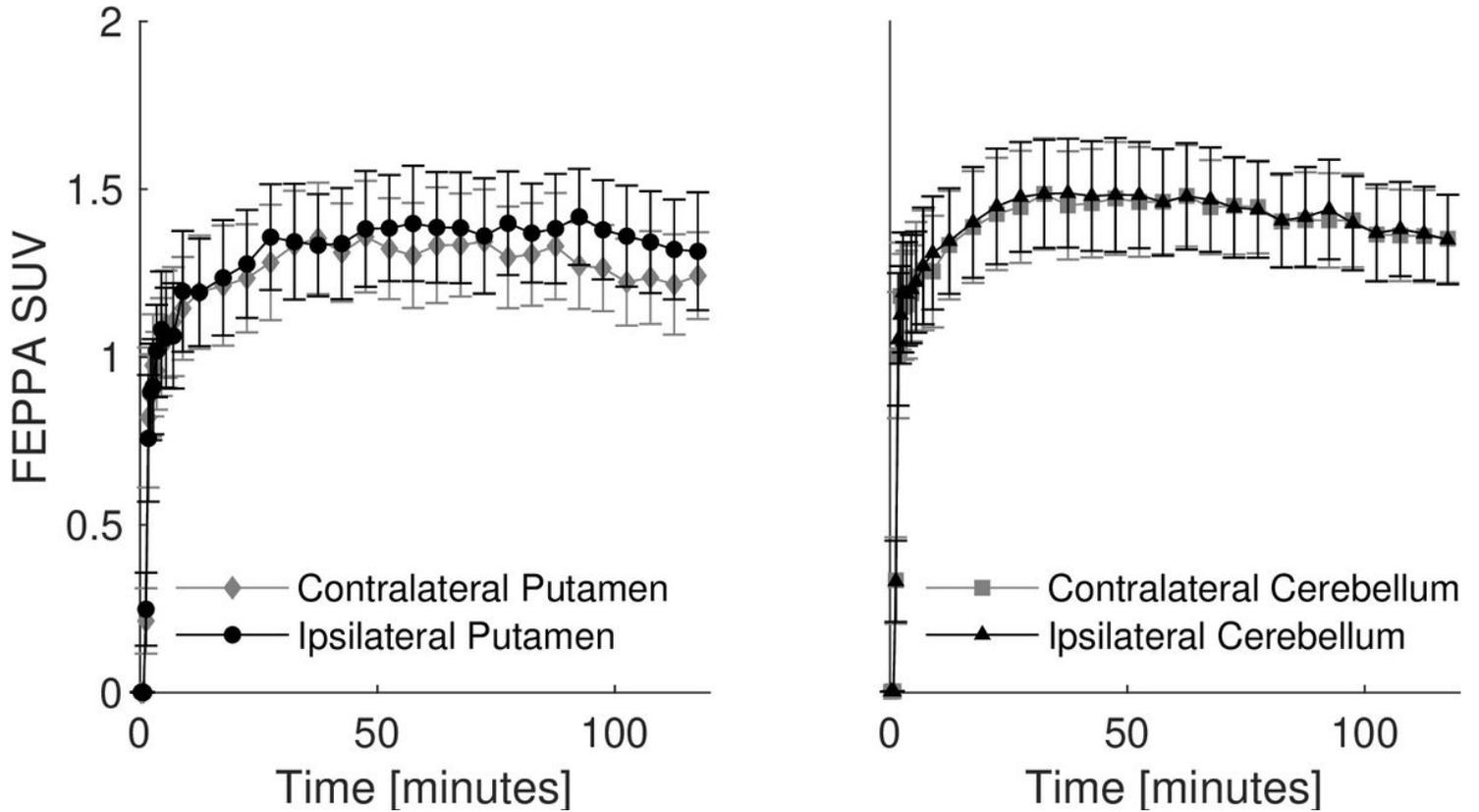

Figure 4

Mean [18F]FEPPA time-activity curves for monkeys (n=6) receiving allogeneic iPSC-mDA. Error bars represent the standard error of the mean (SEM). Higher uptake is observed in the graft sites with allogeneic iPSC-mDA compared to the contralateral (control) putamen

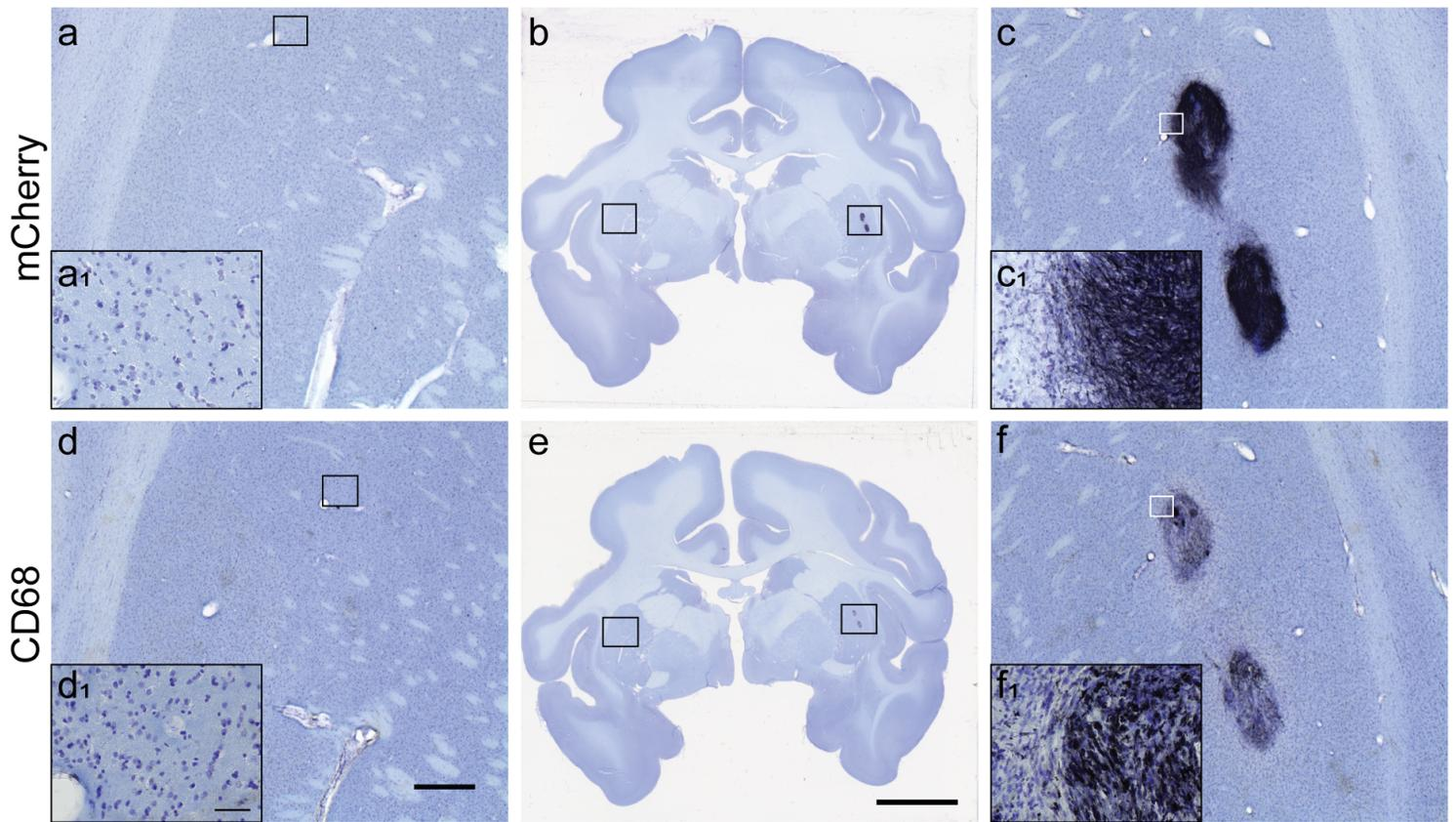

Figure 5

mCherry (a-c) and CD68 immunostained (d-f) brain tissue sections counterstained with Nissl from the hemiparkinsonian monkey R4 with unilateral allogeneic grafts in the postcommisural putamen. Images (a, c) and (d, f) correspond to higher magnification of the squares in coronal brain sections (b) and (e) respectively. Insets (a1, c1, d1, f1) are higher magnification of the square in panels (a, c, d, f) respectively. Scale bars: d, 1 mm; e, 10 mm; d1, 50 μ m.

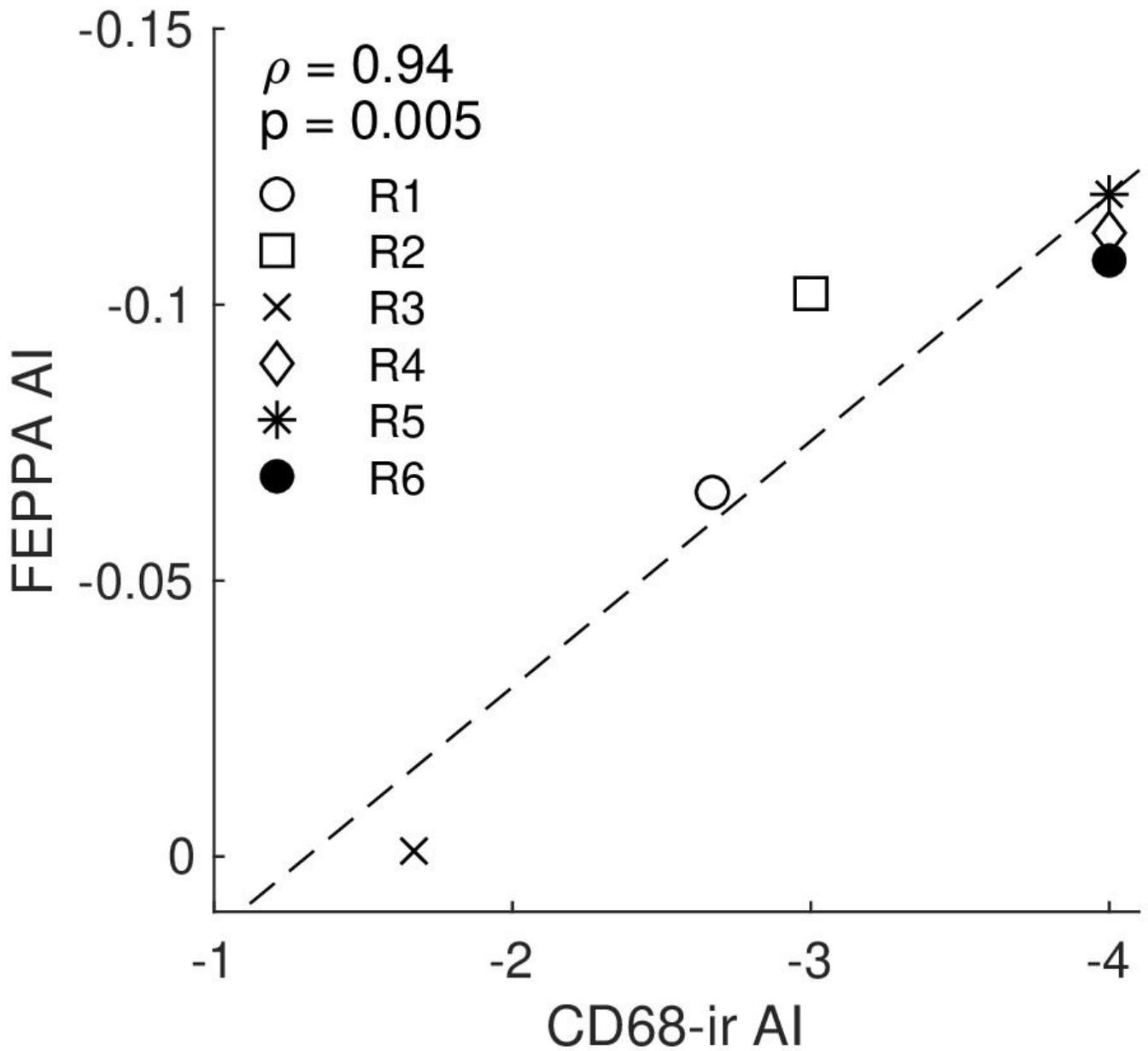

Figure 6

Spearman's correlation between [18F]FEPPA AI and CD68 immunoreactivity (CD68-ir) AI for each of the six monkeys (Spearman's $\rho = 0.94$, $p = 0.005$). AI < 0 indicates increased [18F]FEPPA/CD68-ir in the ipsilateral putamen.

Supplementary Files

This is a list of supplementary files associated with this preprint. Click to download.

- [formula.docx](#)