

Streptozotocin induces alpha-2u globulin nephropathy in male rats during the end-stage of diabetic kidney disease

Kanchana Kengkoom

Mahidol University

Wanee Angkhasirisap

Mahidol University

Tapanee Kanjanapruthipong

Mahidol University Faculty of Tropical Medicine

Rongdej Tungtrakanpoung

Naresuan University

Khwanchanok Tuentam

Naresuan University

Naphatson Phansom

Naresuan University

Sumate Ampawong (✉ am_sumate@hotmail.com)

Mahidol University Faculty of Tropical Medicine <https://orcid.org/0000-0002-5378-2996>

Research article

Keywords: alpha-2u globulin, diabetic kidney disease, histopathology, nephropathy, streptozotocin

Posted Date: March 20th, 2020

DOI: <https://doi.org/10.21203/rs.3.rs-18118/v1>

License:     This work is licensed under a Creative Commons Attribution 4.0 International License.

[Read Full License](#)

Version of Record: A version of this preprint was published on March 4th, 2021. See the published version at <https://doi.org/10.1186/s12917-021-02814-z>.

Abstract

Background Alpha-2u globulin nephropathy mainly shows toxicological pathology only in male rats induced by certain chemicals and drugs, such as levamisole (antiparasitic and anticancer drugs). Streptozotocin (STZ) is also an anticancer-antibiotic agent that has been used for decades to induce a diabetic kidney disease model in rodents. The purpose of this study is to determine if STZ causes alpha-2u globulin nephropathy in male rats during an advanced stage of diabetic kidney disease.

Methods To prove this hypothesis, the present study used a male diabetic Wistar rat model with 45 mg/kg of STZ injected intraperitoneally. Hyperglycaemic rats were divided into 2 groups: with and without end-stage kidney disease. Alpha-2u globulin nephropathy was examined by histopathological and electron microscope studies. Water absorption and filtration capacities (via aquaporin [AQP]-1, -2, -4 and -5) and mitochondrial function (through haloacid dehalogenase-like hydrolase domain-containing protein [HDHD]-3 and NADH-ubiquinone oxidoreductase 75 kDa subunit [NDUFS]-1 proteins) were determined using immunohistochemistry, immunofluorescence and immunogold labelling techniques.

Results More than 80% of end-stage diabetic kidney disease induced by STZ injection simultaneously exhibited alpha-2u globulin nephropathy with mitochondrial degeneration and filtration apparatus especially pedicels impairment. They also showed significantly upregulated AQP-1, -2, -4 and -5, HDHD-3 and NDUFS-1 compared with those of the rats without alpha-2u globulin nephropathy.

Conclusions STZ-induced alpha-2u globulin nephropathy during end-stage diabetic kidney disease in association with deterioration of renal filtration, renal tubular damage with adaptation and mitochondrial apoptosis.

1. Background

Alpha-2u globulin nephropathy, a deposition of alpha-2u globulin (a lipocalin family protein with proteolytic and hydrolytic-resistant activities) in proximal tubule lysosomes, is an important toxicological syndrome that presents only in male rats and is relevant to nephropathy and renal neoplasia [1]. Furthermore, alpha-2u globulin is synthesised in the liver of male rats under multi-hormonal control, especially androgen [2]. Industrial or environmental chemicals and drugs have been reported to cause alpha-2u globulin nephropathy in male rats, including unleaded gasoline, 1,4-dichlorobenzene, pentachloroethane, synthetic jet fuel and diesel, fuel marine, levamisole and RG7129 (β -site amyloid binding protein) [1, 3–6]. Histopathological changes in rats with alpha-2u globulin nephropathy include hyaline droplet deposition in the cytoplasm and lumen of the proximal tubule, tubular degeneration and regeneration, tubular dilatation and parenchymal inflammation [6]. Presently, it is well documented that streptozotocin (STZ) injections have been used to induce hyperglycaemia in rodents, which leads to renal injury with similarities to human diabetic nephropathy. Renal pathology in STZ-induced hyperglycaemic rats mainly consists of glomerular hypertrophy, hypercellularity, tubular dilatation and atrophy, thickening of the glomerular basement membrane and mesangial expansion [7]. However, there have not yet been

reports that alpha-2u globulin nephropathy can be induced by STZ injection in male rat as shown by previously mentioned drugs. Interestingly, Sun and colleague suggested that, in an STZ-induced diabetic rat, alpha-2u globulin and its modified form are dysregulated in renal mitochondria, leading to a reduction in β -oxidation of long chain fatty acids, decreased energy supply, increment in the number of fatty acid depositions and thus renal damage [8]. Along these lines of thought, histopathology, immunohistochemistry, electron microscopy and immunogold labelling techniques were performed to demonstrate the presence of alpha-2u globulin nephropathy in STZ-induced diabetic rats in relation to the alteration of (i) water reabsorption and filtration function as characterised by aquaporins (AQP)-1, -2, -4 and -5, (ii) mitochondrial energetic maintenance protein using haloacid dehalogenase-like hydrolase domain-containing protein (HDHD)-3 and (iii) mitochondrial apoptotic marker by NADH-ubiquinone oxidoreductase 75 kDa subunit (NDUFS)-1. Clinico-histopathological and fine morphological appearances are also discussed.

2. Results

2.1 STZ induces alpha-2u globulin nephropathy in moribund hyperglycaemic rats

As a consequence of STZ-induced hyperglycaemia in male rats, they all had a blood glucose level > 200 mg/dL (Fig. 1A) with polyuria 7 days post-induction. Twelve of them (12/20; 60%) showed severe clinical illness, such as anorexia, depression, weight loss ($\geq 20\%$) and moribund 10–14 days post-induction, while the rest had acceptable clinical manifestations with fair prognosis. Ten of the moribund rats (10/12; 83.33%) had obviously reddish urine and were microscopically diagnosed as having alpha 2u-globulin nephropathy. The blood sugar level between the rats with (N = 10) or without (N = 10) alpha 2u-globulin nephropathy was found to be not significantly different (Fig. 1A). Histopathological changes in the liver, pancreas and kidneys from the rats with and without alpha 2u-globulin nephropathy were scored as shown in the Fig. 1B–D, respectively. Although histopathological lesions of the liver and pancreas in alpha 2u-globulin nephropathic rats tended to be higher than in the rats without alpha 2u-globulin nephropathy, the difference was not statistically significant (Fig. 1B,C). In addition, the alpha 2u-globulin nephropathic rats exhibited a significantly higher renal histopathological score than that presented in non-alpha 2u-globulin nephropathic rats (Fig. 1D). A hallmark of histopathological findings in alpha 2u-globulin nephropathy are the deposition of a hyaline cast in the urinary space and renal tubule, particularly in proximal convoluted tubules (PCTs), distal convoluted tubules (DCTs) and collecting duct (CD) (Fig. 2B-E), intracytoplasmic hyaline droplet deposition in the PCTs (Fig. 2C,D) and tubular degeneration and regeneration (Fig. 2F,G). However, there is no evidence of renal neoplasia in this study.

2.2 Renal ultrastructural changes in alpha-2u globulin nephropathy rats

To characterise ultrastructural changes in the renal tubular mitochondria and renal filtrate apparatus including pedicels, glomerular basement membrane and endothelial cells, we conducted electron microscopy studies. Epithelial cells of the PCTs in non-alpha 2u-globulin nephropathic kidneys had better preserved architecture with less vacuolar degeneration (Fig. 3A) than those observed in alpha 2u-globulin nephropathic kidneys (Fig. 3B; +). Intracytoplasmic hyaline droplets were characterised by 0.5–3.0 µm of lobulated electron-dense material in the cytoplasm of epithelial cells of the PCT (Fig. 3B,C; *). Mitochondrial swelling and degeneration (Fig. 3E; *) were generally found in alpha 2u-globulin nephropathic kidneys compared to more intact mitochondria found in non-alpha 2u-globulin nephropathic kidneys (Fig. 3D; *). Moreover, pedicels in the visceral layer of the Bowman's capsule showed high-grade degeneration in the alpha 2u-globulin nephropathic kidneys (Fig. 3G; arrow) compared with that of non-alpha 2u-globulin nephropathic kidneys (Fig. 3F; arrow). Hyaline cast deposition was also detected in the urinary space with lamellated debris material (Fig. 3H; *).

2.3 AQP-1, -2, -4 and - 5 are upregulated in alpha-2u globulin nephropathy rats

To determine water reabsorption and filtration function under hyperglycaemia with or without alpha 2u-globulin nephropathy, immunohistochemical and immunofluorescence staining of AQPs was examined. The results revealed immunolocalisation of AQP-1 and - 2, -4, and - 5 in the PCTs and CD, respectively (Fig. 4A–F). AQP-1, -2, -4 and - 5 were found to be upregulated in the alpha 2u-globulin nephropathic kidneys as labelled on PCTs (Fig. 4G–O) and CD (Fig. 4P–X), respectively.

2.4 Altered mitochondrial proteins in alpha-2u globulin nephropathy rats

To characterise mitochondrial function in terms of energetic balance and apoptosis via HDHD-3 and NDUFS-1 expression between the rats with or without alpha 2u-globulin nephropathy, immunogold labelling was performed. The results showed that the expression levels of HDHD-3 and NDUFS-1 were significantly increased in the mitochondria of PCTs from the alpha 2u-globulin nephropathic kidneys when compared with those of non-alpha 2u-globulin nephropathic kidneys (Fig. 5).

3. Discussion

Sex- and species-specific diseases have been reported for decades since the discovery of unleaded gasoline was shown to lead to kidney tumours in male rats but not in females and both sexes of mice [3]. Likewise, the characterisation of alpha 2u-globulin nephropathy in male rats has also been discussed for decades [1–6, 8–10]. Several chemicals and drugs have been demonstrated to induce alpha 2u-globulin nephropathy only in mature male rats in association with neoplasia enhancement. Alpha 2u-globulin is synthesised in the liver under the influence of androgenic hormone and is released into blood circulation. This protein is freely filtered by the glomeruli and is reabsorbed by the P2 segment of the proximal tubule

[3, 11–13] with persistent deposition due to its resistance to hydrolytic and proteolytic enzymes in the lysosomes, and approximately half of them are excreted in the urine [11, 12]. The accumulation of alpha 2u-globulin is cytotoxic and leads to single cell necrosis, a nidus for granular cast formation and reversible re-epithelialisation as presented by regenerative tubules [2, 14, 15]. Enhanced cellular proliferation initiates the transformation of proximal tubules to preneoplastic and neoplastic lesions [2, 16]. The primary histopathological change in alpha 2u-globulin nephropathy is intracytoplasmic “hyaline droplet” or “eosinophilic body” deposition in the proximal tubules with a variety of forms from spherical to polyangular [1, 4–6, 9, 10, 14, 16].

STZ, a nitrosourea alkylating agent or anticancer-antibiotic drug, has occasionally been used as a cytotoxic agent for treating some types of human tumours, e.g., lymphoma, sarcomas and Islet of Langerhans cancer [17]. It has also been extensively used for developing rodent models of diabetes and diabetic nephropathy. Interestingly, the present study demonstrates that end-stage nephropathy induced by STZ exhibits alpha 2u-globulin nephropathy in > 80% of the moribund male rats. Levamisole is also an example of an anticancer and antiparasitic drug that causes alpha 2u-globulin nephropathy only in male rats. Similar to previous studies, intracytoplasmic hyaline droplet deposition in PCTs (Fig. 2C,D) leads to cellular degeneration as characterised by the increment in vacuolated degeneration (Fig. 2D,E) and tubular degeneration and regeneration (Fig. 2F,G, respectively). In contrast to other chemicals or drugs that induce 2u-globulin nephropathy, preneoplastic and neoplastic lesions were not observed in end-stage renal kidney disease induced by STZ. Moreover, electron micrographs also show the presence of mitochondrial degeneration and swelling in rats with alpha 2u-globulin nephropathy (Fig. 3D,E). These results clearly suggest that the cytotoxic properties of alpha 2u-globulin cause cellular and organelle damages. Additionally, considering the glomerular filtration capacity in alpha 2u-globulin nephropathic rats, this study demonstrates deterioration of the filtering apparatus, especially pedicels, as shown in the Fig. 3F,G. However, the detail mechanisms involved in this impairment caused by alpha 2u-globulin deposition require further study.

Diabetic nephropathy is a microangiopathic complication present in one-third of diabetes mellitus patients [18]. It has been claimed that dysregulation of the water channel membrane protein “aquaporin; AQP” in the kidney plays an important role in the pathogenesis of several kidney diseases including diabetic nephropathy [18–20]. Eight AQPs, AQP-1–7 and – 11, are expressed in the kidney to maintain normal urine concentration [20]. Several reports indicate that alterations of AQP-1, -2, -4 and – 5 expression are highly associated with renal diseases. AQP-1 functions in hypertonicity formation and is expressed in apical and basolateral membranes of proximal tubules, descending thin limbs of Henle and descending vasa recta [21]. It also localises in the β -laminin of the glomerular basement membrane [19]. AQP-2, a urine concentration regulator under anti-diuretic hormone, is located at the apical membrane of the collecting duct [22]. AQP-4, a water permeability regulator, is located at the basolateral membrane of the collecting duct and exports water into the cytoplasm via AQP-2 [20]. Lastly, AQP-5 is located in type B intercalated cells of the collecting duct with unclear function [23]. Upregulation of glomerular AQP-1 is found in all forms of human renal diseases, probably due to compensation for losing cellular integrity [19]. Upregulation of AQP-2 and – 5 is closely related to the progression of diabetic nephropathy in

diabetic patients and are good candidates to use for diagnosis [18, 24]. Recently, Go and Zhang also reported that an increase in AQP-5 in patients with diabetic nephropathy is independently associated with a reduction in the glomerular filtration rate [25]. In addition, a STZ-induced diabetic rat model exhibits a high level of anti-diuretic hormone, leading to upregulation of AQP-2 as a compensatory mechanism [26]. Dysregulation of intrarenal AQP-4 is involved in end-stage renal disease in HIV patients with glomerulosclerosis and renal tubular dysfunction [27]. In the present study, immunohistochemical studies reveal significant upregulation of AQP-1, -2, -4 and -5 in the alpha 2u-globulin nephropathic rats (Fig. 4). These findings likely indicate that increases in AQP-1, -2, -4 and -5 responses are (i) compensatory during high cellular and mitochondrial degeneration due to alpha 2u-globulin deposition in the PCTs, (ii) an advanced stage of diabetic kidney disease, (iii) a depletion of glomerular filtration capacity in association with the presence of pedicels disruption and (iv) renal tubule dysfunction, particularly PCTs, DCTs and CD.

According to mitochondrial function and its architecture, mitochondrial dysfunction is a crucial factor in the pathogenesis of diabetic kidney diseases regarding reactive oxygen species overproduction, apoptosis activation and mitophagy defects [28–34]. The kidney is an extreme oxygen consumption organ, which renders it sensitive to mitochondrial dysfunction. A hyperglycaemic environment also contributes to direct damage of renal tubular cells [28]. Dysregulation of essential mitochondrial genes in diabetic kidney diseases has been reported in relevance to the severity of renal pathology, e.g., glomerular endothelial injury, glomerulosclerosis and podocyte defects [30]. A change in the metabolic energy source under diabetic conditions results in increased oxygen consumption in the kidney and leads to renal hypoxia, ischaemia and necrosis [8, 29]. Our recent studies have demonstrated that cellular power synthesis (Haloacid Dehalogenase-Like Hydrolase Domain-Containing [HDHD]-3) and a mitochondrial apoptotic marker (NADH: ubiquinone oxidoreductase core subunit S1 [NDUFS-1]) in liver mitochondria in sericin-fed rats are preserved compared to those of non-treated rats under hypercholesterolemic conditions [35, 36]. In this study, the immunogold labelling technique indicates significant upregulation of HDHD-3 and NDUFS-1 in the alpha 2u-globulin nephropathic rats (Fig. 5). This suggests the high incidence of degenerative mitochondria in the alpha 2u-globulin nephropathic kidney, which attempt to increase energetic protein for the maintenance of renal function and integrity even when high levels of apoptosis were also observed.

4. Conclusions

During end-stage diabetic kidney disease induced by STZ injection in male rats, alpha 2u-globulin nephropathy was predominately observed in association with upregulation of renal water channel membrane proteins (AQP-1, -2, -4 and -5), mitochondrial energetic maintenance protein (HDHD-3) and mitochondrial apoptotic protein (NDUFS-1). All of these phenomena are likely due to compensation for renal damage in advanced stages of kidney disease, particularly toward tubular and glomerular filtrate functions. These findings are useful for understanding the pathogenesis of alpha 2u-globulin nephropathy in association with diabetic kidney disease induced by STZ infection.

5. Methods

5.1 STZ-induced hyperglycaemic rat model

Animal experimentation was conducted at the Research and Development Unit, Academic Service Division, National Laboratory Animal Center, Mahidol University (NLAC-MU). Animal experimentation was performed following to the Thai Animals for Scientific Purposes Act, B.E. 2558 and the Guidelines for the use of animals of the National Research Council of Thailand. Eight week-old male (n = 20) Wistar rats were obtained from NLAC-MU. All of the rats were housed in a temperature-, humidity- and illumination-controlled room and fed *ad libitum* with standard diet and reverse-osmosis water. Consequent to the acclimatisation period, all rats were fasted for 6 h before being intraperitoneally infected with a single dose of 45 mg/kg streptozotocin (Sigma-Aldrich, USA) in fresh 0.1 M citrate buffer, pH 4.0 to induce hyperglycaemia [34]. Fasting blood glucose was examined in all of the rats, and a blood sugar level of ≥ 200 mg/dL was considered diabetic stage. Clinical manifestations were carefully observed daily by trained personnel. Two weeks post-induction, all surviving rats and moribund or rats that lost $\geq 20\%$ of their weight were humanely euthanised using an overdose of carbon dioxide inhalation. Their kidneys were collected, divided into two and then fixed in 10% neutral buffer formalin and 2.5% glutaraldehyde in 0.1 M sucrose phosphate buffer (SPB) for histopathologic and electron microscopic studies, respectively.

5.2 Histopathological studies

To demonstrate the presence of alpha 2u-globulin nephropathy in the STZ-induced diabetic rats and other histopathological changes in the liver and pancreas, histopathological studies were performed. Fixed kidneys, liver and pancreas underwent standard tissue processing and were cut into 5 μm thick sections. These sections were then stained with haematoxylin and eosin (H&E) and examined under a light microscope, focusing on (i) intracytoplasmic hyaline droplet deposition, tubular cast formation, tubular degeneration, tubular regeneration and glomerular atrophy for kidney, (ii) pyknotic nuclei, lymphocyte proliferation and centrilobular microvesicular steatosis for liver and (iii) Islet of Langerhans degeneration, vacuolar degeneration in the acinar gland and interstitial cell necrosis and inflammation of the pancreas. The lesions were semi-quantitatively graded using H-score (distribution [~ 0 -100%/section] \times severity score [0–3: 0 = absent, 1 = mild, 2 = moderate and 3 = severe]) as shown in our previous studies [36-40].

5.3 Immunohistochemical and immunofluorescence studies

To determine the pathogenesis of alpha 2u-globulin nephropathy induced by STZ injection, as relevant to water absorption and glomerular filtrate function via AQP, immunohistochemical (IHC) and immunofluorescence (IF) studies were conducted using EnVision FLEX/HRP kit (DAKO, Denmark) and VectaFluor Duet immunofluorescence double labelling kit, DyLight 488 Anti-rabbit (green)/DyLight 594 Anti-mouse (red) (VECTOR, USA), respectively. The sections were deparaffinised in xylene, hydrated in a series of graded ethanol and heat-retrieved to enhance the antigenicity in citrate buffer, pH 6.0. Polyclonal rabbit anti-AQP-1, -2, -4 and -5 (Millipore, USA) antibodies were incubated on the tissues. Appropriate secondary antibodies matching their conjugate and visualisation system from the kit were applied to the

sections. The nuclei were counterstained by either haematoxylin or VECTASHIELD Antifade mounting medium with DAPI (VECTOR, USA) for IHC and IF, respectively. Immunolocalisation was measured using the H-score as mentioned above. In addition, the area of expression as a percentage was determined using an image analysis programme (ImageJ, version 1.51J8, NIH). Briefly, five images of labelled areas were captured and transformed to binary images. Immunolocalisation was defined by the threshold mode and determined as an area fraction (%).

5.4 Electron microscopic studies

To demonstrate the fine morphological structure of alpha 2u-globulin nephropathy in STZ-induced diabetes, electron microscopic studies were performed. The kidneys were again fixed with 1% osmium tetroxide in 0.1 M SPB, dehydrated in a series of graded ethanol, infiltrated and embedded in LR white resin (EMS, USA), polymerised in a 65°C oven for 24–48 h, cut into 100 nm thickness and finally stained with uranyl acetate and lead citrate. Ultrastructural changes in relation to alpha 2u-globulin nephropathy were examined under a transmission electron microscope (TEM) (Hitachi; model HT7700, Japan).

5.5 Immunogold labelling technique

To clarify the immunolocalisation of HDHD-3 (energetic maintenance protein) and NDUFS-1 (apoptotic protein) in the renal mitochondria, immunogold electrons were used. After the sections were blocked with 50 mM glycine and 5% bovine serum albumin (BSA) (EMS, USA), they were incubated with the described primary antibodies for 1 h at room temperature. Immunoglobulin (Ig) G conjugated with 10 nm gold particles (EMS, USA) was then applied to the sections for 1 h. Silver enhancement was performed using the Aurion R-Gent SE-EM kit (EMS, USA). Finally, the sections were stained with lead citrate and uranyl acetate and examined under TEM, focusing on the amount of gold labelling/mitochondria.

5.6 Statistical analysis

GraphPad PRISM, version 6.05, was used for statistical analysis. Either independent *t*-tests or analysis of variance was performed to characterise the difference between the groups and was expressed as the mean \pm SEM. The 95% confidence interval $p < 0.05$ was considered statistically significant.

6. Abbreviations

AQP	Aquaporin
BSA	bovine serum albumin
CD	colleting duct
DCTs	distal convoluted tubules
H&E	haematoxylin and eosin
HDHD	haloacid dehalogenase-like hydrolase domain-containing protein
IF	Immunofluorescence
IHC	Immunohistochemical
NADH	Nicotinamide adenine dinucleotide
NDUFS	NADH-ubiquinone oxidoreductase 75 kDa subunit
PCTs	proximal convoluted tubules
SPB	sucrose phosphate buffer
STZ	Streptozotocin
TEM	transmission electron microscope

7. Declarations

Ethics approval and consent to participate

Animal studies were approved by the National Laboratory Animal Centre – Animal Care and Use Committee, Mahidol University, Thailand (Approval No.: NLAC-MU Protocol No. RA2019-49).

Consent for publication

Not applicable.

Availability of data and materials

The datasets used and/or analysed during the current study are available from the corresponding author upon reasonable request.

Competing interests

The authors declare that there are no conflicts of interest regarding the publication of this paper.

Funding

This study was funded by the Kasikorn Thai Bank, Thailand, through KK, under the project named “Efficacy and safety study on *Moringa oleifera* leaf extract of propagation from Thong Noi Palace, Nan Province for nutritional and product development.”

Authors' contributions

K.K., W.A., R.T. and S.A. designed the experimental study. K.K. and W.A. conducted the animal experiments. S.A., K.T., N.P. and T.K. performed the histopathological, immunohistochemical and electron microscope studies. S.A., K.T. and N.P. interpreted the data and drafted the manuscript. All authors have read and approved of the final manuscript.

Acknowledgements

Additional support was provided by (i) the Faculty of Tropical Medicine and (ii) National Laboratory Animal Center, Mahidol University and (iii) Faculty of Science, Naresuan University.

References

1. Swenberg JA, Short B, Borghoff S, Strasser J, Charbonneau M. The comparative pathobiology of alpha 2u-globulin nephropathy. *Toxicol Appl Pharmacol.* 1989;97(1):35-46.
2. Swenberg JA, Lehman-McKeeman LD. alpha 2-Urinary globulin-associated nephropathy as a mechanism of renal tubule cell carcinogenesis in male rats. *IARC Sci Publ.* 1999(147):95-118.
3. Swenberg JA. Alpha 2u-globulin nephropathy: review of the cellular and molecular mechanisms involved and their implications for human risk assessment. *Environ Health Perspect.* 1993;101 Suppl 6:39-44.
4. Borghoff SJ, Prescott JS, Janszen DB, Wong BA, Everitt JI. alpha 2u-Globulin nephropathy, renal cell proliferation, and dosimetry of inhaled tert-butyl alcohol in male and female F-344 rats. *Toxicol Sci.* 2001;61(1):176-86.
5. Hard GC, Cohen SM, Ma J, Yu F, Arnold LL, Banton MI. Histopathology re-examination of the NTP toxicity/carcinogenicity studies of tert-butyl alcohol to identify renal tumor and toxicity modes of action. *Regulatory Toxicology and Pharmacology.* 2019;102:65-73.
6. Jacobsen B, Freichel C, Eichinger-Chapelon A, Brink A, Hoflack JC, Albassam M, Lenz B. Drug-induced Obstructive and Retrograde Nephropathy Associated with 2u-globulin in Male Rats. *Toxicologic Pathology.* 2019;47(2):138-49.
7. Tesch GH, Allen TJ. Rodent models of streptozotocin-induced diabetic nephropathy. *Nephrology (Carlton).* 2007;12(3):261-6.

8. Sun SH, Liu SQ, Cai CP, Cai R, Chen L, Zhang QB. Down-regulation of alpha-2u globulin in renal mitochondria of STZ-induced diabetic rats observed by a proteomic method. *Annales D Endocrinologie*. 2012;73(6):530-41.
9. Doi AM, Hill G, Seely J, Hailey JR, Kissling G, Bucher JR. alpha 2u-globulin nephropathy and renal tumors in national toxicology program studies. *Toxicologic Pathology*. 2007;35(4):533-40.
10. Frazier KS, Seely JC, Hard GC, Betton G, Burnett R, Nakatsuji S, Nishikawa A, Durchfeld-Meyer B, Bube A. Proliferative and Nonproliferative Lesions of the Rat and Mouse Urinary System. *Toxicologic Pathology*. 2012;40(4):14-86.
11. Neuhaus OW, Flory W, Biswas N, Hollerman CE. Urinary excretion of alpha 2 mu-globulin and albumin by adult male rats following treatment with nephrotoxic agents. *Nephron*. 1981;28(3):133-40.
12. Neuhaus OW, Lerseth DS. Dietary control of the renal absorption and excretion of alpha 2u-globulin. *Kidney Int*. 1979;16(3):409-15.
13. Roy AK, Neuhaus OW, Harmison CR. Preparation and characterization of a sex-dependent rat urinary protein. *Biochim Biophys Acta*. 1966;127(1):72-81.
14. Burnett VL, Short BG, Swenberg JA. Localization of alpha 2u-globulin within protein droplets of male rat kidney: immunohistochemistry using perfusion-fixed, GMA-embedded tissue sections. *J Histochem Cytochem*. 1989;37(6):813-8.
15. Short BG, Burnett VL, Swenberg JA. Elevated proliferation of proximal tubule cells and localization of accumulated alpha 2u-globulin in F344 rats during chronic exposure to unleaded gasoline or 2,2,4-trimethylpentane. *Toxicol Appl Pharmacol*. 1989;101(3):414-31.
16. Dietrich DR, Swenberg JA. The presence of alpha 2u-globulin is necessary for d-limonene promotion of male rat kidney tumors. *Cancer Res*. 1991;51(13):3512-21.
17. Yang H, Wright JR, Jr. Human beta cells are exceedingly resistant to streptozotocin in vivo. *Endocrinology*. 2002;143(7):2491-5.
18. Rossi L, Nicoletti MC, Carmosino M, Mastrofrancesco L, Di Franco A, Indrio F, Lella R, Laviola L, Giorgino F, Svelto M *et al*. Urinary Excretion of Kidney Aquaporins as Possible Diagnostic Biomarker of Diabetic Nephropathy. *J Diabetes Res*. 2017;2017:4360357.
19. Bedford JJ, Leader JP, Walker RJ. Aquaporin expression in normal human kidney and in renal disease. *J Am Soc Nephrol*. 2003;14(10):2581-7.
20. He J, Yang B. Aquaporins in Renal Diseases. *Int J Mol Sci*. 2019;20(2).
21. Chou CL, Knepper MA, Hoek AN, Brown D, Yang B, Ma T, Verkman AS. Reduced water permeability and altered ultrastructure in thin descending limb of Henle in aquaporin-1 null mice. *J Clin Invest*. 1999;103(4):491-6.
22. Ren H, Yang B, Molina PA, Sands JM, Klein JD. NSAIDs Alter Phosphorylated Forms of AQP2 in the Inner Medullary Tip. *PLoS One*. 2015;10(10):e0141714.
23. Procino G, Mastrofrancesco L, Sallustio F, Costantino V, Barbieri C, Pisani F, Schena FP, Svelto M, Valenti G. AQP5 is expressed in type-B intercalated cells in the collecting duct system of the rat,

- mouse and human kidney. *Cell Physiol Biochem*. 2011;28(4):683-92.
24. Wu H, Chen L, Zhang X, Zhou Q, Li JM, Berger S, Borok Z, Zhou B, Xiao Z, Yin H *et al*. Aqp5 is a new transcriptional target of Dot1a and a regulator of Aqp2. *PLoS One*. 2013;8(1):e53342.
 25. Gao C, Zhang W. Urinary AQP5 is independently associated with eGFR decline in patients with type 2 diabetes and nephropathy. *Diabetes Res Clin Pract*. 2019;155:107805.
 26. Nejsum LN, Kwon TH, Marples D, Flyvbjerg A, Knepper MA, Frokiaer J, Nielsen S. Compensatory increase in AQP2, p-AQP2, and AQP3 expression in rats with diabetes mellitus. *Am J Physiol Renal Physiol*. 2001;280(4):F715-26.
 27. Bryant JL, Guda PR, Ray S, Asemu G, Sagi AR, Mubariz F, Arvas MI, Khalid OS, Shukla V, Nimmagadda VKC *et al*. Renal aquaporin-4 associated pathology in TG-26 mice. *Exp Mol Pathol*. 2018;104(3):239-49.
 28. Flemming NB, Gallo LA, Forbes JM. Mitochondrial Dysfunction and Signaling in Diabetic Kidney Disease: Oxidative Stress and Beyond. *Semin Nephrol*. 2018;38(2):101-10.
 29. Forbes JM, Thorburn DR. Mitochondrial dysfunction in diabetic kidney disease. *Nat Rev Nephrol*. 2018;14(5):291-312.
 30. Qi H, Casalena G, Shi S, Yu L, Ebefors K, Sun Y, Zhang W, D'Agati V, Schlondorff D, Haraldsson B *et al*. Glomerular Endothelial Mitochondrial Dysfunction Is Essential and Characteristic of Diabetic Kidney Disease Susceptibility. *Diabetes*. 2017;66(3):763-78.
 31. Sharma K, Karl B, Mathew AV, Gangoiti JA, Wassel CL, Saito R, Pu M, Sharma S, You YH, Wang L *et al*. Metabolomics reveals signature of mitochondrial dysfunction in diabetic kidney disease. *J Am Soc Nephrol*. 2013;24(11):1901-12.
 32. Wei PZ, Szeto CC. Mitochondrial dysfunction in diabetic kidney disease. *Clin Chim Acta*. 2019;496:108-16.
 33. Ampawong S, Isarangkul D, Aramwit P. Sericin improves heart and liver mitochondrial architecture in hypercholesterolaemic rats and maintains pancreatic and adrenal cell biosynthesis. *Exp Cell Res*. 2017;358(2):301-14.
 34. Ampawong S, Isarangkul D, Aramwit P. Sericin ameliorated dysmorphic mitochondria in high-cholesterol diet/streptozotocin rat by antioxidative property. *Exp Biol Med (Maywood)*. 2017;242(4):411-21.
 35. Ampawong S, Isarangkul D, Reamtong O, Aramwit P. Adaptive effect of sericin on hepatic mitochondrial conformation through its regulation of apoptosis, autophagy and energy maintenance: a proteomics approach. *Sci Rep*. 2018;8(1):14943.
 36. Tirawanchai N, Kengkoom K, Isarangkul D, Burana-Osot J, Kanjanapruthipong T, Chantip S, Phattanawasin P, Sotanaphun U, Ampawong S. A combination extract of kaffir lime, galangal, and lemongrass maintains blood lipid profiles, hepatocytes, and liver mitochondria in rats with nonalcoholic steatohepatitis. *Biomed Pharmacother*. 2020;124:109843.
 37. Ampawong S, Aramwit P. Tolerogenic responses of CD206+, CD83+, FOXP3+, and CTLA-4 to sericin/polyvinyl alcohol/glycerin scaffolds relevant to IL-33 and HSP60 activity. *Histol Histopathol*.

2016;31(9):1011-27.

38. Ampawong S, Chaisri U, Viriyavejakul P, Prapansilp P, Grau GE, Turner GD, Pongponratn E. A potential role for interleukin-33 and gamma-epithelium sodium channel in the pathogenesis of human malaria associated lung injury. *Malar J.* 2015;14:389.
39. Maknitikul S, Luplertlop N, Chaisri U, Maneerat Y, Ampawong S. Featured Article: Immunomodulatory effect of hemozoin on pneumocyte apoptosis via CARD9 pathway, a possibly retarding pulmonary resolution. *Exp Biol Med (Maywood).* 2018;243(5):395-407.
40. Maknitikul S, Luplertlop N, Grau GER, Ampawong S. Dysregulation of pulmonary endothelial protein C receptor and thrombomodulin in severe falciparum malaria-associated ARDS relevant to hemozoin. *PLoS One.* 2017;12(7):e0181674.

Figures

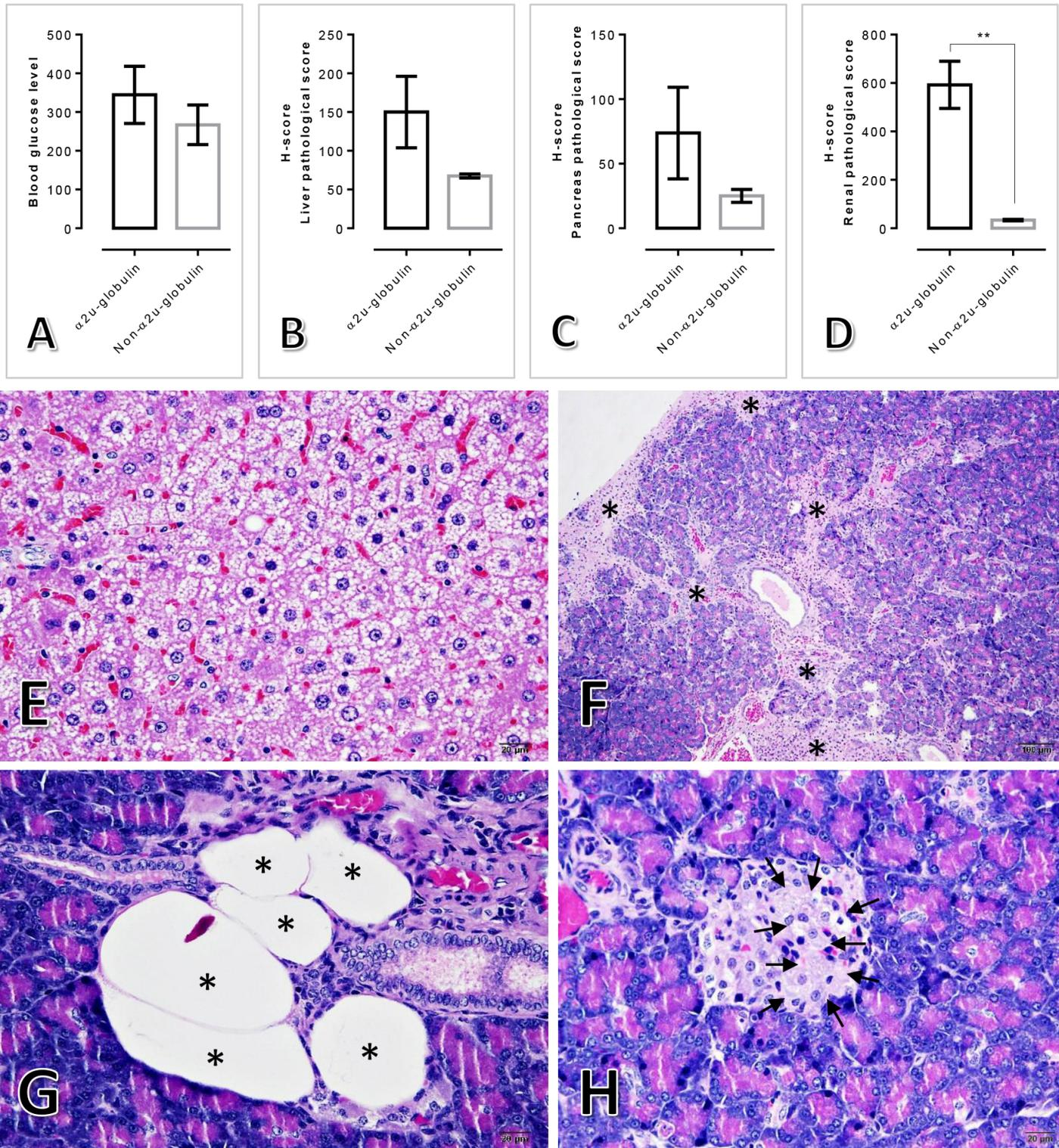

Figure 1

Blood glucose level and histopathological score from STZ-induced hyperglycaemic rats. A-D: Blood sugar level and histopathological changes in liver, pancreas and kidney using the H-score; E-H: histopathological appearance of the liver and pancreas by H&E staining; E: diffused centrilobular hepatic microvesicular steatosis; F (*): focal pancreatic necrosis, interstitial inflammation and fibrosis; G (*): focal

cyst formation in the pancreatic gland; H (arrow): cellular swelling and degeneration in the Islet of Langerhans.

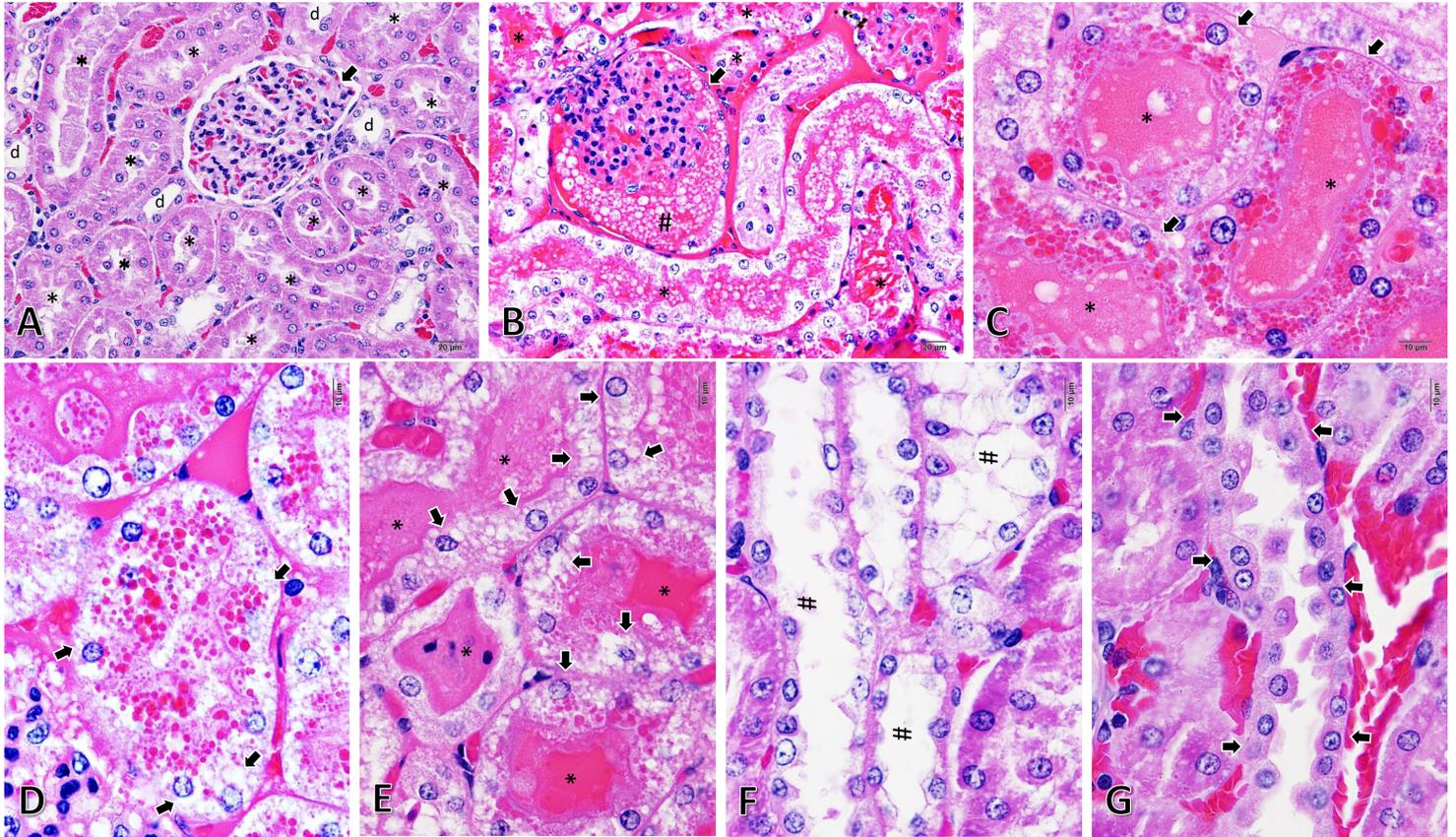

Figure 2

Histopathological changes in the kidneys of STZ-induced hyperglycaemic rats between early- and end-stage nephrotic syndrome. A-G: Renal histopathological appearance by H&E staining; A: intact kidney from non-alpha 2u-globulin nephropathic rats with preserved PCTs (*), DCTs (d) and glomerulus (arrow); B-G: pathological changes in alpha 2u-globulin nephropathic rats consisting of glomerular atrophy (B; arrow) with Bowman's space distension by hyaline cast deposition (B; #), PCT degeneration and hyaline cast deposition (B; * and C; *), intracytoplasmic hyaline droplet deposition in PCTs (C; arrow and D), vacuolated degeneration in the PCT (D; arrow) and CD (E; arrow), hyaline cast deposition in the CD (E; *) and tubular degeneration (F; #) and regeneration (G; arrow).

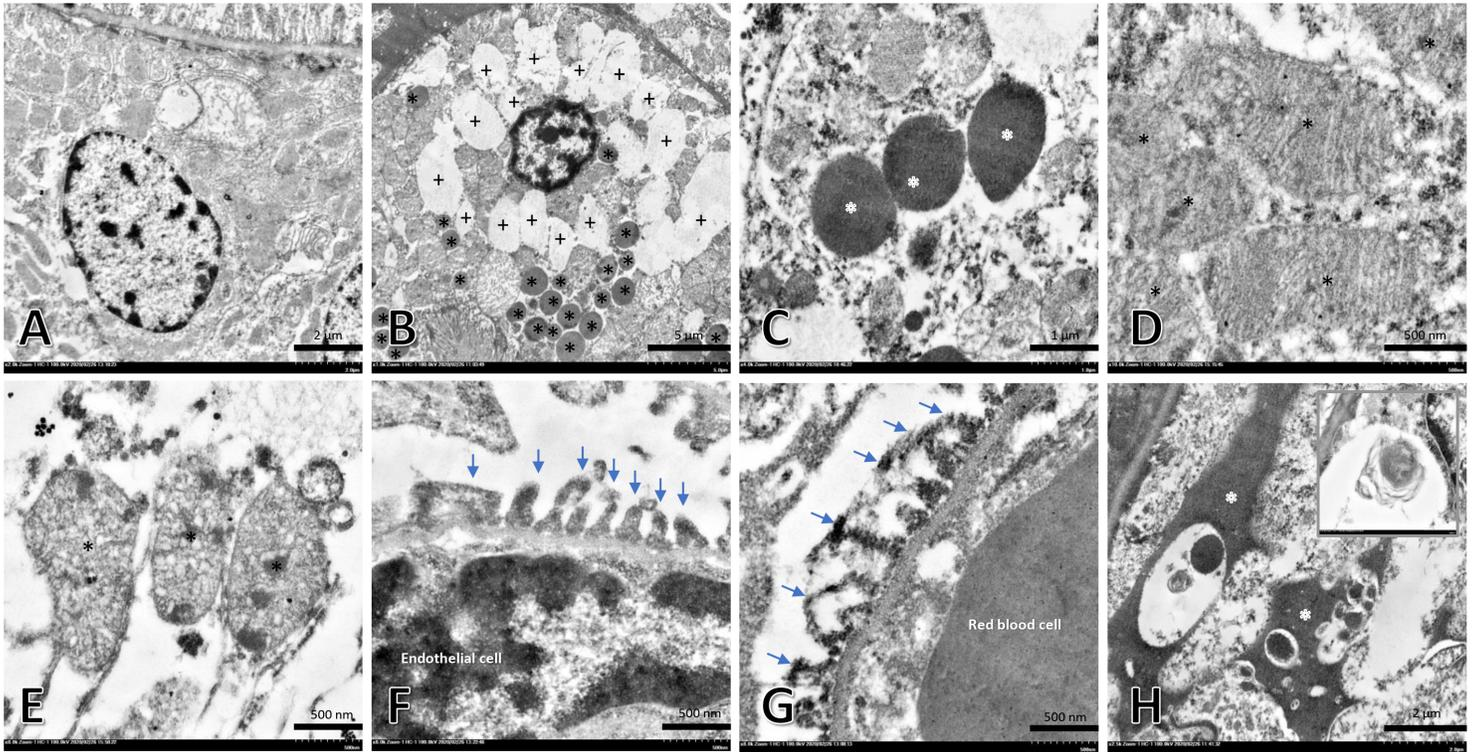

Figure 3

Ultrastructural changes in the kidney from STZ-induced hyperglycaemic rats with or without 2u-globulin nephropathy. A: Epithelial cells in the PCT without 2u-globulin deposition; B,C: epithelial cells in the PCT with 2u-globulin deposition (*) and vacuolated degeneration (+), intact (D; *) and swelling or degenerative (E; *) mitochondria in the rats with (E) or without (D) alpha 2u-globulin nephropathy; F-G: podocyte foot processes (arrow) in the rats with (G) or without (F) 2u-globulin nephropathy; H: hyaline cast (*) deposition in the urinary space; H-inset: higher magnification of the lamellated body.

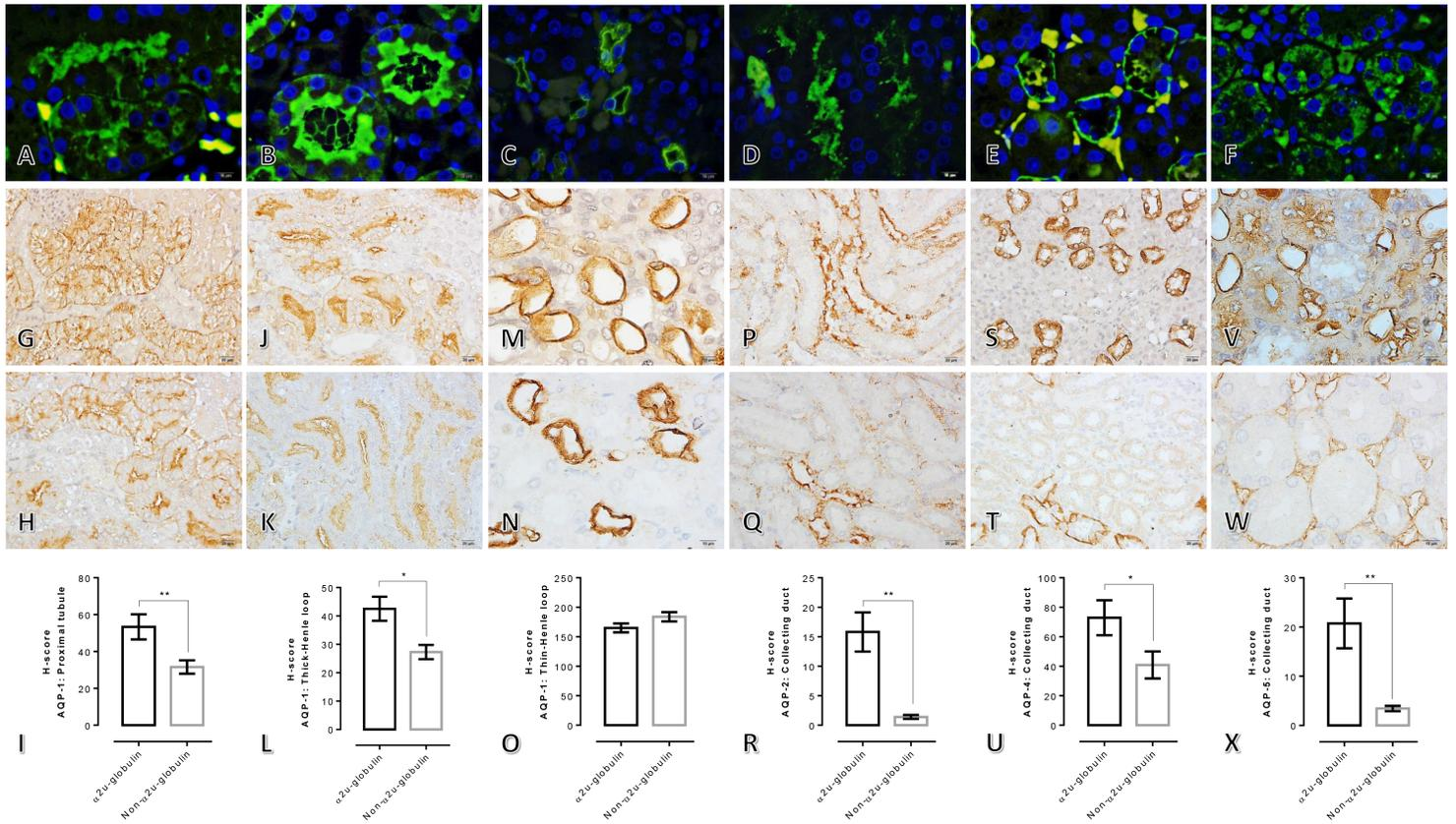

Figure 4

Renal AQP-1, -2, -4 and -5 expression in rats with and without alpha 2u-globulin nephropathy. A-F: Immunofluorescence staining of AQP-1 in the PCT (A) and thick and thin segments of the Henle loop (B and C, respectively) and AQP-2, -4 and -5 in the CD (D-F, respectively); immunoreactivity is represented as green; DyLight 594; G-X: immunohistochemical staining of AQP-1 (G-O), -2 (P-R), -4 (S-U) and -5 (V-X) and their expression H-scores.

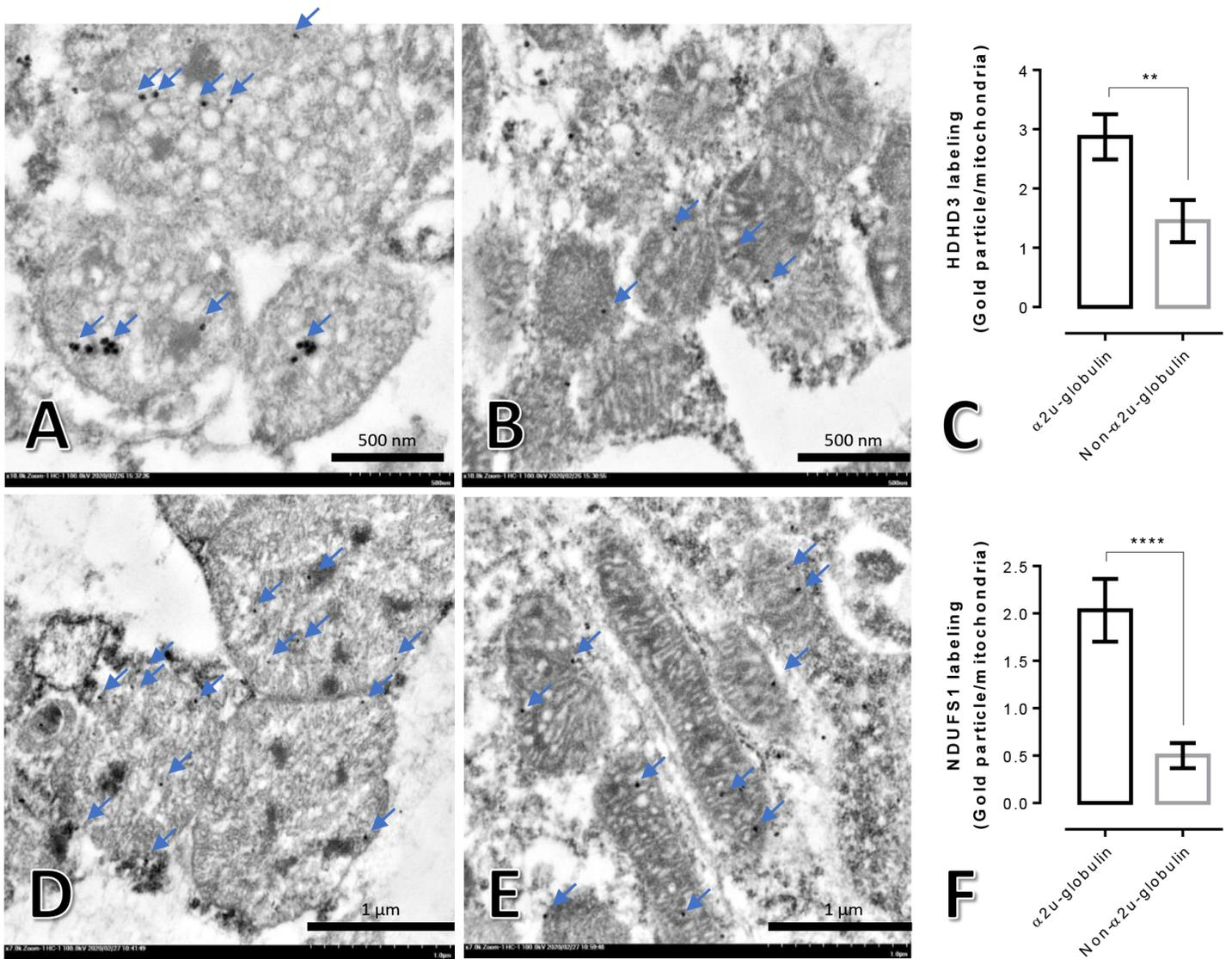

Figure 5

HDHD-3 and NDUFS-1 immunogold labelling in renal mitochondria from rats with and without alpha 2u-globulin nephropathy. A-C: gold labelling (arrow) of HDHD-3 in mitochondria from 2u-globulin nephropathic rats (A) and non-2u-globulin nephropathic rats (B) and presented via a bar graph (C); D-F: gold labelling (arrow) of HDHD-3 in mitochondria from 2u-globulin nephropathic rats (D) and non-2u-globulin nephropathic rats (E) and presented via a bar graph (F).

Supplementary Files

This is a list of supplementary files associated with this preprint. Click to download.

- [NC3RsARRIVEGuidelinesChecklistfillableSA.pdf](#)