

# The adhesio interthalamica as a neuroanatomical marker of structural differences in healthy adult population

Anna Miró-Padilla (✉ [amiro@uji.es](mailto:amiro@uji.es))

Universitat Jaume I <https://orcid.org/0000-0002-6004-7439>

Jesús Adrián-Ventura

Universitat Jaume I

Víctor Costumero

Universitat Jaume I

María-Ángeles Palomar-García

Universitat Jaume I

Esteban Villar-Rodríguez

Universitat Jaume I

Lidón Marin-Marin

Universitat Jaume I

Naiara Aguirre

Universitat Jaume I

Elisenda Bueichekú

Universitat Jaume I

---

## Research Article

**Keywords:** CAT12, gray matter, adhesio interthalamica, voxel-based morphometry, frontal cortex, individual differences

**Posted Date:** March 12th, 2021

**DOI:** <https://doi.org/10.21203/rs.3.rs-320361/v1>

**License:** © ⓘ This work is licensed under a Creative Commons Attribution 4.0 International License.

[Read Full License](#)

---

# Abstract

The adhesio interthalamica (AI) is a small midline brain structure that connects the left and right thalamus. According to *in vivo* data, between 2.3–22.3% of the general population lack the AI, and the question of whether this absence is more prevalent in males than in females is a matter of debate. Despite the existence of these demographic figures, it remains unclear how this distinctive feature affects healthy people, or what specific anatomic profile is related to the presence or absence of the AI. The aim of this study was to investigate whole brain gray matter (GM) volumetric differences depending on the presence or absence of the AI. A total of 240 healthy adult volunteers completed one MRI scanning session. After the AI assessment, the data from 110 participants were included in the final sample, of which 12.9% of the participants (n = 31) presented complete AI absence vs. 32.9% of participants (n = 79) who presented complete AI presence. Then, whole-brain group comparison analysis revealed that the absent AI brain, compared to the present AI brain, was associated with lower GM volume in the premotor cortex, inferior frontal gyrus, and anterior temporal cortex. Interestingly, neuroscience research has linked emotional and cognitive control brain processing to the latter two regions. The importance of these findings lies in providing a neuroanatomical profile for the absent AI brain in healthy human adults.

## Introduction

Different studies investigated brain anatomy and its relationship with individual differences, thus providing more and more details about the structural organization of the human brain, targeting either its generalities or its particularities. Despite all the advances made, some brain structures have received less attention and interest from the scientific community, and so they have been investigated less. This is the case of the adhesio interthalamica (AI), a region close to the thalamus, about which little is known regarding its anatomical correlates and functional role.

From an anatomical perspective, the AI is considered a small brain structure because its anterior-posterior length extends for ~1cm (see **Figure 1**), and it is formed by nerve cells and nerve fibers (Gray, 1918). When present, the AI usually communicates the two parts of the thalamus, a subcortical structure formed by two large ovoid masses located in each brain hemisphere. Surrounding the internal medullary lamina of the thalamus are the diverse thalamic nuclei, which can be classified as lateral, medial, and anterior masses (Hendelman, 2006). The AI is in contact with the midline nucleus of the medial mass and specifically connects the medial surface of the thalamus, which forms the higher part of the lateral wall of the third ventricle. The dorsomedial nucleus and the intralaminar nuclei, formed by the centromedian and the parafascicular inter alia, are other thalamic nuclei found next to the AI.

Some of the research related to AI has been carried out in order to describe individual differences in the general population, thus generating some demographic data. Postmortem studies have shown that the AI

is absent in approximately 15-25% of healthy humans (Samra & Cooper, 1968); however, *in vivo* studies using magnetic resonance imaging (MRI) increased the variability of this proportion to a range between 2.3% and 22.3% (Trzesniak et al., 2016). Regarding sex differences, some studies have found that the AI is more frequently absent in males than in females (Allen & Gorski, 1991; Borghei et al., 2020; de Souza Crippa et al., 2006; Malobabić et al., 1987; Nopoulos et al., 2001; Samra & Cooper, 1968), although other studies failed to find any significant differences (Damle et al., 2017; Erbağcı et al., 2002; Haghiri et al., 2013; White et al., 2013).

Very little research has been carried out in healthy populations with the objective of investigating the role of the AI. A recent exploratory study by Borghei et al. (2020) used the data on 402 healthy brains from the Human Connectome Project database. The authors found that AI absence was associated with negative emotional function, inhibition, and attention processes. Additionally, the authors suggested that AI presence was predicted by sex, loneliness, and inhibition. In this line, a previous study found that the size of the AI positively mediated the relationship between age and attentional scores, as measured by the Continuous Performance Test–Identical Pairs (Damle et al., 2017). On the other hand, much more literature involves clinical populations, such as schizophrenia (Ceyhan et al., 2008; Ettinger et al., 2007; Haghiri et al., 2013; Nopoulos et al., 2001; Takahashi, Suzuki, Nakamura, et al., 2008; Takahashi, Suzuki, Zhou, et al., 2008; Trzesniak, Kempton, Busatto, de Oliveira, et al., 2011), temporal epilepsy (Trzesniak et al., 2016), or bipolar disorder (Landin-Romero et al., 2015; Takahashi et al., 2010). Overall, these studies have reported that the AI is less prevalent and smaller in individuals with the aforementioned pathologies. These results point out the relevance of the AI in proper emotional and control functioning. In other words, they show that AI anomalies, including its complete absence, are broadly correlated with a wide variety of psychological disorders.

Although there are some previous functional studies, the consequences for the brain structural organization of having or not having AI have not been described in the healthy population so far. Therefore, in the present research, an exploratory whole-brain voxel-based morphometry (VBM) analysis approach was used to investigate the possible differences in gray matter (GM) brain volume in a sample of 240 healthy individuals. Structural neuroimaging data from participants with complete present AI or complete absent AI were used to configure two experimental groups. We were interested in comparing the GM volume of the groups and determining which other brain regions were related to the two distinctive AI profiles. Predictably, we expected that participants with an absence of the AI would show reduced regional volume in the medial area of the thalamus where the AI is located. In addition, we hypothesized that, due to thalamo-cortical anatomical interactions and the AI's association with emotional and cognitive control processes, between-group differences would be located in cortical areas that usually manage these functions.

# Materials And Methods

## Participants

In the present study, participants were 240 right-handed healthy volunteers (125 females) with an age range between 18-46 years old (mean age = 21.76; SD = 3.42). They were recruited from the student population of the Universitat Jaume I through poster advertisements and word of mouth. None of them had a previous psychiatric or neurological diagnosis. Informed consent was obtained from each participant before participation, and they received monetary compensation for their time and effort. The research project was approved by the Ethical Committee of the Universitat Jaume I.

## MRI acquisition

Anatomical MRI data were acquired using a 1.5 T Siemens Avanto scanner (Erlangen, Germany). High-resolution T1-weighted gradient-echo pulse sequences (MPRAGE) were acquired, covering the whole brain of all the participants (TE = 3.8 ms, TR = 2200 ms, flip angle = 15°, matrix = 256 x 256 x 160, voxel size = 1 mm<sup>3</sup>). Participants were placed in a supine position in the MRI scanner, and their heads were immobilized with cushions to reduce involuntary motion. Furthermore, participants were asked to minimize head movement. All the scanner acquisitions were performed in parallel to the anterior commissure-posterior commissure plane (AC-PC).

## Image Preprocessing

The Computational Anatomy Toolbox (CAT12; v12.6 (r1450); [www.neuro.uni-jena.de/cat/](http://www.neuro.uni-jena.de/cat/)) for the Statistical Parametric Mapping (SPM12) package (v7487; Wellcome Department of Imaging Neuroscience, London, UK; [www.fil.ion.ucl.ac.uk/spm/](http://www.fil.ion.ucl.ac.uk/spm/)), run in the Matlab R2015b environment (v8.6; [www.mathworks.com](http://www.mathworks.com)), was used to conduct the VBM analysis. The preprocessing procedure implemented in CAT12 is an extension of the unified segmentation approach, which includes initial registration, bias correction, and segmentation in a unified model (Ashburner & Friston, 2005). The preprocessing steps were: 1) segmentation of the images into GM, white matter (WM), and cerebrospinal fluid (CSF); 2) registration to a standard template provided by the International Consortium of Brain Mapping (ICBM); 3) DARTEL normalization to the Montreal Neurological Institute (MNI) template; and 4) modulation by the “affine + nonlinear” components derived from spatial normalization. After these steps, the total intracranial volume (TIV) was estimated as the sum of the GM, WM, and CSF volumes to correct for different head sizes and volumes across participants. Prior to second-level analysis, a data quality check was carried out to assess the homogeneity of the GM tissue, and no outliers were identified. Finally, brain images were spatially smoothed using an 8-mm full width at half maximum Gaussian kernel.

## AI assessment

All cases were evaluated by two trained researchers who served as independent evaluators. We refer the reader to **Table 1** for a summary of the AI assessment results. The evaluators visually inspected participants' preprocessed MRI data using MRICron software to determine the presence or absence of the AI. The method consisted of identifying the coronal slices where the thalamus is visible and then counting the number of slices lacking the AI. If it was not possible to identify the AI on three or more slices, the participant's data were classified as having a complete absence of AI; the opposite case was fulfilled by participants with a complete presence of AI (Takahashi, Suzuki, Zhou, et al., 2008). Cases not classified as complete AI absence or presence were recorded as partial AI because this structure was only visible in slice 1 or slice 2. Few cases led to different classifications between evaluators, and all of them were resolved after the two evaluators reached a consensus after a new evaluation. This process was evaluated by using the Kappa index between the evaluators, which resulted in  $\kappa=0.937$  ( $p < 0.001$ ), confirming the quality of inter-rater variability. The assessment served to conduct VBM comparison analysis; therefore, two experimental groups were formed: 1) completely absent AI; 2) completely present AI. Only the data from these two experimental groups were used to compare their brain anatomical features depending on the AI.

## Demographic analysis

IBM SPSS Statistics (v25) software was used to determine whether there were any statistically significant differences in age or sex between the experimental groups by means of the Student t-test. In addition, with the aim of investigating sex and age differences, a two-sample t-test was used to perform within-group comparisons in the absent AI group or in the present AI group.

## Neuroimaging analysis

Second-level statistical analyses were performed using the SPM12 package to test whole-brain anatomical differences related to the presence or absence of the AI. Two-sample t-tests comparing the experimental groups were conducted. Specifically, to test our predictions, two statistical contrasts were used: 1) to determine brain regions with higher GM volume in the Present AI group (Present AI group > Absent AI group); 2) to find brain regions with higher GM volume in the Absent AI group (Absent AI group > Present AI group). The model included the variable group as covariate of interest and TIV as covariate of no interest, whereas the threshold masking in each contrast was set at 0.12. The statistical inference was applied by using threshold-free cluster enhancement (TFCE; Smith & Nichols, 2009), included in the CAT12 toolbox, establishing the critical threshold to control the family-wise error (FWE) at  $p < 0.05$  (5000 permutations). This method is based on a nonparametric approach, which provides some advantages

over parametric methods, such as better control for nonstationary smoothing and eliminating the need for a cluster-forming threshold (Li et al., 2017).

## Results

### AI assessment and demographic results

The evaluation of the 240 cases yielded the classification of participants into four groups (see Table 1). A total of 31 participants (18 male) had a complete absence of the AI (Absent AI group). Absence of the AI was significantly more common in males than in females ( $t_{30} = 15.76, p < 0.001$ ), and significant differences in age were also found in this group ( $t_{30} = 37.9, p < 0.001$ ). The second group was composed of 79 participants (29 male) who had a complete AI (Present AI group); in other words, they had no coronal slices where the GM band connecting the thalami could not be identified. Presence of the AI was significantly more common in females than in males ( $t_{78} = 29.92, p < 0.001$ ) and, as in the Absent AI group, significant differences in age were found ( $t_{78} = 70.03, p < 0.001$ ). Finally, some cases were classified as partial AI because it was possible to distinguish this structure in some but not all of the cortical slices. In the subsequent VBM analysis, the Absent AI group was compared with the Present AI group in order to make a clear distinction between presence and absence of the AI. The two-sample t-tests showed that there were significant differences in sex ( $F_{108} = 0.802, p = 0.042$ ), but no significant differences in age, between these groups ( $F_{108} = 0.48, p > 0.05$ ).

**Table 1:** Sample's demographic details and participants' classification into experimental groups.

Group	Total	Percentage	Sex		Age
			Female	Male	(Mean age)
<b>Absent AI*</b>	31	12.9%	13	18	22.32
<b>Present AI*</b>	79	32.9%	50	29	21.15
1 slice	75	31.3%	37	38	22.3
2 slices	55	22.9%	25	30	21.58

\*Groups entered in the VBM analysis.

### VBM analysis results

As expected, the two-sample t-test contrast testing differences in GM volume in the Present AI group compared to the Absent AI group (Present AI group > Absent group) revealed lower GM volume in the

medial area of the thalamus where the AI is located in participants with absence of the AI. In addition, participants with absence of the AI showed lower GM volume in the left inferior frontal gyrus, the left premotor cortex, and the right anterior temporal pole (see details in **Table 2** and **Figure 2**). No statistically significant differences were found in the opposite contrast (Absent AI group > Present AI group).

**Table 2:** Brain regions associated with lower GM volume in the absent AI group. Contrast: Present AI group > Absent AI group. The results were corrected for multiple comparisons using a threshold set at  $p < 0.05$  FWE via TFCE.

Brain Region	Hemisphere	Brodmann's Area	MNI coordinates	T-value	Cluster Size $k$	p-value FWE-corr
AI			0 -10 2	5.25	1503	0.001
Inferior frontal gyrus	Left	48/44	-52 12 4	4.87	436	0.027
Premotor	Left	6	-54 6 24	4.21	171	0.042
Anterior Temporal Pole	Right	36	22 10 -38	3.66	113	0.045

$p < 0.05$  FWE via TFCE.

On the other hand, motivated by the differences observed between the distributions of the sexes in both groups, we conducted further analyses in order to assess differences by sex and the presence or absence of the AI. Thus, we performed an interaction analysis by means of a  $2 \times 2$  ANCOVA (Sex  $\times$  AI Group). Results showed a significant positive interaction effect in the Anterior Cingulate Cortex (ACC; BA32) and left insula (BA48). All the details and results can be found in the **Supplementary Information**.

## Discussion

In the present study, structural neuroimaging data were used to investigate brain anatomical differences associated with the absence or presence of the AI, a small structure connecting the left and right thalamus. Little is known about the implications of lacking the AI in the healthy population. Using an exploratory approach, we confirmed our expectations by using VBM analysis. Whole-brain GM volume comparisons showed significant between-group differences in the brain area located between the thalami; the absent AI group had less GM volume where the AI is usually located. In addition, our findings also showed that these participants presented lower regional volume in the left premotor cortex, left inferior frontal gyrus, and right anterior temporal cortex.

In this study, 12.9% of the participants were found to lack the AI. This percentage is similar to the results reported in other studies with healthy populations (Ceyhan et al, 2008; Erbağcı et al, 2002; Haghiri et al, 2013). In addition, we also replicated the result showing that the AI is usually absent more in males than in females (Allen & Gorski, 1991; Borghei et al., 2020; de Souza Crippa et al., 2006; Malobabić et al., 1987; Nopoulos et al., 2001; Samra & Cooper, 1968). Interestingly, among participants with complete AI presence, the prevalence is higher in females than in males.

As mentioned above, to investigate the brain anatomical profile associated with absent AI, we used whole-brain VBM analysis to compare participants with completely present AI with participants with completely absent AI. Participants lacking the AI also have lower GM regional volume in the left premotor cortex, left inferior frontal gyrus, and right anterior temporal cortex. The differences in these cortical regions may be related to the proximity of the AI to medial thalamic nuclei because these nuclei are connected to these cortical areas. The dorsomedial thalamic nuclei project to the prefrontal cortex (Abril Alonso, 2001; Buchsbaum et al., 2006; Crossman & Neary, 2007; Eckert et al., 2012; Haber & Calzavara, 2009; Hendelman, 2006; Klein et al., 2010; Perea Bartolomé & Ladera Fernández, 2004). Additional connections to the orbitofrontal cortex (Haber & Calzavara, 2009; Klein et al., 2010), and to subcortical structures such as the caudate nucleus (Eckert et al. 2012), have been described. Meanwhile, the centromedian and parafascicular nuclei form a main part of the intralaminar nuclei and are close to the AI. These nuclei are connected to the primary motor cortex, cortical association areas, anterior insula/frontal operculum, and subcortical areas, such as striatal areas (the putamen and the pallidum), hippocampus, and amygdala (Haber & Calzavara, 2009; Eckert et al. 2012). The AI is spatially close to the midline, which in turn shows connectivity with striatal areas, the cingulate gyrus, the amygdala, and basal nuclei (Haber & Calzavara, 2009; Hendelman, 2006; Abril Alonso, 2001).

Literature relating cognitive function to thalamic nuclei is scarce; however, recent studies suggest that some thalamic regions - especially the dorsomedial portion - are involved in executive functions such as behavioral flexibility and attention shifting (see Halassa & Kastner, 2017). These reports are not surprising, given that the thalamus exerts control on cortical-subcortical processes through thalamocortical loops (Borghei et al., 2020; Pessoa, Medina, Hof, & Desfilis, 2019). Indeed, our results highlight the relationship between the AI and the left inferior frontal gyrus, in line with the connectivity profile of the medial thalamic nuclei, as both the intralaminar and dorsomedial nuclei have multiple connections with prefrontal areas (Abril Alonso, 2001; Buchsbaum et al., 2006; Crossman & Neary, 2007; Eckert et al., 2012; Haber & Calzavara, 2009; Hendelman, 2006; Klein et al., 2010; Perea Bartolomé & Ladera Fernández, 2004). The same connectivity scenario is found when studying the projections of other nuclei close to the AI, such as the centromedian and parafascicular, which have projections to primary motor cortex, premotor areas, and association areas of the frontal lobe (Haber & Calzavara,

2009). These connections would support our findings because these areas are found to have less GM volume in participants lacking the AI (i.e. left premotor cortex and left inferior frontal gyrus).

In addition to the premotor cortex and inferior frontal gyrus, our results indicate differences in the right anterior temporal cortex. Regarding the relationship between the AI and temporal areas, one study performed with mesial temporal lobe epilepsy patients linked absence of the AI to lower scores on verbal memory and executive function tests. Authors posited that AI absence has clinical significance and lies behind neurodevelopmental alterations in this disorder (Trzesniak et al., 2016). Consequently, we believe that a functional association may exist between the AI and some temporal lobe areas. Supporting our hypothesis, on the one hand, previous investigations on schizophrenia and different mood disorders have related the absence of the AI to psychiatric dysfunction (e.g. Ceyhan et al., 2008; Landin-Romero et al., 2015; Trzesniak, Kempton, Busatto, Oliveira, et al., 2011), indicating a possible relationship between the AI and a vast range of emotional (e.g. depression or anxiety; Buckley et al., 2009) and cognitive domains (e.g. attention, executive function, or working memory; Carter et al., 2008). On the other hand, research performed with healthy populations has also linked the size of the AI to attention differences (Damle et al., 2017) and lower inhibition in participants without the AI (Borghesi et al., 2020). Moreover, Borghesi and colleagues (2020) related the AI to loneliness, which is usually linked to the temporal anterior lobe, and to attention, which is associated with the premotor area and the inferior frontal cortex. Considering all this evidence, along with our results connecting the AI and the thalamus to brain areas linked to social behavior, affective, and cognitive control processes, may lead us to think that the AI plays an important role in these processes (i.e., Dixon, 2015; Erika-Florence, Leech, & Hampshire, 2014; McGuire & Botvinick, 2010; McTeague et al., 2017; Swick, Ashley, & Turken, 2011; Albein-Urios et al., 2013; Buhle et al., 2014; Muhlert & Lawrence, 2015; Olson, Plotzker, & Ezzyat, 2007). Supporting our claims, recent reviews highlight the relevance of the thalamus in these domains (Gao et al., 2019; Halassa & Kastner, 2017). The thalamus has been widely established as a “relay-station” between cortical and basal ganglia structures (the so-called “cortico-basal ganglia-thalamo-cortical loop”; Haber, 2014; Pessoa, 2017; Pessoa et al., 2019). Therefore, anatomical differences in thalamic structures would be related to individual differences, not only in motor and sensory processes - as classically defined -, but also in higher-order cognitive functions.

Some potential limitations must be considered before concluding. First, a 1.5T scanner was used to acquire the images and, therefore, may present a limited spatial resolution. In this regard, the AI structure was considered present when it could be clearly located - as a *gray matter bridge* - on three or more slices in both the coronal and axial views. Using this criterion to assess the presence of AI could be considered conservative, but it makes a clear distinction when classifying subjects. This approach has also been used in previous published works that used a 1.5T scanner and similar imaging parameters to ours (Ceyhan et al., 2008; de Souza Crippa et al., 2006; Haghiri et al., 2013; Takahashi et al., 2010; Takahashi,

Suzuki, Nakamura, et al., 2008; Takahashi, Suzuki, Zhou, et al., 2008; Trzesniak et al., 2016). Nevertheless, the results obtained from different MRI scanners (e.g., 1.5T, 3T, or more) should be interpreted cautiously. Second, the present investigation did not assess the size (length) of the AI, whereas most recent studies have reported this information. The use of a 1.5T scanner limited our AI assessment to determining the boundaries of the AI visually, and so a complete manual delineation was not possible. Lastly, only self-reported assessments were used to evaluate the participants' health status, which may lead to inaccuracies. Subsequently, the findings reported in this study should be considered preliminary, and further studies would be needed to confirm and extend our results.

To our knowledge, this is the first brain anatomy report that shows whole-brain GM volume differences in healthy individuals due to the presence or absence of the AI. Adults lacking the AI also have lower regional volume in the medial area of the thalamus, as well as in the left inferior frontal gyrus, the left premotor cortex, and the right anterior temporal pole. Because of the proximity of the AI to the medial thalamic nuclei, and taking into account the projections of these nuclei, the AI may be functionally related to emotional and cognitive control processes. Further neuroimaging studies are needed to directly investigate the involvement of the AI in higher-order cognitive functions.

## Declarations

**Funding:** Authors J. Adrián-Ventura, E. Villar-Rodriguez, L. Marin-Marin and N. Aguirre were supported by a pre-doctoral graduate program grant (National FPU). In addition, this work was supported by a post-doctoral graduate program grant to M-Á. Palomar-García and A. Miró-Padilla (Postdoc-UJI). V. Costumero was supported by grant PID2019-105077RJ-I00 from Ministerio de Ciencia, Innovación y Universidades. Author E. Bueichekú was funded by a postdoctoral grant from the "Generalitat Valenciana (2018 APOSTD)" and the "European Social Fund (Investing in your future)".

**Conflict of Interest:** The authors declare that they have no conflict of interest.

**Ethical approval:** All procedures performed in studies involving human participants were in accordance with the ethical standards of the institutional Review Board of the Universitat Jaume I and with the 1964 Helsinki declaration and its later amendments or comparable ethical standards.

**Informed consent:** Informed consent was obtained from all individual participants included in the study.

**Consent for publication:** All authors read and approved the final version of the manuscript for submission.

**Availability of data and material:** data is available on request.

**Code availability:** Not applicable.

**Authors' contributions:** Anna Miró-Padilla: Conceptualization, Methodology, Formal analysis, Investigation, Writing - Original Draft, Visualization; Jesús Adrián-Ventura: Formal analysis, Writing - Review & Editing; Víctor Costumero: Software; María-Ángeles Palomar-García: Investigation; Esteban Villar-Rodríguez: Data Curation; Lidón Marin-Marin: Investigation; Naiara Aguirre: Investigation; Elisenda Bueichekú: Conceptualization, Methodology, Writing - Review & Editing, Supervision.

## References

Abril Alonso, Á. del. (2001). *Fundamentos biológicos de la conducta*. Sanz y Torres.  
[http://catalog.uji.es/record=b1110608~S1\\*cat](http://catalog.uji.es/record=b1110608~S1*cat)

Albein-Urios, N., Martinez-Gonzalez, J. M., Lozano, Ó., Moreno-López, L., Soriano-Mas, C., & Verdejo-Garcia, A. (2013). Negative urgency, disinhibition and reduced temporal pole gray matter characterize the comorbidity of cocaine dependence and personality disorders. *Drug and Alcohol Dependence*, *132*(1–2), 231–237. <https://doi.org/10.1016/j.drugalcdep.2013.02.008>

Allen, L. S., & Gorski, R. A. (1991). Sexual dimorphism of the anterior commissure and massa intermedia of the human brain. *The Journal of Comparative Neurology*, *312*(1), 97–104.  
<https://doi.org/10.1002/cne.903120108>

Ashburner, J., & Friston, K. J. (2005). Unified segmentation. *NeuroImage*, *26*(3), 839–851.  
<https://doi.org/10.1016/j.neuroimage.2005.02.018>

Borghei, A., Cothran, T., Brahimaj, B., & Sani, S. (2020). Role of massa intermedia in human neurocognitive processing. *Brain Structure and Function*, *225*(3), 985–993. <https://doi.org/10.1007/s00429-020-02050-5>

Buchsbaum, M. S., Buchsbaum, B. R., Chokron, S., Tang, C., Wei, T.-C., & Byne, W. (2006). Thalamocortical circuits: fMRI assessment of the pulvinar and medial dorsal nucleus in normal volunteers. *Neuroscience Letters*, *404*(3), 282–287. <https://doi.org/10.1016/j.neulet.2006.05.063>

Buckley, P. F., Miller, B. J., Lehrer, D. S., & Castle, D. J. (2009). Psychiatric Comorbidities and Schizophrenia. *Schizophrenia Bulletin*, *35*(2), 383–402. <https://doi.org/10.1093/schbul/sbn135>

Buhle, J. T., Silvers, J. A., Wager, T. D., Lopez, R., Onyemekwu, C., Kober, H., Weber, J., & Ochsner, K. N. (2014). Cognitive Reappraisal of Emotion: A Meta-Analysis of Human Neuroimaging Studies. *Cerebral Cortex*, *24*(11), 2981–2990. <https://doi.org/10.1093/cercor/bht154>

Carter, C. S., Barch, D. M., Buchanan, R. W., Bullmore, E., Krystal, J. H., Cohen, J., Geyer, M., Green, M., Nuechterlein, K. H., Robbins, T., Silverstein, S., Smith, E. E., Strauss, M., Wykes, T., & Heinssen, R. (2008). Identifying Cognitive Mechanisms Targeted for Treatment Development in Schizophrenia: An Overview of the First Meeting of the Cognitive Neuroscience Treatment Research to Improve Cognition in Schizophrenia Initiative. *Biological Psychiatry*, *64*(1), 4–10.  
<https://doi.org/10.1016/j.biopsych.2008.03.020>

- Ceyhan, M., Adapnar, B., Aksaray, G., Ozdemir, F., & Colak, E. (2008). Absence and size of massa intermedia in patients with schizophrenia and bipolar disorder. *Acta Neuropsychiatrica*, *20*(4), 193–198. <https://doi.org/10.1111/j.1601-5215.2008.00296.x>
- Crossman, A. R., & Neary, D. (2007). Neuroanatomía: texto y atlas en color. In *Elsevier Masson: Vol. 3<sup>o</sup> edición* (3th editio). Elsevier Masson. [http://cataleg.uji.es/record=b1237700~S1\\*cat](http://cataleg.uji.es/record=b1237700~S1*cat)
- Damle, N. R., Ikuta, T., John, M., Peters, B. D., DeRosse, P., Malhotra, A. K., & Szeszko, P. R. (2017). Relationship among interthalamic adhesion size, thalamic anatomy and neuropsychological functions in healthy volunteers. *Brain Structure and Function*, *222*(5), 2183–2192. <https://doi.org/10.1007/s00429-016-1334-6>
- de Souza Crippa, J. A., Zuardi, A. W., Busatto, G. F., Sanches, R. F., Santos, A. C., Araújo, D., Amaro, E., Hallak, J. E. C., Ng, V., & McGuire, P. K. (2006). Cavum septum pellucidum and adhesio interthalamica in schizophrenia: an MRI study. *European Psychiatry: The Journal of the Association of European Psychiatrists*, *21*(5), 291–299. <https://doi.org/10.1016/j.eurpsy.2005.09.010>
- Dixon, M. L. (2015). Cognitive control, emotional value, and the lateral prefrontal cortex. *Frontiers in Psychology*, *6*. <https://doi.org/10.3389/fpsyg.2015.00758>
- Eckert, U., Metzger, C. D., Buchmann, J. E., Kaufmann, J., Osoba, A., Li, M., Safron, A., Liao, W., Steiner, J., Bogerts, B., & Walter, M. (2012). Preferential networks of the mediodorsal nucleus and centromedian-parafascicular complex of the thalamus—a DTI tractography study. *Human Brain Mapping*, *33*(11), 2627–2637. <https://doi.org/10.1002/hbm.21389>
- Erbağcı, H., Yıldırım, H., Herken, H., & Gümüşburun, E. (2002). A magnetic resonance imaging study of the adhesio interthalamica in schizophrenia. *Schizophrenia Research*, *55*(1–2), 89–92. [https://doi.org/10.1016/S0920-9964\(01\)00199-2](https://doi.org/10.1016/S0920-9964(01)00199-2)
- Erika-Florence, M., Leech, R., & Hampshire, A. (2014). A functional network perspective on response inhibition and attentional control. *Nature Communications*, *5*(1), 4073. <https://doi.org/10.1038/ncomms5073>
- Ettinger, U., Picchioni, M., Landau, S., Matsumoto, K., van Haren, N. E., Marshall, N., Hall, M.-H., Schulze, K., Touloupoulou, T., Davies, N., Ribchester, T., McGuire, P. K., & Murray, R. M. (2007). Magnetic resonance imaging of the thalamus and adhesio interthalamica in twins with schizophrenia. *Archives of General Psychiatry*, *64*(4), 401–409. <https://doi.org/10.1001/archpsyc.64.4.401>
- Gao, C., Weber, C. E., & Shinkareva, S. V. (2019). The brain basis of audiovisual affective processing: Evidence from a coordinate-based activation likelihood estimation meta-analysis. *Cortex*, *120*, 66–77. <https://doi.org/10.1016/j.cortex.2019.05.016>
- Gray, H. (1918). *Anatomy of the human body*. Lea & Febiger.

- Haber, S. N. (2014). The place of dopamine in the cortico-basal ganglia circuit. *Neuroscience*, *282*, 248–257. <https://doi.org/10.1016/j.neuroscience.2014.10.008>
- Haber, S. N., & Calzavara, R. (2009). The cortico-basal ganglia integrative network: the role of the thalamus. *Brain Research Bulletin*, *78*(2–3), 69–74. <https://doi.org/10.1016/j.brainresbull.2008.09.013>
- Haghir, H., Mokhber, N., Azarpazhooh, M. R., Haghghi, M. B., & Radmard, M. (2013). A magnetic resonance imaging study of adhesio interthalamica in clinical subtypes of schizophrenia. *Indian Journal of Psychiatry*, *55*(2), 135–139. <https://doi.org/10.4103/0019>
- Halassa, M. M., & Kastner, S. (2017). Thalamic functions in distributed cognitive control. *Nature Neuroscience*, *20*(12), 1669–1679. <https://doi.org/10.1038/s41593-017-0020-1>
- Hendelman, W. J. (2006). *Atlas of functional neuroanatomy*. CRC Press.  
[http://cataleg.uji.es/record=b1301407~S1\\*cat](http://cataleg.uji.es/record=b1301407~S1*cat)
- Klein, J. C., Rushworth, M. F. S., Behrens, T. E. J., Mackay, C. E., de Crespigny, A. J., D'Arceuil, H., & Johansen-Berg, H. (2010). Topography of connections between human prefrontal cortex and mediodorsal thalamus studied with diffusion tractography. *NeuroImage*, *51*(2), 555–564.  
<https://doi.org/10.1016/j.neuroimage.2010.02.062>
- Landin-Romero, R., Amann, B. L., Sarró, S., Guerrero-Pedraza, A., Vicens, V., Rodriguez-Cano, E., Vieta, E., Salvador, R., Pomarol-Clotet, E., & Radua, J. (2015). Midline Brain Abnormalities Across Psychotic and Mood Disorders. *Schizophrenia Bulletin*, sbv097. <https://doi.org/10.1093/schbul/sbv097>
- Li, H., Nickerson, L. D., Nichols, T. E., & Gao, J.-H. (2017). Comparison of a non-stationary voxelation-corrected cluster-size test with TFCE for group-Level MRI inference. *Human Brain Mapping*, *38*(3), 1269–1280. <https://doi.org/10.1002/hbm.23453>
- Malobabić, S., Puskas, L., & Blagotić, M. (1987). Size and position of the human adhaesio interthalamica. *Gegenbaurs Morphologisches Jahrbuch*, *133*(1), 175–180.  
<http://www.ncbi.nlm.nih.gov/pubmed/3569816>
- McGuire, J. T., & Botvinick, M. M. (2010). Prefrontal cortex, cognitive control, and the registration of decision costs. *Proceedings of the National Academy of Sciences*, *107*(17), 7922–7926.  
<https://doi.org/10.1073/pnas.0910662107>
- McTeague, L. M., Huemer, J., Carreon, D. M., Jiang, Y., Eickhoff, S. B., & Etkin, A. (2017). Identification of Common Neural Circuit Disruptions in Cognitive Control Across Psychiatric Disorders. *American Journal of Psychiatry*, *174*(7), 676–685. <https://doi.org/10.1176/appi.ajp.2017.16040400>
- Muhlert, N., & Lawrence, A. D. (2015). Brain structure correlates of emotion-based rash impulsivity. *NeuroImage*, *115*, 138–146. <https://doi.org/10.1016/j.neuroimage.2015.04.061>

- Nopoulos, P. C., Rideout, D., Crespo-Facorro, B., & Andreasen, N. C. (2001). Sex differences in the absence of massa intermedia in patients with schizophrenia versus healthy controls. *Schizophrenia Research*, *48*(2–3), 177–185. <http://www.ncbi.nlm.nih.gov/pubmed/11295371>
- Olson, I. R., Plotzker, A., & Ezzyat, Y. (2007). The Enigmatic temporal pole: a review of findings on social and emotional processing. *Brain*, *130*(7), 1718–1731. <https://doi.org/10.1093/brain/awm052>
- Perea Bartolomé, M. V., & Ladera Fernández, V. (2004). [Neurofunctional aspects of the thalamus]. *Revista de Neurologia*, *38*(7), 687–693. <http://www.ncbi.nlm.nih.gov/pubmed/15098193>
- Pessoa, L. (2017). A Network Model of the Emotional Brain. *Trends in Cognitive Sciences*, *21*(5), 357–371. <https://doi.org/10.1016/j.tics.2017.03.002>
- Pessoa, L., Medina, L., Hof, P. R., & Desfilis, E. (2019). Neural architecture of the vertebrate brain: implications for the interaction between emotion and cognition. *Neuroscience & Biobehavioral Reviews*, *107*, 296–312. <https://doi.org/10.1016/j.neubiorev.2019.09.021>
- Samra, K. A., & Cooper, I. S. (1968). Radiology of the Massa Intermedia. *Radiology*, *91*(6), 1124–1128. <https://doi.org/10.1148/91.6.1124>
- Smith, S., & Nichols, T. (2009). Threshold-free cluster enhancement: Addressing problems of smoothing, threshold dependence and localisation in cluster inference. *NeuroImage*, *44*(1), 83–98. <https://doi.org/10.1016/j.neuroimage.2008.03.061>
- Swick, D., Ashley, V., & Turken, U. (2011). Are the neural correlates of stopping and not going identical? Quantitative meta-analysis of two response inhibition tasks. *NeuroImage*, *56*(3), 1655–1665. <https://doi.org/10.1016/j.neuroimage.2011.02.070>
- Takahashi, T., Malhi, G. S., Wood, S. J., Yücel, M., Walterfang, M., Nakamura, K., Suzuki, M., & Pantelis, C. (2010). Midline brain abnormalities in established bipolar affective disorder. *Journal of Affective Disorders*, *122*(3), 301–305. <https://doi.org/10.1016/j.jad.2009.09.003>
- Takahashi, T., Suzuki, M., Nakamura, K., Tanino, R., Zhou, S.-Y., Hagino, H., Niu, L., Kawasaki, Y., Seto, H., & Kurachi, M. (2008). Association between absence of the adhesio interthalamica and amygdala volume in schizophrenia. *Psychiatry Research*, *162*(2), 101–111. <https://doi.org/10.1016/j.psychresns.2007.04.005>
- Takahashi, T., Suzuki, M., Zhou, S.-Y., Nakamura, K., Tanino, R., Kawasaki, Y., Seal, M. L., Seto, H., & Kurachi, M. (2008). Prevalence and length of the adhesio interthalamica in schizophrenia spectrum disorders. *Psychiatry Research*, *164*(1), 90–94. <https://doi.org/10.1016/j.psychresns.2008.03.001>
- Trzesniak, C., Kempton, M. J., Busatto, G. F., de Oliveira, I. R., Galvão-de Almeida, A., Kambeitz, J., Ferrari, M. C. F., Filho, A. S., Chagas, M. H. N., Zuardi, A. W., Hallak, J. E. C., McGuire, P. K., & Crippa, J. A. S. (2011). Adhesio interthalamica alterations in schizophrenia spectrum disorders: A systematic review and meta-

analysis. *Progress in Neuro-Psychopharmacology & Biological Psychiatry*, 35(4), 877–886.

<https://doi.org/10.1016/j.pnpbp.2010.12.024>

Trzesniak, C., Kempton, M. J., Busatto, G. F., Oliveira, I. R. de, Galvão-de Almeida, A., Kambeitz, J., Ferrari, M. C. F., Filho, A. S., Chagas, M. H. N., Zuardi, A. W., Hallak, J. E. C., McGuire, P. K., & Crippa, J. A. S. (2011). Adhesio interthalamica alterations in schizophrenia spectrum disorders: A systematic review and meta-analysis. In *Progress in Neuro-Psychopharmacology and Biological Psychiatry* (Vol. 35, Issue 4, pp. 877–886). <https://doi.org/10.1016/j.pnpbp.2010.12.024>

Trzesniak, C., Linares, I. M., Coimbra, É. R., Júnior, A. V., Velasco, T. R., Santos, A. C., Hallak, J. E., Sakamoto, A. C., Busatto, G. F., & Crippa, J. A. (2016). Adhesio interthalamica and cavum septum pellucidum in mesial temporal lobe epilepsy. *Brain Imaging and Behavior*, 10(3), 849–856. <https://doi.org/10.1007/s11682-015-9461-x>

White, S. F., Brislin, S., Sinclair, S., Fowler, K. a, Pope, K., & Blair, R. J. R. (2013). The relationship between large cavum septum pellucidum and antisocial behavior, callous-unemotional traits and psychopathy in adolescents. *Journal of Child Psychology and Psychiatry, and Allied Disciplines*, 54(5), 575–581. <https://doi.org/10.1111/j.1469-7610.2012.02603.x>

## Figures

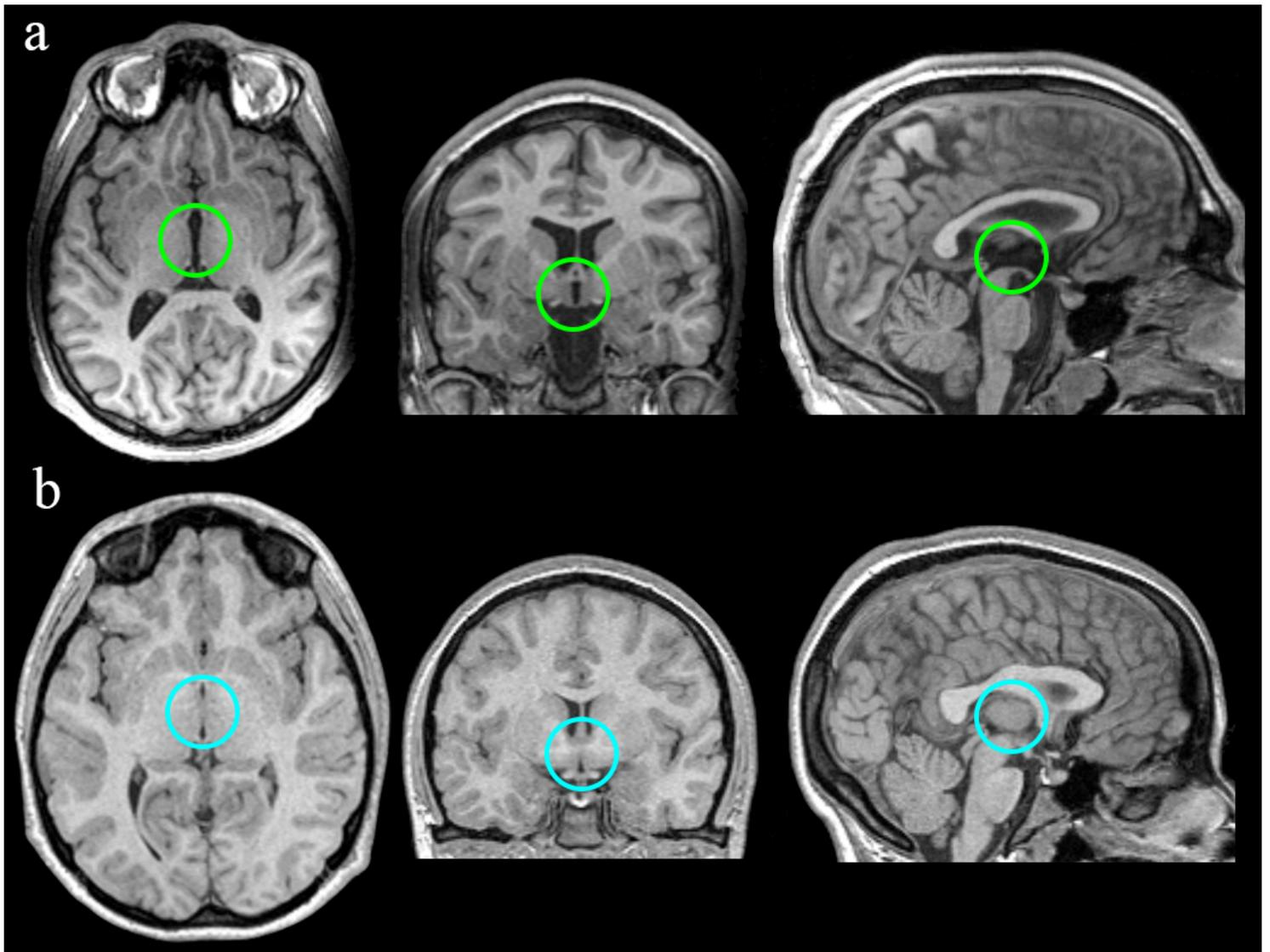

Figure 1

Examples of sagittal (right), coronal (middle), and axial (left) T1-weighted MRI images showing a brain without (a; green circle) and with (b; blue circle) the adhesio interthalamica (AI)

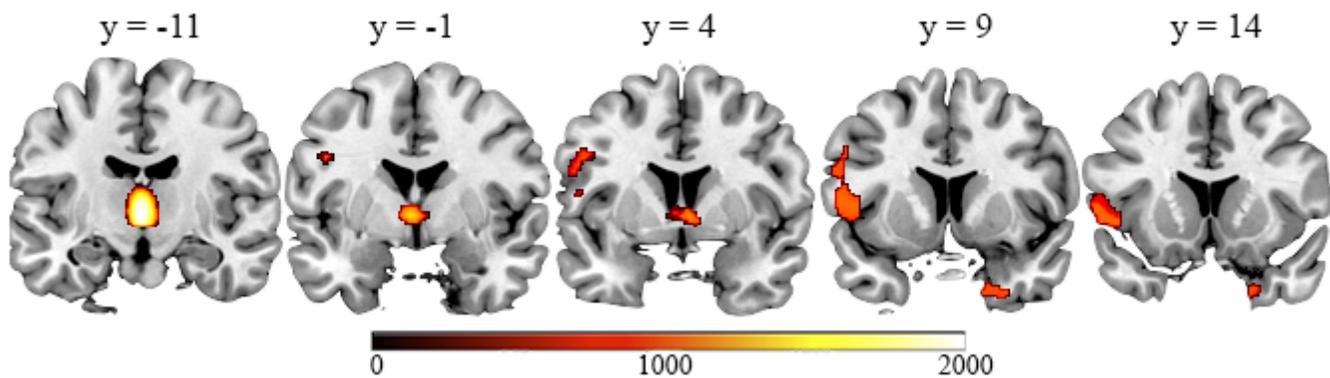

Figure 2

Brain areas with lower GM volume in the Absent AI group. Contrast: Present AI group > Absent AI group. Results were corrected for multiple comparisons using a threshold set at  $p < 0.05$  FWE via TFCE. Color bar represents TFCE-values

## Supplementary Files

This is a list of supplementary files associated with this preprint. Click to download.

- [SupplementarymaterialMiroPadillaetal..pdf](#)