

Diagnostic Value of Pituitary Volume in Girls with Precocious Puberty

Su Wu

Children's hospital of Nanjing Medical University

Yan Yang

Children's hospital of Nanjing Medical University

Yujiao Wang

Children's hospital of Nanjing Medical University

Qianqi Liu

Children's hospital of Nanjing Medical University

Zi-yang Zhu (✉ zhu_zyang@163.com)

Nanjing Children's Hospital

Wei Gu

Children's hospital of Nanjing Medical University

Research article

Keywords: Diagnosis; Precocious puberty; Puberty; Pituitary; MRI; Pituitary volume

Posted Date: August 31st, 2019

DOI: <https://doi.org/10.21203/rs.2.13805/v1>

License:     This work is licensed under a Creative Commons Attribution 4.0 International License.

[Read Full License](#)

Version of Record: A version of this preprint was published on September 5th, 2020. See the published version at <https://doi.org/10.1186/s12887-020-02283-7>.

Abstract

Background: To investigate the diagnostic significance of pituitary magnetic resonance imaging (MRI) in girls with precocious puberty (PP). **Methods:** A total of 288 young female patients who presented to the Clinic of Pediatric Endocrinology for evaluation of PP from January 2015 to December 2017 were enrolled. All the subjects contained 90 girls diagnosed with premature thelarche (PT), 133 girls determined as idiopathic central precocious puberty (ICPP), 35 early pubertal girls, and 30 normal girls. All patients received pituitary MRI. **Results:** The largest pituitary volume (PV) and pituitary height were shown in the ICPP and pubertal groups, followed by the PT group. The receiver operating characteristic (ROC) curve analysis showed that PV might be a predictive marker for ICPP, with a sensitivity of 54.10% and a specificity of 72.20% at the cutoff value of 196.01 mm³. By univariate analysis, PV was significantly and positively associated with peak LH, LH/FSH, age, bone age, and BMI (all $P < 0.05$). However, bone age and peak LH were the only significant predictors of PV by the stepwise multivariate regression analysis (Model: $PV = 9.431 * \text{bone age} + 1.230 * \text{peak LH} + 92.625$ [$P = 0.000$, $R^2 = 0.159$]). **Conclusions:** The PV in the ICPP group was significantly higher than that in the PT and control groups, but there was no reliable cutoff value to distinguish ICPP from PT. Pituitary MRI should be combined with clinical and laboratory tests to maximize the diagnostic value of PV for PP.

Background

Precocious puberty (PP) is defined as the development of the secondary sexual characteristics before the age of 9 years for boys and 8 years for girls[1, 2]. The prevalence of PP is approximately ten times higher in girls than that in boys, with the estimated register-based population prevalence of below 0.05% in boys and approximately 0.2% in girls[3].

Central precocious puberty (CPP) or gonadotropin-dependent precocious puberty results from early activation of the hypothalamic-pituitary-gonadal axis (HPGA). Mutations in the kisspeptin system, including makorin RING finger protein 3 (MKRN3) and delta-like1homologue (DLK1), have been identified in sporadic and familial cases of CPP. CPP may be either idiopathic or associated with abnormalities of central nervous system (CNS), such as hamartomas and tumors. In girls, the prevalence of idiopathic central precocious puberty (ICPP) is from 80% to 90%. In contrast, incomplete precocious puberty (IPP) develops when a secondary sexual characteristic generates, including the development of breasts and pubic hair without any changes in the HPGA. Representative types of IPP include isolated premature thelarche (PT), wherein the breasts develop, and premature adrenarche, wherein pubic and armpit hairs appear or acne develops[4, 5]. CPP eventually affects the physical growth of the child with a number of adverse effects, such as the increased occurrence of secondary diseases accompanying with polycystic cystic ovary syndrome, obesity, and metabolic syndrome[6, 7]. Therefore, it is of importance to distinguish CPP from common variants of PP.

The gold standard for verifying HPG activity is the response of gonadotropin to a GnRH stimulation. To date, GnRH stimulation test is still the pivotal guarantee of PP diagnosis[6, 8]. Although this test is highly

specific, it has many disadvantages, such as low sensitivity, high cost, invasive operation, risk of local reaction, and unavailability of GnRH in some centers[9, 10]. Therefore, the exploration of non-invasive diagnostic methods for CPP become urgent.

Magnetic resonance imaging (MRI) is the currently preferred technique to image the pituitary gland, and is also performed in many tertiary care centers to rule out brain abnormalities for girls diagnosed with CPP[11-13]. Since pituitary gland enlarges at puberty, it tends to be slightly larger in height for girls (10 mm) than that for boys (8 mm). Previous studies have shown that the height of the pituitary gland in the CPP group is higher than that in the normal group[14, 15]. The pituitary volume (PV) was also found to be increased with age and associated with hormonal levels[16]. However, this finding may be a little compromise since the incidence of these cases was rare. Besides, the relationship between PV and hormones, and the role of pituitary volume in the diagnosis of PP are still elusive.

Therefore, in this study, we aimed to evaluate the pituitary gland by MRI in PP children compared with age-matched control subjects. Meanwhile, we also investigated the impacts of MRI-derived variables on the diagnosis of PP.

Methods

Subjects

For this study, we got the institutional review and approval of the research protocol. Moreover, all the subjects including families also understood and acknowledged the risks involved in a medical or surgical treatment[6].

The subjects of this study were 288 young female patients who presented to the Clinic of Pediatric Endocrinology of children's hospital of Nanjing medical university for evaluation of precocious puberty (PP) from January 2015 to December 2017. The patients associated endocrine disorders, previous hormonal therapies, malformations, neurofibromatosis, or congenital adrenal hyperplasia were not included in this study. Finally, among the enrolled 288 girls, 133 girls (mean age 6.99 years, range 2.0-8.5) were diagnosed with idiopathic central precocious puberty (ICPP), 90 girls (mean age 6.88 years, range 2.5-8.5) were determined to have premature thelarche (PT), whereas 35 girls were classified as having early pubertal in the clinical practice. All the subjects underwent brain magnetic resonance imaging (MRI) with a detailed examination of the pituitary gland at diagnosis[6]. The control group included 30 age-matched girls (mean age 6.90 years, range 5.0-8.0) who underwent MRI for examination of headaches or seizures instead of breast development.

The patient's age, height, weight, growth velocity, bone age, and laboratory testing results were collected. Body Mass Index (BMI) was calculated by dividing weight in kilograms by height in meters squared.

Gonadotropin-releasing hormone (GnRH) stimulation test is still a pivotal guarantee of PP diagnosis. Patients with a peak luteinizing hormone (LH) value of ≥ 5 IU/L in the GnRH stimulation test were

classified as having central precocious puberty (CPP), whereas those with a peak LH of ≥ 5 IU/L were classified as having exaggerated thelarche (ET). Notably, the GnRH stimulation test was not performed in the control group.

MRI

MRI was performed using a 1.5-T MRI (1.5T MAGNETOM Symphony, Siemens Healthcare, Erlangen, Germany). The pituitary volume (PV) of pituitary was calculated by measuring the length (L), height (H), and width (W) in millimeters of the pituitary. Length and height were determined on the midline sagittal thin section from posterior wall to anterior wall. The width was measured on the thin coronal section from anterior to the entrance of the pituitary stalk. Volumes were determined using the ellipsoid formula $L*H*W/2$. Pituitary shape was visually assessed using the Elster's grade[17], based on the contour of the gland's superior surface in the mid-sagittal projection (grade 1 = marked concavity, grade 2 = mild concavity, grade 3 = flat, grade 4 = mild convexity, grade 5 = marked convexity). In this study, we classified the pituitary shape into 3 grades, concave (grade 1 and grade 2), flat, and convex (grade 4 and grade 5).

GnRH stimulation testing

Regarding the GnRH stimulation test, LH and follicle-stimulating hormone (FSH) levels were determined at 0, 30, 60, and 90 minutes after the intravenous injection of 100 ug of compound LH-releasing hormone.

Statistical analyses

Statistical analysis was performed using the SPSS, version 19.0, software (SPSS Inc., Chicago). The data were shown as the mean \pm standard deviation (SD). Differences among the different groups were analyzed by one-way analysis of variance (ANOVA), followed by LSD test. Statistical significance was determined as $P < 0.05$.

For evaluation of the diagnostic value of the PV, receiver operating characteristic (ROC) curve analysis was performed, in which ICPP and PT groups were the dependent variables, whereas the pituitary height, length, width, and volume were the independent variables. The optimal cutoff values were evaluated by using the Youden index (J)[18], which is defined as $J = \text{maximum (sensitivity + specificity - 1)}$.

Univariate analysis was performed using Pearson correlation coefficient for continuous variables. Stepwise multivariate regression analysis was performed using peak LH, peak FSH, LH/FSH, age, bone age, and BMI as independent variables and PV as the dependent variable.

Results

Comparison of the clinical characteristics between PT, ICPP, and pubertal groups

As shown in Table 1, BMI was not significantly different between the PT, ICPP, and pubertal groups ($P = 0.782$). Compared with the pubertal group, the peak LH, peak FSH, the ratio of peak LH to peak FSH (LH/FSH), bone age, height, and weight were significantly lower in the PT group (all $P < 0.05$); the peak LH, bone age, and height were also significantly lower while the advancement of bone age over chronological age (Δ age) was significantly higher in the ICPP group (all $P < 0.05$).

Furthermore, the peak LH, peak FSH, LH/FSH, bone age, and Δ age were significantly higher in the ICPP group when comparing to the PT group (all $P < 0.05$).

Comparison of pituitary MRI results between control, PT, ICPP, and pubertal groups

The MRI results showed that the pituitary length, height, and PV of the ICPP group were significantly higher than those of the PT group (all $P < 0.05$), but they were not significantly different between the PT group and control group. However, the pituitary width in the PT group was dramatically higher than that in the control group ($P < 0.05$). Analysis of the pituitary shape demonstrated that the proportion of convexity was increased gradually in the four groups, 6.7% for control group, 12.2% for PT, 18.8% for ICPP and 28.6% for pubertal group (Table 2).

Analysis of receiver operating characteristic (ROC) curve

The area under the curve with 95% confidence interval (CI) for each MRI parameter was 0.599 (0.524-0.674) for pituitary length, 0.606 (0.532-0.680) for pituitary height, 0.541 (0.464-0.619) for pituitary width, and 0.639 (0.566-0.713) for PV. Moreover, the pituitary length showed a sensitivity of 61.70% and a specificity of 55.60% at the cutoff value of 5.445 mm. A sensitivity of 45.90% and a specificity of 75.60% at the cutoff value of 5.725 mm was observed in the pituitary height. A sensitivity of 95.50% and a specificity of 11.10% at a cutoff value of 10.25 mm was found in the pituitary width. The PV might be a predictive marker for ICPP, with a sensitivity of 54.10% and a specificity of 72.20% at the cutoff value of 196.01 mm³ (Table 3, Fig 1).

Correlation between PV and clinical and laboratory findings

According to univariate analysis, we found that PV was significantly and positively associated with peak LH, LH/FSH, age, bone age, and BMI ($P = 0.000$, $P = 0.000$, $P = 0.001$, $P = 0.000$, and $P = 0.001$, respectively) (Table 4, Fig 2). After stepwise multivariate regression analysis, the bone age and peak LH

were the only significant predictors for PV with the model: $PV = 9.431 * \text{bone age} + 1.230 * \text{peak LH} + 92.625$ ($P = 0.000$, $R^2 = 0.159$).

Discussion

In this study, we found that the peak LH, peak FSH, LH/FSH, bone age, and Δ age were significantly higher in the ICPP group when comparing to the PT group. The pituitary length, height, and PV of the ICPP group were also significantly higher than those of the PT group, as demonstrated by the MRI. The PV might be a predictive marker for ICPP, with a sensitivity of 54.10% and a specificity of 72.20% at the cutoff value of 196.01 mm³. According to univariate analysis, PV was significantly and positively associated with peak LH, LH/FSH, age, bone age, and BMI. However, after stepwise multivariate regression analysis, the bone age and peak LH were the only significant predictors for PV. Taken together, pituitary MRI should be combined with clinical and laboratory tests to maximize the diagnostic value of PV for PP.

It is difficult to distinguish ICPP and PT in the clinical diagnosis, but their differences in prognosis are extremely obvious. PT does not require treatment while ICPP has lasting adverse effects, such as short adult stature, and needs to be treated with long-acting luteinizing hormone releasing hormone (LHRH) agonists[9, 11, 19]. Therefore, it is of great significance to separate the two types of PP.

Due to the disadvantages of the GnRH stimulation test, MRI has become an alternative method to evaluate the pituitary gland, and to be performed in many tertiary care centers to exclude brain abnormalities in girls diagnosed with CPP. In this study, to examine the effectiveness of MRI, we compared the MRI results among the PT, ICPP, pubertal, and control groups. The results showed significant differences in the PV and pituitary height. Patients in the ICPP and pubertal groups had the largest PV and pituitary height, followed by patients with PT. In contrast, the control group had the smallest PV and pituitary height. Moreover, patients with larger pituitary glands had higher levels of LH and FSH.

CPP is accompanied by significant changes in the shape and size of the pituitary gland; patients with ICPP have higher pituitary grade, height, and Sagittal cross-sectional area compared to age-matched normal subjects[14, 15, 20]. Besides, it has been showed that the PV of CPP children were higher, and the upper pituitary surface in CPP patients appeared convex in a higher proportion[20]. However, no significant difference in the pituitary length, width, and volume was observed between the control, PT, and ICPP groups. In our study, the results demonstrated that PV and pituitary height in ICPP group were higher than those in control group. In addition, we first reported that PV and pituitary height of ICPP group were higher than those of PT group, and similar to those of pubertal group. The ratio of convexity in the pituitary gland increased in the ICPP group when comparing to the control and PT groups, even though the difference was not obvious.

The stepwise multivariate regression analysis in this study built a model ($R^2 = 0.159$) that explained only 15.9% of the variability in PV, even though PV showed a meaningful difference between the four

groups. This phenomenon might be resulted from the following reasons. First, the lack of variables for generating a proper regression model, since many factors such as age, nutrition, race, sex, and pubertal stage would influence PV[21-23]. Second, cells secreting gonadotrophs (LH and FSH) account for only 10% of the anterior pituitary cells, and are distributed diffusely throughout the anterior lobe without much effects on PV. Finally, previous study showed that pituitary hypertrophy arose from the stimulation of growth-hormone-producing cells (somatotrophs) in the pituitary gland. The pituitary enlargement in puberty was also possibly correlated with the serum levels of somatomedin C[14].

Besides, our data indicate that a larger PV is correlated with a higher peak LH value, but not peak FSH value. It has been showed that a larger PV is associated with a higher FSH production but is independent of pubertal development in normal subjects[16]. However, in this study, the positive association between LH and PV is linked to the pubertal development. Previous study has demonstrated that the gradually elevated FSH had been already ongoing for several years prior to the onset of puberty[24]. We therefore propose that increased LH levels are associated with a larger pituitary gland during early puberty, whereas the association between peak FSH and PV is not obvious in the early adolescence.

We also conducted the univariate logistic regression analysis with each MRI parameter as an independent variable to evaluate the diagnostic value of pituitary MRI in CPP girls. The PV might be a predictive marker for ICPP, with a sensitivity of 54.10% and a specificity of 72.20% at the cutoff value of 196.01 mm³. However, these results did show a reliable predictor. In general, the cutoff values obtained by ROC curves showed low sensitivity and specificity, even for the most potential predictor, PV.

This study had several limitations. First, even though this was a retrospective study, the research goal was not accurately set at the stage of data collection. Second, we did not collect basal LH, basal FSH, E2, and Tanner stage. Third, only one experienced radiologist performed all imaging studies. Finally, although the sample size of this study was larger than that of previous study, the sample size was still relatively small considering the incidence of precocious puberty.

In conclusion, the PV in the ICPP group was significantly higher compared with the PT and control groups, but there was no reliable cutoff value to distinguish ICPP from PT. Pituitary MRI should be combined with clinical and laboratory tests to maximize the diagnostic value of PV for PP.

Conclusions

The PV in the ICPP group was significantly higher than that in the PT and control groups, but there was no reliable cutoff value to distinguish ICPP from PT.

Abbreviations

magnetic resonance imaging (MRI)

precocious puberty (PP)

premature thelarche (PT)

idiopathic central precocious puberty (ICPP)

pituitary volume (PV)

receiver operating characteristic (ROC)

Central precocious puberty (CPP)

hypothalamic-pituitary-gonadal axis (HPGA)

makorin RING finger protein 3 (MKRN3)

delta-like1homologue (DLK1)

central nervous system (CNS)

idiopathic central precocious puberty (ICPP)

incomplete precocious puberty (IPP)

Gonadotropin-releasing hormone (GnRH)

luteinizing hormone (LH)

exaggerated thelarche (ET)

follicle-stimulating hormone (FSH)

standard deviation (SD)

analysis of variance (ANOVA)

confidence interval (CI)

Declarations

Ethics approval and consent to participate

The present study was approved by Children's Hospital of Nanjing Medical University, Nanjing, China.

All procedures performed in this study were in accordance with the ethical standards of the institutional and/or national research committee and with the 1964 Helsinki declaration and its later amendments or comparable ethical standards. All parents, guardians or next of kin provided written informed consent for

the minors to participate in this study.

Consent to publish

Written informed consent was obtained from all participants.

Availability of data and materials

The analyzed data sets generated during the study are available from the corresponding author on reasonable request.

Competing interests

There are no potential conflicts with any person or organization regarding this study.

Funding

Department research fund assigned by The Chinese University of Hong Kong

Authors' Contributions

SW and YY designed the study, collected the data, and drafted the manuscript. YJW analyzed the data and helped to collect the data. QQL helped to collect the data and analyze the data. ZYZ and WG conceived of the study and helped to draft the manuscript. All authors read and approved the final manuscript.

Acknowledgements

Not applicable

References

1. Partsch, C.J., S. Heger, and W.G. Sippell, *Management and outcome of central precocious puberty*. Clin Endocrinol (Oxf), 2002. **56**(2): p. 129-48.
2. Brito, V.N., et al., *Update on the etiology, diagnosis and therapeutic management of sexual precocity*. Arq Bras Endocrinol Metabol, 2008. **52**(1): p. 18-31.
3. Teilmann, G., et al., *Prevalence and incidence of precocious pubertal development in Denmark: an epidemiologic study based on national registries*. Pediatrics, 2005. **116**(6): p. 1323-8.
4. Garibaldi, L.R., T. Aceto, and C. Weber, *The pattern of gonadotropin and estradiol secretion in exaggerated thelarche*. European Journal of Endocrinology, 1993. **128**(4): p. 345-350.
5. Schwarz, H.P., H. Tschaeppler, and K. Zuppinger, *Case report: unsustained central sexual precocity in four girls*. The American journal of the medical sciences, 1990. **299**(4): p. 260-264.
6. Lee, S.H., et al., *The diagnostic value of pelvic ultrasound in girls with central precocious puberty*. Chonnam medical journal, 2016. **52**(1): p. 70-74.
7. Willemsen, R., et al., *Pros and cons of GnRHa treatment for early puberty in girls*. Nat Rev Endocrinol, 2014. **10**(6): p. 352-63.

8. Stanhope, R. and C.C. Brook, *Thelarche variant: a new syndrome of precocious sexual maturation?* European Journal of Endocrinology, 1990. **123**(5): p. 481-486.
9. PESCOVITZ, O.H., et al., *Premature thelarche and central precocious puberty: the relationship between clinical presentation and the gonadotropin response to luteinizing hormone-releasing hormone.* The Journal of Clinical Endocrinology & Metabolism, 1988. **67**(3): p. 474-479.
10. Pescovitz, O., et al., *Premature thelarche and central precocious puberty: the relationship between clinical presentation and the gonadotropin response to luteinizing hormone-releasing hormone.* J. Clin. Endocrinol. Metab., 1988. **67**(3): p. 474-9.
11. Cisternino, M., et al., *Etiology and age incidence of precocious puberty in girls: a multicentric study.* J. Pediatr. Endocrinol. Metab., 2000. **13 Suppl 1**: p. 695-701.
12. Cacciari, E., et al., *How many cases of true precocious puberty in girls are idiopathic?* J. Pediatr., 1983. **102**(3): p. 357-60.
13. Kornreich, L., et al., *Central precocious puberty: evaluation by neuroimaging.* Pediatr Radiol, 1995. **25**(1): p. 7-11.
14. Sharafuddin, M.J., et al., *MR imaging diagnosis of central precocious puberty: importance of changes in the shape and size of the pituitary gland.* AJR Am J Roentgenol, 1994. **162**(5): p. 1167-73.
15. Robben, S.G., et al., *Idiopathic isosexual central precocious puberty: magnetic resonance findings in 30 patients.* Br J Radiol, 1995. **68**(805): p. 34-8.
16. Peper, J.S., et al., *HPG-axis hormones during puberty: a study on the association with hypothalamic and pituitary volumes.* Psychoneuroendocrinology, 2010. **35**(1): p. 133-40.
17. Elster, A.D., et al., *Pituitary gland: MR imaging of physiologic hypertrophy in adolescence.* Radiology, 1990. **174**(3 Pt 1): p. 681-5.
18. Youden, W.J., *Index for rating diagnostic tests.* Cancer, 1950. **3**(1): p. 32-5.
19. Cacciari, E., et al., *How many cases of true precocious puberty in girls are idiopathic?* The Journal of pediatrics, 1983. **102**(3): p. 357-360.
20. Kao, S.C., et al., *MR imaging of the pituitary gland in central precocious puberty.* Pediatr Radiol, 1992. **22**(7): p. 481-4.
21. Tsunoda, A., O. Okuda, and K. Sato, *MR height of the pituitary gland as a function of age and sex: especially physiological hypertrophy in adolescence and in climacterium.* AJNR Am J Neuroradiol, 1997. **18**(3): p. 551-4.
22. Denk, C.C., et al., *Height of normal pituitary gland on MRI: differences between age groups and sexes.* Okajimas Folia Anat Jpn, 1999. **76**(2-3): p. 81-7.
23. Takano, K., et al., *Normal development of the pituitary gland: assessment with three-dimensional MR volumetry.* AJNR Am J Neuroradiol, 1999. **20**(2): p. 312-5.
24. Raivio, T. and L. Dunkel, *Inhibins in childhood and puberty.* Best Pract Res Clin Endocrinol Metab, 2002. **16**(1): p. 43-52.

Tables

Table 1. Characteristics of clinical and laboratory data of the patients

	PT	ICPP	Pubertal	<i>P</i>
Number	90	133	35	
Peak LH	3.09±1.27 ^{^^^}	16.27±11.98 ^{***}	20.22±15.35 [#]	0.000
Peak FSH	11.75±4.85 [^]	17.21±8.50 ^{***}	14.59±6.73	0.000
LH/FSH	0.28±0.14 ^{^^^}	1.05±0.77 ^{***}	1.38±0.98	0.000
Bone age (yr)	8.09±1.91 ^{^^^}	8.82±1.74 ^{**}	10.08±1.30 ^{###}	0.000
Δage (yr)	1.25±1.26	1.83±1.31 ^{**}	1.20±1.28 [#]	0.001
BMI (kg/m ²)	16.66±2.03	16.49±2.22	16.72±1.83	0.782
Height (cm)	126.95±9.35 [^]	129.40±9.70	133.56±5.43 [#]	0.001
Weight (cm)	27.12±5.75 [^]	27.86±6.10	29.97±5.88	0.051

Data are expressed as the mean ± SD

PT: Premature thelarche, ICPP: Idiopathic Central Precocious Puberty, Δage: Bone age-Chronological age

Comparison between ICPP and PT, * $P < 0.05$, ** $P < 0.01$, *** $P < 0.001$.

Comparison between ICPP and pubertal group, # $P < 0.05$, ## $P < 0.01$, ### $P < 0.001$.

Comparison between PT and pubertal group, ^ $P < 0.05$, ^^ $P < 0.01$, ^^^ $P < 0.001$.

Table 2. MRI measurements of the study subjects

	Control	PT	ICPP	pubertal	<i>P</i>
Number	30	90	133	35	
Age (yr)	6.90±0.96	6.83±1.36 ^{^^^}	6.99±1.33 ^{###}	8.86±0.37	0.000
Length (mm)	5.12±1.14 ^{&&}	5.43±0.89	5.79±0.94 ^{**}	5.69±0.92	0.001
Width (mm)	11.53±1.35 ^{\$&&}	12.22±1.51	12.49±1.52	12.35±1.44	0.016
Height (mm)	5.04±0.77 ^{&}	5.09±1.12 [^]	5.53±1.34 [*]	5.65±1.24	0.014
PV (mm ³)	148.72±44.28 ^{&&&}	170.94±60.13 [^]	200.17±67.33 ^{**}	200.56±75.40	0.000
Grade					
concave	2	16	27	7	
flat	26	63	81	18	
convex	2	11	25	10	
Convex%	6.7%	12.2%	18.8%	28.6%	0.059

Data are expressed as the mean ± SD

Comparison between control group and PT, \$ $P < 0.05$, \$\$ $P < 0.01$, \$\$\$ $P < 0.001$.

Comparison between control group and ICPP, & $P < 0.05$, && $P < 0.01$, &&& $P < 0.001$.

Comparison between ICPP and PT, * $P < 0.05$, ** $P < 0.01$, *** $P < 0.001$.

Comparison between ICPP and pubertal group, # $P < 0.05$, ## $P < 0.01$, ### $P < 0.001$.

Comparison between PT and pubertal group, ^ $P < 0.05$, ^^ $P < 0.01$, ^^^ $P < 0.001$.

Table 3. Sensitivity, specificity, and Youden index J for several criterion values of PV

Criterion	Sensitivity(%)	Specificity(%)	Youden index J
188.37	57.90	66.70	0.246
196.01	54.10	72.20	0.263
205.70	44.40	80.00	0.244

Table 4. Univariate analysis of the associations with PV

	<i>r</i>	<i>P</i>
Peak LH	0.321	0.000
Peak FSH	0.110	0.078
LH/FSH	0.302	0.000
Age	0.201	0.001
Bone age	0.338	0.000
BMI	0.197	0.001

LH: luteinizing hormone.

FSH: follicle-stimulating hormone.

Figures

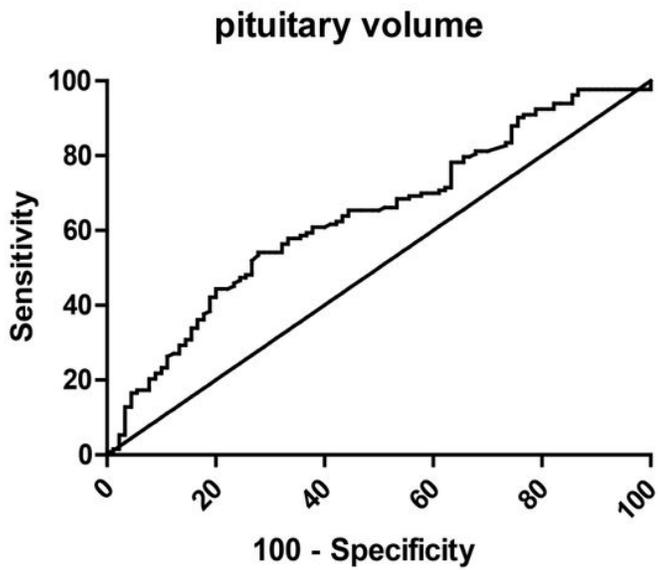

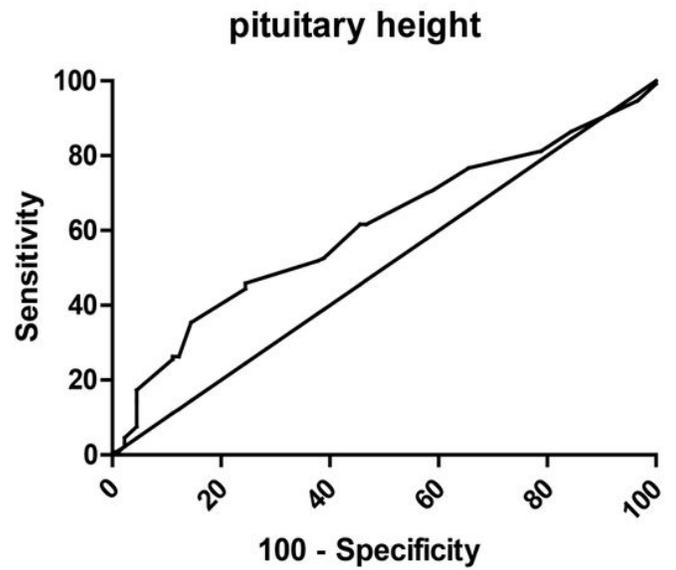

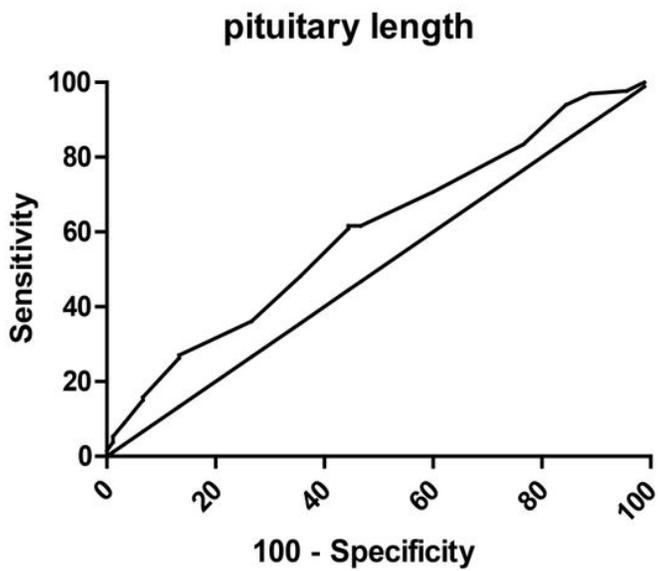

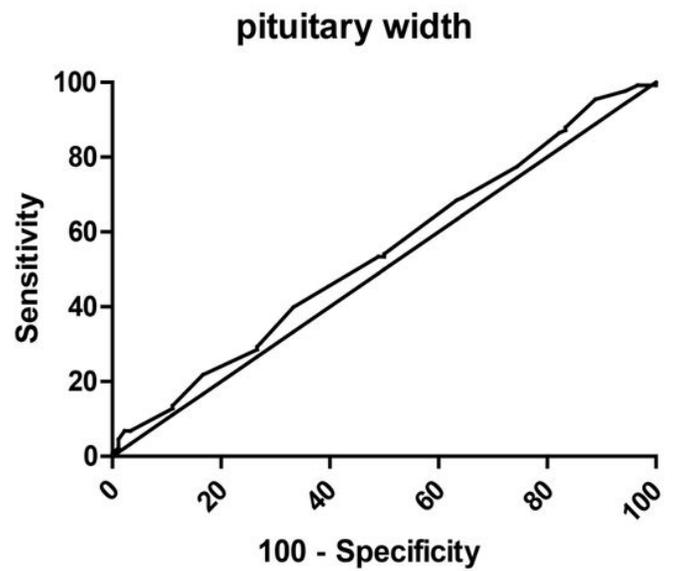

Figure 1

Receiver operator characteristic (ROC) curves of pituitary MRI measurements (pituitary volume, height, length, and width) for the diagnosis of central precocious puberty (CPP).

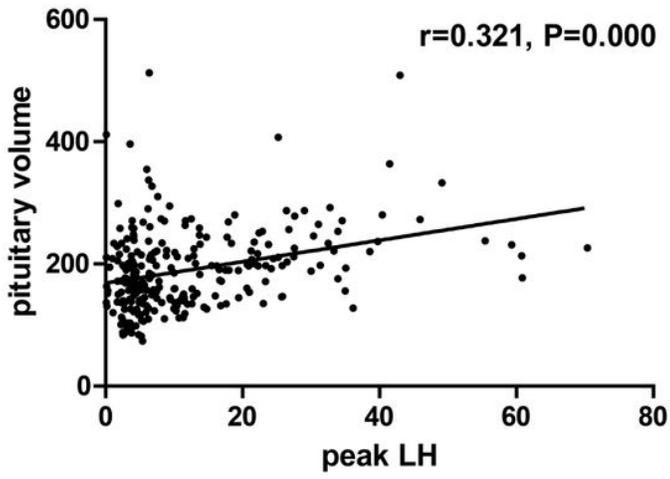

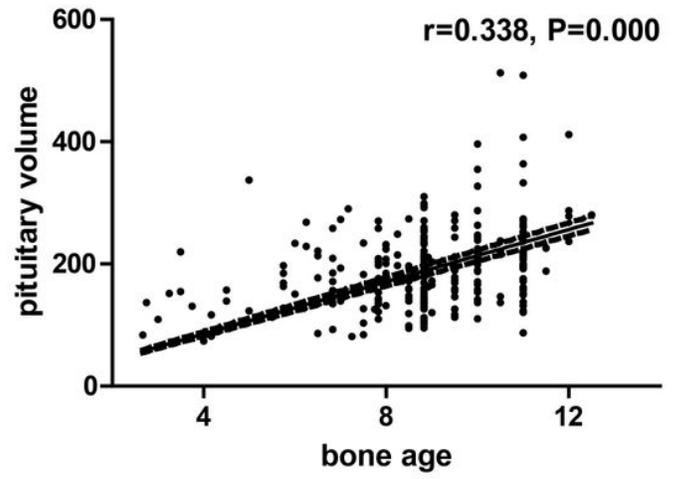

Figure 2

Scatterplot for the peak LH and bone age according to pituitary volume.