

Simultaneous cardio-cerebral embolization due to atrial fibrillation: a case report

Soichiro Abe

National Cerebral and Cardiovascular Center

Kanta Tanaka (✉ tanaka19830311kanta@gmail.com)

<https://orcid.org/0000-0002-3291-5083>

Hiroshi Yamagami

National Cerebral and Cardiovascular Center

Kazutaka Sonoda

National Cerebral and Cardiovascular Center

Hiroya Hayashi

National Cerebral and Cardiovascular Center

Shuichi Yoneda

National Cerebral and Cardiovascular Center

Kazunori Toyoda

National Cerebral and Cardiovascular Center

Masatoshi Koga

National Cerebral and Cardiovascular Center

Case report

Keywords: cerebral embolization, coronary embolization, cardiocerebral infarction, atrial fibrillation, recanalization

Posted Date: April 4th, 2019

DOI: <https://doi.org/10.21203/rs.2.1819/v1>

License:   This work is licensed under a Creative Commons Attribution 4.0 International License.

[Read Full License](#)

Version of Record: A version of this preprint was published on July 5th, 2019. See the published version at <https://doi.org/10.1186/s12883-019-1388-1>.

Abstract

Background Simultaneous cerebral and myocardial infarction is called cardiocerebral infarction (CCI), and is rarely encountered. Because of the narrow time window and complex pathophysiology, CCI is challenging to immediately diagnose and treat. **Case presentation** A 73-year-old woman suddenly developed right hemiplegia and severe aphasia. Twelve-lead electrocardiography showed tachycardic atrial fibrillation without any significant ST-T change. Magnetic resonance imaging revealed a proximal middle cerebral artery occlusion. She was immediately treated with alteplase at the dosage approved for ischemic stroke followed by mechanical thrombectomy, and complete recanalization was achieved. Aphasia improved and she began to complain of chest pain, and reported that she had experienced chest discomfort just prior to right limb weakness. Coronary angiography showed a partial filling defect in the right coronary artery with rapid and adequate distal flow, for which percutaneous coronary intervention was not required. Alteplase was suggested to have effectively resolved the coronary emboli. The occlusions of the cerebral and coronary arteries were assumed to have occurred nearly simultaneously and cardiogenic embolism due to atrial fibrillation was considered as the most likely etiology. **Conclusions** As seen in the present case, CCI may benefit from immediate treatment with intravenous tissue plasminogen activator (IV-tPA). Although which of percutaneous coronary intervention or cerebral thrombectomy should be performed first remains unclear, we must decide to rescue the brain or heart first in each patient within a limited window of time. In this era with both IV-tPA and mechanical thrombectomy robustly established as effective intervention for acute ischemic stroke, close cooperation between stroke physicians and cardiologists is becoming more important.

Background

Simultaneous cerebral and myocardial infarction is called cardiocerebral infarction (CCI), and is rarely encountered [1]. Because of the narrow time window and the complex pathophysiology, CCI is challenging to immediately diagnose and treat. Here, we report the case of a patient with simultaneous cerebral and coronary embolization due to atrial fibrillation, with consideration of the management strategy for CCI.

Case Presentation

A 73-year-old woman suddenly developed right hemiplegia and severe aphasia and was transported to our emergency service 47 min after onset. Her medical history included hypertension and paroxysmal atrial fibrillation. She was not taking any anticoagulant therapy. Blood pressure was 105/75 mmHg without any significant difference between right and left limbs. No cardiac murmurs were audible. Twelve-lead electrocardiography (ECG) showed tachycardic atrial fibrillation with a heart rate of 150 beats/min without any significant ST-T changes (Fig. 1). Glasgow Coma Scale score was 9 (E4V1M4). The patient was mute and could not follow any commands. She presented with right hemiplegia and showed left-ward conjugate eye deviation that could not be overcome with oculocephalic stimulation. The National Institutes of Health Stroke Scale score was 21. Blood glucose level was 189 mg/dL, serum

creatinine level was 0.66 mg/dL, hemoglobin was 10.8 mg/dL, and platelet count was $16.9 \times 10^4/\mu\text{L}$. No abnormalities were evident on chest roentgenogram.

Diffusion-weighted magnetic resonance imaging showed hyperintense lesions at the left basal ganglia and corona radiata (Fig. 2a, b). A susceptibility vessel sign was seen in the proximal portion of the left middle cerebral artery (Fig. 2c). Magnetic resonance angiography revealed proximal occlusion of the left middle cerebral artery (Fig. 2d). Alteplase at a dose of 0.6 mg/kg (the dose approved in Japan) was administered 43 min after hospital arrival [2][3], immediately followed by endovascular thrombectomy. After thrombectomy with a stent retriever (Solitaire 2, 4 20 mm; Medtronic, California, USA), complete recanalization was obtained 95 min after hospital arrival (Fig. 2e, f). Cardiac rhythm monitoring during the endovascular procedure did not show significant findings other than the tachycardic atrial fibrillation.

Aphasia and right hemiplegia improved immediately after completing mechanical thrombectomy and she began to complain of chest pain. A detailed medical history was elicited and revealed that she experienced chest discomfort just prior to the development of weakness in the right extremities. Twelve-lead ECG showed ST elevation at II, III, and aVF and ST depression at V2–V6 (Fig. 3a). Transthoracic echocardiogram showed decreased motion of the posterior wall and interventricular septum, and serum troponins were elevated. Coronary angiography revealed a filling defect in the right coronary artery, but distal flow was rapid and adequate (Fig. 3b). Distal embolisms were identified in the left circumflex small branch and the diagonal branch (Fig. 3c). Because we considered that myocardial perfusion was sufficient overall, percutaneous coronary intervention (PCI) was not performed.

The occlusions of the left middle cerebral artery and coronary arteries were assumed to have occurred nearly simultaneously, with cardiogenic embolism due to atrial fibrillation considered as the most likely etiology. No deep vein thrombosis of the lower limbs was evident on ultrasonography. On day 5 after admission, oral rivaroxaban was started at a dose of 15 mg/day. The patient was discharged for rehabilitation on day 22. The modified Rankin Scale score at 3 months after stroke onset was 2. The patient experienced no recurrence of cerebral or myocardial infarction at 6 months after discharge.

Discussion And Conclusions

We have presented herein a case of CCI in which simultaneous embolization of the cerebral and coronary arteries occurred due to atrial fibrillation. The term CCI was coined by Omar et al. [1], and this rare condition has a reported frequency of 0.009–0.52% of ischemic strokes [4][5][6]. Recommendations or guidelines for the management of CCI remain lacking because of the rarity and variable pathophysiology of this clinical scenario.

In our patient, chest discomfort was not initially detected due to the severe aphasia. The initial 12-lead ECG and subsequent monitoring of cardiac rhythm did not show any marked ST-T changes, as these would have been obscured by the tachycardic atrial fibrillation. Although evaluation of serum cardiac enzymes might have allowed earlier diagnosis of coronary embolization, routine monitoring of cardiac enzymes is not clearly recommended by major guidelines for acute ischemic stroke [7][8]. In cases of

cerebral embolism, it is important to constantly keep in mind the possibility of concomitant myocardial infarction, because the diagnosis of myocardial infarction could be delayed due to several factors, including impaired consciousness, aphasia, or reduced pain sensation.

In our case, cerebral embolism was treated first with intravenous tissue plasminogen activator (IV-tPA) and mechanical thrombectomy, followed by coronary angiography, which did not suggest any requirement for PCI. Coronary angiography suggested that alteplase at the dosage approved for ischemic stroke has resolved the coronary emboli. Because IV-tPA is effective for both cerebral and myocardial infarction, CCI is likely to benefit from immediate treatment with IV-tPA. However, the recommended dosages of IV-tPA differ between cerebral and myocardial ischemia. In 6 previously reported cases of CCI treated with IV-tPA therapy, the dosage of IV-tPA applied was that used for acute ischemic stroke [4][9][10][11][12]. Close attention is required when treating patients with CCI, because the etiology of CCI includes aortic dissection [13][14], which is a contraindication for IV-tPA. Furthermore, fatal complications such as cardiac rupture and tamponade may occur after IV-tPA [15][16].

A dilemma exists regarding endovascular therapy: although the occluded cerebral and coronary arteries have to be recanalized as soon as possible in the case of CCI, prioritizing one therapy leads to delays in the other. In previous studies, four patients were treated with both PCI and cerebral thrombectomy [4][17], with cerebral thrombectomy carried out first in 2 patients. One patient showed severe disturbance of consciousness due to the proximal posterior cerebral artery occlusion [3] and another patient had no abnormal findings on ECG in the emergency room [18]. Regarding the 2 patients in whom PCI was implemented first, circulatory dynamics were unstable. Although which of PCI or cerebral thrombectomy should be performed first remains unclear, a decision algorithm for acute management of CCI has been proposed [10], in which cerebral thrombectomy can be prioritized if the circulatory dynamics are stable. Nonetheless, we must decide to rescue the brain or heart first in each patient within a limited window of time. In this era with IV-tPA and mechanical thrombectomy strongly established as effective intervention for acute ischemic stroke, close cooperation between stroke physicians and cardiologists is becoming more important.

In conclusion, simultaneous cerebral and coronary embolism is rare and its prompt and appropriate management is difficult. Coexistence of coronary embolization should be considered when planning the treatment strategy for acute cerebral embolism.

Abbreviations

CCI: cardiocerebral infarction; ECG: electrocardiography, IV-tPA: intravenous tissue plasminogen activator; PCI: percutaneous coronary intervention

Declarations

Ethics approval and consent to participate

Not applicable.

Consent for publication

Written informed consent was obtained from the patient and her husband for publication of this case report and the accompanying images.

Availability of data and materials

All the data generated or analyzed during this study are included in this article.

Competing interest

The authors declare that they have no competing interests.

Funding

None.

Authors' contributions

SA, KT, KS, and HY were responsible for the clinical management of the patient. HH and SY were cardiologists and participated in diagnosing and treating the acute myocardial infarction. SA and KT were the main contributors to the writing of the manuscript. KT and MK provided intellectual input to the background and discussion. All authors read and approved the final manuscript.

Acknowledgements

The authors would like to thank Dr. Masayuki Shiozawa, Dr. Muneaki Kikuno, Dr. Teppei Kamimura, Dr. Kyohei Fujita, and Dr. Masafumi Ihara for their academic support.

References

1. Omar HR, Fathy A, Rashad R, Helal E. Concomitant acute right ventricular infarction and ischemic cerebrovascular stroke; possible explanations. *Int Arch Med*. 2010;3:25. doi:10.1186/1755-7682-3-25.
2. Minematsu K, Toyoda K, Hirano T, Kimura K, Kondo R, Mori E, et al. Guidelines for the intravenous application of recombinant tissue-type plasminogen activator (alteplase), the second edition, October 2012: a guideline from the Japan Stroke Society. *J Stroke Cerebrovasc Dis*. 2013;22:571–600. doi:10.1016/j.jstrokecerebrovasdis.2013.04.001.
3. Yamaguchi T, Mori E, Minematsu K, Nakagawara J, Hashi K, Saito I, et al. Alteplase at 0.6 mg/kg for acute ischemic stroke within 3 hours of onset: Japan Alteplase Clinical Trial (J-ACT). *Stroke*. 2006;37:1810–5.

4. Yeo LLL, Andersson T, Yee KW, Tan BYQ, Paliwal P, Gopinathan A, et al. Synchronous cardiocerebral infarction in the era of endovascular therapy: which to treat first? *J Thromb Thrombolysis*. 2017;44:104–11. doi:10.1007/s11239-017-1484-2.
5. Khechinashvili G, Asplund K. Electrocardiographic changes in patients with acute stroke: a systematic review. *Cerebrovasc Dis*. 2002;14:67–76.
6. Kawamura A, Lombardi DA, Tilem ME, Gossman DE, Piemonte TC, Nesto RW. Stroke complicating percutaneous coronary intervention in patients with acute myocardial infarction. *Circ J*. 2007;71:1370–5.
7. Powers WJ, Rabinstein AA, Ackerson T, Adeoye OM, Bambakidis NC, Becker K, et al. 2018 guidelines for the early management of patients with acute ischemic stroke: a guideline for healthcare professionals from the American Heart Association/American Stroke Association. *Stroke*. 2018;49:e46–110. doi:10.1161/STR.000000000000158.
8. Ringleb PA, Boussier MG, Ford G, Bath P, Brainin M, Caso V, et al. Guidelines for management of ischaemic stroke and transient ischaemic attack 2008. *Cerebrovasc Dis*. 2008;25:457–507.
9. González-Pacheco H, Méndez-Domínguez A, Vieyra-Herrera G, Azar-Manzur F, Meave-González A, Rodríguez-Zanella H, et al. Reperfusion strategy for simultaneous ST-segment elevation myocardial infarction and acute ischemic stroke within a time window. *Am J Emerg Med*. 2014;32:1157.e1-1157.e4. doi:10.1016/j.ajem.2014.02.047.
10. Kijpaisalratana N, Chutinet A, Suwanwela NC. Hyperacute simultaneous cardiocerebral infarction: rescuing the brain or the heart first? *Front Neurol*. 2017;8 DEC:1–7. doi:10.3389/fneur.2017.00664.
11. Maciel R, Palma R, Sousa P, Ferreira F, Nzwalo H. Acute stroke with concomitant acute myocardial infarction: will you thrombolysed? *J Stroke*. 2015;17:84–6. doi:10.5853/jos.2015.17.1.84.
12. Tanaka K, Nakayasu H, Suto Y, Takahashi S, Kageshima K, Nakashima K. Simultaneous acute ischemic stroke and acute myocardial infarction treated with intravenous t-PA. *Jpn J Stroke*. 2017;39:205–9. doi:10.3995/jstroke.10449.
13. Cook J, Aeschlimann S, Fuh A, Kohmoto T, Chang SM. Aortic dissection presenting as concomitant stroke and STEMI. *J Hum Hypertens*. 2007;21:818–21.
14. Kawano H, Tomichi Y, Fukae S, Koide Y, Toda G, Yano K. Aortic dissection associated with acute myocardial infarction and stroke found at autopsy. *Intern Med*. 2006;45:957–62.
15. Dhand A, Nakagawa K, Nagpal S, Gelfand JM, Kim AS, Smith WS, et al. Cardiac rupture after intravenous t-PA administration in acute ischemic stroke. *Neurocrit Care*. 2010;13:261–2.
16. Tsugita N. An autopsy case of cardiac rupture after intravenous rt-PA administration for acute ischemic stroke. *Jpn J Stroke*. 2011;33:241–5.

17. Tokuda K, Shindo S, Yamada K, Shirakawa M, Uchida K, Horimatsu T, et al. Acute embolic cerebral infarction and coronary artery embolism in a patient with atrial fibrillation caused by similar thrombi. *J Stroke Cerebrovasc Dis.* 2016;25:1797–9. doi:10.1016/j.jstrokecerebrovasdis.2016.01.055.

Figures

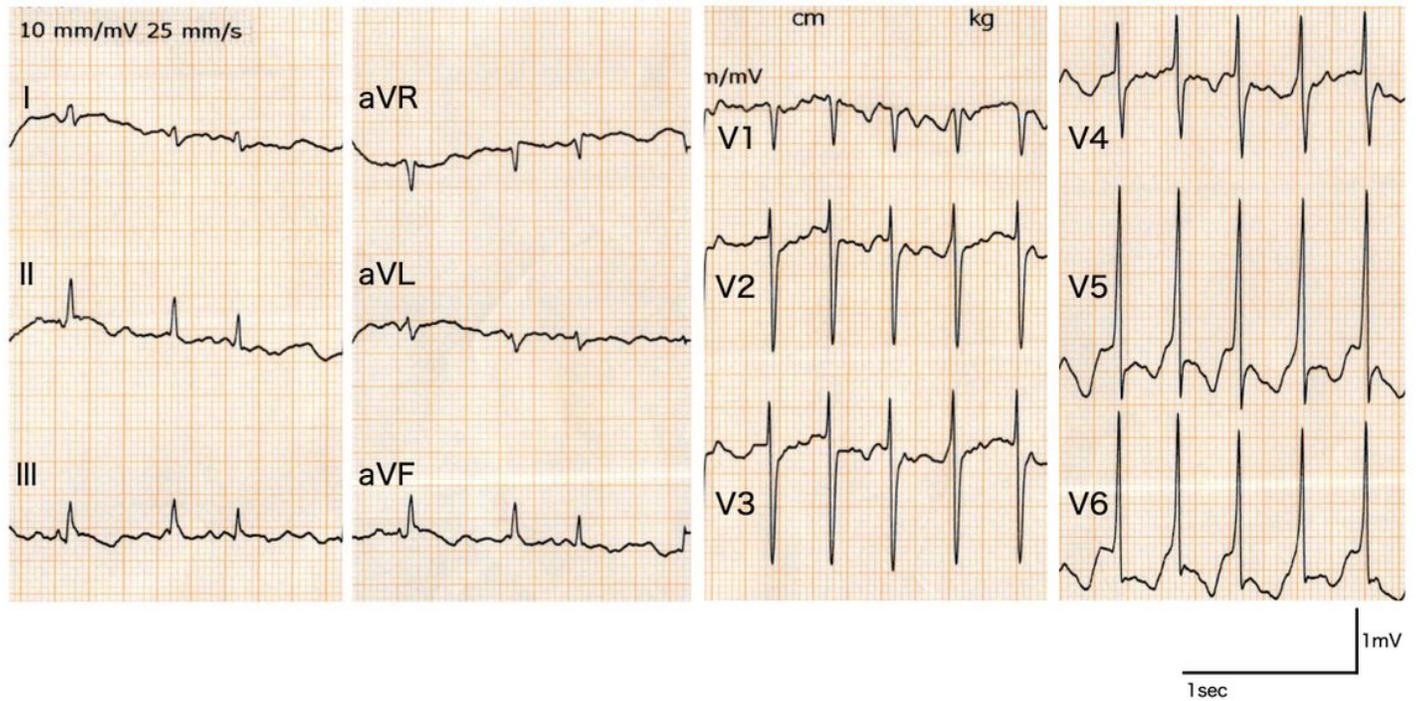

Figure 1

Twelve-lead electrocardiogram on admission showing tachycardic atrial fibrillation.

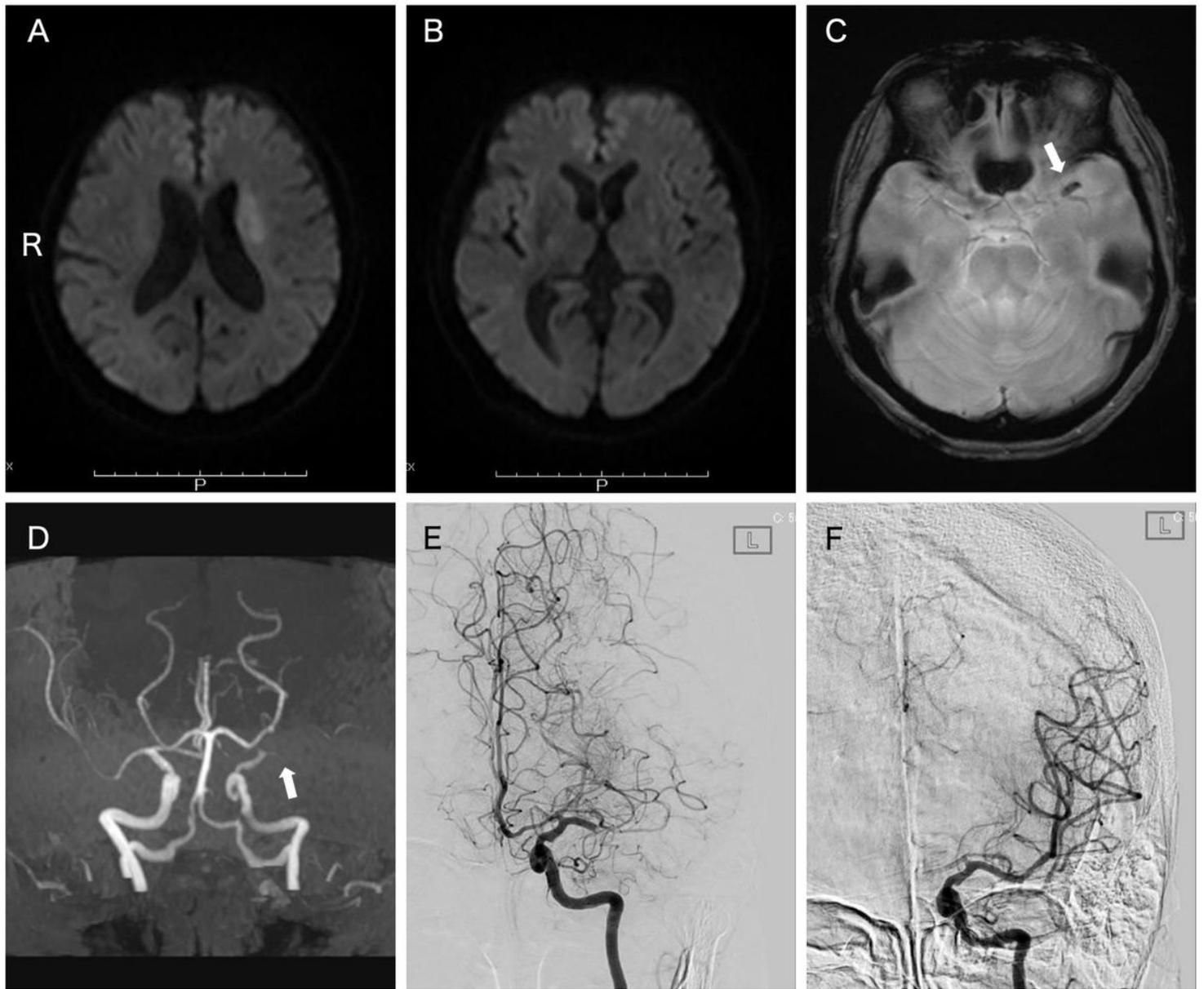

Figure 2

Diffusion-weighted magnetic resonance imaging showing acute infarction at the left corona radiata (a) and left basal ganglia (b). (c) T2*-weighted imaging showing a susceptibility vessel sign (white arrow) in the left middle cerebral artery. (d) Magnetic resonance angiography showing proximal occlusion (white arrow) of the left middle cerebral artery. (e) Anteroposterior view of a selective left internal carotid angiogram showing occlusion of the left middle cerebral artery. (f) Left internal carotid angiogram, anteroposterior view, showing complete recanalization of the left middle cerebral artery.

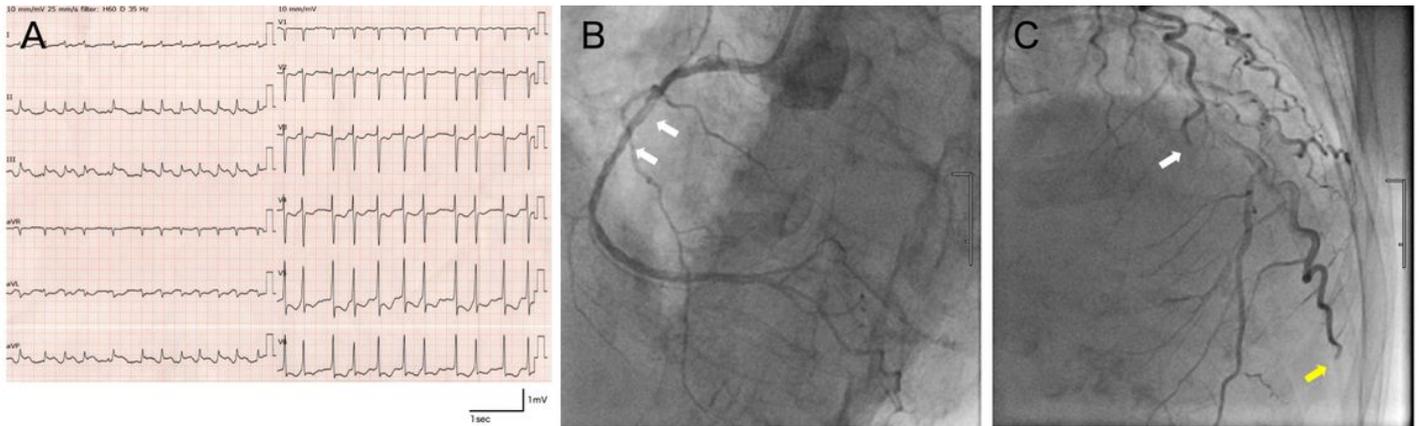

Figure 3

(a) Twelve-lead electrocardiogram after thrombectomy showing ST elevation at II, III, and aVF and ST depression at V2–6. (b) Left anterior oblique cranial view of coronary angiography showing filling defects (white arrows) in the right coronary artery. Distal flow is rapid and adequate. (c) Anteroposterior cranial view of coronary angiography showing distal occlusions of the left circumflex small branch (white arrow) and the diagonal branch (yellow arrow).

Supplementary Files

This is a list of supplementary files associated with this preprint. Click to download.

- [supplement1.pdf](#)