

In vivo curative antimalarial effects of the aqueous extract of *Entandrophragma angolense* bark on *Plasmodium berghei* infection in mice

Raceline Gounoue Kamkumo (✉ fotsingrace@yahoo.fr)

Universite de Yaounde I

Abel Narcisse Messi Betene

Universite de Yaounde I

Patrick Valère Tsouh Fokou

Universite de Yaounde I

Jean Hubert Donfack

Universite de Dschang

Marius Jaures Tsakem Nangap

Universite de Yaounde I

Albertine Ngako

Universite de Yaounde I

Roberto Fokou

Universite de Yaounde I

Brice Mariscal TchatatTali

Universite de Yaounde I

Florence Ngueguim Tsofack

Universite de Yaounde I

Théophile Dimo

Universite de Yaounde I

Fabrice Fekam Boyom

Universite de Yaounde I

Research

Keywords: E. angolense, P. berghei, malaria infection, antiplasmodial activity, mice

Posted Date: December 3rd, 2019

DOI: <https://doi.org/10.21203/rs.2.17955/v1>

License:     This work is licensed under a Creative Commons Attribution 4.0 International License. [Read Full License](#)

Abstract

Background Research for new antimalarial drugs remains a permanent quest for the control of malaria disease due to the emerging parasite resistances. The present study investigates the effects of the aqueous extract of *Entandrophragma angolense* (*E. angolense*) bark on *Plasmodium. berghei*-induced malaria in mice.

Methods Eight weeks old female mice, were intraperitoneally infested with 200 μ L of mouse blood, containing 1×10^6 *P. berghei*-infected-erythrocytes. Parasitaemia was determined using a 10% giemsa stained blood smear read under optical microscope (x100). The infected animals were randomized into 5 groups of 10 animals each and daily treated for 5 days with the plant extract at 125, 250 and 500 mg / kg. The malaria control received distilled water (10 mL / kg) while the chloroquine control was treated with 10 mg / kg of chloroquine. A group of healthy mice was used as the normal control and received distilled water. Body weight, parasitaemia and survival time were monitored daily during treatment and follow up periods. Five animals from each group were sacrificed under anaesthesia at the end of treatment (d8) and after the follow up period (d28). Venous blood was used for haematological and biochemical tests. Organs (liver, kidneys and spleen) were also collected for biochemical and histological analyses.

Results Administration of the aqueous extract of *E. angolense* bark to infected mice significantly inhibited parasite development ($p < 0.001$) with ED50 estimated at 25.32 mg / kg. The extract prevented animal from death, body weight loss, anaemia, leucocytosis, high transaminases (ALT and AST), high bilirubin, creatinine and MDA levels, oxidative stress and anatomical alteration in organs as compared to the malaria control.

Conclusions The *E. angolense* bark possesses antimalarial properties, supporting its use in traditional medicine to treat malaria.

Background

Malaria remains undoubtedly the most serious disease that afflicts mankind throughout the world with the greatest impact in the Sub Saharan Africa. In 2017, the disease burden was estimated at 219 million cases leading to approximately 435000 deaths a year over the world, in which 86% were children under 5 years of age [1]. The clinical signs of malarial illness result from the asexual stage of the malaria parasite which induces a serious red blood cells disorders making malaria a potential multisystem disease, as every organ is reached by the blood [2]. Clinical manifestations of malaria include fever, anaemia, thrombocytopenia, chills, headache, vomiting, muscle ache, anorexia, rigor, diarrhoea, abdominal discomfort, hypoglycaemia, coma associated with increased intracranial pressure (cerebral malaria), resulting from the rupture of the infected erythrocytes and the release of putative malaria toxins, which activate peripheral blood mononuclear cells and stimulate the release of different mediators[3]. Different control strategies to the disease has been developed, but the emergence and spread of *Plasmodium* multidrug-resistant strains has led to therapeutic failure, rising the urgent need to search for new, safe and effective antimalarial drugs. The two highly effective antimalarial drugs Quinine and Artemisinin derived from plants traditionally used to fight against malaria [4, 5]. Indeed, various plant species are currently used for the malaria treatment in Cameroon [6] such as *Entandrophragma angolense*,((Welwitsch) C.DC (Meliaceae) [7] and could represent a

promising source of new antimalarial drugs. Although its *in vitro* antiplasmodial effect against *Plasmodium falciparum* W2 strain has been demonstrated [8], the *in vivo* antimalarial activity of the plant is yet to be confirmed. The present study reports the *in vivo* antimalarial activity of the aqueous extract of *Entandrophragma angolense* stem bark in *Plasmodium berghei*-induced malaria in mice.

Methods

Entandrophragma angolense plant was harvested at Dschang, Menoua Division (West Region, Cameroon) in June 2016. Plant parts such as stem bark were collected and authenticated by Mr Nana Victor, a botanist at the National Herbarium of Cameroon where a voucher specimen of the plant has been under the number 29933/HNC.

Experimental animal

Eight weeks old female mice Balb/c weighing between 22 to 25 g were used for experimentation. The animals were housed in sanitary cages, at room temperature (23 ± 2 °C) on a 12 h light-dark natural cycle, in the animal house of the Faculty of Science of University of Yaoundé I (Cameroon). Water and food were given *ad libitum* during the experiment. The study was conducted with the approval of Institutional Ethical Committee, which adopted all procedures recommended by the European Union on the protection of animals used for scientific proposes (CEE Council 86/609; Ref N° FWA-IRD 0001954).

Parasites

Plasmodium berghei MRA 406 parasites from Bei Resources (USA) were used for the study. Cryopreserved parasites stored at -80°C were thawed and maintained by serial passage of blood from infected mice to naive mice.

Extraction procedure

The fresh stem bark of *Entandrophragma angolense* was cut into small pieces, air-dried in a shaded area and powdered material (500 g) were macerated in 5 L of distilled water for 24 hours, following the traditional healer instructions. The mixture was filtered and lyophilised to yield 78.81 g of crude extract (yield = 15.36% w/w). The extract was stored at -20°C until use.

Phytochemical screening

Phytochemical screening of extract was performed according to standardized protocols to investigate the presence of some secondary metabolites such as flavonoids, alkaloids, saponins, tannins, phenols, steroids, triterpenes, glucosides and anthocyanins [9–12].

In vivo antimalarial assay

The study was carried out on 60 female mice. They were randomly selected then 50 of them were infected through intraperitoneal inoculation with 0.2 mL of mice blood containing 1×10^6 parasitized erythrocytes. Three days post-inoculation, thin blood smears were made from a tail cut of each mouse, fixed for 5 minutes

using methanol, stained with 10% Giemsa stain in Phosphate buffer, pH 7.2 and examined microscopically under oil immersion (x100) for assessment of parasitemia. Infected animals were then divided into 5 groups of ten animals each and treated as followed: A normal control group consisted to healthy animals, treated with distilled water (10 mL / kg). Three groups of infected animals treated with the plant extract at the doses of 125, 250 and 500 mg /kg, respectively. The malaria control received distilled water while the chloroquine control was treated with chloroquine sulfate (Sigma, Germany) at the dose of 10 mg/kg. Different solutions were orally administered once a day for 5 consecutive days during which, body weight was recorded and parasitemia was determined as previously described. At five days post-treatment, five animals from each group were sacrificed, while five others were followed up for further 20 days. During the treatment period, survival time, body weight and parasitemia were daily recorded. The survival time was recorded till the end of the follow-up period (day 29) and surviving animals were sacrificed under anesthesia of ketamine (30 mg/kg) and diazepam (10 mg / kg).

The average parasitemia was determined using following formula:

Parasitemia (%) = (Number of parasitized RBC count / Total number of RBC)× 100 [13].

The percentage inhibition of parasitemia for each dose of the plant extract was calculated as

Inhibition %= [(Parasitemia in malaria control – Parasitemia in the given group)/Parasitemia in malaria control] × 100

Artery-venous blood was collected in EDTA and dry tubes. Blood in EDTA tube served for haematological analysis while blood in dry tube was centrifuged at 360g at 4°C for 15 minutes and the serum was collected and stored at -80°C for biochemical analysis. The liver, kidneys and spleen were removed and weighed. Homogenates (20%) of liver and kidney samples were prepared in Tris–HCl buffer (pH 7.4). Organs were crushed and then the mixture was centrifuged at 360 g at 4°C for 20 min. The supernatant was collected and stored at -80 °C until biochemical tissue analysis. The remaining organs (liver, kidney and spleen) were fixed in 10% buffer-formalin for histological analysis.

Evaluation of the effects of extract on physiological changes in animal

Hematological and biochemical analyse

Hematological analysis was performed on total blood sample to determine some parameters as red blood cells (RBC) count, white blood cells (WBC) count, platelets (PLT) count, haemoglobin (HGB) level and leucocytes species (lymphocytes (LYM), granulocytes (GRA) and monocytes (MON)) using hematometer Xp 3600 (Italy). Biochemical analyses were focused on glycaemia, creatinine, bilirubin, alanine aminotransferase (ALT) and aspartate aminotransferase (AST) concentration according to the protocols provided by Fortress Diagnostics commercial kits (UK). The supernatant collected from organ was used to investigate total proteins [14], catalase [15], superoxide dismutase SOD [16], malondialdehyde (MDA) [17], and reduced glutathione (GSH) [18].

Histopathological analysis of organs

The liver, kidney and spleen of each animal fixed in 10% buffered formalin were dehydrated through passage in gradual concentrations of alcohol and then embedded in paraffin. Serial paraffin sections at 5 µm were stained with haematoxylin and eosin (HE) for examination under light microscopy brand Olympus and photography in objective 40 auricular 100 (HE x 400).

Statistical analysis

The results were expressed as mean ± standard deviation (SD). The statistical analyses were performed using the Analysis of Variance (ANOVA), followed by the Tukey post-test using GraphPad Prism version 7.00 software. Values were considered significant for $p < 0.05$.

Results

Effects of *Entandrophragma angolense* aqueous extract on survival time of infected animals

Figure 1 summarizes the effects of plant extract on the mean survival time of animals for 28 days of experimentation. It appears that the intraperitoneal inoculation of 200 µL of 1×10^6 parasitized-erythrocytes to healthy mice significantly induced death in untreated animals from the day 10 to day 26 with the death of all mice in malaria control ($p < 0.001$) group compared to normal control. Contrarily, the administration the plant extract at any dose as well as chloroquine prevented death in infected animals ($p < 0.001$) (Figure 1).

Effects of *E. angolense* on the body weight evolution of infected-animals

Untreated malaria infected mice significant put off body weight by 26.22 % ($p < 0.001$) with regards to normal control group (Figure 2) at day 8 and over the 20 days of follow-up till the death of all animals at the day 26. The daily administration of the aqueous extract of *E. angolense* for five days, dose dependent prevented the decrease of body weight ($p < 0.001$) by 25.98%, 36.90% and 46.08% at the respective doses of 125, 250 and 500 mg / kg related to malaria control. The administration of the aqueous extract of *E. angolense* and chloroquine for 5 days then followed up for 20 days significantly curbed body weight ($p < 0.001$) loss as compared to the malaria control and normal control.

Effects of aqueous extract of *Entandrophragma angolense* on the parasitaemia

The effects of aqueous extract of *E. angolense* stem bark on parasitemia count of infected mice are shown in Figure 3. The intraperitoneal inoculation of *P. berghei*-parasitized-erythrocytes to healthy animals showed after 3 days post induction, an average parasitemia of 8.86 % that, without treatment rose up to 18.08% at the day 8 then 60.66% at the day 26, accompanying with the death of all animals in the malaria control group. The daily administration of the extract for 5 days resulted in the significant decrease in parasitemia count by 65.44% ($p < 0.05$), 70.70% ($p < 0.01$) and 70.68% ($p < 0.01$) at the respective doses of 125, 250 and 500 mg / kg, compared to the malaria control. The percentage inhibition of parasite at the day 8 was lightly dose-dependent with 96.32%, 98.16% and 98.89% respectively at the dose 125, 250 and 500 mg/kg. The effective dose-50 (ED₅₀) of aqueous extract of *E. angolense* was estimated at 25.32 mg/kg. A complete parasite clearance was achieved at the day 10, day 14 and day 16 at the respective dose of 500, 250 and 125 mg / kg.

Effects of the aqueous extract of *E. angolense* on some hematological parameters

The effects of the aqueous extract of *E. angolense* on some hematological parameters in *P. berghei*-infected animals after 8 and 28 days of experimentation are summarized in Table 1.

Table 1: Effects of *Entandrophragma angolense* on some hematological parameters in infected mice

Parameters	Nor ctrl	Mal ctrl	CQ ctrl	EA125 mg/kg	EA250 mg/kg	EA500 mg/kg
Day 8						
RBC (10 ³ / μL)	5.90±0.28	3.31± 0.41 ^a	5.40±0.45 ^γ	6.53±0.23 ^β	6.08±0.13 ^α	6.75±0.64 ^γ
HGB (dL)	11.00± 0.50	5.15±0.52 ^c	10.23±0.58 ^β	11.20±0.52 ^β	10.70±0.50 ^β	12.55±0.74 ^γ
HCT (%)	31.58±1.69	17.06±1.83 ^b	30.32±2.60 ^μ	31.24±1.70 ^β	31.76±0.53 ^α	37.05±1.93 ^γ
PLT (10 ³ / μL)	257.20±3.85	222.40±8.76	244.75±5.50	266.80±5.49	202.80±1.81	234.20±7.15
WBC (10 ³ / μL)	3.26±0.23	5.00±0.34 ^b	2.20±0.22 ^μ	3.00±0.38 ^α	3.47±0.72 ^α	3.15±0.30 ^α
MON (10 ³ / μL)	2.67±0.05	1.00 ±0.17 ^b	3.48±0.33 ^γ	2.46±0.33 ^α	2.50±0.10 ^α	2.26±0.11 ^α
GRA (10 ³ / μL)	0.41±0.04	0.99±0.08 ^b	0.43±0.09 ^β	0.43±0.05 ^β	0.49±0.14 ^α	0.45±0.11 ^β
LYM (10 ³ / μL)	0.31±0.00	0.81±0.05 ^c	0.31±0.07 ^γ	0.34±0.01 ^γ	0.33±0.02 ^γ	0.24±0.00 ^γ
Day 28						
RBC (10 ³ / μL)	5.56±0.97	Nd	4.13±0.00	6.60±0.00	5.09±0.05	5.96±0.20
HGB (dL)	12.68±1.39	Nd	9.41±0.00	12.57±0.06	11.13±0.54	11.5±0.31
HCT (%)	33.10±4.10	Nd	30.49±0.00	35.55±0.58	32.90±1.79	31.20±0.20
PLT (10 ³ / μL)	342.40±6.62	Nd	253.00±0.00	212.00±0.00	229.50±2.05	209.00±0.00
WBC (10 ³ / μL)	3.44±0.28	Nd	2.80±0.00	3.22±0.26	3.15±0.30	3.20±0.66
MON (10 ³ / μL)	3.07±0.03	Nd	2.70±0.21	2.49±0.00	2.74±0.18	2.52±0.01
GRA (10 ³ / μL)	0.38±0.04	Nd	0.34±0.00	0.42±0.00	0.40±0.00	0.41±0.00
LYM (10 ³ / μL)	0.32±0.00	Nd	0.31±0.00	0.30±0.03	0.31±0.03	0.33±0.00

Value represents mean ± SD, n = [5-10], Nd = not determined, ^ap <0.05, ^bp <0.01, ^cp <0.001 significant difference from the normal control (healthy mice receiving distilled water at 10 mL/kg, ^αp <0.05, ^βp <0.01, ^γp <0.001 difference as compared to the malaria control (Mal ctrl) =infected mice treated with distilled water for 5 days; CQ ctrl = infected mice treated with chloroquine (10 mg/kg).EA = infected mice treated with *E. angolense* extract at the doses of 125mg/kg (EA 125 mg/kg), 250 mg/kg (EA 250 mg/kg) and 500 mg/kg (EA 500 mg/kg). Day 8 and day 28 = data recorded after the respective days 8 and 28 of the experiment. Nd = not determined. RBC = red blood cells, HGB = hemoglobin, HCT = hematocrit, PLT = platelets, WBC = white blood cells, LYM = lymphocytes, GRA = granulocytes, MON = monocytes.

It was noticed that, the administration of the plant extract restored hematological parameters with a significant increased in RBCs count of 97.28% ($p < 0.01$), 83.68% ($p < 0.01$) and 103.92% ($p < 0.001$); HGB level of 117.47% ($p < 0.01$), 107.76% ($p < 0.01$) and 143.68% ($p < 0.001$); HCT rate of 83.11% ($p < 0.01$), 86.16% ($p < 0.05$), and 117.17% ($p < 0.001$) and LYM of 9.80% ($p < 0.05$), 7.84% ($p < 0.01$) and 10.68% ($p < 0.05$) at the respective doses of 125 , 250 and 500 mg/kg compared to malaria control. The extract has also induced a significant decrease in the total WBC count by 23.94%, 44.36% and 90.84% ($p < 0.01$); GRA count by 56.56% ($p < 0.01$), 50.50% ($p < 0.05$) and 54.54% ($p < 0.01$) and monocytes count (MON) by 58.02% , 59.25% and 70.37% ($p < 0.001$) compared to malaria control (Table 1). At the end of the follow up post treatment (day 28), no significant change in hematological parameters (RBC, HGB, HCT, WBC, PLT, LYM, GRA, and MON) was observed in animals treated with plant extract and normal control. However, a significant decrease in hemoglobin was recorded in chloroquine control ($p < 0.05$) compared to the plant extract. No significant change was observed in hematological parameters in test groups between the days 8 and 28 of experiment.

Effects of the aqueous extract of *E. angolense* on the blood glucose, liver and kidney functions

Table 2 summarizes the effects of *E. angolense* on blood glucose, some liver and kidney parameters functions in *P. berghei*-infected mice.

Table 2: Effects of *Entandrophragma angolense* on some biochemical parameters in infected mice

	Normal ctrl	Malaria ctrl	CQ ctrl	EA125 mg/kg	EA250 mg/kg	EA500 mg/kg
Day 8						
Blood glucose (mg/dL)	114.50±1.80	103.00±2.21 ^b	123.40±2.29 ^{a,y}	120.50±1.42 ^y	124.80±1.52 ^{b,y}	124.50±2.05 ^{b,y}
ALT (UI/L)	61.21±2.38	76.09±0.53 ^a	59.31±2.39 ^δ	55.92±3.11 ^δ	56.84±6.53 ^δ	48.24±4.23 ^y
AST (UI/L)	108.10±1.68	222.78±8.77 ^b	129.61±8.85 ^Y	171.00±2.10 ^Y	140.00±7.11 ^y	131.00±7.10 ^y
Bilirubin (mg/dL)	1.18±0.01	3.23±0.14 ^c	1.47±0.05 ^y	1.58±0.01 ^y	1.52±0.03 ^y	1.53±0.02 ^y
Creatinine (mg/dL)	0.51±0.04	1.96±0.04 ^c	0.56±0.03 ^y	0.50±0.06 ^y	0.90±0.15 ^y	0.54±0.11 ^y
Proteins (mg/mL)	0.65±0.01	0.35±0.04 ^c	0.68±0.02 ^y	0.49±0.02 ^{a,u,ϕ}	0.75±0.03 ^y	0.77±0.03 ^y
Day 28						
Blood glucose (mg/dL)	112.83±1.35	nd	118.00±0.00	113.50±0.15 ^{ϕ*}	116.80±1.64 ^b	111.55±0.60 ^{ϕ,θ}
ALT (UI/L)	61.33±0.56	nd	55.81±3.50	58.41±2.12	57.02±3.36	62.61±2.33
AST (UI/L)	107±1.39	nd	114.71±5.94	111.99±4.10 ^{θ,#}	116.45±1.39 ^x	105.28±1.16 ^x
Bilirubin (mg/dL)	1.36±0.11	nd	1.86±0.15 ^b	1.45±0.02	1.57±0.09	1.22±0.02 [#]
Creatinine (mg/dL)	0.51±0.01	nd	0.56±0.09	0.61±0.06 ^{b,#}	0.72±0.07 ^b	0.55±0.09
Proteins (mg/mL)	0.66±0.02	nd	0.75±0.05	0.59±0.01 [#]	0.66±0.02	0.72±0.04

Values represent mean ± SD, n = [5-10], ^ap <0.05, ^bp <0.01, ^cp <0.001 significant difference from the normal control (normal ctrl), ^δp <0.01, ^yp <0.001 difference as compared to the malaria control (Malaria ctrl); ^up < 0.05, ^ϕp < 0.01, ^θp < 0.001 difference compared to chloroquine control (CQ ctrl), *p < 0.05, ^θp < 0.001 difference in given parameter between d8 and d28. Normal ctrl = healthy mice receiving distilled water (10 mL/kg; Malaria ctrl = infected mice treated with distilled water; CQ ctrl = infected mice treated with chloroquine (10 mg/kg). EA = infected mice treated with *E. angolense* extract at the doses of 125mg/kg (EA 125 mg/kg), 250 mg/kg (EA 250 mg/kg) and 500 mg/kg (EA 500 mg/kg). Day 8 and day 28 = data recorded after the respective days 8 and 28 of the experiment. nd = not determined. AST = aspartate aminotransferase, ALT = alanine aminotransferase.

The results showed that *P. berghei*-infected mice induced after 8 days a significant decrease of glycaemia by 11.16% (p < 0.01) and proteins level by 46.33% (p < 0.001) and significant increase in ALT and AST activities by 10.58% (p < 0.05) and 51.47% (p < 0.001), respectively, in bilirubin level by 63.50 % (p < 0.001), in creatinine level by 73.95% (p < 0.001) compared to the normal control (Table 2).

However, the daily administration of the extract for five days resulted in significant increase of blood glucose level by 16.99%, 21.16% and 20.87% (p < 0.001) compared to the malaria control. In comparison to the normal control, it was observed a significant increase in glycaemia in infected animals treated with extract at the dose 250 mg/kg (p < 0.01) and 500

mg/kg ($p < 0.05$). After the 20 days of follow up (day 28), a significant increase in the blood glucose level was noted in the animals treated with the extract at 250 mg/kg ($p < 0.01$) while that of doses 125 and 500 mg/kg decrease compared to the normal control. Interestingly, the blood glucose level significantly decreased at the dose of 500 mg/kg at the day 28 ($p < 0.001$) compared to the day 8. No significant change was observed between test groups and chloroquine control group.

The daily intake of extract significantly prevented the rise of ALT activities by 28.35%, 27.17% ($p < 0.01$) and 38.19% ($p < 0.001$) and AST activities by 23.24% ($p < 0.05$), 41.19% and 66.52% ($p < 0.001$) at the respective doses of 125, 250 and 500 mg/kg as compared to the malaria control. The AST concentration was significantly low in animals treated with the extract at the dose of 250 mg/kg and 500 mg/kg ($p < 0.01$) compared to those receiving the dose 125 mg/kg. At the end of follow up, no change was observed in ALT activities amongst animals. However, a significant low AST activity of 34.50%; ($p < 0.001$), 16.82% and 19.84% ($p < 0.05$) was recorded with the extract at the respective doses of 125, 250 and 500 mg/kg at the day 8 compared to the day 28.

A significant low creatinine concentration ($p < 0.001$) by 74.31%, 60.03% and 72.37% was recorded at the days 8, respectively, at 125, 250, and 500 mg/kg compared to the malaria control. After the follow up period of 28 days, significant an increase in the creatinine concentration ($p < 0.01$) was observed at 125 mg/kg compared to normal control. It was also noted an increase in the creatinine concentration ($p < 0.01$) at the same dose between day 8 and day28.

The bilirubin concentration significantly decreased at the day 8, in the treated mice with plant extract by ($p < 0.001$) whatever the extract dose compared to the normal control. No change was recorded compared to chloroquine control.

The test groups showed significant increase in protein levels ($p < 0.001$) by 53.33% and 54.54% at the respective dose of 250 mg/kg and 500 mg/kg compared to the malaria control. Proteins level was significantly enhanced in the extract at 250 and 500 mg/kg ($p < 0.001$) compared to the dose 125 mg/kg.

In comparison to the chloroquine control, it was observed a significant decrease in protein ($p < 0.05$) at 125 mg/kg. At the day 28, protein concentration was restored in all treated groups and no change was observed among them.

Effects of aqueous extract of *Entandrophragma angolense* on some oxidative stress parameters

The figure 4 shows the effects of the aqueous extract of *E. angolense* on some anti-oxidative factors as superoxide dismutase (SOD) and catalase activities, reduced glutathione (GSH), nitrites (NO) and malondialdehyde (MDA) concentration in the liver and kidney of *P. berghei*-infected mice, treated for five days (day 8) and monitored for 20 days (day 28). *P. berghei*-infected mice displayed significant breakdown in SOD by 91.46% ($p < 0.001$) in liver and 87.43% ($p < 0.01$) in kidney, in reduced glutathione ($p < 0.001$) by 90.03% and 60.31%, in catalase activity by 65.78% and 60.64 % ($p < 0.001$) in liver and kidney, respectively, in nitrites level by 50% ($p < 0.001$) in liver while the MDA concentration increased ($p < 0.001$) compared to the normal control after eight days. The single daily dose administration of the *E. angolense* bark extract resulted in a significant dose-dependent increase in SOD activity at the day 8, by 91.42% and 92.43% ($p < 0.001$) in liver, by 50.41% and 55.66% ($p < 0.01$) in kidney at the respective doses of 250 and 500 mg/kg compared to malaria control (Figure 4A). A significant enhancement in SOD activity ($p < 0.001$) was observed in liver of animals treated with plant extract at 250 and 500 mg/kg compared to the chloroquine control. The SOD activity significantly decreased in liver ($p < 0.001$) and in kidney ($p < 0.01$) of animals treated with extract at 125 mg/kg compared to those receiving extract at 250 and 500 mg/kg. After the follow-up period of 20 days, no significant change in SOD activity was observed in the liver as well as in kidneys of animals treated with the extract.

The extract induced significant increase in catalase activity ($p < 0.001$) by 60.60%, 55.17% and 66.66% in the liver, by 47.61% ($p < 0.05$), 69.44% ($p < 0.001$) and 57.69% ($p < 0.001$) in the kidney, at doses of 125, 250 and 500mg/kg respectively, compared to the malaria control (Figure 4B). In comparison to the chloroquine control, a significant decrease in catalase activity was observed in kidney ($p < 0.01$) of animal treated with extract at 125 mg/kg.

Likewise, it was noticed a significant enhancement in catalase activity in the liver of animal treated with extract at 500 mg/kg ($p < 0.05$). A significant decrease in renal catalase activity was recorded in animals treated at 125 mg/kg ($p < 0.001$) and 500 mg/kg ($p < 0.05$) compared to those treated at 250 mg/kg. At the day 28, a significant decrease in catalase activity ($p < 0.05$) was observed in animals treated with plant extract compared to the chloroquine control.

The plant extract administration resulted in a significant restoration in glutathione level by an increase of 91.05%, 90.71% and 90.90% ($p < 0.001$) in the liver and by 41.75% ($p < 0.01$), 63.57% and 59.50% ($p < 0.001$) in the kidney at the respective doses of 125, 250 and 500 mg/kg compared to the malaria control (Figure 4C). It was observed a significant increase in glutathione concentration in the liver of animals treated with plant at the dose of 125 mg/kg ($p < 0.01$), 250 mg/kg ($p < 0.05$) and 500 mg/kg ($p < 0.001$) compared to the chloroquine control. After 20 further days of the follow-up, no change in glutathione level was observed among the experimental groups.

The extract absorption led to significant increase in hepatic nitrites level by 33.33% ($p < 0.05$) and 55.50% ($p < 0.001$) at the respective doses of 250 and 500 mg/kg compared to malaria control (Figure 4D). Compared to the normal control, treated animals with chloroquine (10 mg/kg) or plant (125 mg/kg) resulted in significant decrease in nitrites level by 37.50% ($p < 0.05$) and 40.01% ($p < 0.01$), respectively, in the liver. Among the animals treated with plant extract, significant increase in nitrites concentration was observed at the hepatic level in group receiving 500 mg/kg compared to those treated with the 125 and 250 mg/kg ($p < 0.001$) and chloroquine. No significant change in nitrites rate was observed in kidney of experimental animals. After additional 28-days follow-up, the nitrite levels were restored in all experimental groups.

The daily administration of a single dose of *E. angolense* extract for five days induced a significant decrease in MDA concentration in both liver and kidney by 59.02%, 61.02% and 63.83% ($p < 0.001$) in the liver and by 79.91%, 76.75% and 74.42% ($p < 0.001$) in the kidneys, at the respective doses of 125, 250 and 500 mg/kg compared to the malaria control (Figure 4E). A significant decrease in MDA concentration in the liver and kidney was recorded in

chloroquine control ($p < 0.001$) compared to the malaria control. A significant increase in MDA liver ($p < 0.01$) was observed at the extract dose of 500 mg/kg compared to chloroquine control. No change in MDA level was observed within animals treated with plant extract. The hepatic and renal MDA levels did not change among the experimental animals after 28 days of follow-up.

Effects of *Entandrophragma angolense* aqueous extract on some organ architecture

Effects on the liver

The figure 5 illustrates micrography of the liver section in infected mouse treated with the aqueous extract of *E. angolense* for 5 days (day 8) then followed up for 20 days (day 28). On the days 8 and 28, the liver section of healthy mice presents a normal parenchyma with a well differentiated portal vein, bile duct, hepatic artery, hepatocytes separated by sinusoidal capillaries where Kupffer cells are well observed (Figures 5A and A'). The liver section of malaria control mice at the day 8 shows major damage in the tissue with a clarified parenchyma, an inflammatory focus spread along the peripheral portal space surrounded by leukocyte infiltrations and vascular congestion in the hepatic artery, Kupffer cells were stained by malarial pigment (Figure. 5B). The micrograph of the liver of chloroquine control presented a portal vein, a bile duct, a hepatic artery, hepatocytes, sinusoidal capillaries, Kupffer cells containing malarial pigment and an inflammatory zone along centrilobular vein (Figure 5C), which were no longer observed at the 28th (Figure 5C'). It was observed at day 8 in the liver of infected mice treated with the aqueous extract of *E. angolense* (125 mg/kg), an undisclosed inflammatory focus with localized leukocyte infiltration and Kupffer cells containing malarial pigment (Figure 5D). These changes disappeared at the day 28 (Figure 5D'). The micrography of the liver of infected animal receiving the plant extract at the dose 250 and 500 mg/kg presented no change in the tissue with the architecture quite similar to that of a normal control, as well as on day 8 (Figure 5E) and on day 28 (Figure 5E').

Effects on the kidney tissue

The figure 6 shows the effects of *E. angolense* extract on the photomicrography of the kidney section of *P. berghei*-infected mouse at day 8 and day 28. It was observed in the kidney section

of healthy mouse presents a normal appearance of the renal parenchyma where glomerulus, Bowman's space, proximal and distal tubules and the collector tubes are well differentiated (Figure 6A). In the infected mouse, it was noted some alteration in kidney tissue marked by the absence of urine space, clarification in the tubules and some inflammatory sites (Figure 6B). The treatment of infected mouse with chloroquine (10 mg/kg) or with plant extract (125, 250 and 500 mg/kg) protected against anatomic damage as observed in the kidney of malaria control. The kidney section shows normal appearance of the renal parenchyma with glomerulus, Bowman's space, proximal and distal tubules are distinctly observed both on day 8 (Figures 6 C, D, E, F) and on day 28 (Figures 6 C', D', E', F').

Effects on the spleen tissue

The effects of the aqueous extract of *E. angolense* on the spleen of *P. berghei*-infected mouse and followed for 8 and 28 days are presented in Figure 7. The micrography of the spleen from healthy mouse shows normal parenchyma with distinctly white and red pulp, trabecula, central artery and splenic artery (Figure 7A). In the malaria-infected mouse, it was noted major disorganization in the parenchyma marked by the absence of differentiation of the white and red pulp; dilatation of splenic arteries and the presence of malarial pigment in parasitized red blood cells (Figure 7B). Spleen micrography of infected mice treated with chloroquine (10 mg/kg) (Figure 7C) or with aqueous extract of *E. angolense* at 250 and 500 mg/kg (Figures 7 E and F) present normal architecture with white and red pulp quite distinct as similar to the normal control, however the presence of malarial pigment both on day 8 (Figures 7 C, E, F) and on day 28 (Figures 7 C', E', F') while spleen section of animals treated with the extract at 125 mg/kg shows less pronounced disruption in the structure of the organ with the presence of malarial pigment (Figure 7 D).

Discussion

The present study aimed to investigate the *in vivo* activity of the aqueous extract of *E. angolense* stem bark on *P. berghei*-infected mice. Malarial infection progressively developed in absence of treatment resulting in the death of all animals in the malaria control group at day 26 with a parasitemia up to 60.66%. Indeed, malaria is a multisystem disease that can induce serious physiological disturbances and lead to death [2, 19]. The administration of the aqueous extract of *E. angolense* stem bark induced significant decrease in parasite growth with dose-dependent effect, resulting to the survival of all treated animals and the complete

parasite clearance at day 28, accompanied with the. The ED₅₀ of extract was determined at 25.32 mg/kg. These results indicate antiplasmodial properties of the plant, which could be classified as a very good antimalarial activity (< 100 mg/kg)[20, 21]. This activity could be assigned to either one or a combination of compounds such as alkaloids, phenols, saponins and flavonoids contained in the plant extract. Alkaloids act by inhibiting the biosynthesis of fatty acids, useful for the parasite growth while flavonoids exert a cytoprotective effects [22]. Saponins and phenols have also been reported to act through the detergent effect on cell membrane or by inhibiting protein synthesis in parasite [23]. The body weight decline, hypoglycemia and anemia observed in untreated animal have been described as major impairment in malarial infection resulting from high parasitemia. It is known that, *Plasmodium* asexual stage, modifies some membrane function of the host cell that becomes more permeable to molecules, facilitating the entry of glucose and other nutrients required for parasite growth and multiplication [24]. Likewise, tissue anoxia induces by higher parasitemia could also lead to high glucose utilization into lactate production, causing the decrease in blood glucose levels as observed in the present study [25]. The parasite infects large number of cells which are then destroyed in the spleen resulting in hemolytic anemia. The extract administration not only protected the animals from physiological disturbance during treatment, but also for the follow-up indicating the ability of the extract to prevent anemia and to inhibit plasma uptake of glucose by the parasite.

Plasmodium infection has resulted in a significant increase in transaminase activities (ALT and AST), total bilirubin and creatinine levels at the end of the 8th day of experiment, expressing renal and hepatic function failure. Liver dysfunction was accompanied by hepatomegaly, inflammatory zones in the liver parenchyma, leukocyte infiltration around centrilobular vein. This dysfunction has been reported in malarial infection and could result from sequestration of plasmodium-parasitized red blood cells in the capillaries, causing clogging of capillaries in most organs and the resultant ischemia can lead to organ dysfunction [26]. In addition, hemolysis contributes to the rising of bilirubin in malarial infection [27]. Renal damage could also proceed from precipitation of hemoglobin crystals in the renal tubules due to the intravascular hemolysis which impair glomerular filtration and induce high secretion of creatinine [28, 29]. The plant extract treatment of infected animals has prevented these organ impairments, showing the ability of plant to kill malaria parasite and thwart its deleterious effects. Indeed, its constituents such as flavonoids and tannins respectively protect cells from damages [30, 31] and form complexes with macromolecules to promote the regeneration of tissues [32, 33].

The degradation of hemoglobin into amino acids by the parasite during malaria generates large amount of reactive oxygen species (ROS) through the oxidation of Fe²⁺ to Fe³⁺ [34, 35]. This phenomenon was expressed in the present study by the significant decrease in antioxidant defenses such as catalase, SOD, reduced glutathione and nitrite (NO) whereas MDA concentration increased as seen in malaria control group. MDA is conventional evidence of lipid peroxidation resulting from massive hemolysis and hepatocyte cell membrane. The administration of the aqueous extract of *E. angolense* for five days significantly increased catalase, SOD and reduced glutathione activity as well as MDA, suggesting that the extract could mop free radicals produced during the degradation of hemoglobin by plasmodium. The maintenance of these parameters at values close to normal 20 days after stopping treatments suggests that our extract would

have long-term protective effects on the tissues of the body. This ability of the extract would be due to the presence of compounds with antioxidant effects such as tannins and phenols. The tannins are a group of compounds which acts as primary antioxidant or garbage from free radicals [36]. The phenolic compounds act as antioxidants through their redox properties, allowing them to act as reducing agents, donors of hydrogen [37]. These results corroborate those obtained by [38] that evoke antioxidant properties of the methanolic extract of *E. angolense* bark.

In addition, no toxicity signs was revealed in the acute toxicity test of the aqueous extract of *E. angolense* bark and no death was observed in animals after 14 days of experimentation at the dose of 5000 mg/kg, indicating that the lethal dose 50 (LD₅₀) of the extract is greater than 5000 mg/kg with classification as less or not toxic substance according to the Globally Harmonized Classification System (GHS) [39].

Conclusion

This study reports the *in vivo* efficacy and safety of the aqueous extract of *E. angolense* stem bark on *P. berghei*-infected mice with a complete parasite clearance that led to the survival of all treated animal. The plant extract also protected from anemia, leukocytosis, liver, kidney and spleen damages, the decrease in antioxidant defense and prevented architectural damage in organs. However, further experiments are required to fully explore the antimalarial potential of *E. angolense* bark prior to its classification as an alternative substance in malaria control.

List Of Abbreviations

ALT = alanine aminotransferase,

AST = aspartate aminotransferase,

EDTA = Ethylene diamine tetracetic acid,

RBC = red blood cells,

HGB = haemoglobin,

HCT = Haematocrit,

WBC = white blood cells,

LYM = lymphocytes,

MON = monocytes,

GRA = granulocytes,

PLT = platelets,

GSH = reduced glutathione,

SOD = superoxide dismutase,

MDA = Malonedialdehyde,

NO = nitrite oxide,

ROS = reactive oxygen species,

LD₅₀ = lethal dose 50,

ED₅₀ = Effective dose 50.

Declarations

Ethics approval and consent to participate

Not applicable

Consent for publication

All the authors have read and agreed for publication.

Availability of data and materials

Data are available on demand

Competing interests

The authors declare that there are no conflicts of interest.

Funding

No fund was received for this research work

Authors' contributions

GKR, MTAN, TFPV and TNMJ carried out the study. GKR and MTAN wrote the manuscript, DJH, proposed, harvested the plant and critically read the manuscript, GKR, NA, FR, TFPV and TTMB performed data analysis and interpretation. GKR, NTF, DT and FFB designed the study, DT, TFPV and FFB revised it critically for important intellectual content of the manuscript. All authors read and approved the final version of the manuscript

Acknowledgements

The authors are grateful to Mr Nana Victor at the Cameroon National Herbarium for the authentication of the plant species, the YABINAPA project for supplies.

References

1. WHO. Annual report. 2017.
2. Greenwood BM, Fidock DA, Kyle DE, Kappe SHI, Alonso PL, Collins FH, et al. Malaria: progress, perils, and prospects for eradication. *J Clin Invest*. 2008;118:1266–76.
3. Mawson AR. The pathogenesis of malaria: a new perspective. *Pathog Glob Health*. 2013;107:122–9.
4. Haynes RK. Artemisinin and derivatives: the future for malaria treatment? *Curr Opin Infect Dis*. 2001;14:719–26.
5. Mutabingwa TK. Artemisinin-based combination therapies (ACTs): best hope for malaria treatment but inaccessible to the needy! *Acta Trop*. 2005;95:305–15.
6. Titanji VPK, Zofou D, Ngemenya MN. The antimalarial potential of medicinal plants used for the treatment of malaria in Cameroonian folk medicine. *African J Tradit Complement Altern Med*. 2008;5:302.
7. Ugboaduma AO, Adu F, Agyare C, Annan K, Osei-Asante S. Phytochemical screening and antimicrobial activity of *entandrophragma angolense*. 2013.
8. Bickii J, Tchouya GRF, Tchouankeu JC, Tsamo E. Antimalarial activity in crude extracts of some Cameroonian medicinal plants. *African J Tradit Complement Altern Med*. 2007;4:107–11.
9. Harborne JB. *Phytochemical Methods: a Guide to Modern Techniques of Plant Analysis*. London: Chapman and Hall; 1976.
10. Odebiyi OO, Sofowora EA. Antimicrobial alkaloids from a Nigerian chewing stick (*Fagara zanthoxyloides*). *Planta Med*. 1979;36:204–7.
11. Evans WC, Trease GE. *Trease and Evans' pharmacognosy*. 13th edition. London; Philadelphia: Bailliere Tindall; 1989.
12. Sofowara A. *Medicinal plants and traditional medicine in Africa*. 2nd edition. Nigeria: Limited Ibadan; 1993.
13. Prevention C for DC and. *Laboratory identification of parasites of public health concern*. 2010.
14. Gornall A, Bradwill C, David M. Determination of serum proteins by means of the biuret reaction. *J Biol Chem*. 1949;77:167–82.
15. Sinha K. Colorimetric assay of catalase. *Anal Biochem*. 1972;47:389–94.
16. Misra H, Fridovich I. Determination of the level of superoxide dismutase in whole blood. *Yale Univ Press New Haven*. 1972;:101–9.
17. Wilbur K, Bernhein F, Shapiro O. Determination of lipid peroxydation. *Arch Biochem Biophys*. 1949;24:3959–64.

18. Ellman G. Tissue sulfhydryl group. *Arch Biochem Biophys.* 1959;82:70–7.
19. Omer FM, de Souza JB, Riley EM. Differential induction of TGF- β regulates proinflammatory cytokine production and determines the outcome of lethal and nonlethal *Plasmodium yoelii* infections. *J Immunol.* 2003;171:5430–6.
20. Muñoz V, Sauvain M, Bourdy G, Callapa J, Bergeron S, Rojas I, et al. A search for natural bioactive compounds in Bolivia through a multidisciplinary approach: Part I. Evaluation of the antimalarial activity of plants used by the Chacobo Indians. *J Ethnopharmacol.* 2000;69:127–37.
21. Rasoanaivo P, Deharo E, Ratsimamanga-Urveg S, Frappier F. Guidelines for the nonclinical evaluation of the efficacy of traditional antimalarials. 2004.
22. Rudrapal M, Chetia D. Plant flavonoids as potential source of future antimalarial leads. *Systematic Reviews in Pharmacy.* 2016;8.
23. Agu C, Chukwueze O, Amaechi Agbata C, Ihekwereme P. In vivo evaluation of antiplasmodial activity of hydroethanolic stem extract of *Baphia pubescens* in *Plasmodium berghei* infected albino mice. *J HerbMed Pharmacol.* 2016;5.
24. Desai SA. Why do malaria parasites increase host erythrocyte permeability? *Trends Parasitol.* 2014;30:151–9.
25. Mehta M, Sonawat HM, Sharma S. Glycolysis in *Plasmodium falciparum* results in modulation of host enzyme activities. *J Vector Borne Dis.* 2006;43:95.
26. Onyesom I, Onyemakonon N. Levels of parasitaemia and changes in some liver enzymes among malarial infected patients in Edo-Delta Region of Nigeria. *Curr Res J Biol Sci.* 2011;3:78–81.
27. Bhalla A, Suri V, Singh V. Malarial hepatopathy. *J Postgrad Med.* 2006;52:315.
28. Zaki SA, Shanbag P. Atypical manifestations of malaria. *Res Rep Trop Med.* 2011;2:9.
29. Autino B, Corbett Y, Castelli F, Taramelli D. Pathogenesis of malaria in tissues and blood. *Mediterr J Hematol Infect Dis.* 2012;4.
30. Akinmoladun AC, Ibukun EO, Afor E, Obuotor EM, Farombi EO. Phytochemical constituent and antioxidant activity of extract from the leaves of *Ocimum gratissimum*. *Sci Res Essays.* 2007;2:163–6.
31. Kozłowska A, Szostak-Węgierek D. Flavonoids—Food Sources, Health Benefits, and Mechanisms Involved. *Bioact Mol Food.* 2019;:53–78.
32. Hagerman AE, Riedl KM, Rice RE. Tannins as biological antioxidants. In: *Plant Polyphenols 2.* Springer; 1999. p. 495–505.
33. Okuda T, Ito H. Tannins of constant structure in medicinal and food plants—hydrolyzable tannins and polyphenols related to tannins. *Molecules.* 2011;16:2191–217.
34. Lüersen K, Walter RD, Müller S. *Plasmodium falciparum*-infected red blood cells depend on a functional glutathione de novo synthesis attributable to an enhanced loss of glutathione. *Biochem J.* 2000;346:545–52.
35. Kumar S, Bandyopadhyay U. Free heme toxicity and its d36. Kumari M, Jain S. Tannins: An antinutrient with positive effect to manage diabetes. *Res J Recent Sci ISSN.* 2012;2277:2502.

36. Shukla S, Mehta A, Bajpai VK, Shukla S. In vitro antioxidant activity and total phenolic content of ethanolic leaf extract of *Stevia rebaudiana* Bert. *Food Chem Toxicol.* 2009;47:2338–43.
37. Ayoola GA, Coker HA, Adesegun SA, Adepoju-Bello AA, Obaweya K, Ezennia EC, et al. Phytochemical screening and antioxidant activities of some selected medicinal plants used for malaria therapy in Southwestern Nigeria. *Trop J Pharm Res.* 2008;7:1019–24.
38. OECD. Guideline for testing of chemical. Acute oral toxicity - acute toxic class method. Paris: OECD; 2001.

Figures

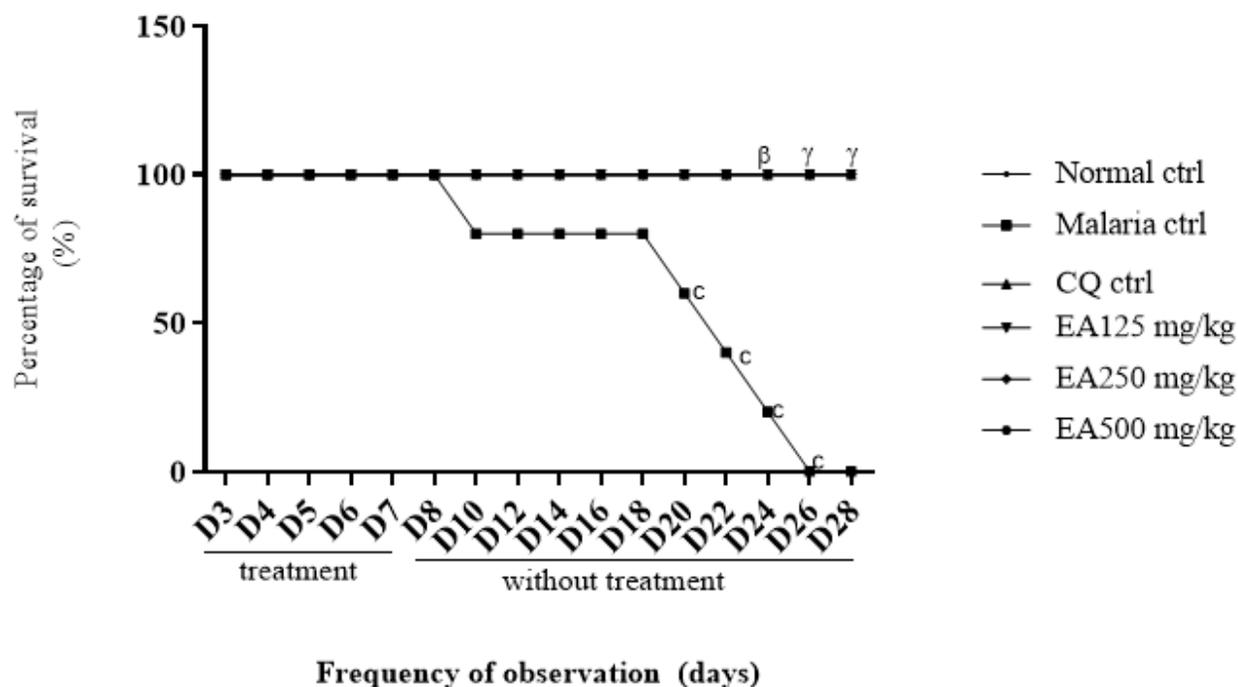

Figure 1

Effects of *E. angolense* extract on the survival time of malaria-infected animals. Points express mean \pm SD, n = [5-10], cp < 0.001 significant difference as compared to normal control (Normal ctrl), Normal ctrl = uninfected animal receiving distilled water. β p < 0.01, γ p < 0.001 compared to malaria control (malaria ctrl) = infected mice treated with distilled water. CQ ctrl = infected mice treated with chloroquine (10 mg/kg). EA = infected animals treated with aqueous extract of *E. angolense* at 125 mg/kg (EA125 mg/kg), 250 mg/kg (EA250 mg/kg) and 500 mg/kg (EA500 mg/kg).

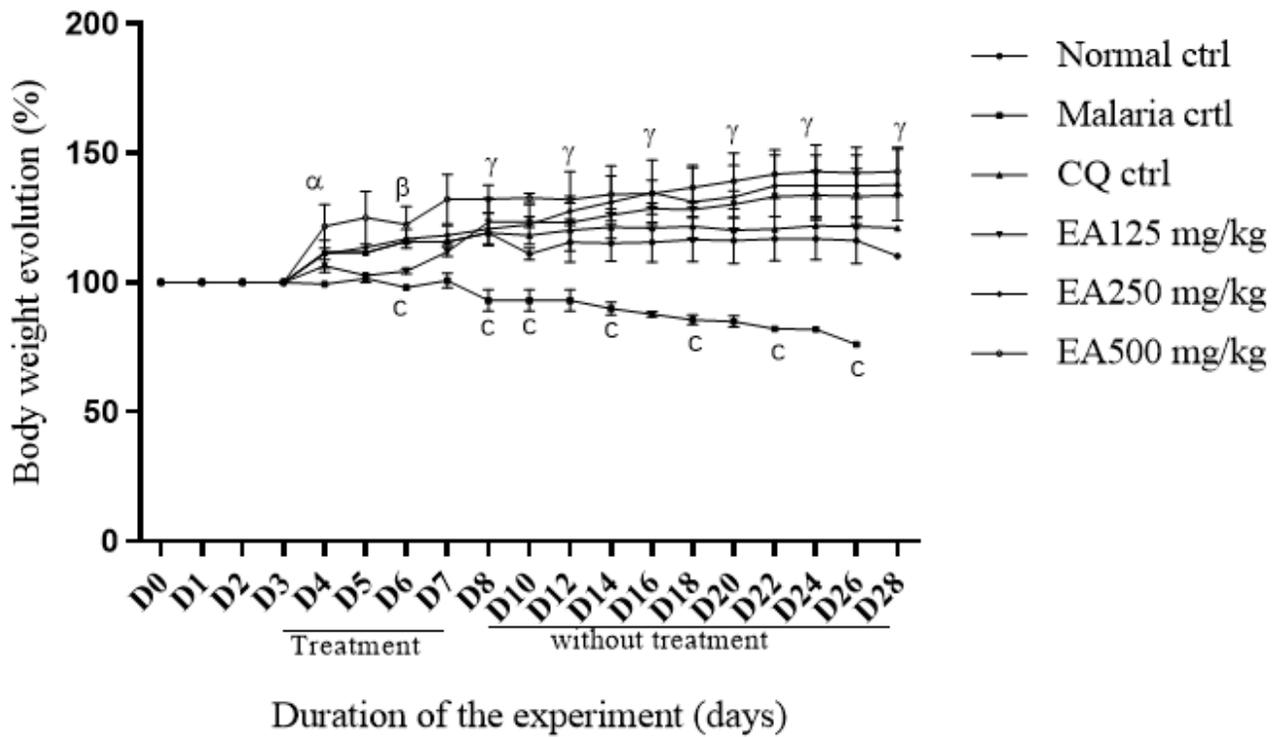

Figure 2

Effects of *E. angolense* extract on the body weight change in *P. berghei*-infected animals. Points represent mean \pm SD, n = [5-10], cp <0.001 compared to normal control (Normal ctrl); yp <0.001 compared to Malaria control; Normal ctrl = Healthy mice receiving distilled water (10 mL/kg), Malaria ctrl = infected mice treated with distilled water. CQ ctrl = infected mice treated with chloroquine (10 mg/kg). EA = infected animals treated with aqueous extract of *E. angolense* at 125 mg/kg (EA125 mg/kg), 250 mg/kg (EA250 mg/kg) and 500 mg/kg (EA500 mg/kg).

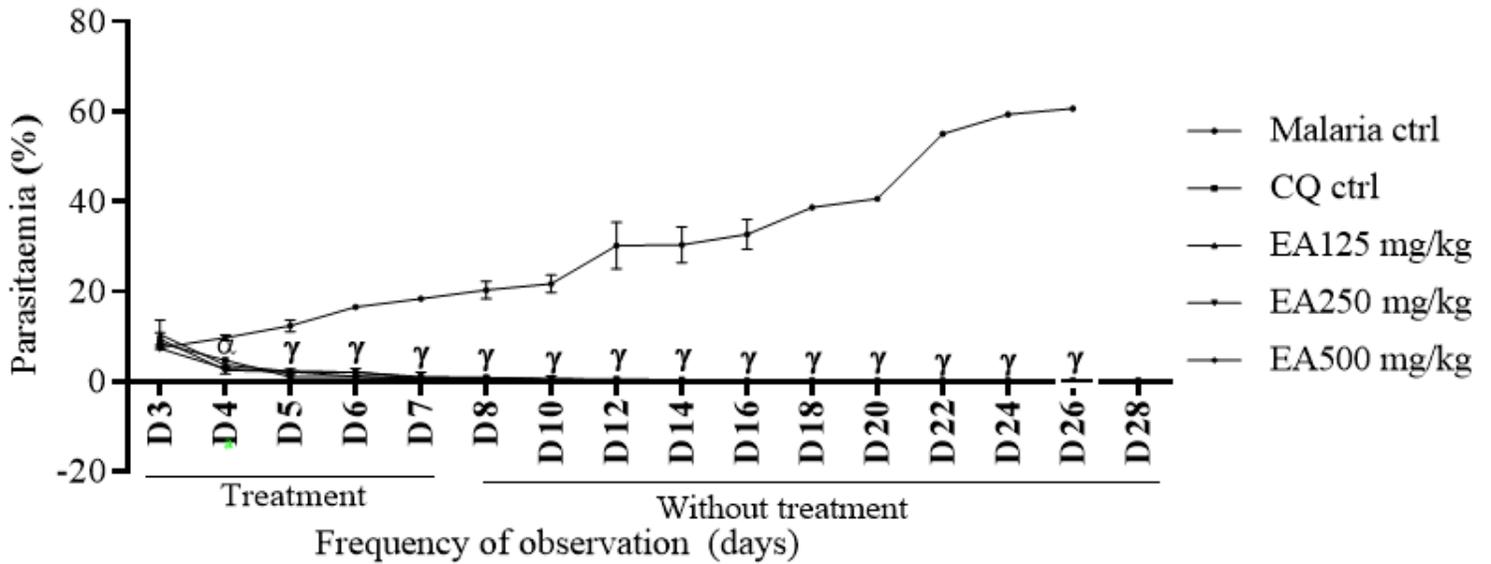

Figure 3

Effects of the aqueous extract of *E. angolense* on parasitemia in *Plasmodium berghei*-infected mice. Points represent mean \pm SD, n = [5-10], ap <0.05, yp <0.001 significant difference as compared to malaria control (malaria ctrl) = infected mice treated with distilled water (10 mL/kg); CQ ctrl = Infected mice treated with chloroquine (10 mg/kg); EA 125, 250 and 500 mg/kg = infected mice and treated with *E. angolense* extract at the respective doses of 125, 250 and 500 mg/kg.

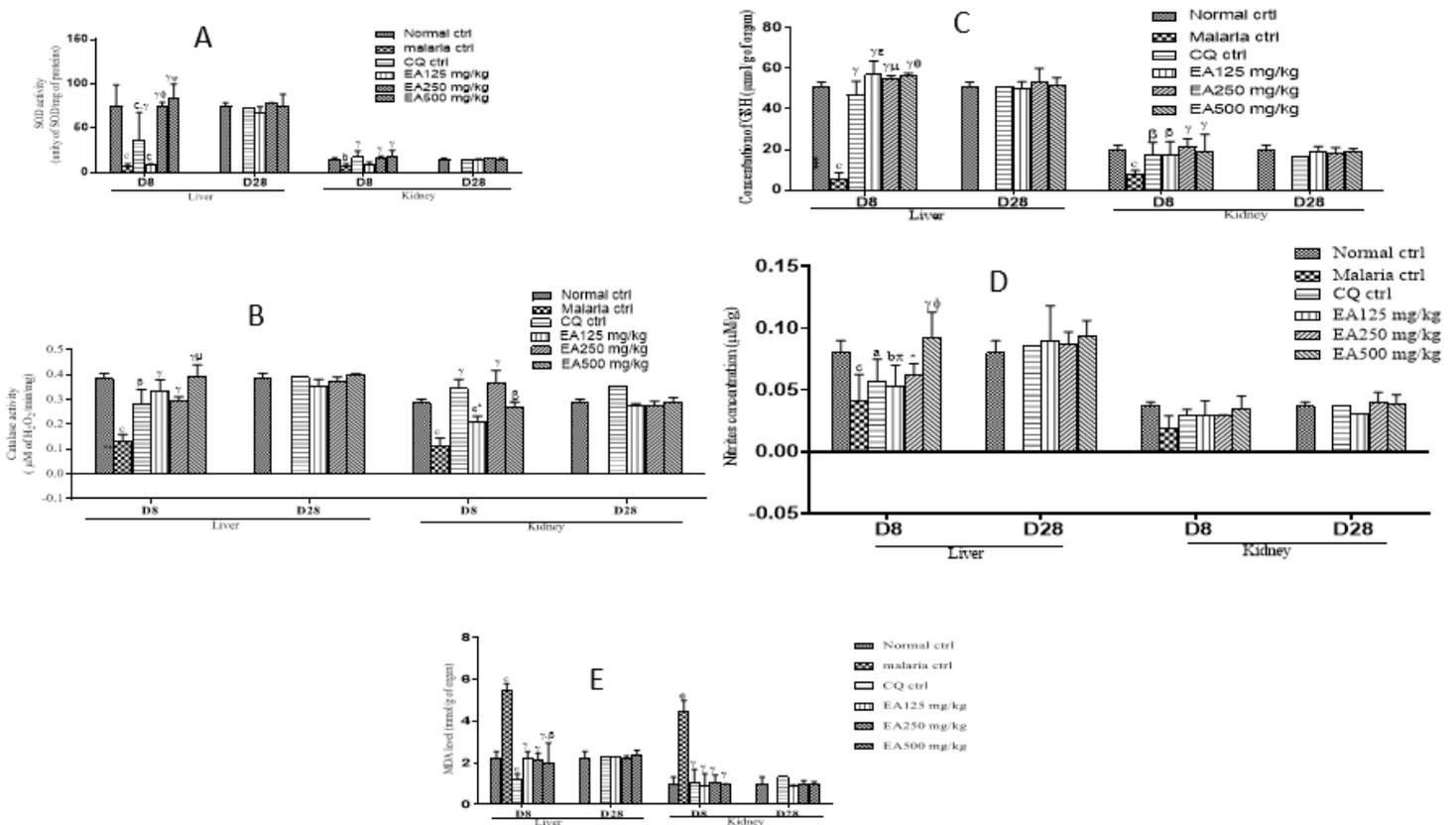

Figure 4

Effects of *Entandrophragma angolense* on some oxidative parameters in liver and kidney of infected animals A (SOD), B (Catalase), C (Glutathione), D (nitrites) and E (MDA). Each bar represents mean \pm SD, n = [5-10], ap < 0.05, bp < 0.01, cp < 0.001 significant difference as compared to the normal control (Normal ctrl); β p < 0.01, γ p < 0.001 difference from the malaria control (malaria ctrl). μ p < 0.05, ϵ p < 0.01, ϕ p < 0.001 difference as compared to the CQ control; *p < 0.01, \square p < 0.001 difference between test groups. Normal control (Normal ctrl) = healthy mice receiving distilled water. Malaria control (Malaria ctrl) = infected mice treated with distilled water for 5 days; Chloroquine control (CQ ctrl) = infected mice treated with chloroquine at 10 mg/kg; EA = infected mice treated with *E. angolense* extract at 125 mg/kg (EA125 mg/kg), 250 mg/kg (EA250 mg/kg) and 500 mg/kg (EA500 mg/kg). Day 8th and day 28th = data recorded at the respective days 8 and 28 of the experiment.

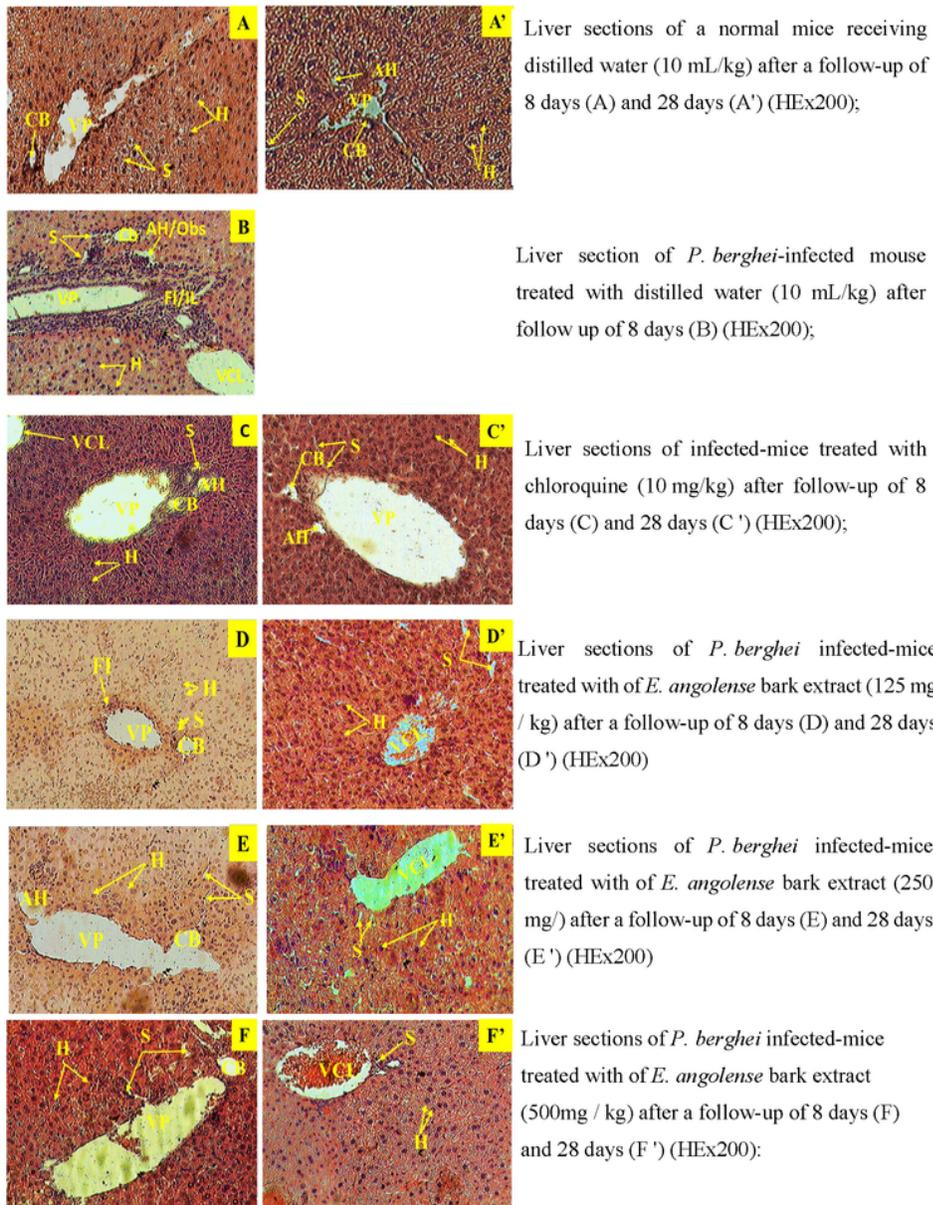

Figure 5

Effects of *E. angolense* on the photomicrography of the liver of *Plasmodium berghei*-infected mice. VP = portal vein; Cb = bile canaliculus, H = hepatocyte, AH = hepatic artery, VCL = centrilobular vein, S = sinusoidal capillary, FI / IL = inflammatory zone with leukocyte infiltration.



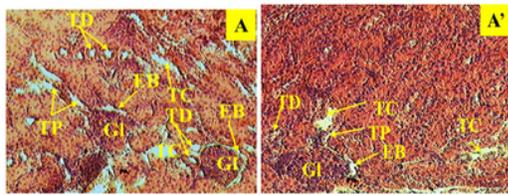

Kidney sections of healthy mice after a follow-up of 8 days (A) and 28 days (A') (HEX200);



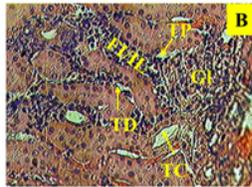

Kidney section of *P. berghei* infected-mouse and treated with distilled water after a follow-up of 8 days (B) (HEX200);



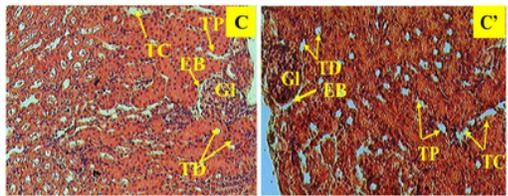

Kidney sections of *P. berghei* infected-mice treated with chloroquine (10 mg/kg) after a follow-up of 8 days (C) and 28 days (C') (HEX200);



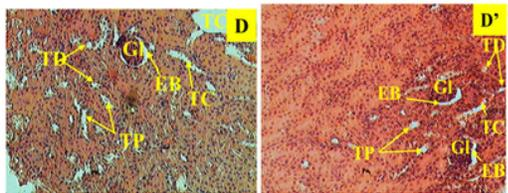

Kidney sections of *P. berghei* infected-mice treated with the aqueous extract of *E. angolense* (125 mg/kg) after a follow-up of 8 days (D) and 28 days (D') (HEX200);



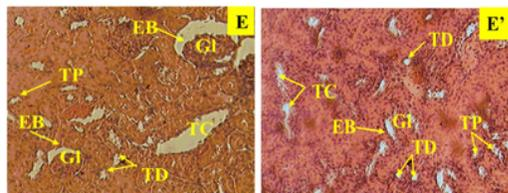

Kidney sections of *P. berghei* infected-mice treated with aqueous extract of *E. angolense* (250mg / kg) after a follow-up of 8 days (E) and 28 days (E') (HEX200);



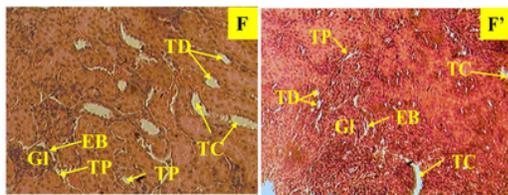

Kidney sections of *P. berghei* infected-mice treated with the aqueous extract of *E. angolense* (500 mg / kg) after a follow-up of 8 days (F) and 28 days (F') (HEX200).

Figure 6

Effects of *E. angolense* on the photomicrography of kidney sections of *P. berghei* infected mice. Gl = Glomerulus, TP = Proximal tubule, TD = Distal tubule, EB = Bowman's space, TC = Collecting tube, IF / IL = inflammatory focus with leukocyte infiltration

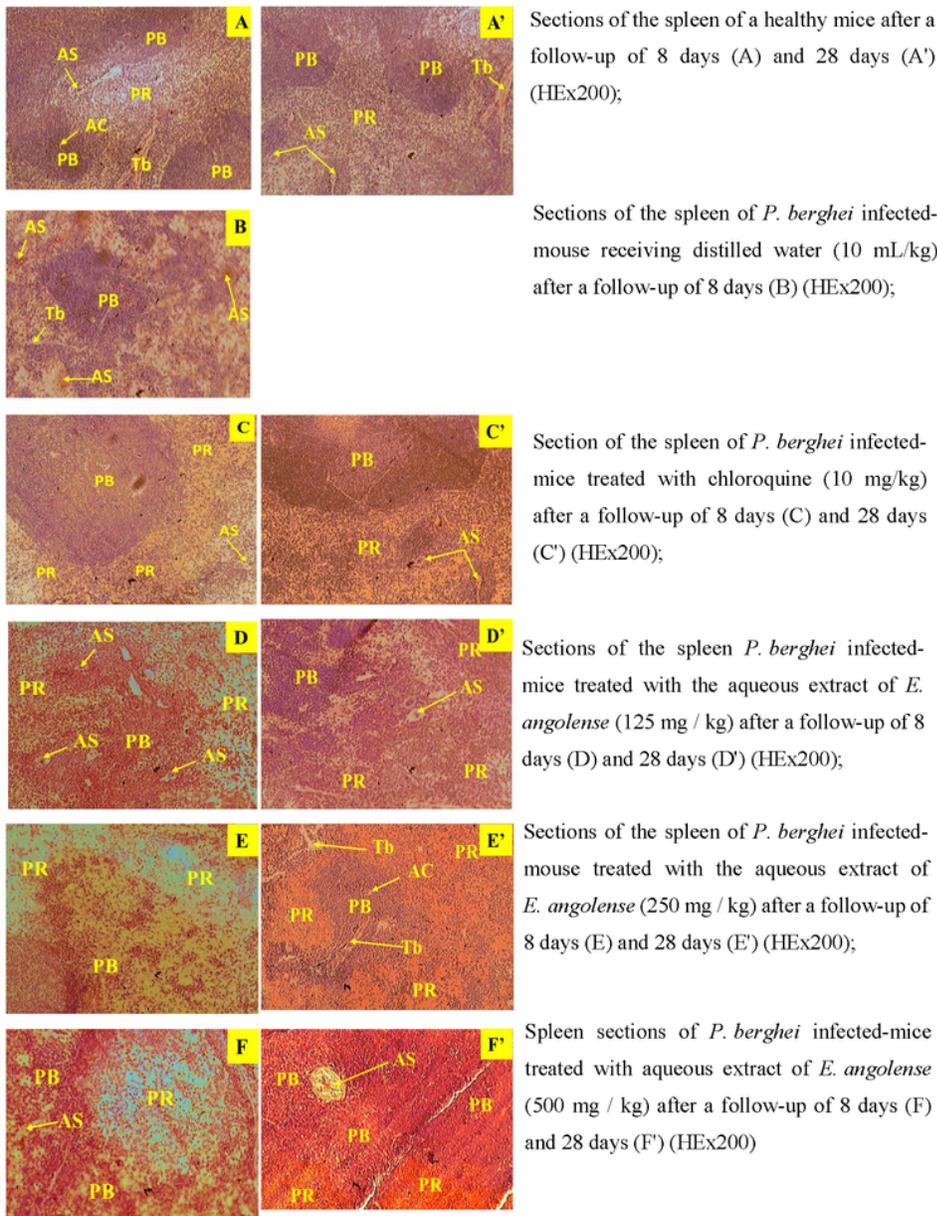

Figure 7

Effects of *E. angolense* extract on the photomicrography of spleen sections of *P. berghei* infected-mice. PR = red pulp, PB = white pulp, AS = splenic artery, Tb = trabecular, AC = central artery.